女兒

2007/05/12



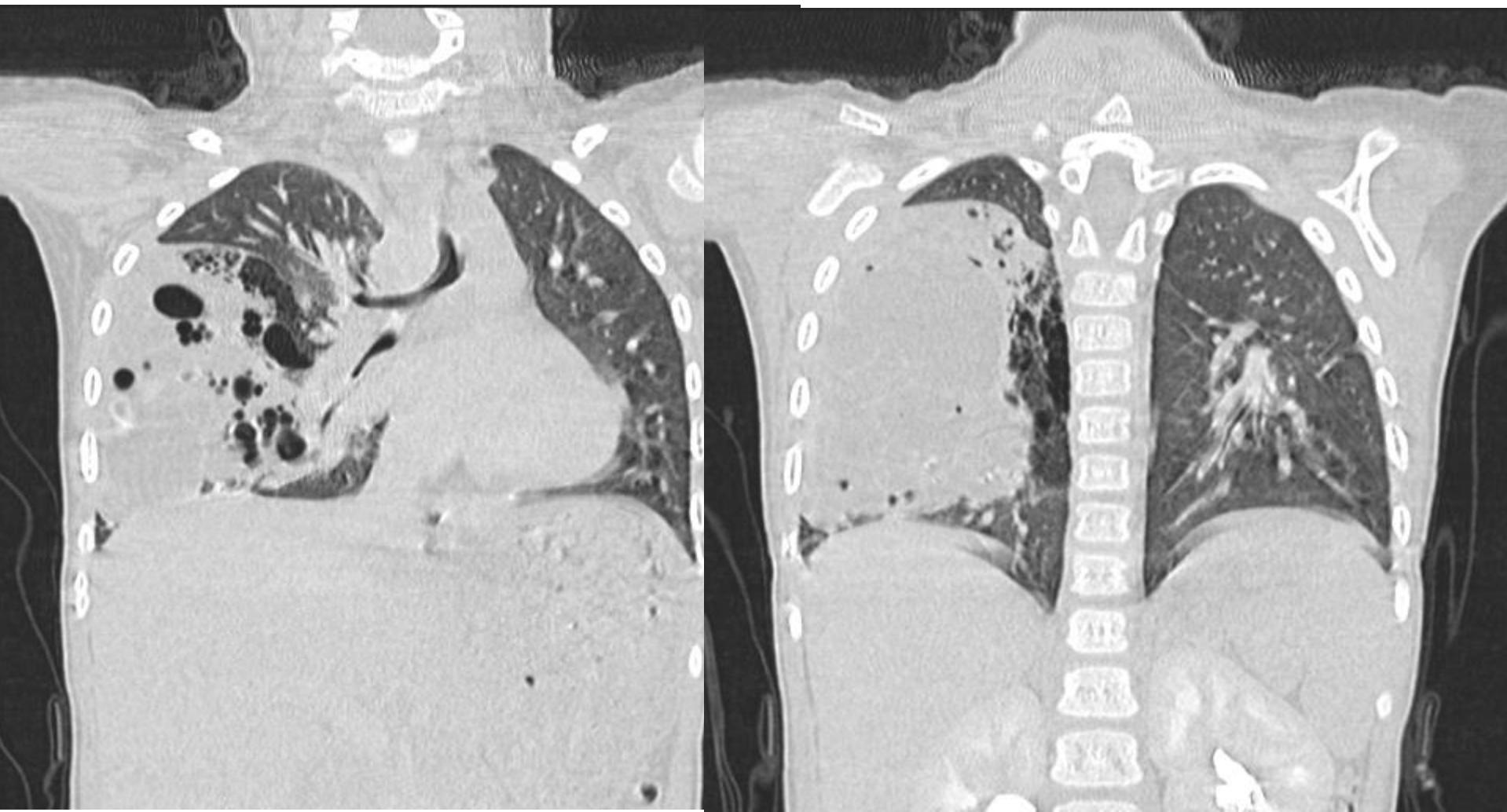

2009/02/23

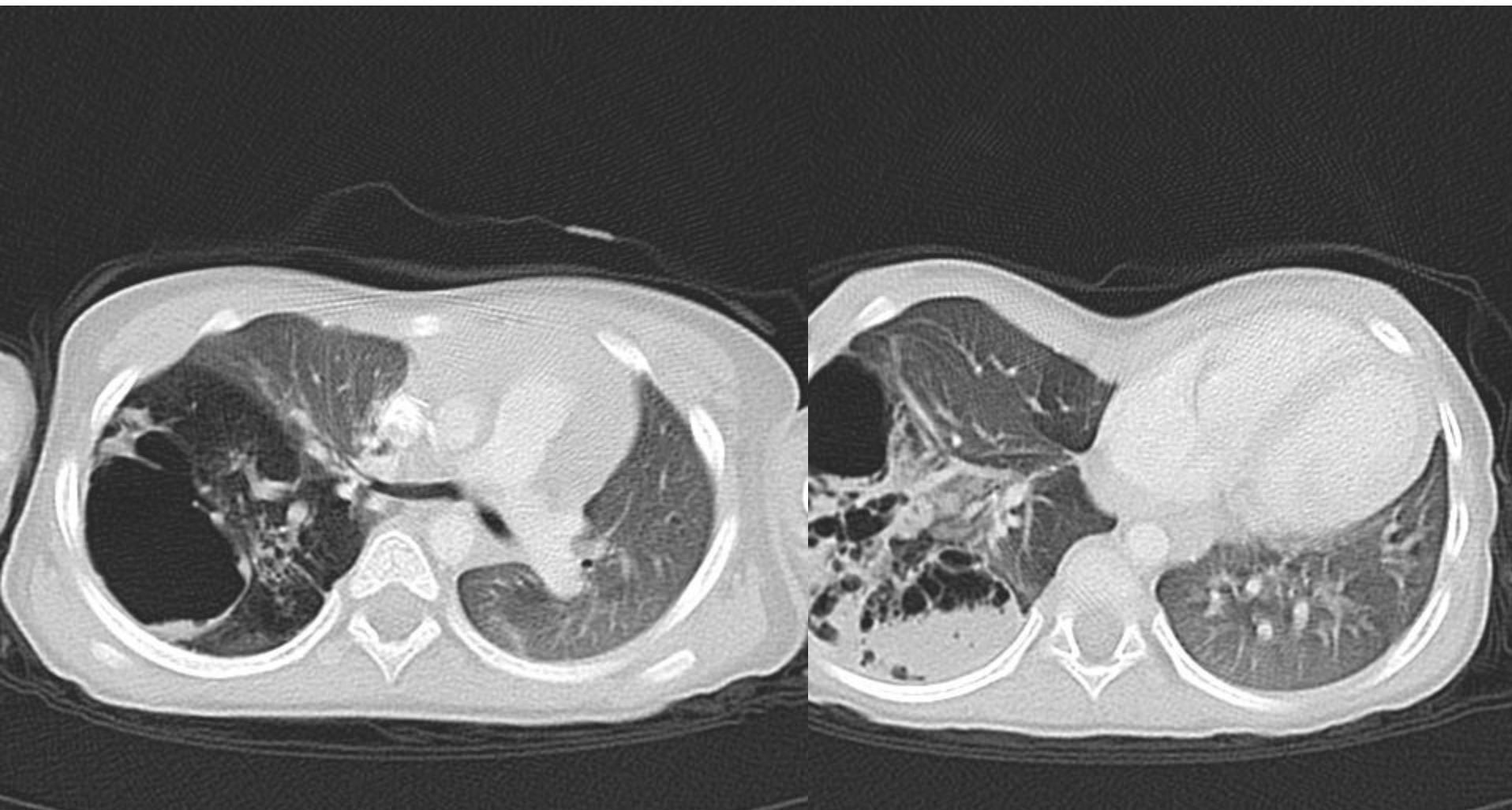

2009/06/11

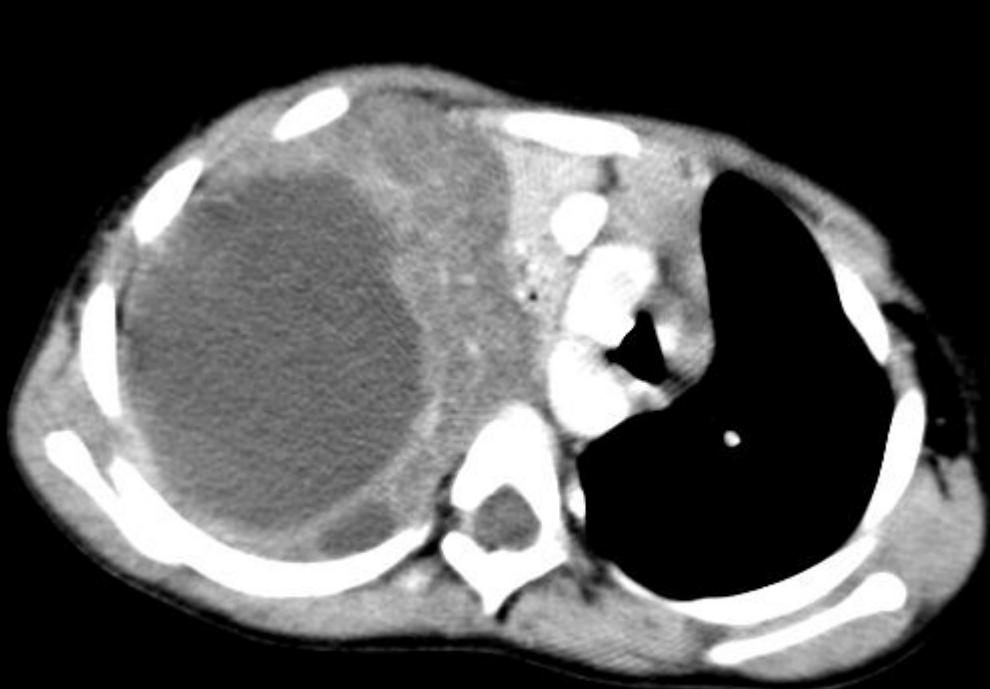

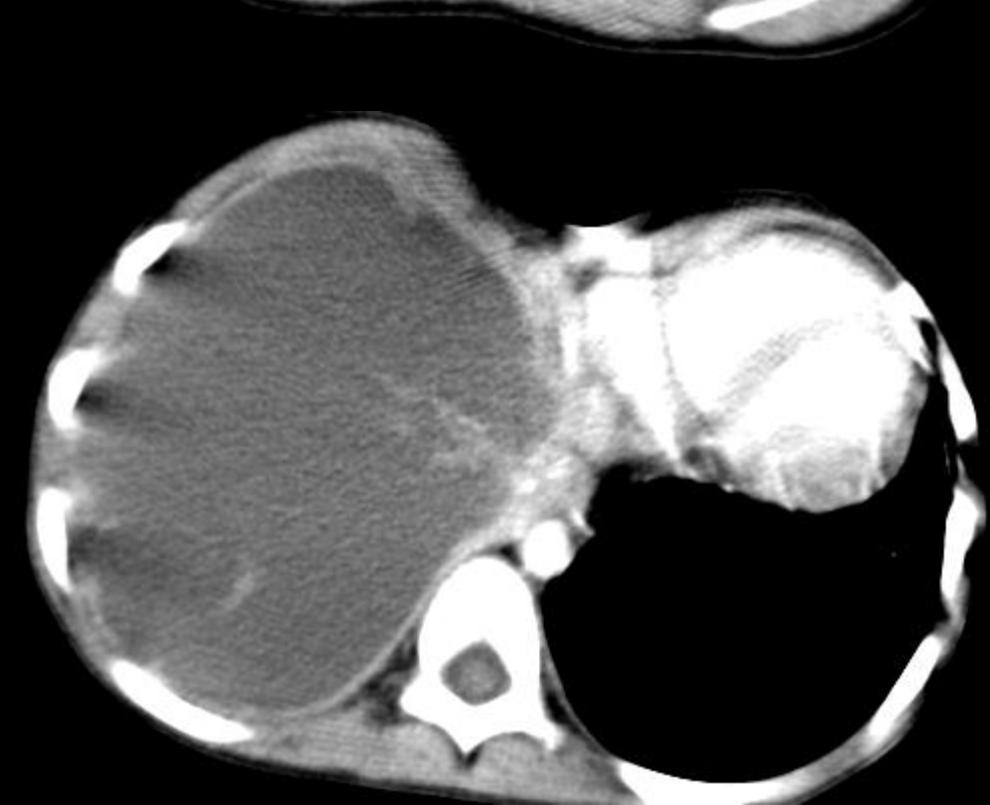

2010/04/01

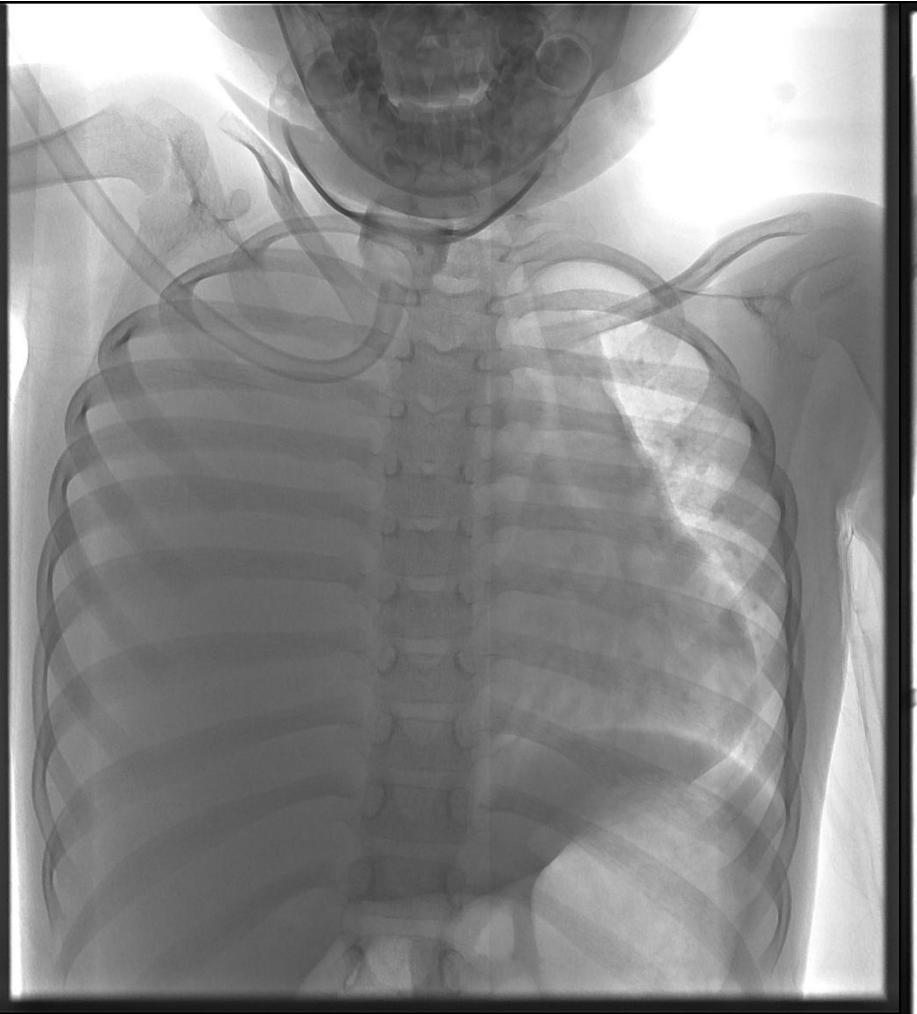

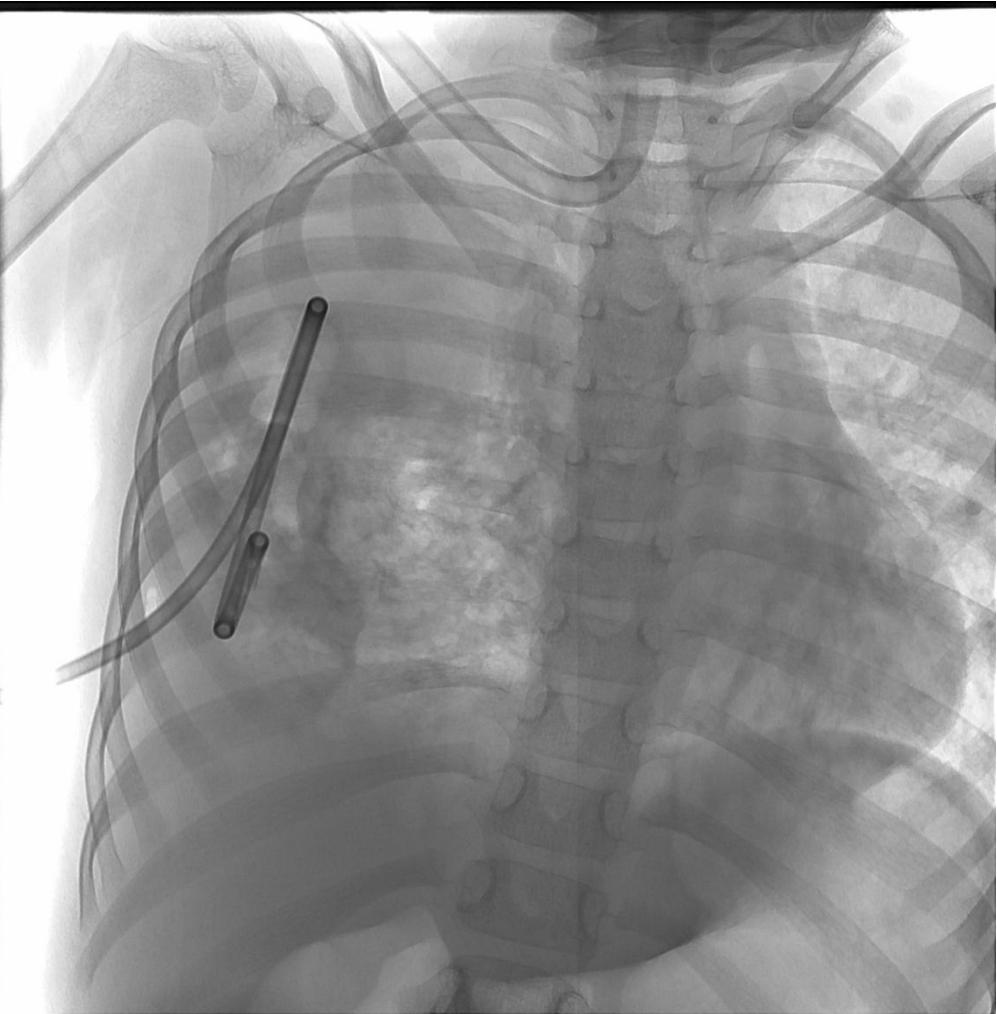

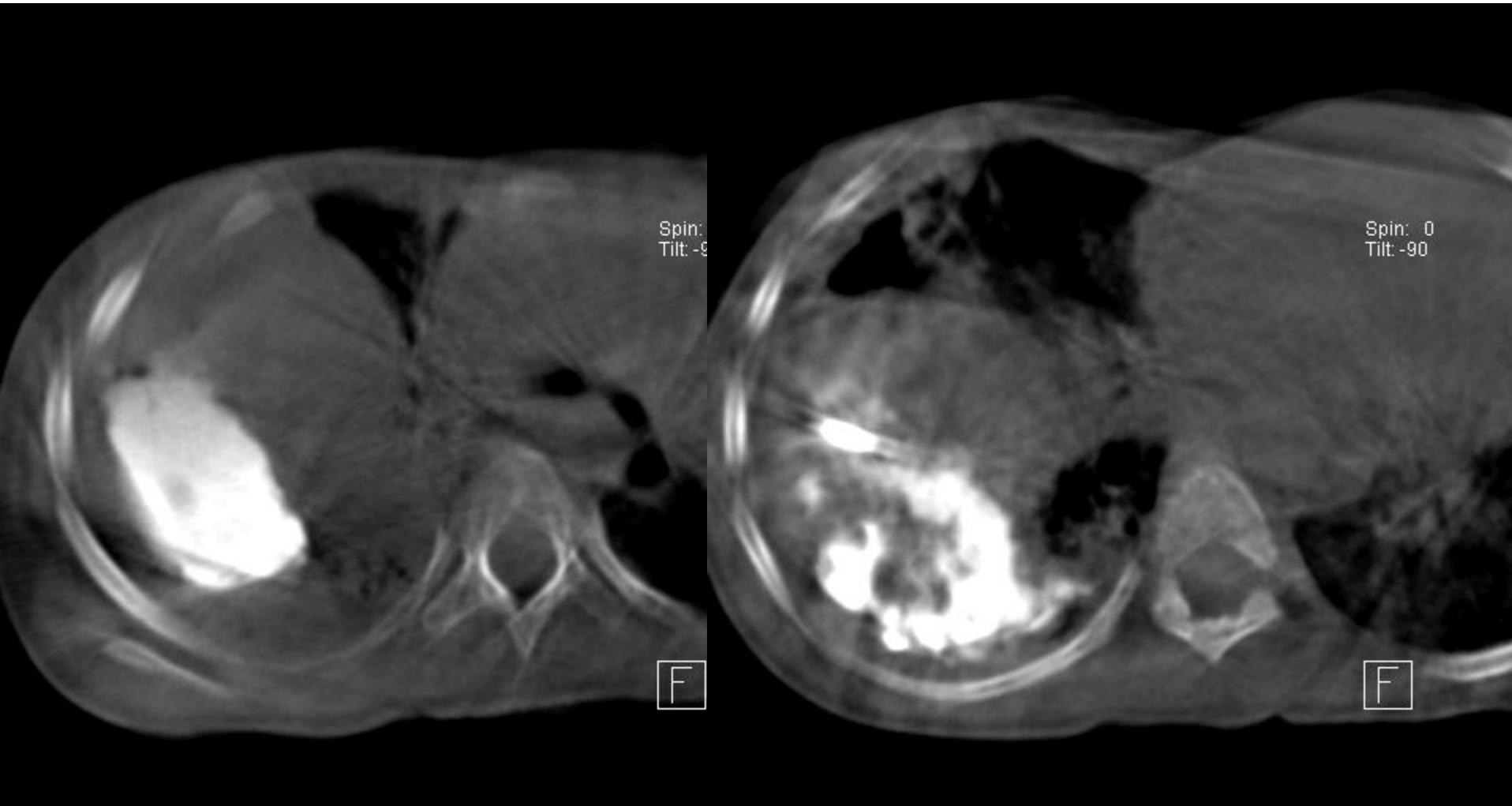

2010/04/02



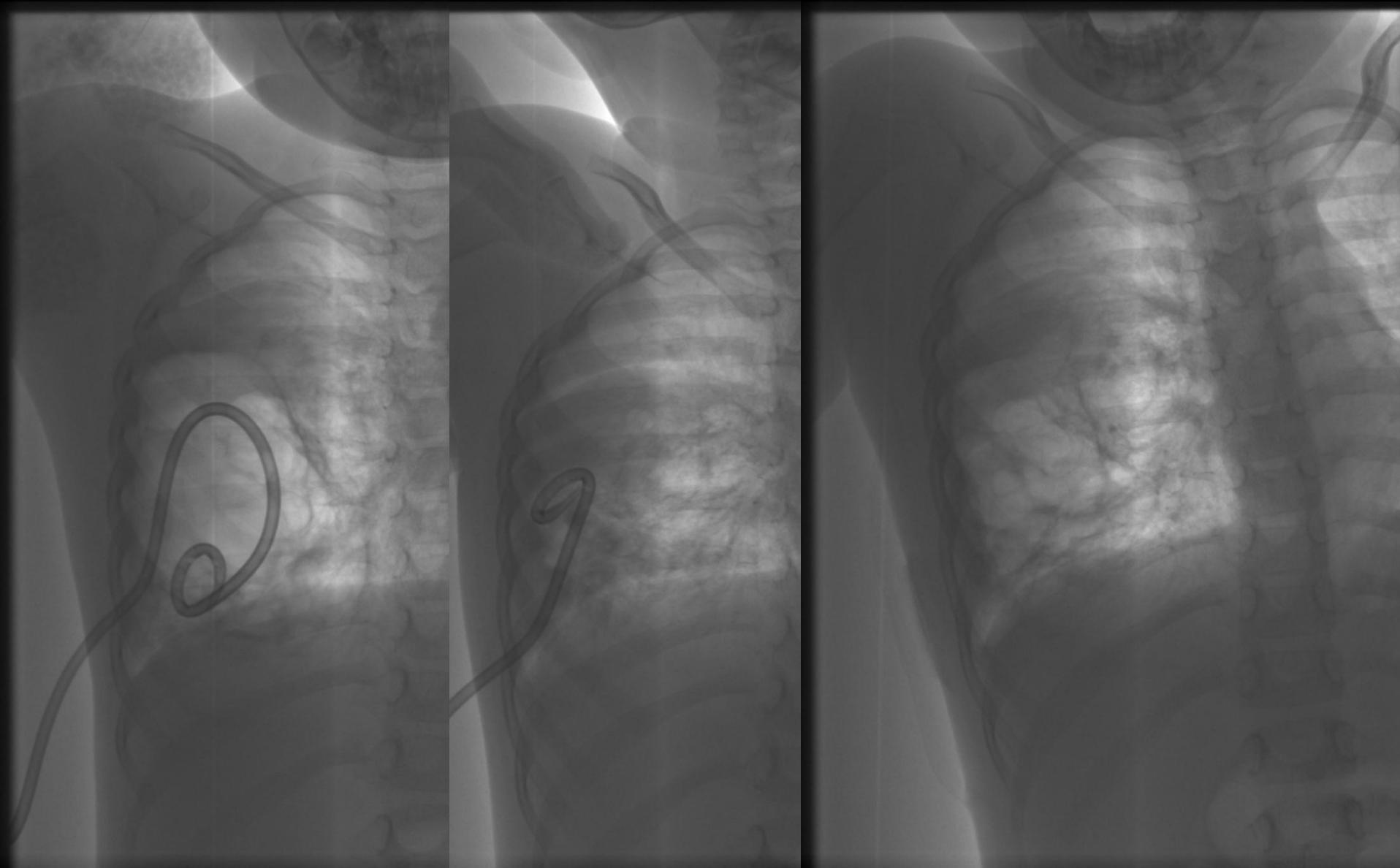

2010/04/17

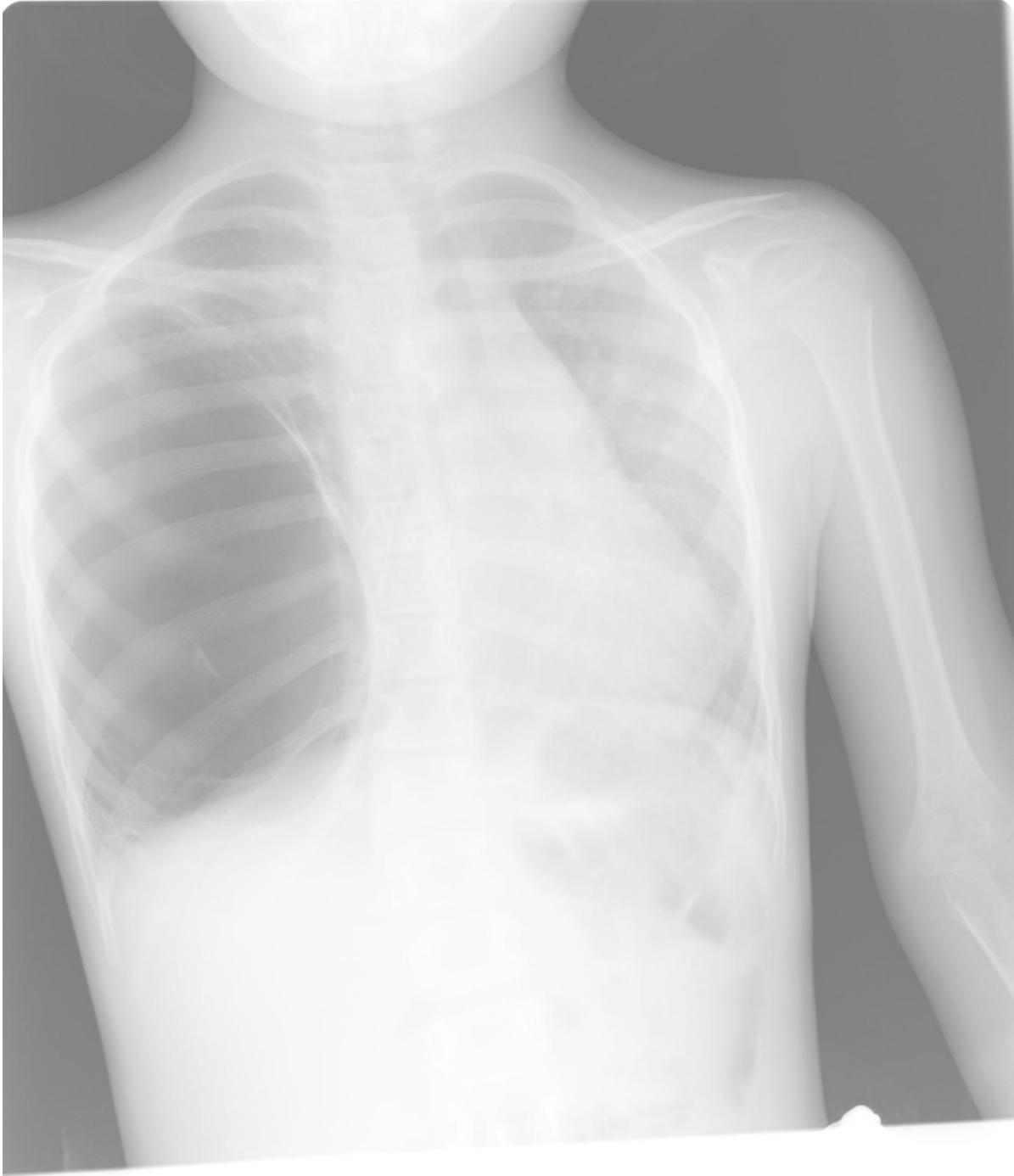

2012/01/13

02665751 GUNJI HINATA
2007/05/12 [F] Age: 5

02665751 GUNJI HINATA
Date 2012/1/2007/05/12 [F] Age: 5

Nasu RC Hp
Date 2012/10/31 [18:03:42]



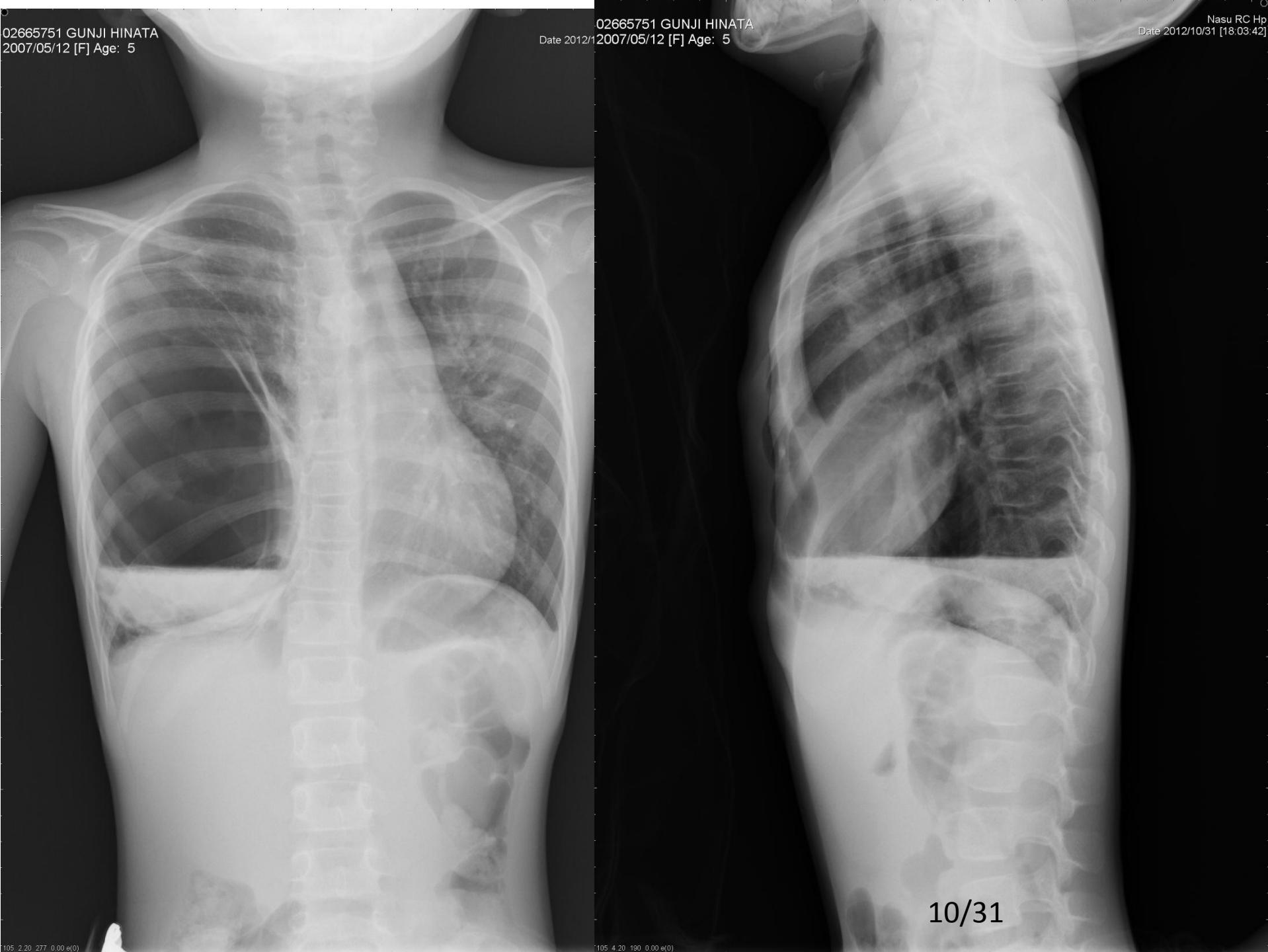

10/31



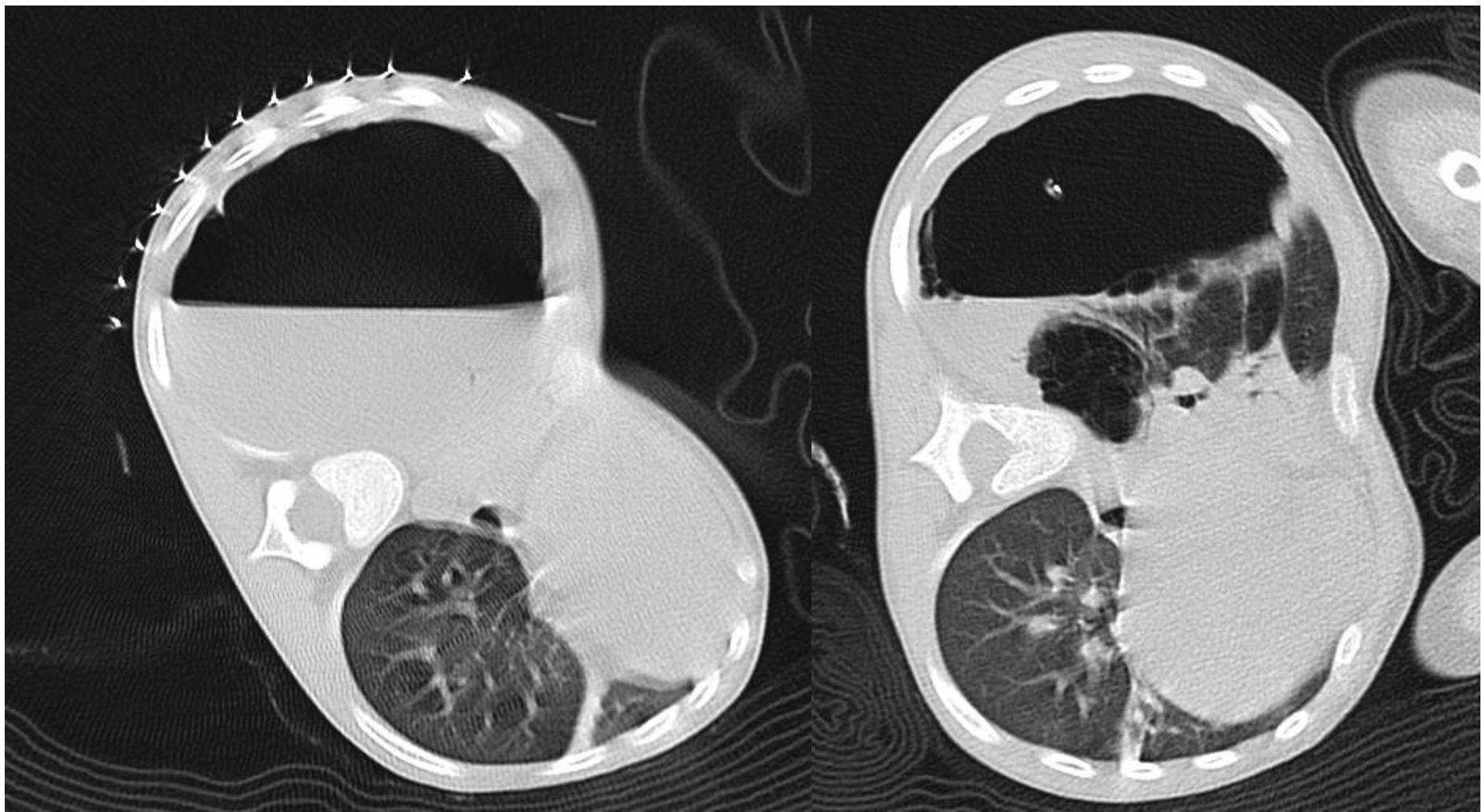

2012/11/02

大量の空気及び約200mlの粘調な膿汁を吸引



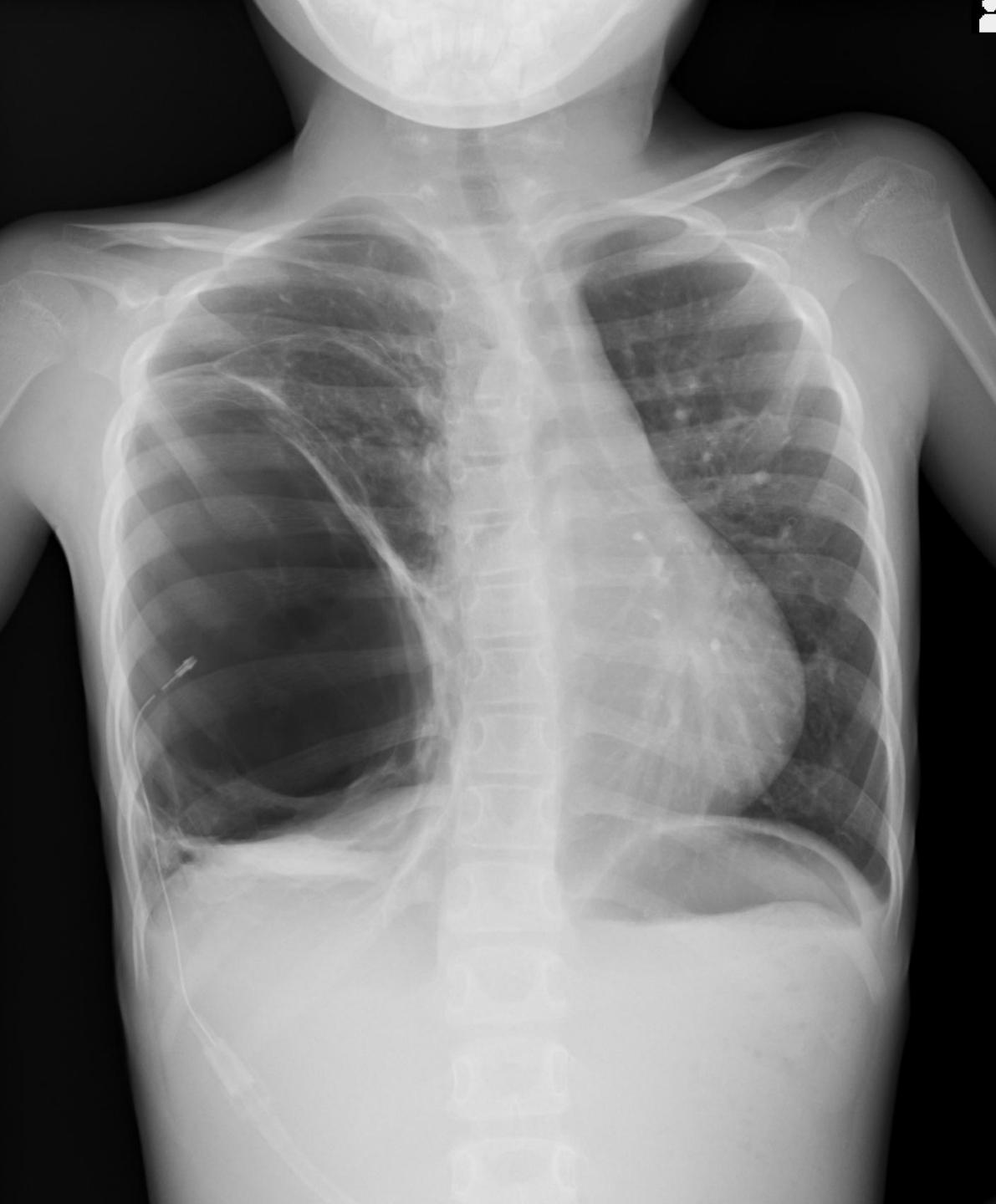

2012/11/09