経緯

- 2002/04/01 PSA:6.02と高値、
泌尿器科で経過観察
- 2003/07/05 MRI
- 2007/05/30 MRI
- 2009/04/07 MRI: 直腸腫瘍指摘される(71M)



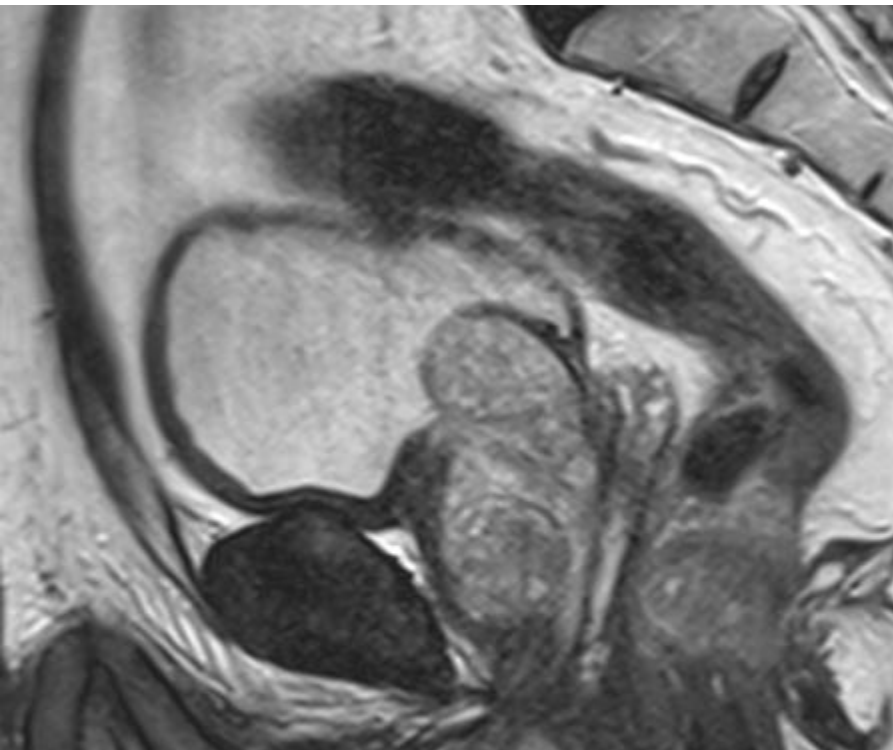

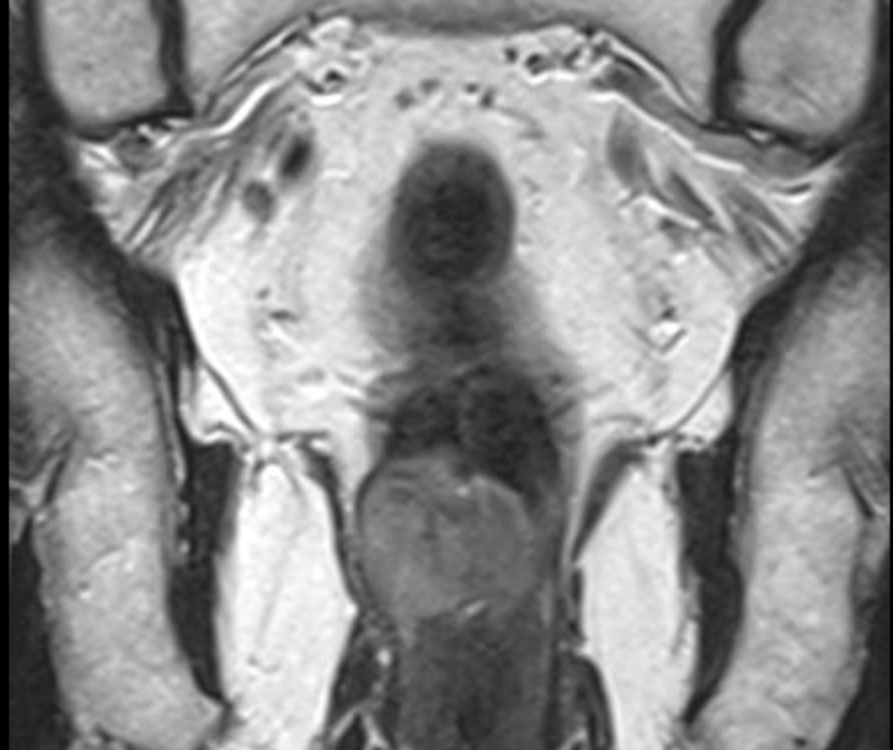

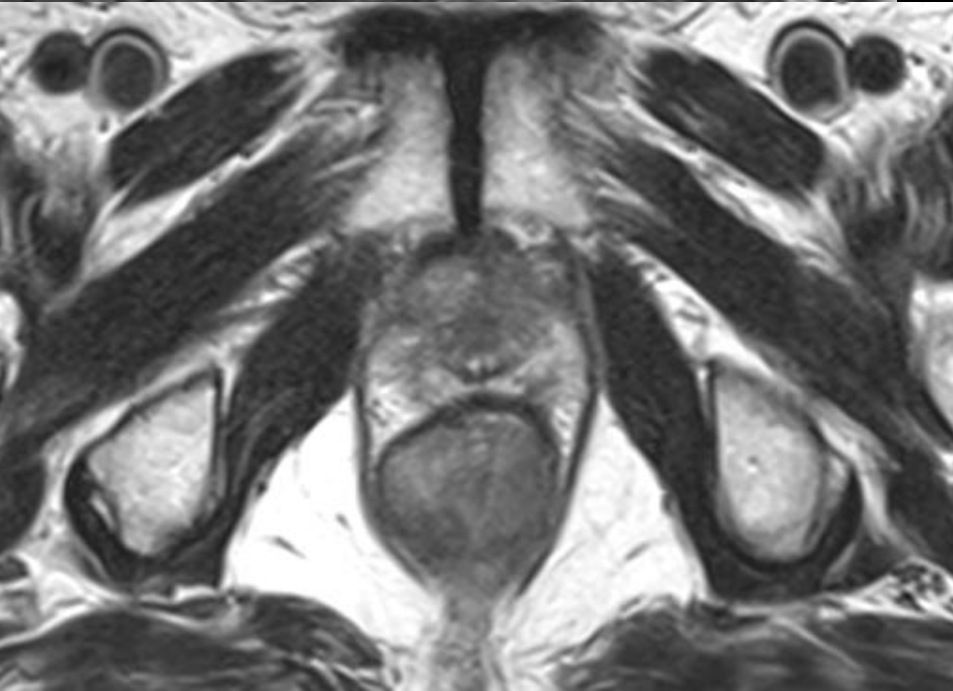

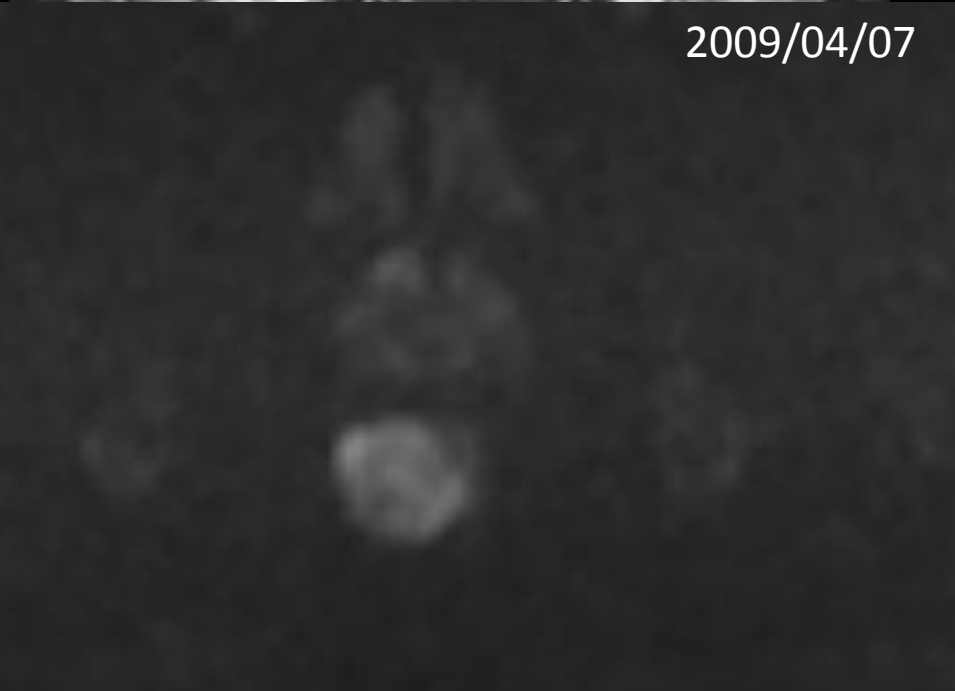

2009/04/07

2007/02/22



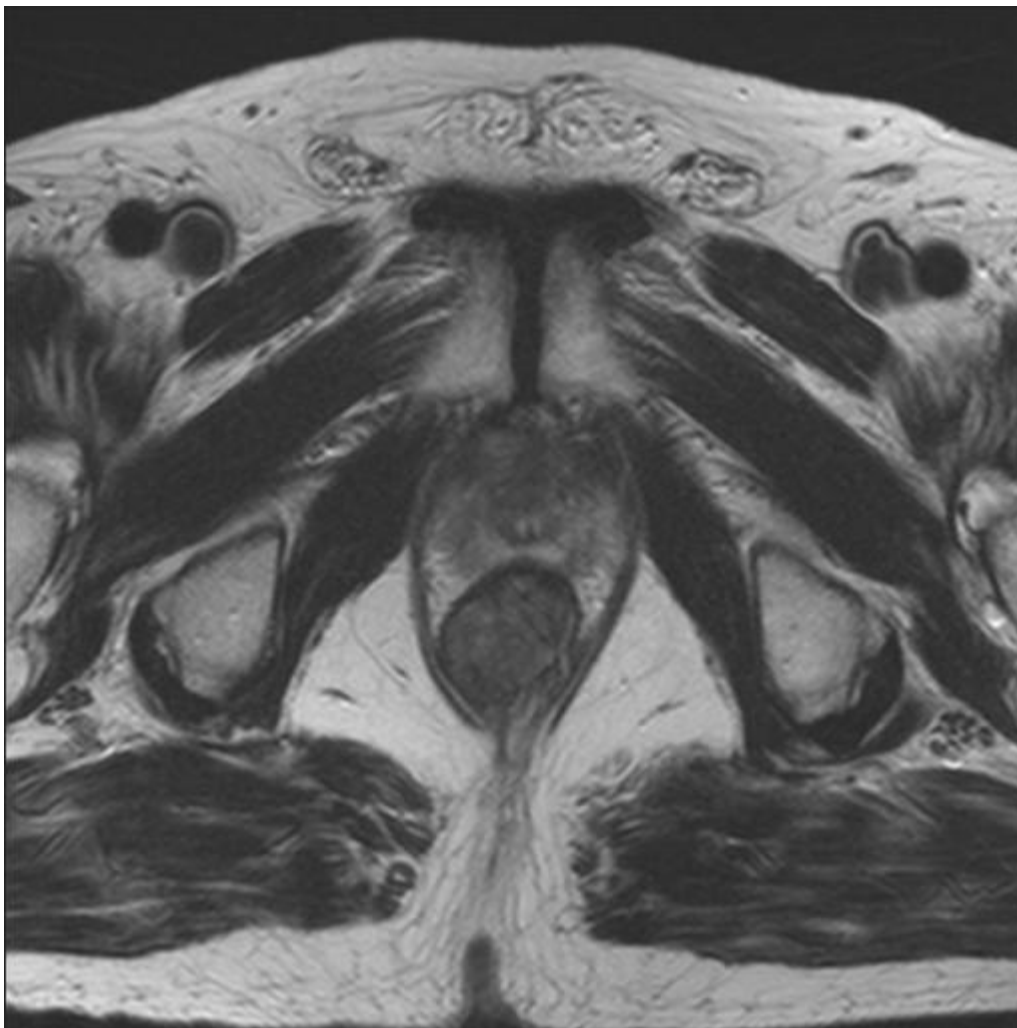

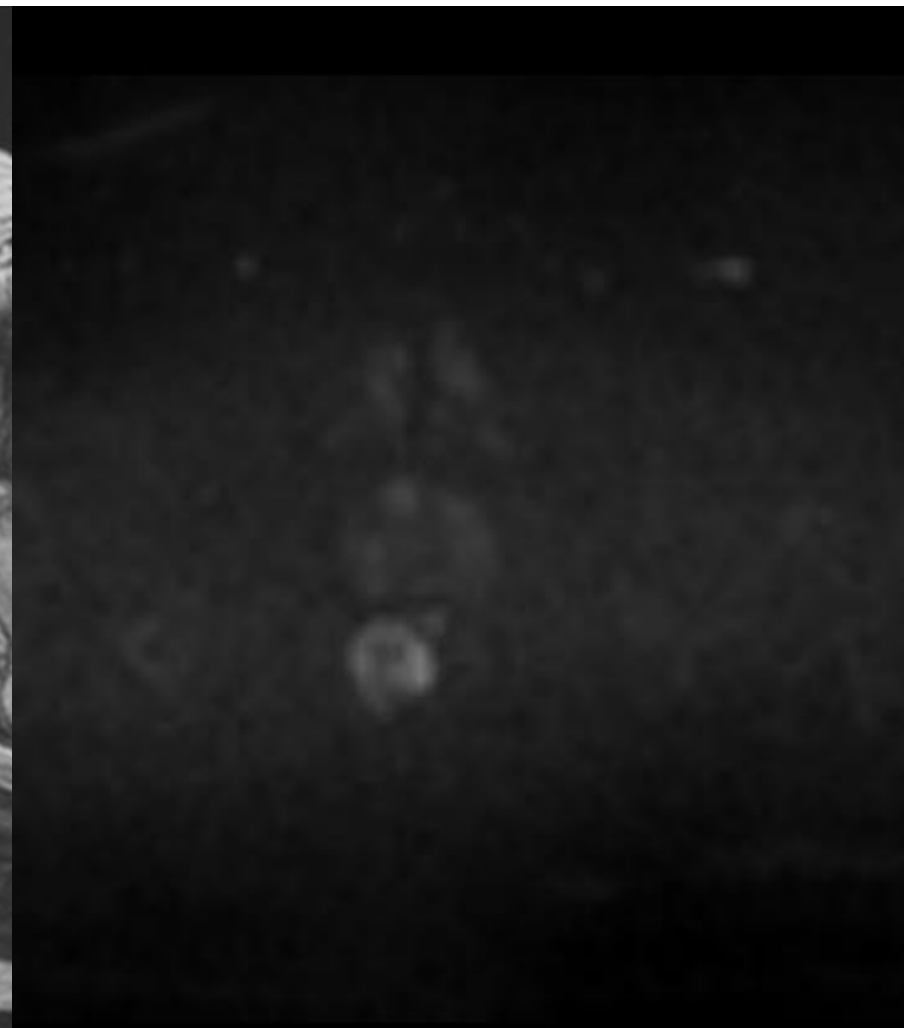

74M

- 2009/06 直腸GSITにてMiles op.
- 2012/08 肝転移出現
- 2012/09/19 RFA-1
- 2013/02/05 rec. in S6 on CT
- 2013/02/27 RFA-2

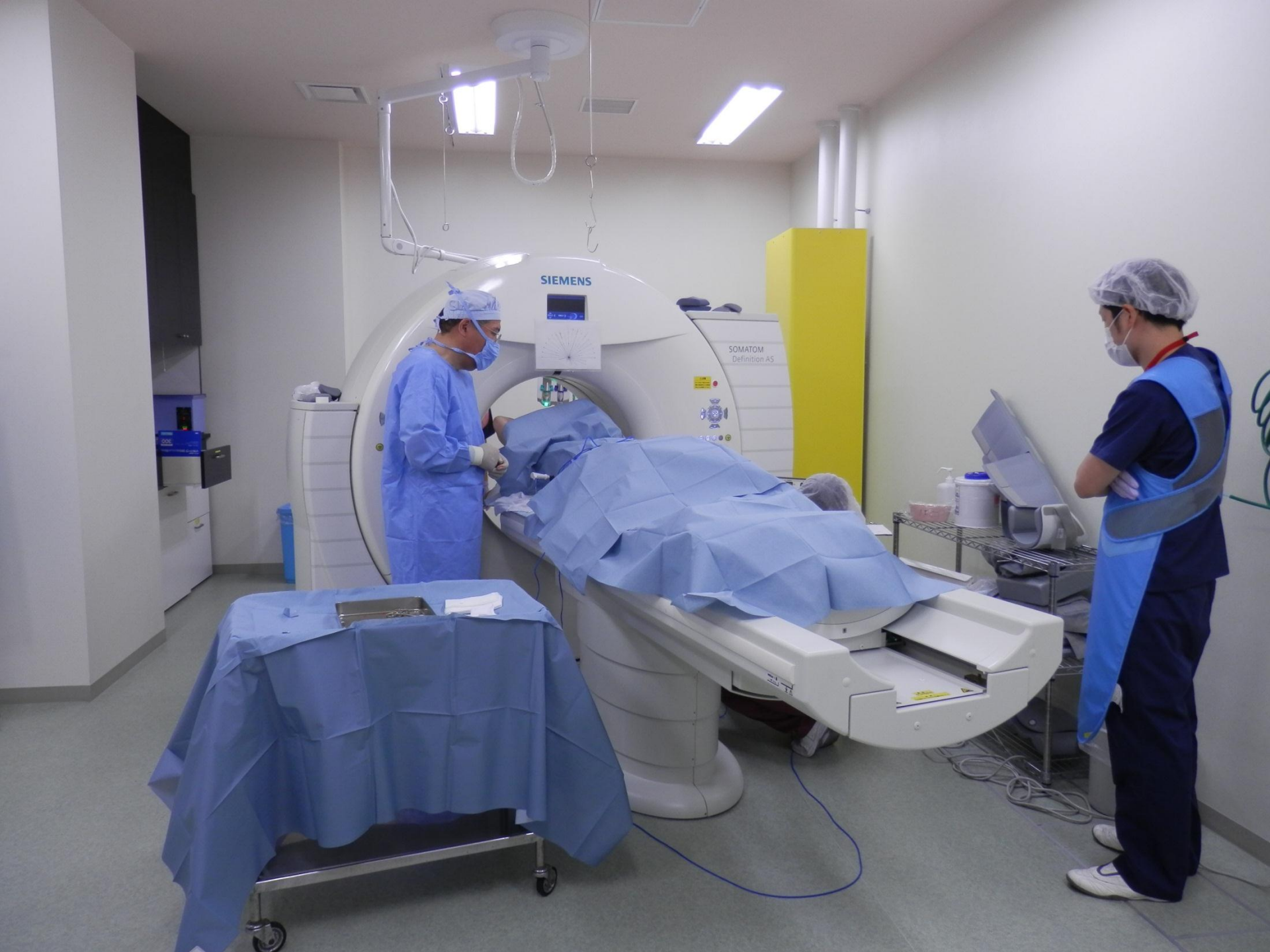

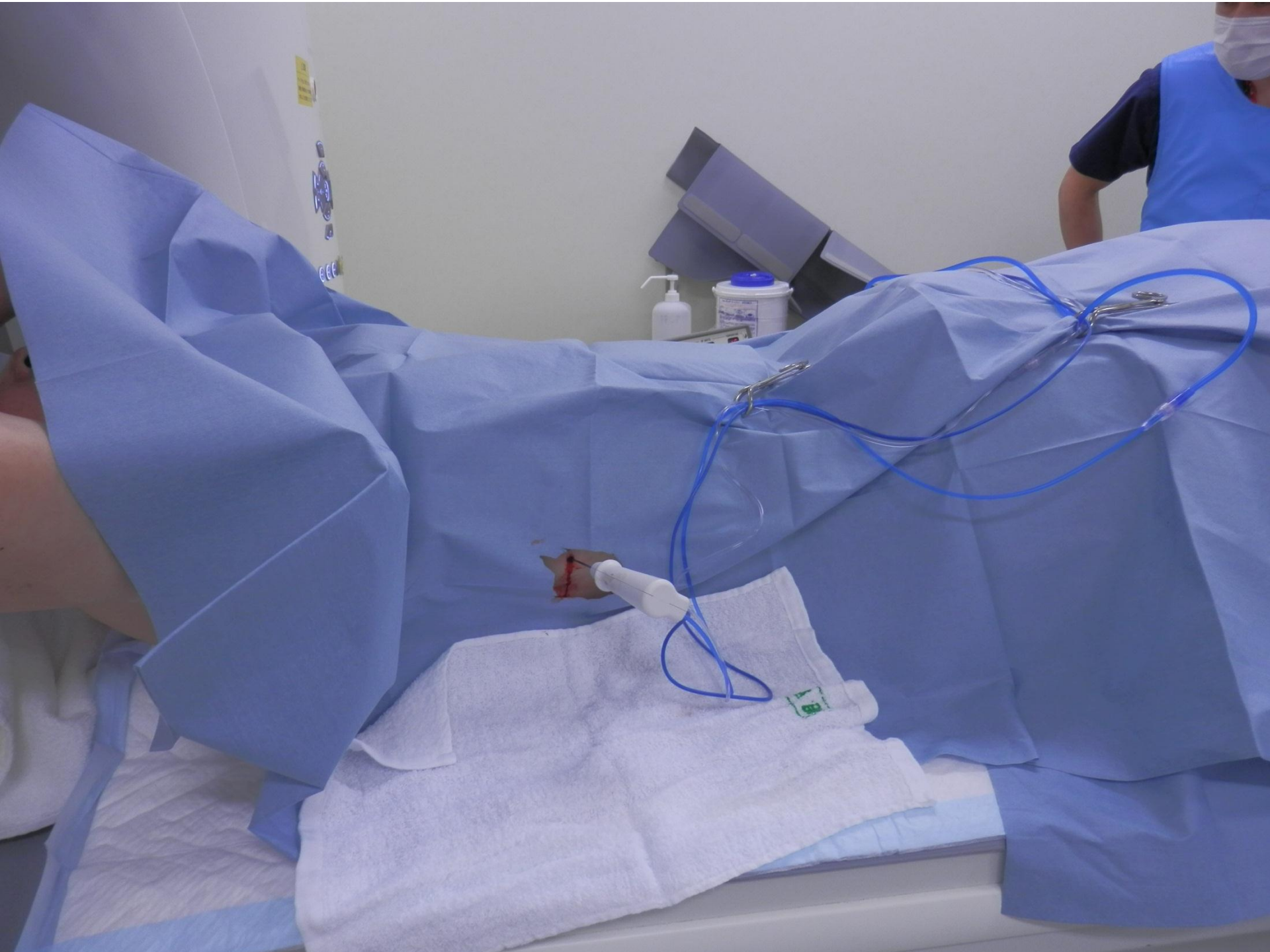

SOMATOM
Definition AS

注意
RADIOMED
RADIOMED
RADIOMED
RADIOMED

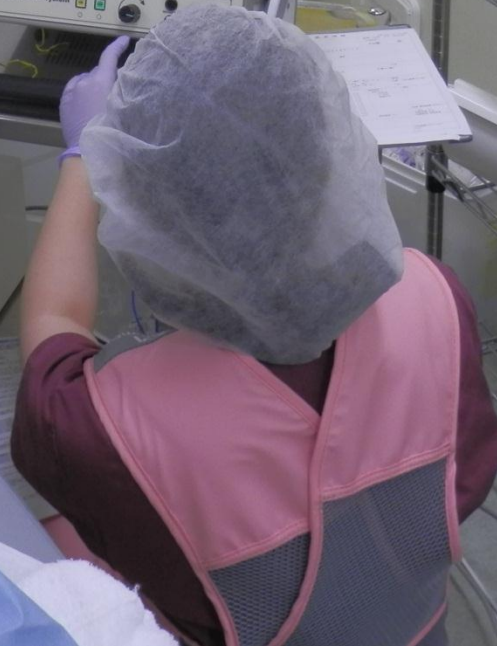

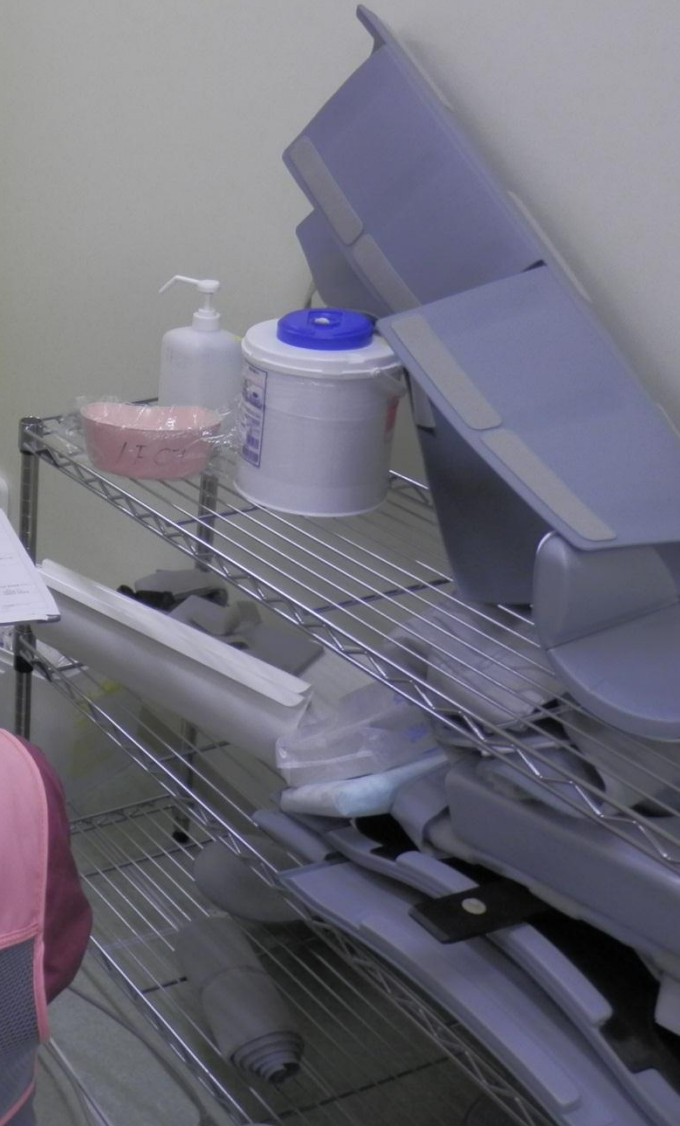

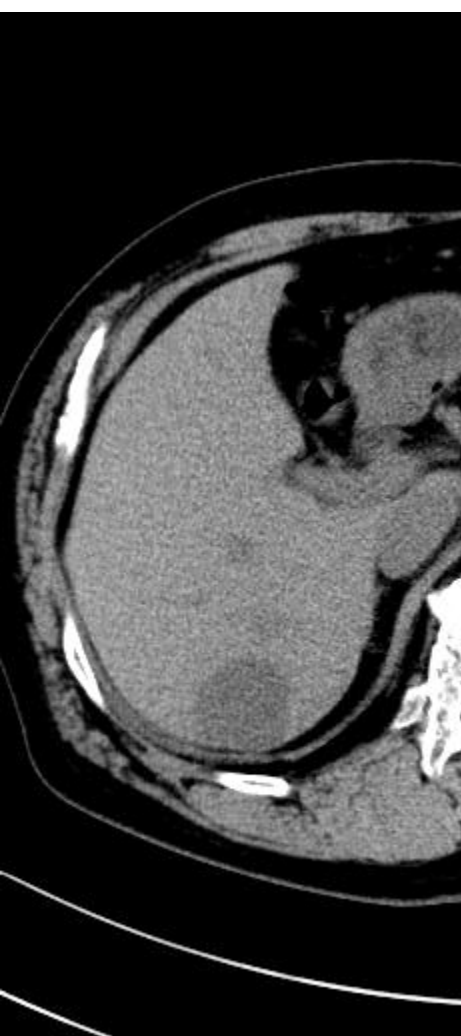

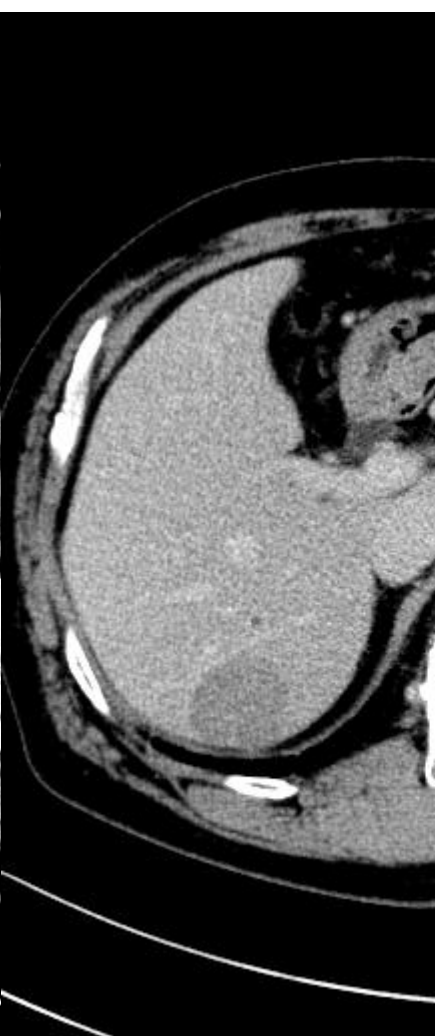

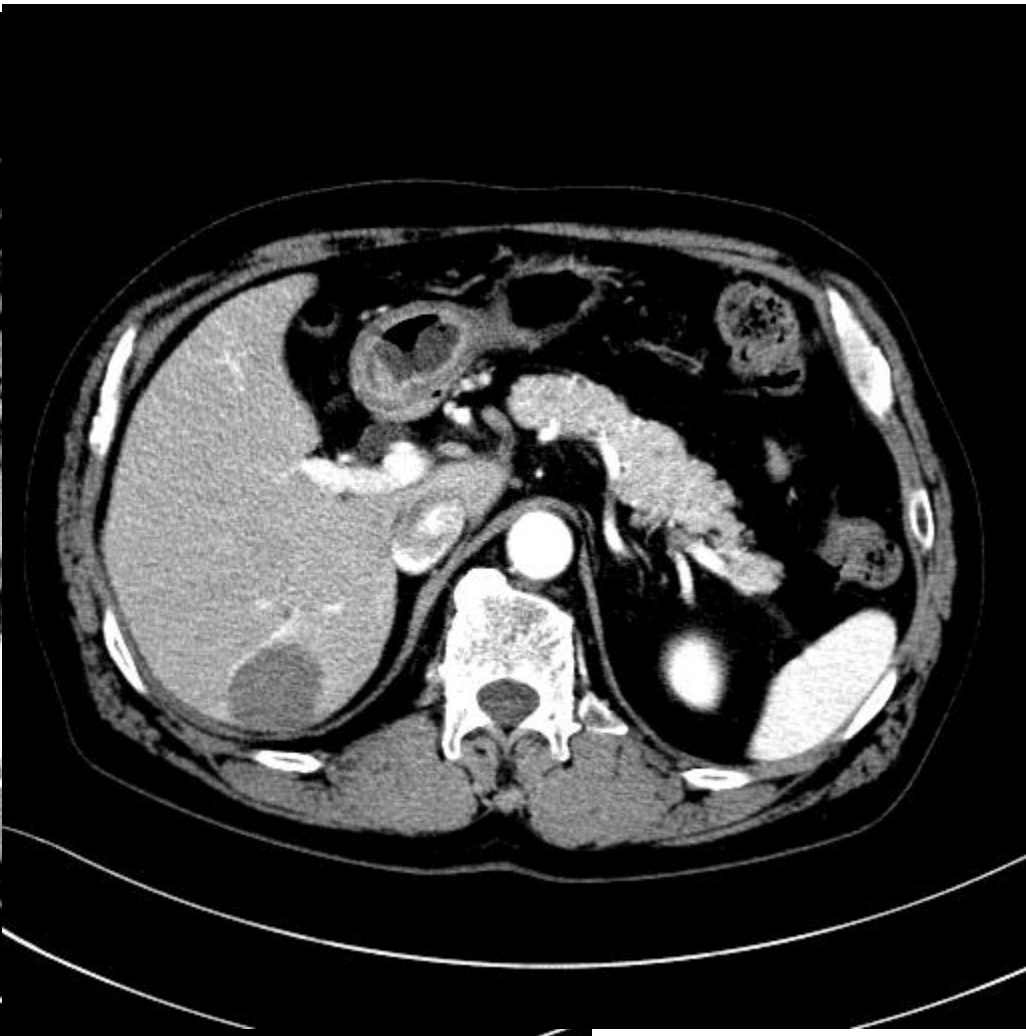

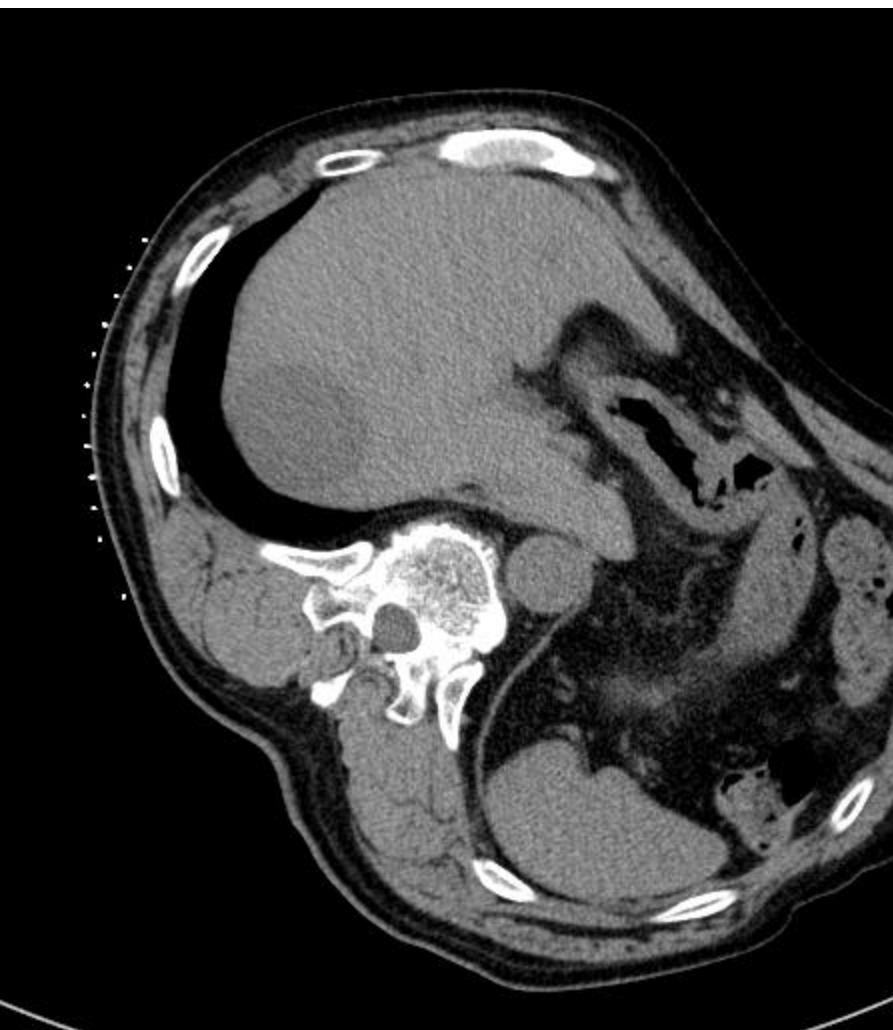

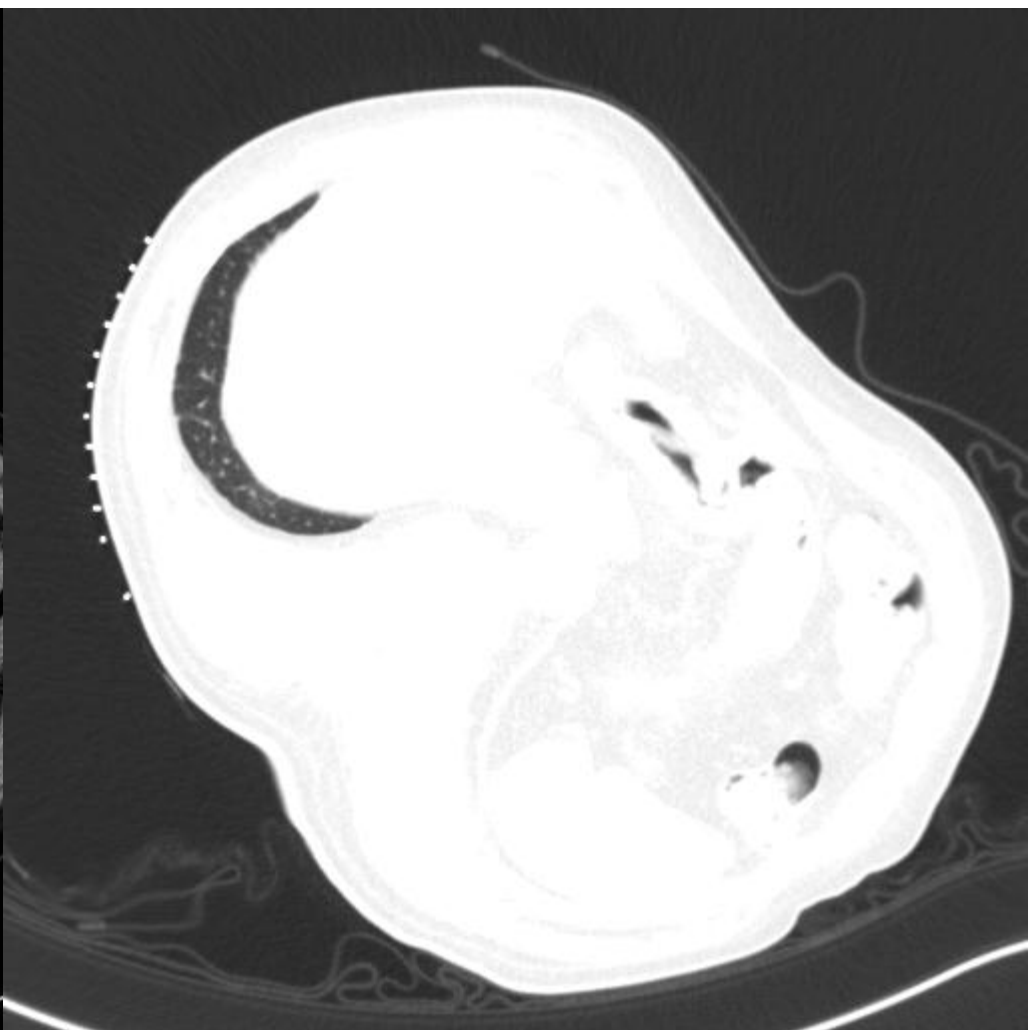

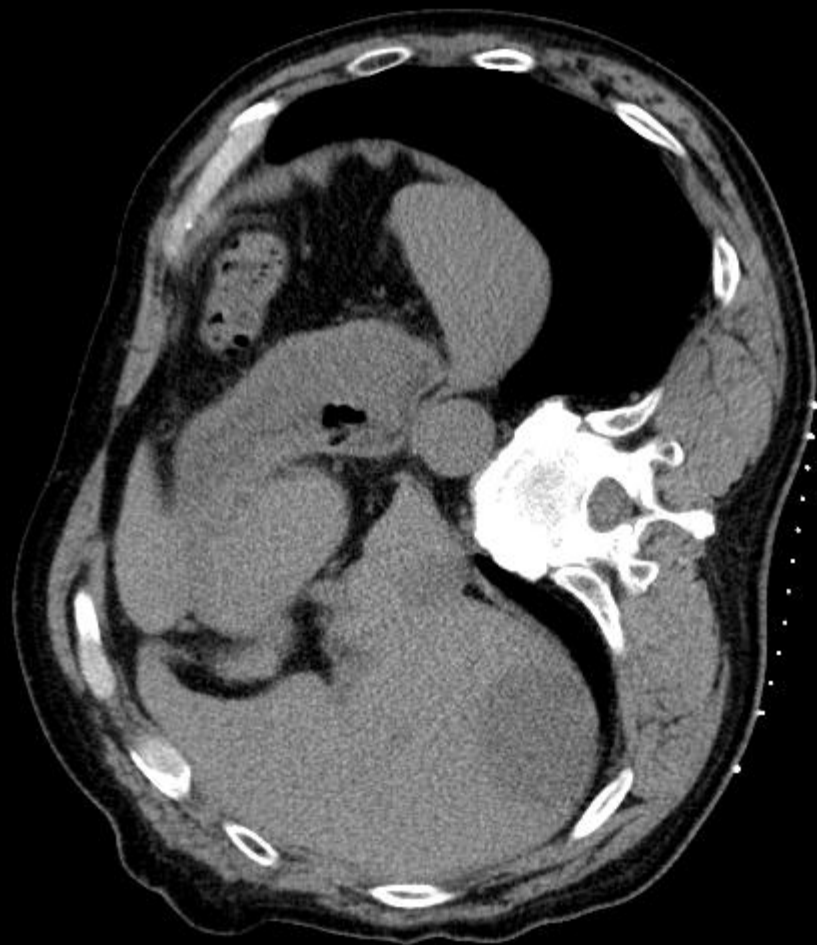

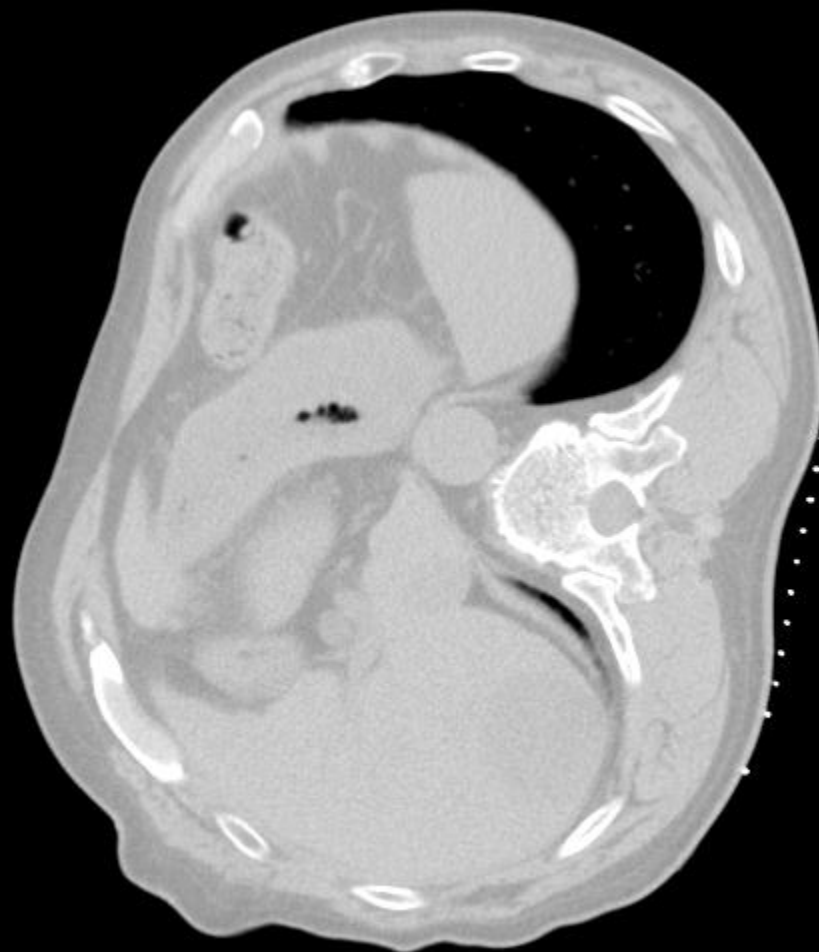

試験穿刺(局所麻酔)





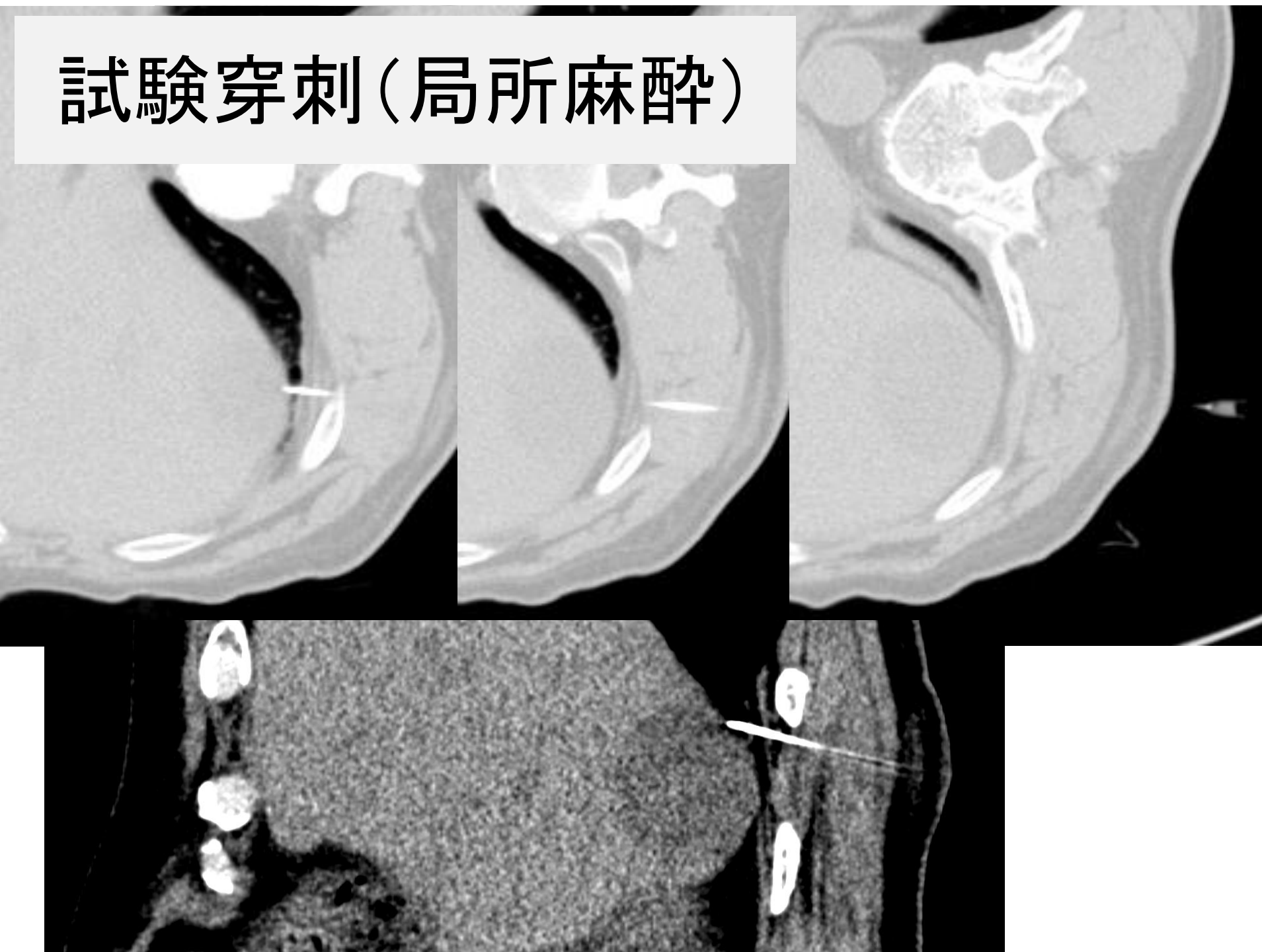

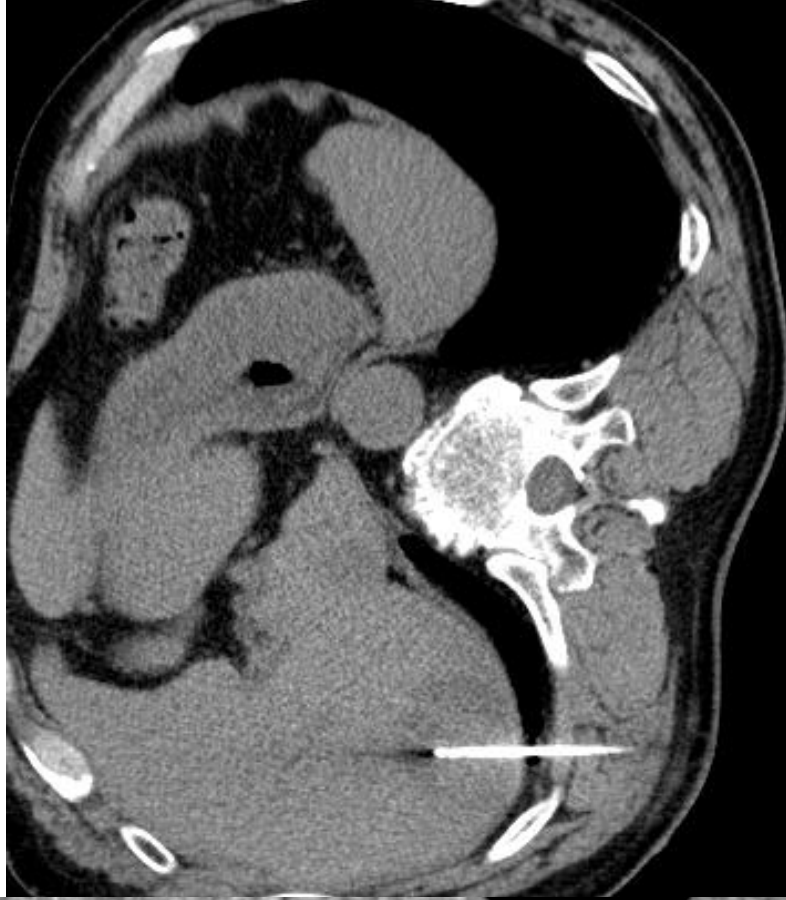

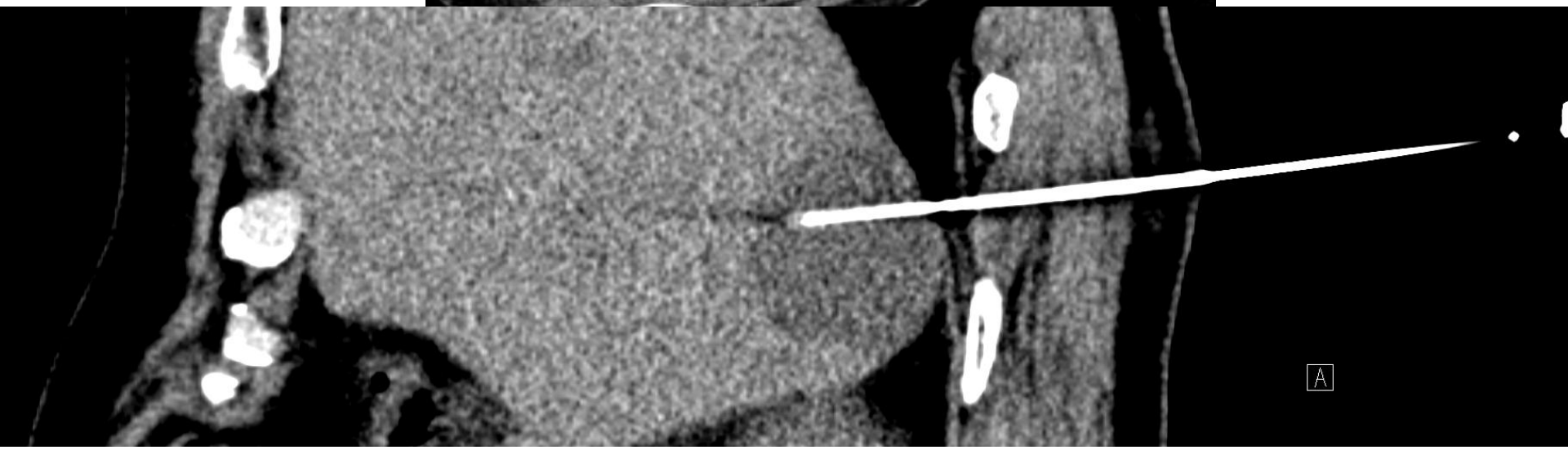

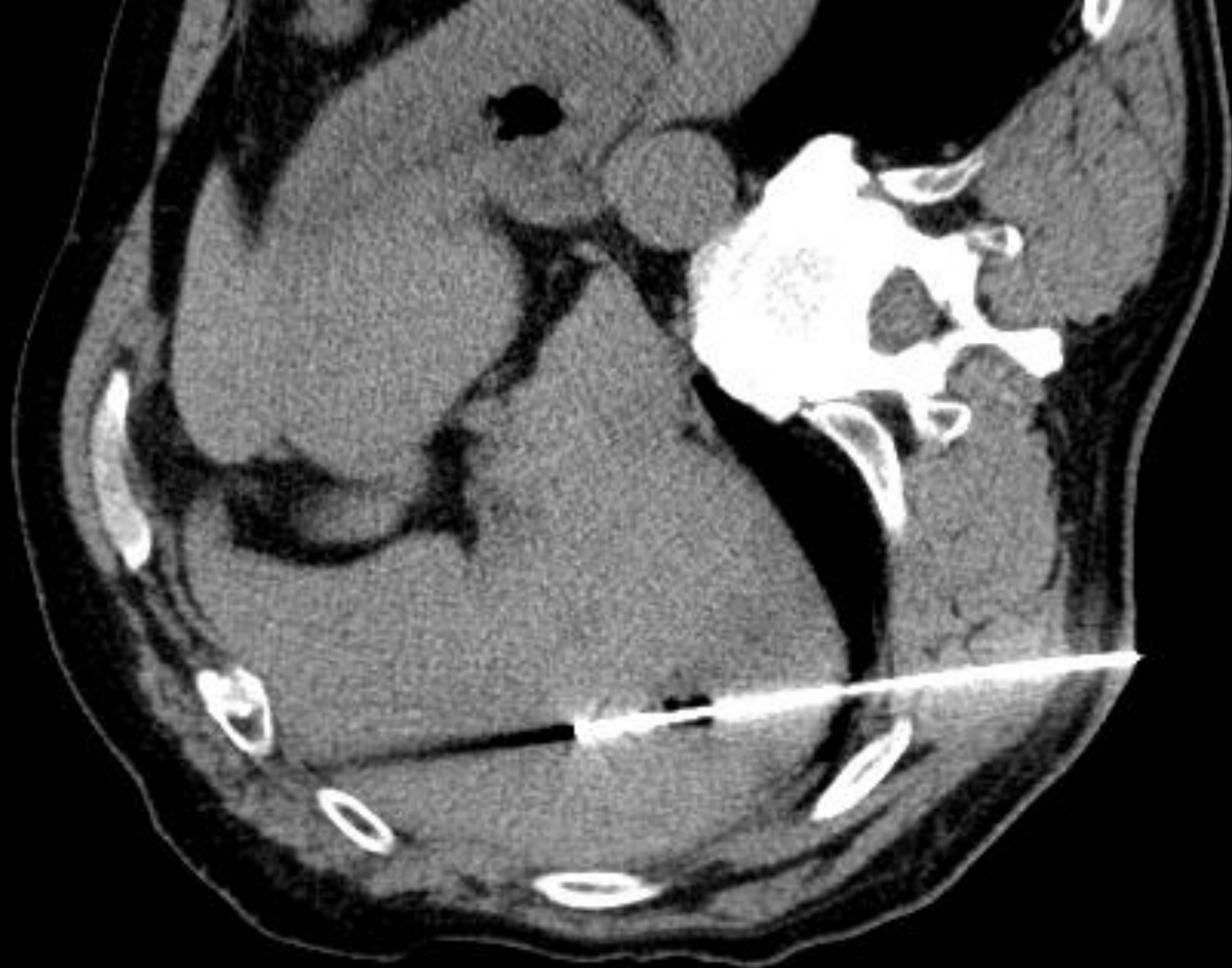

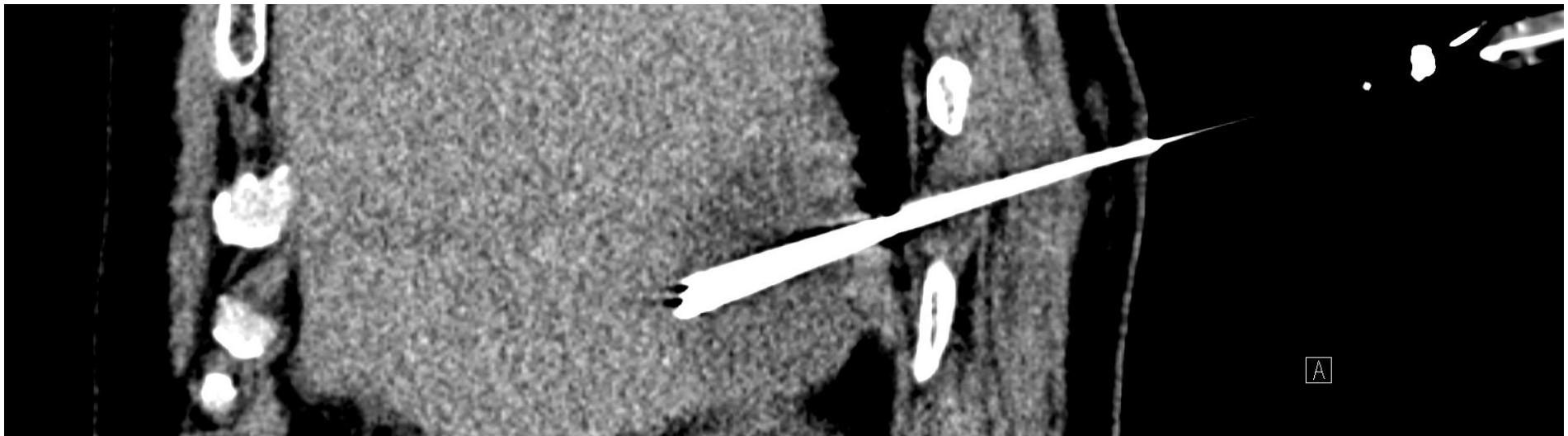

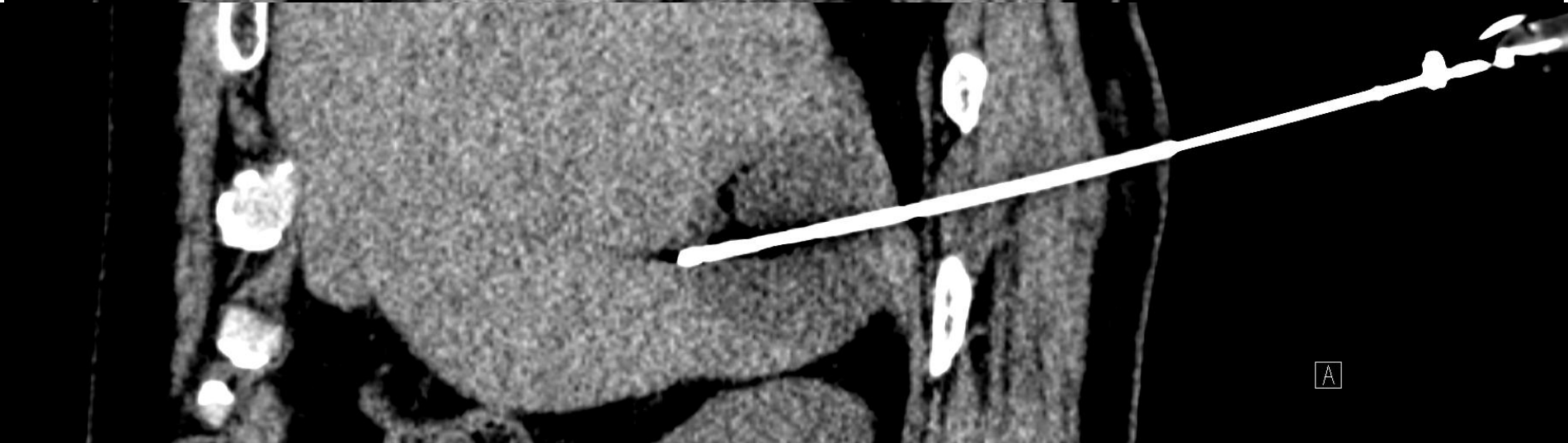

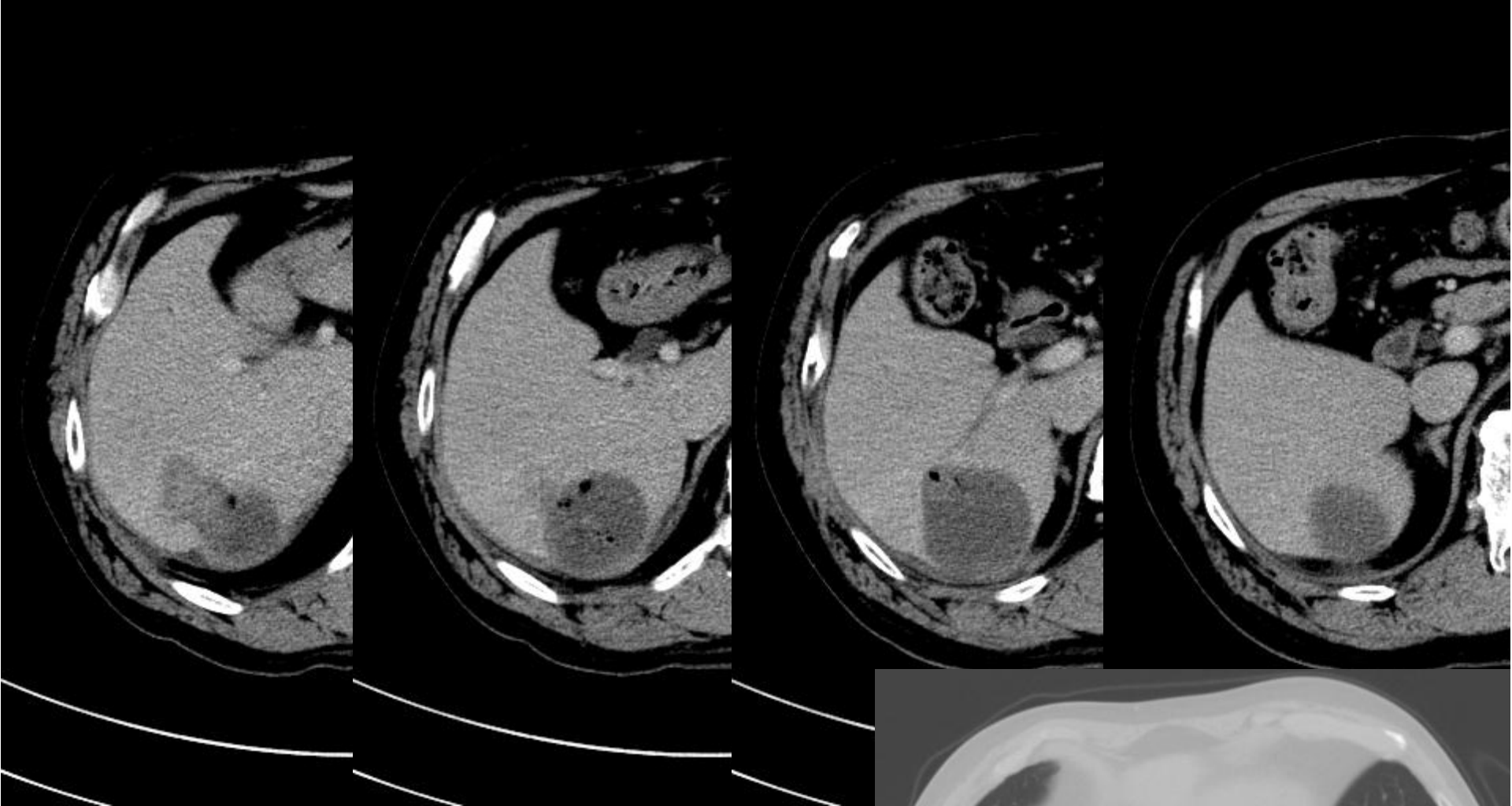

RFA後

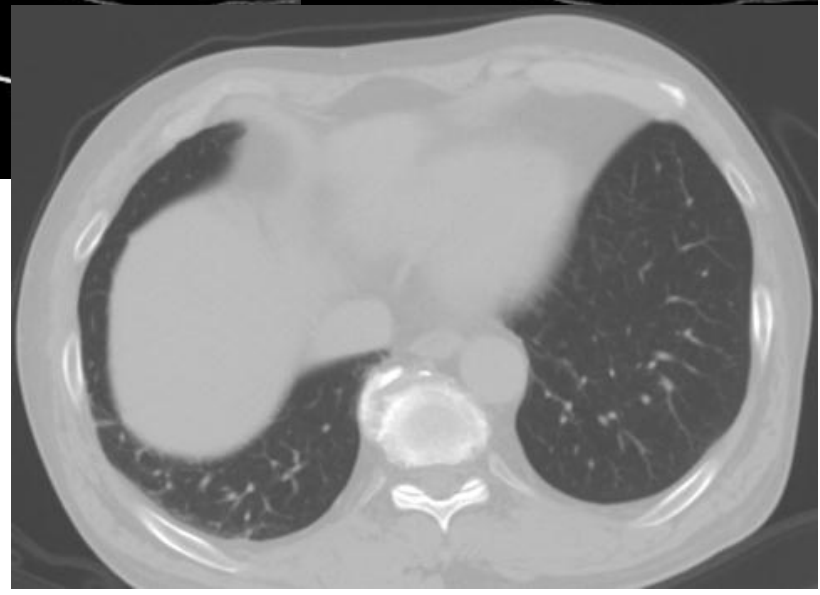

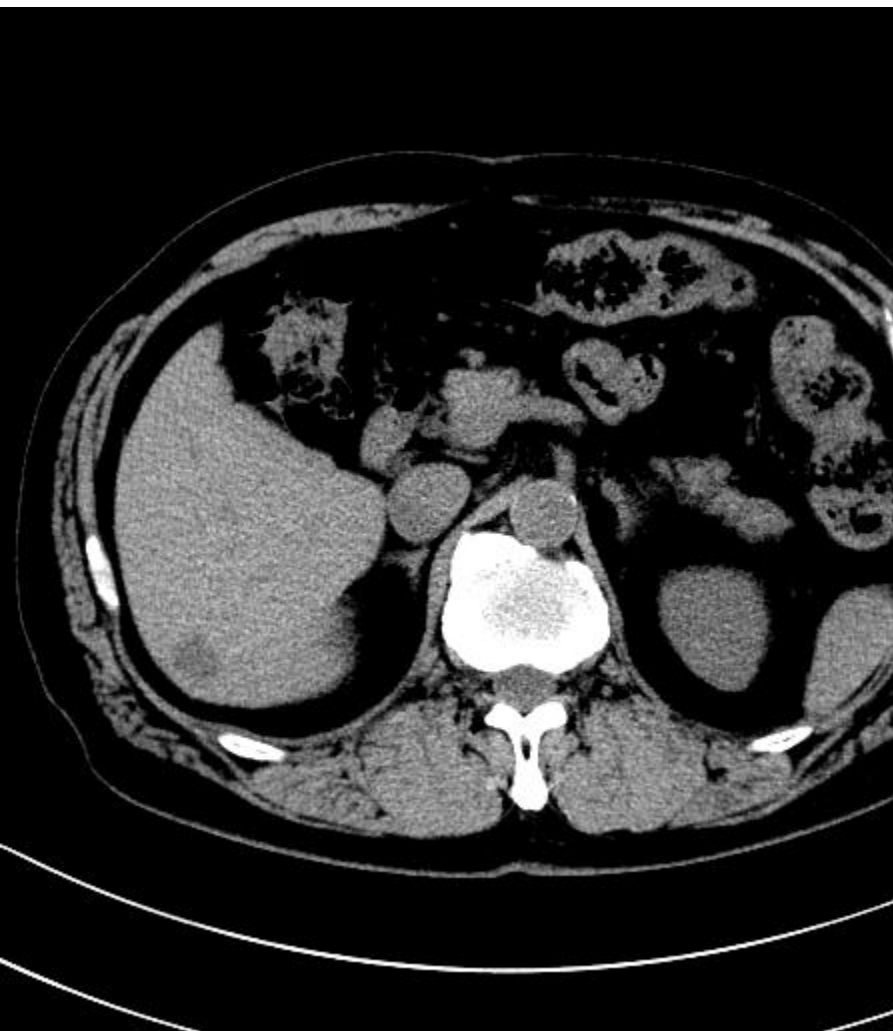

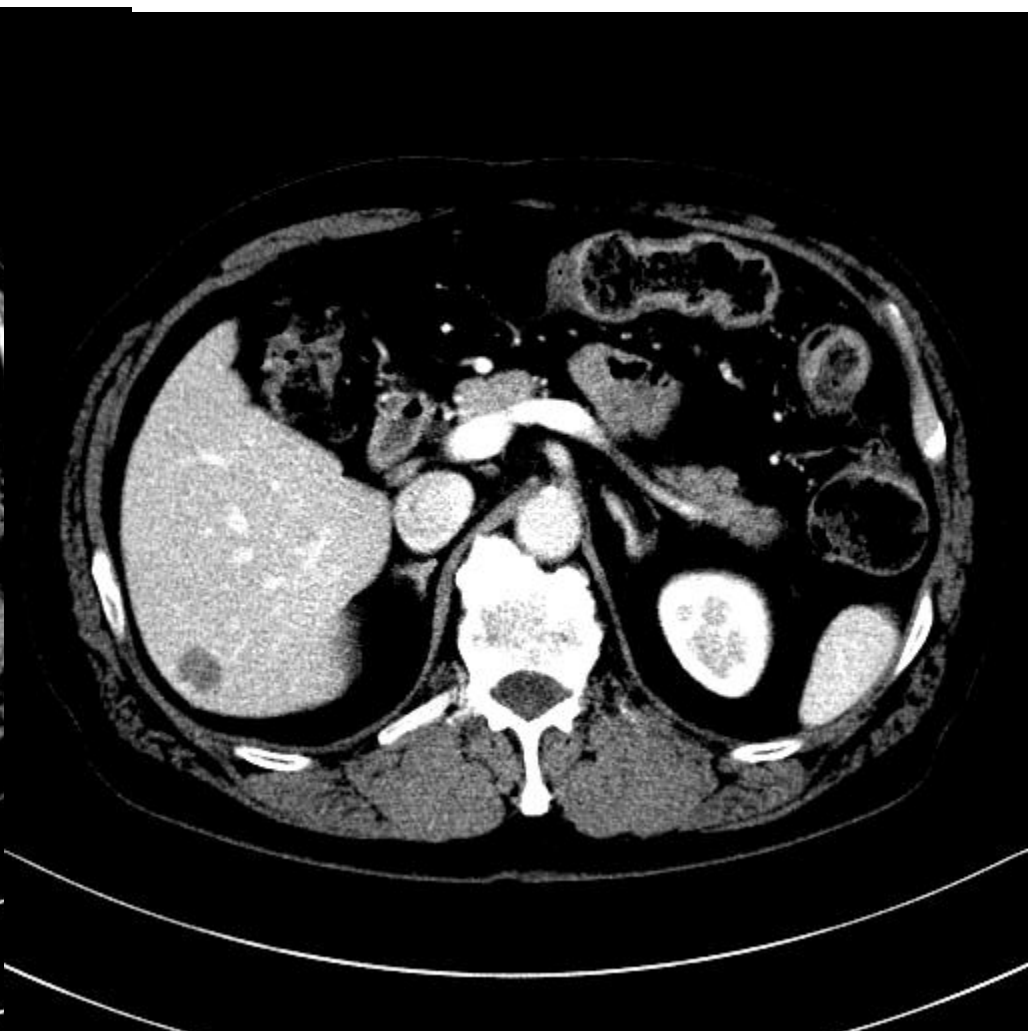

2013/02/05



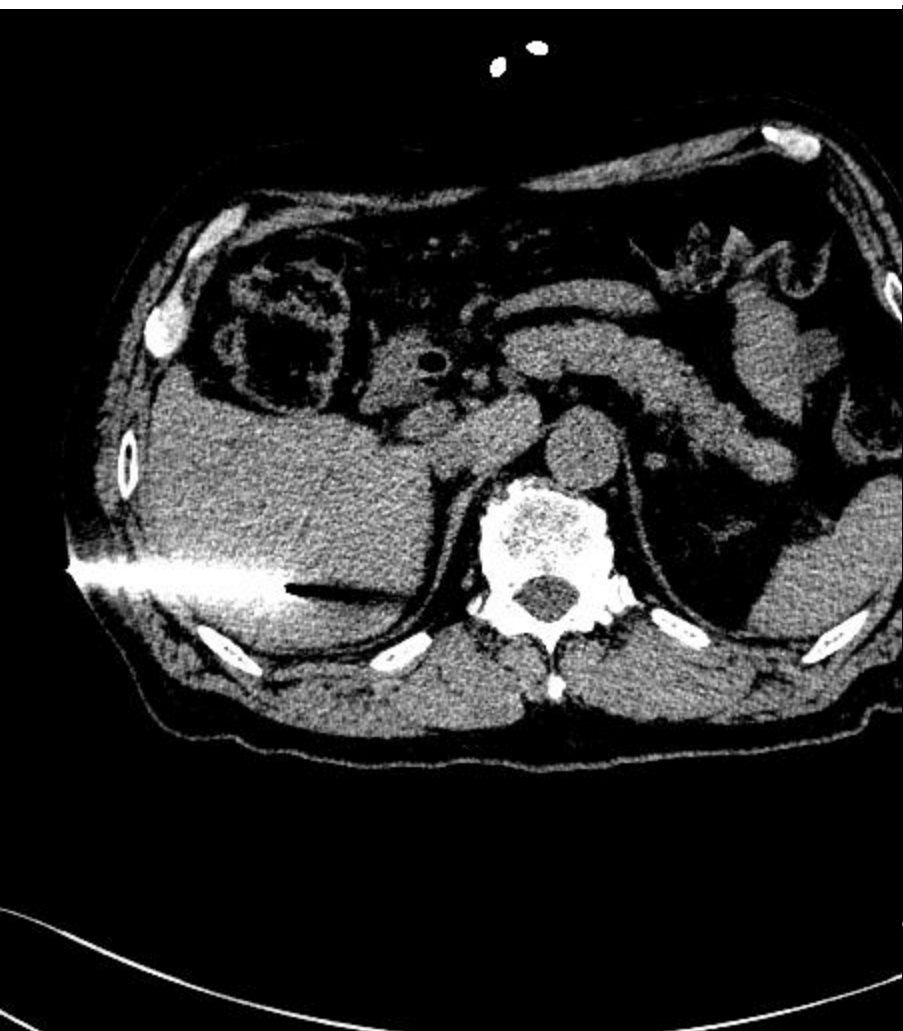

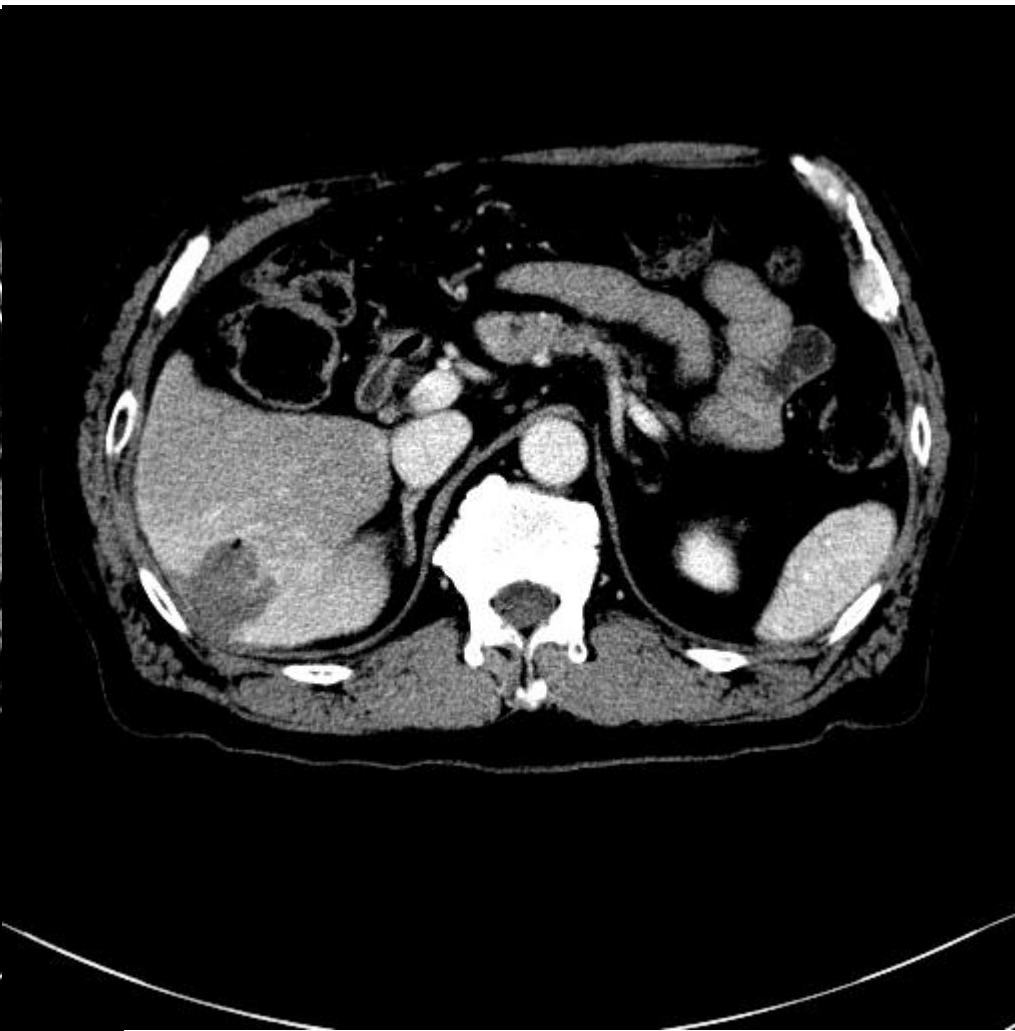

2013/02/27



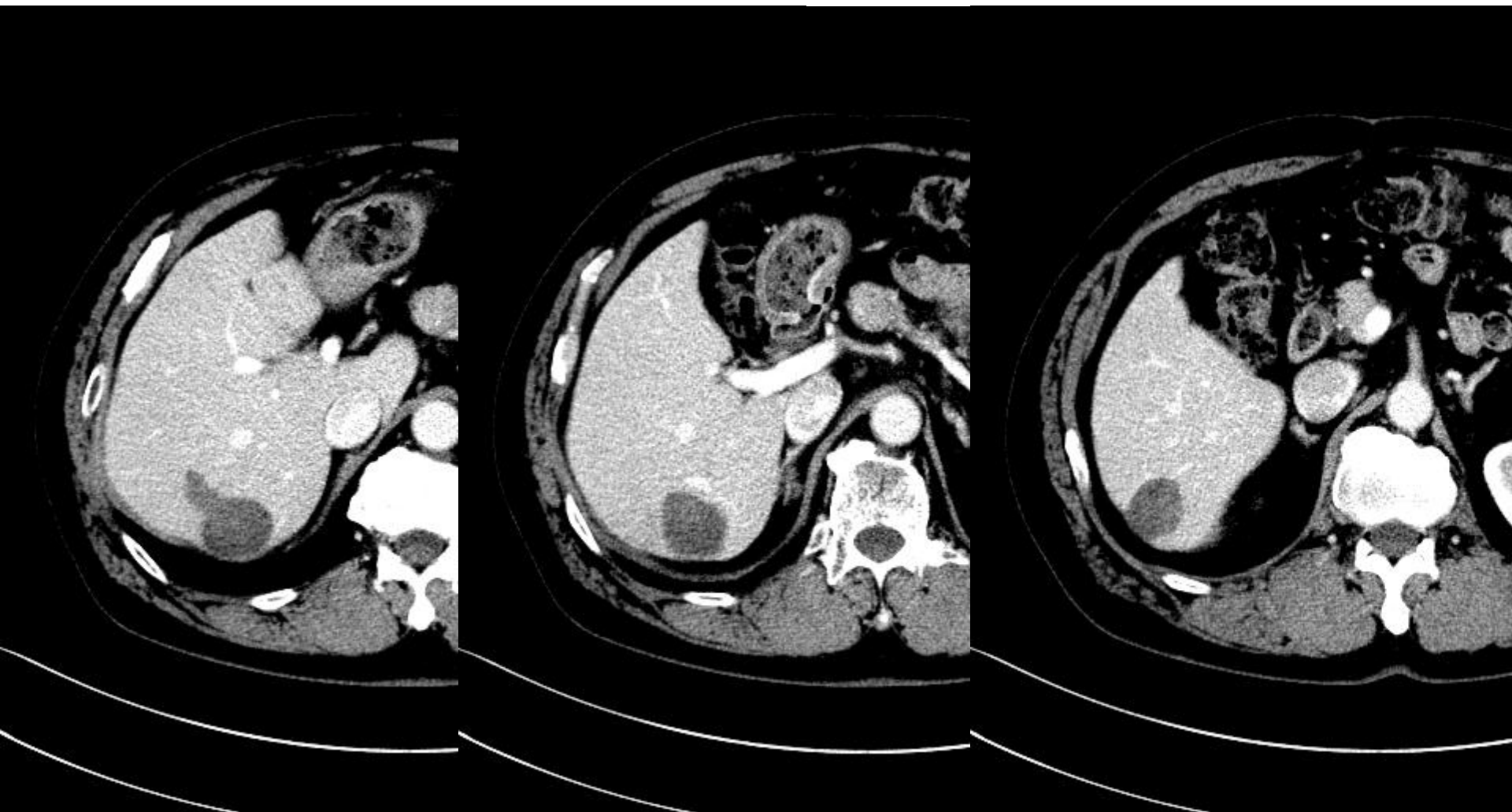

2013/04/09