仙腸関節炎に起因する腸腰筋 膿瘍

51y f

2013/01/07



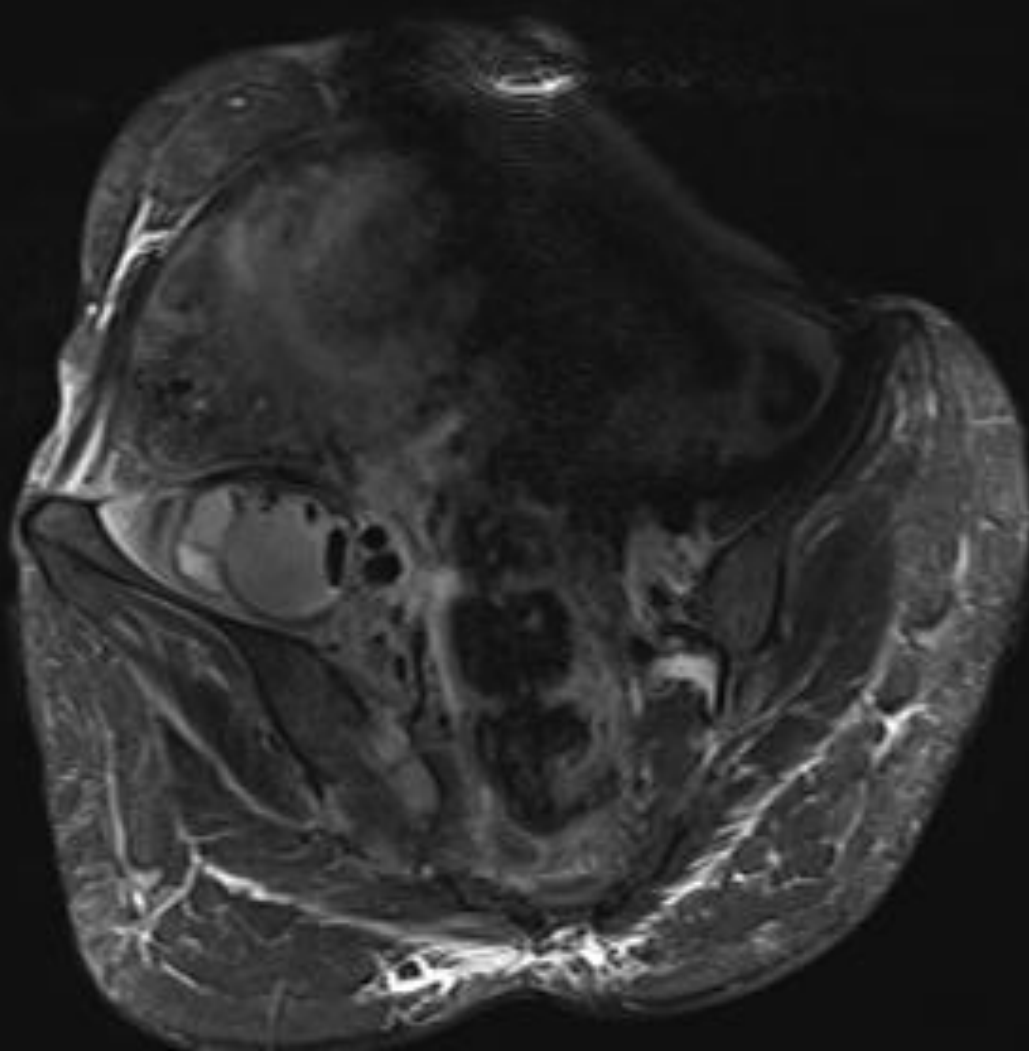

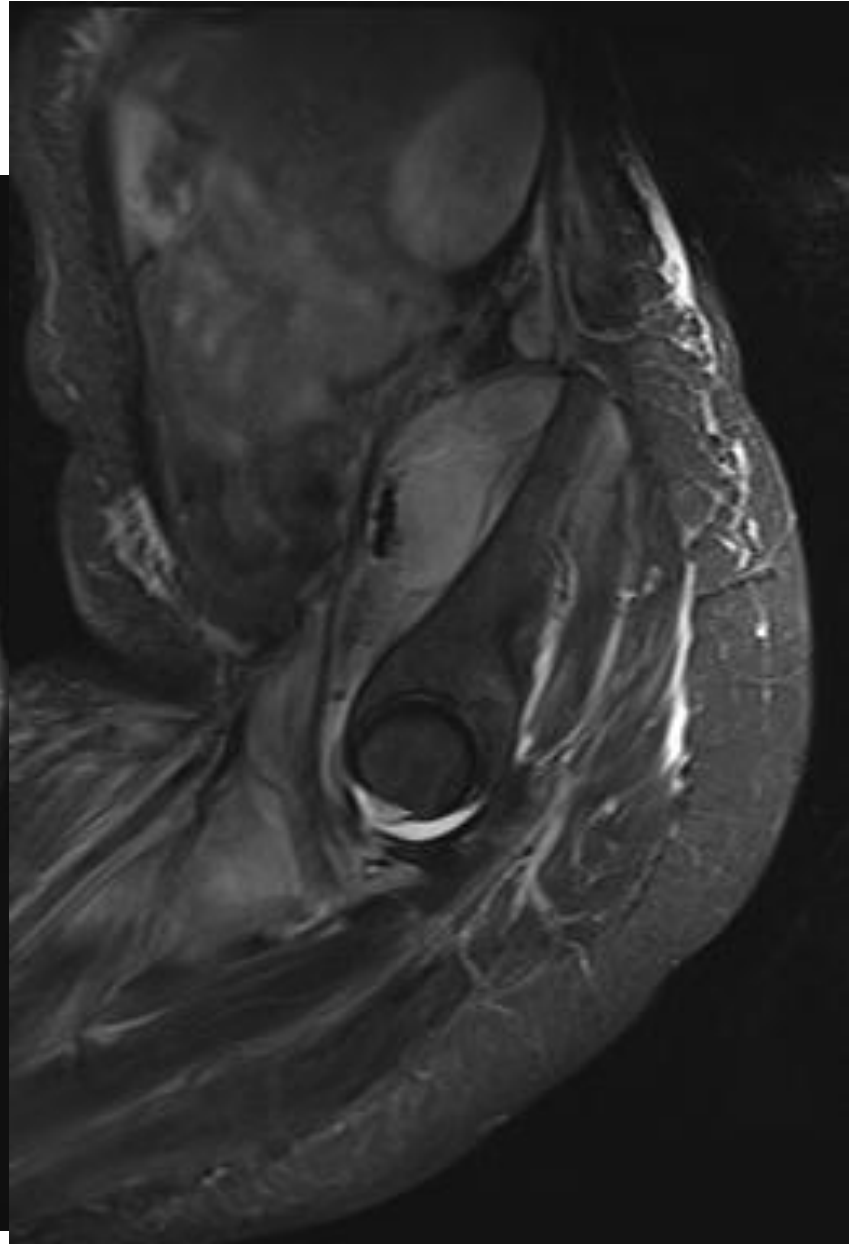

[検査目的] 転倒、右優位 股関節から大腿部痛 頸部骨折など精査

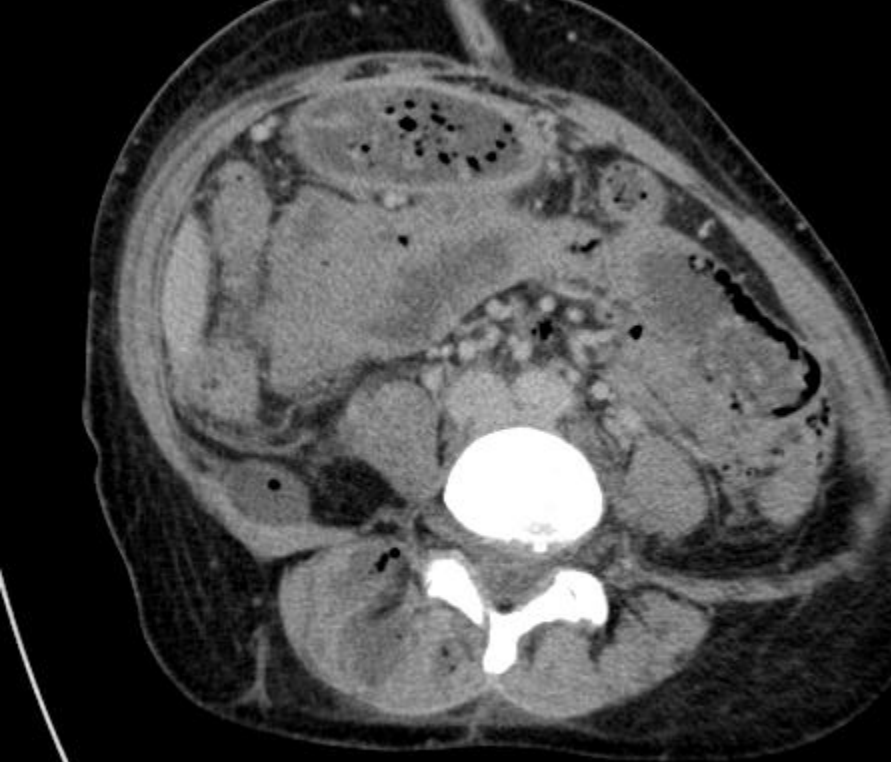

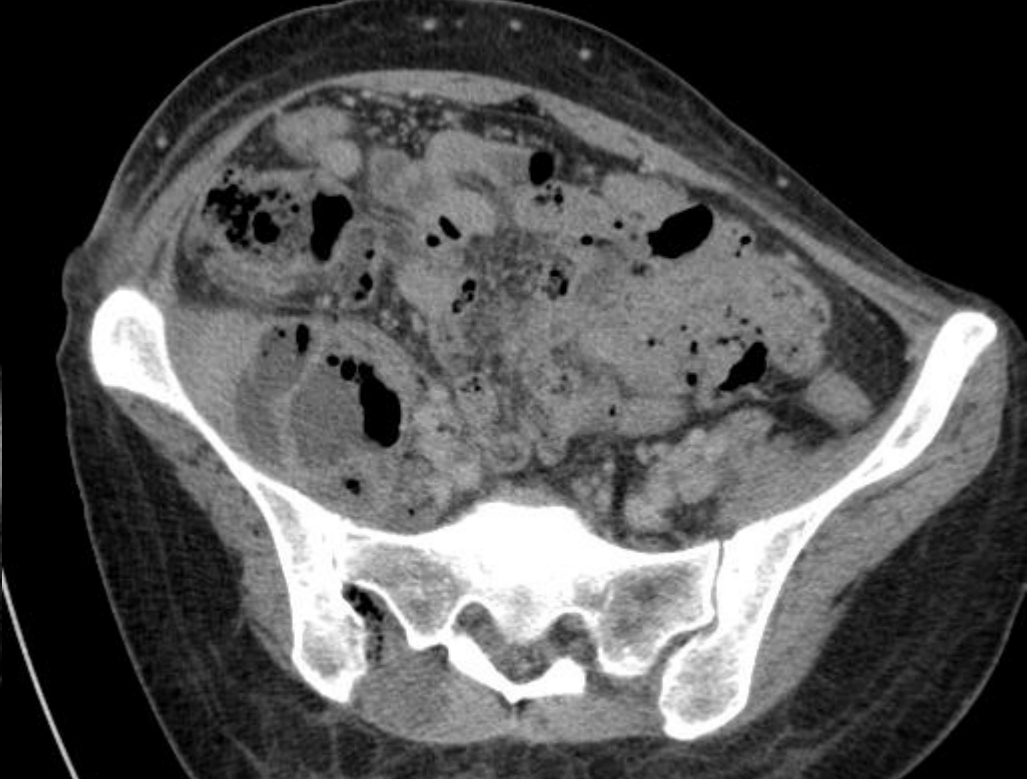

2013/01/08









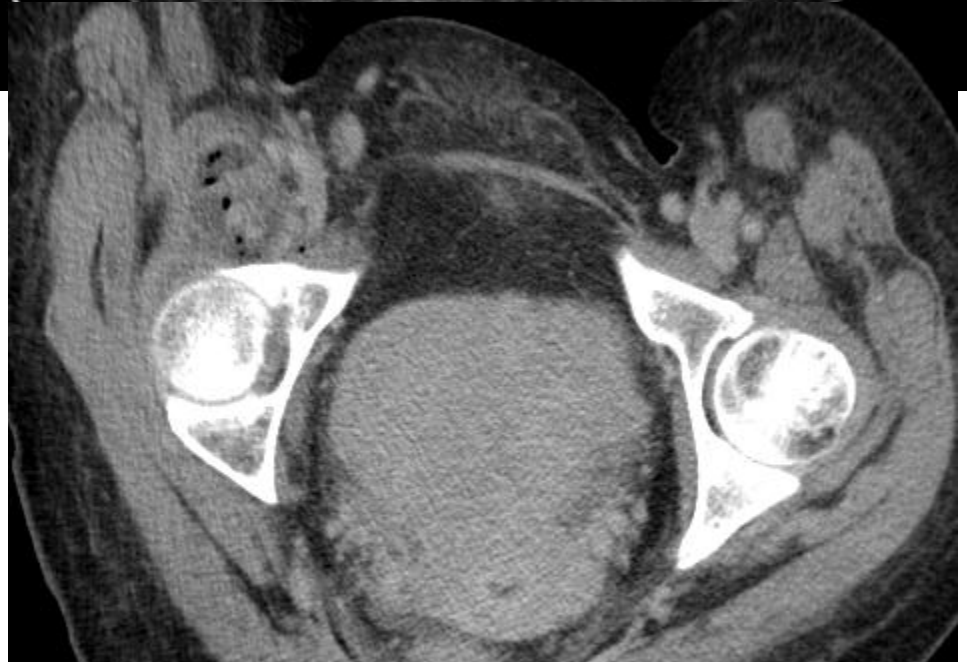

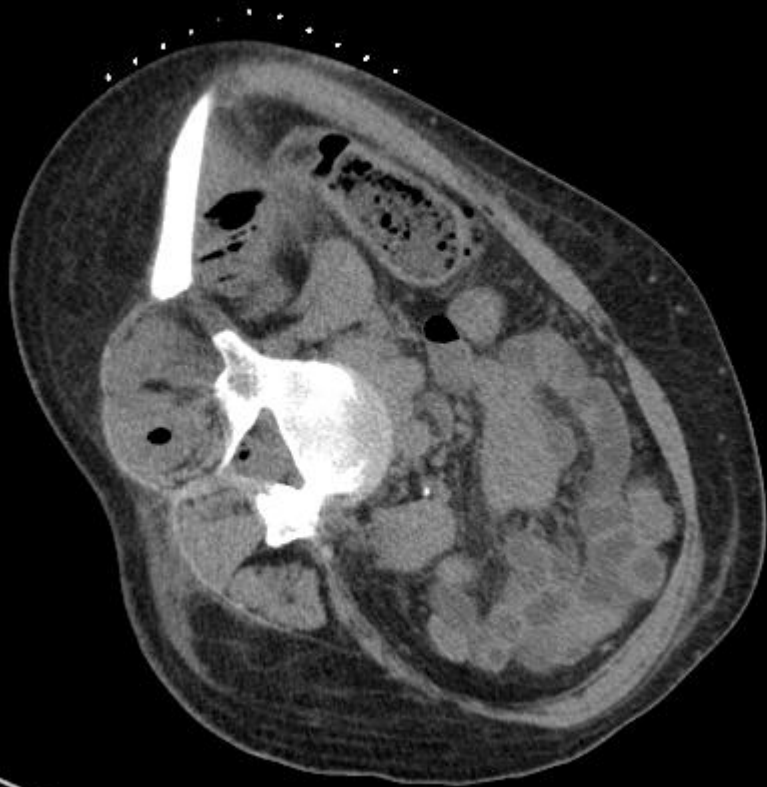

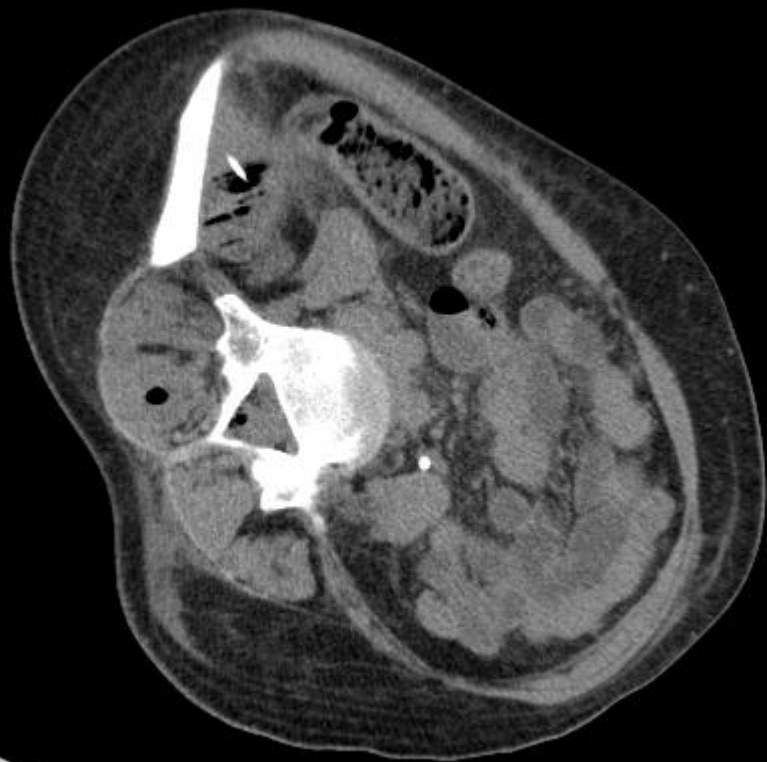

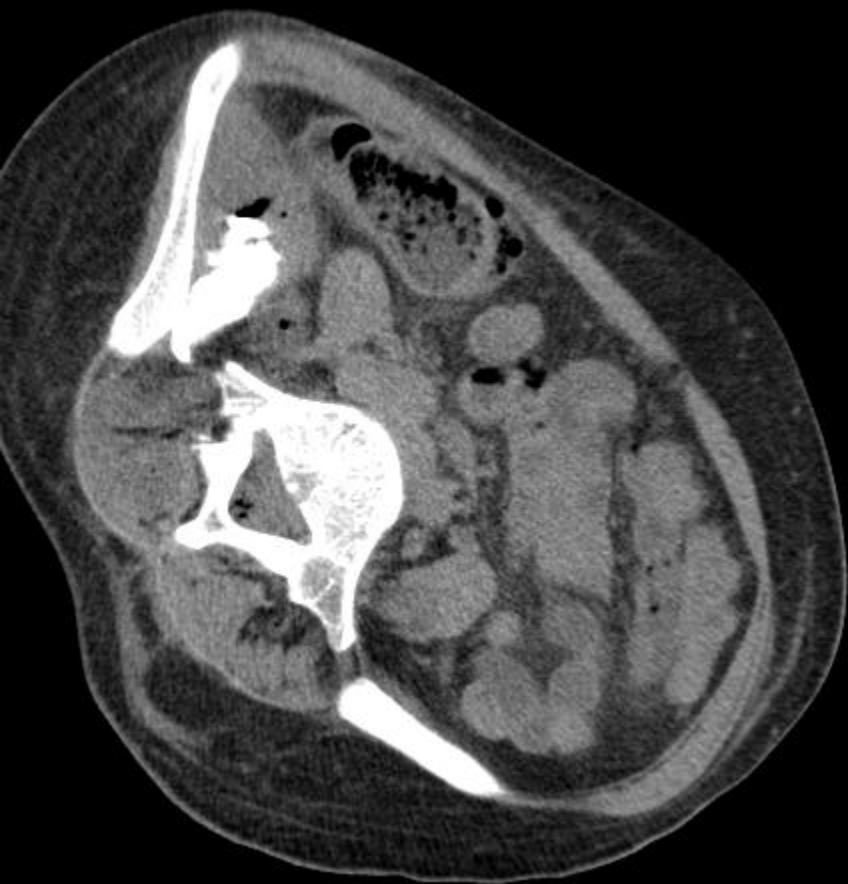

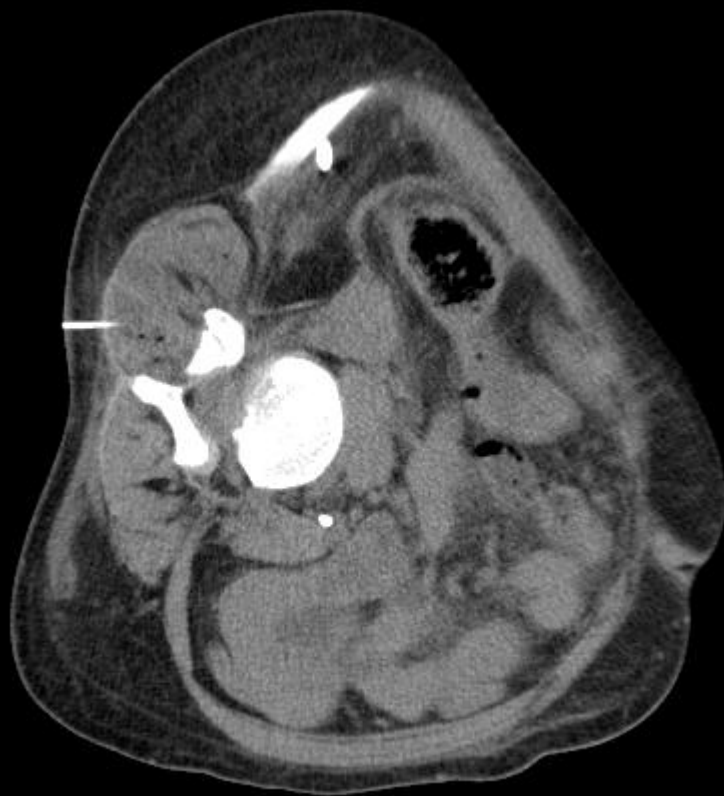

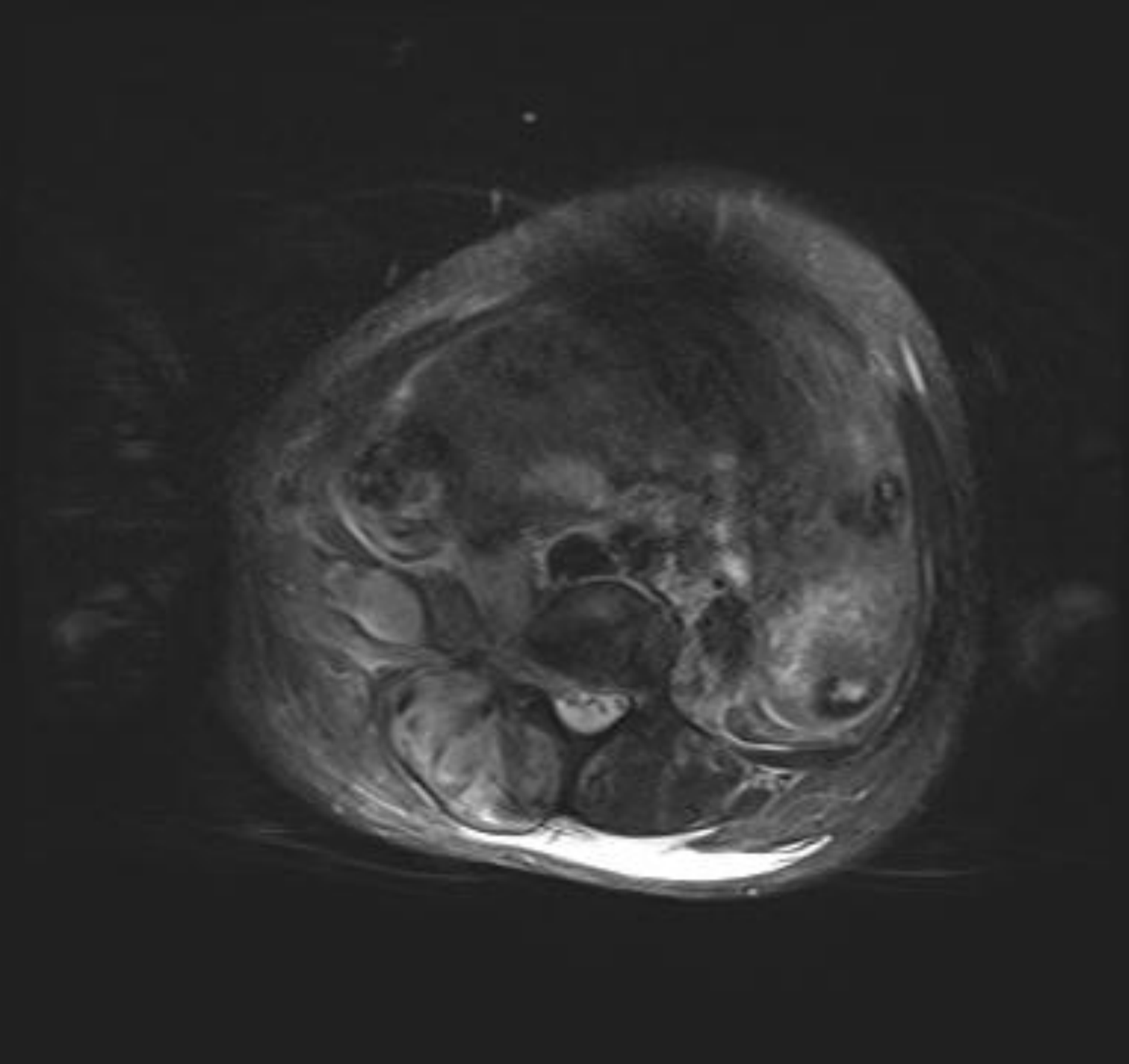

2013/01/11

Precision

MI: (

2

11L5
diffT8.0

45 fps

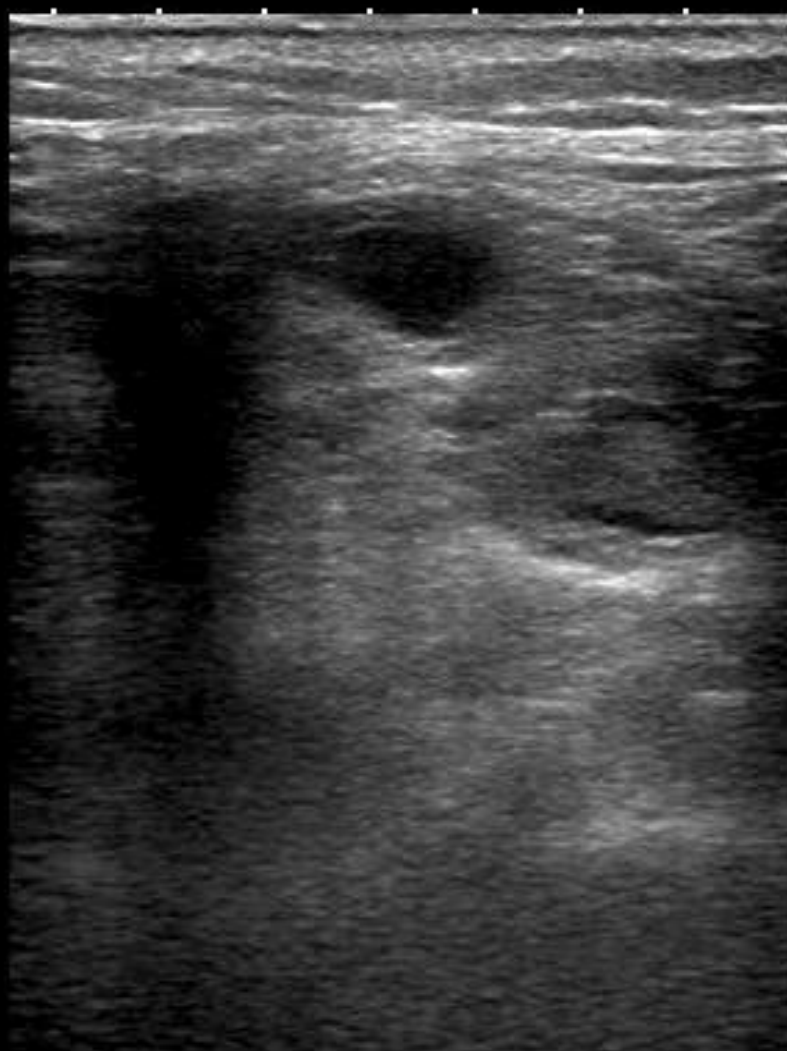

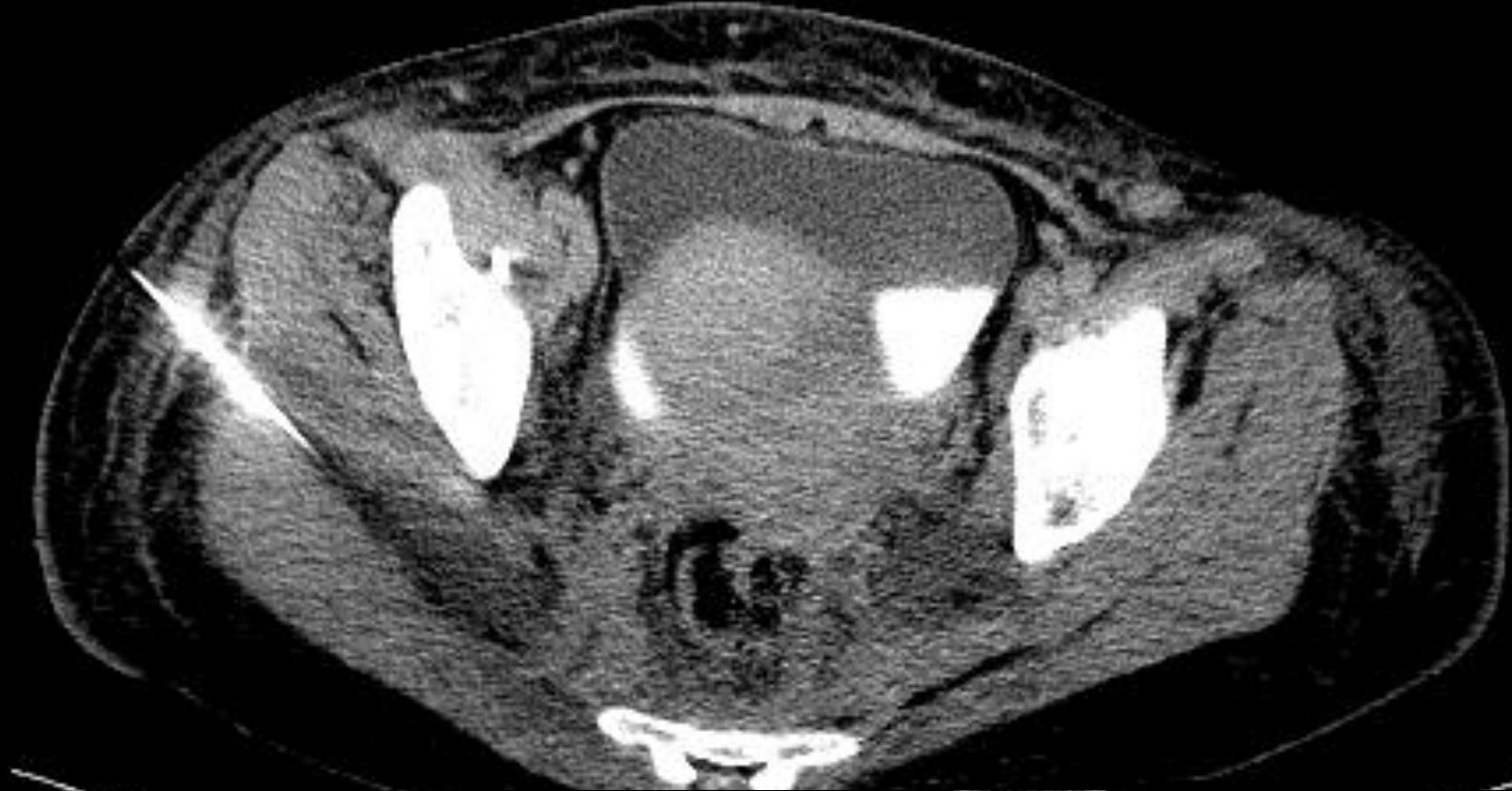

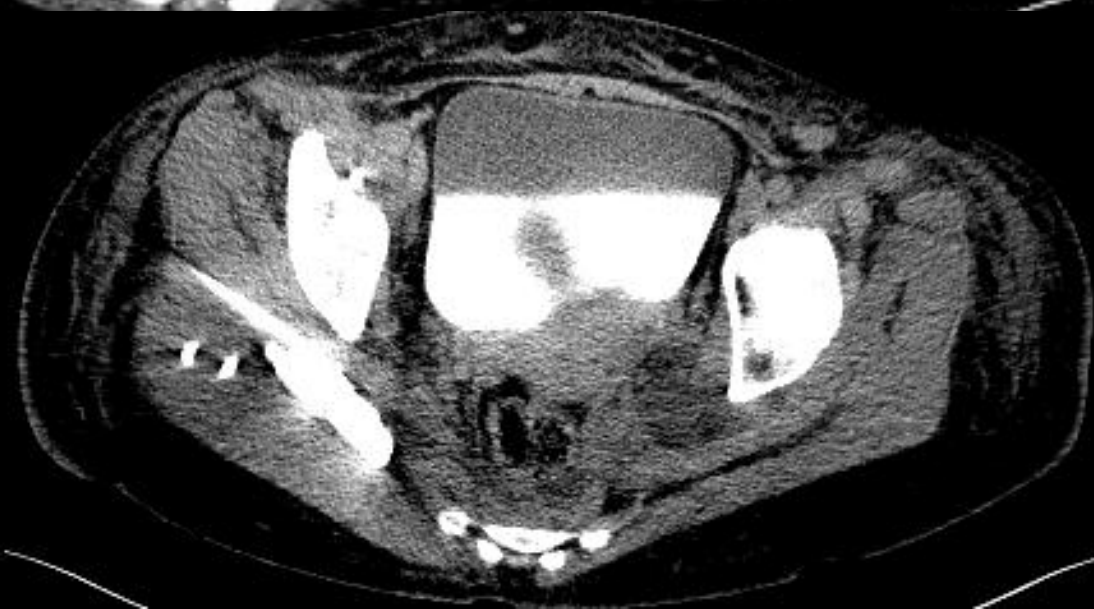

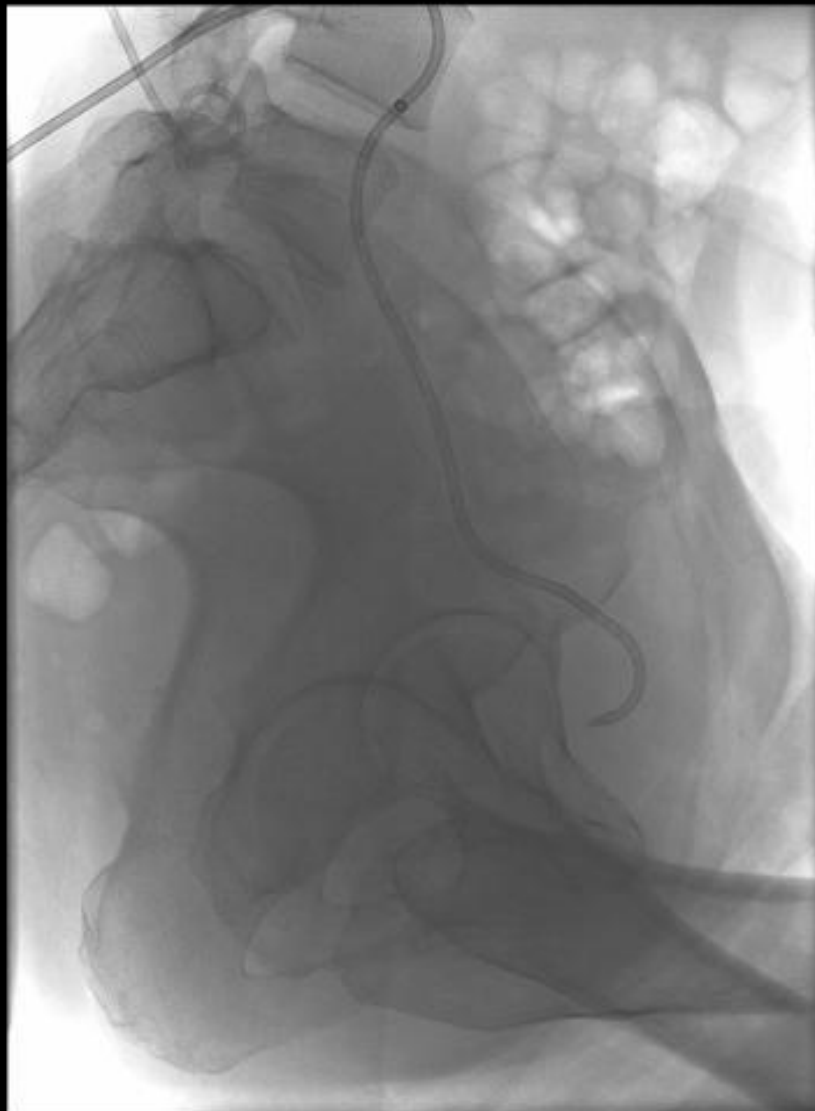

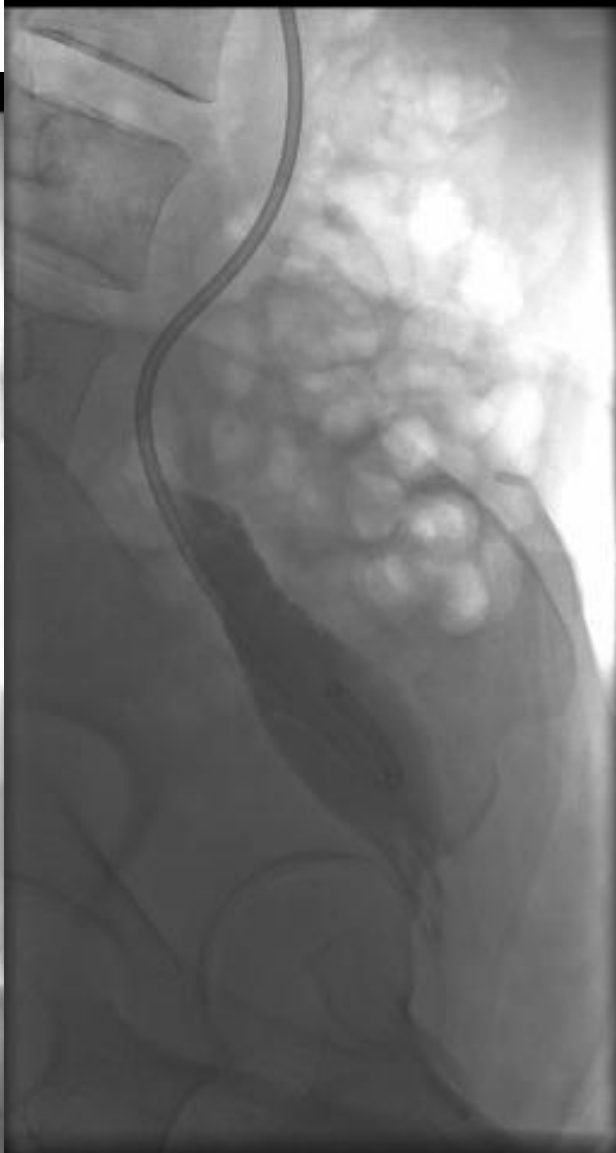

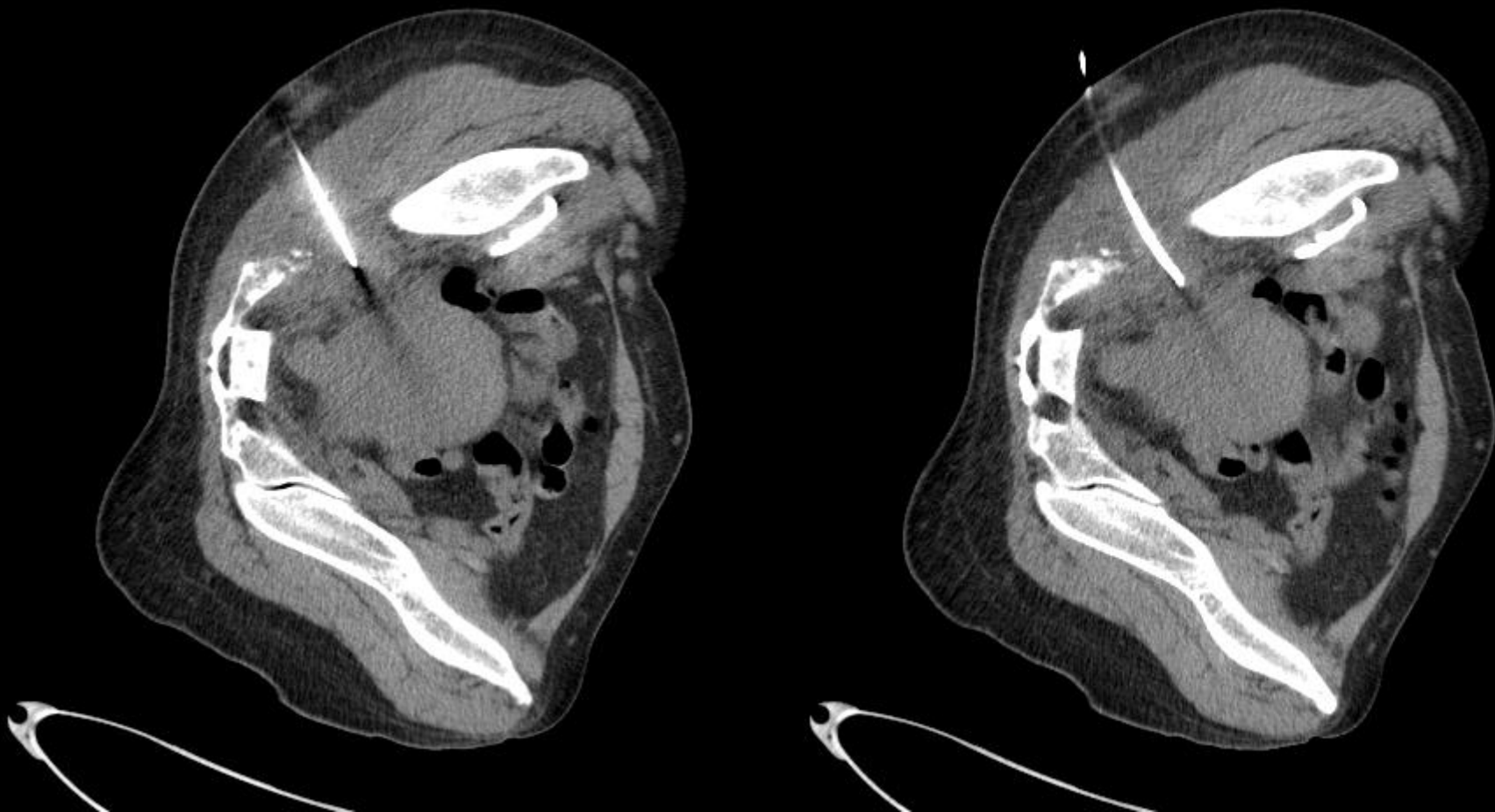

2013/02/14



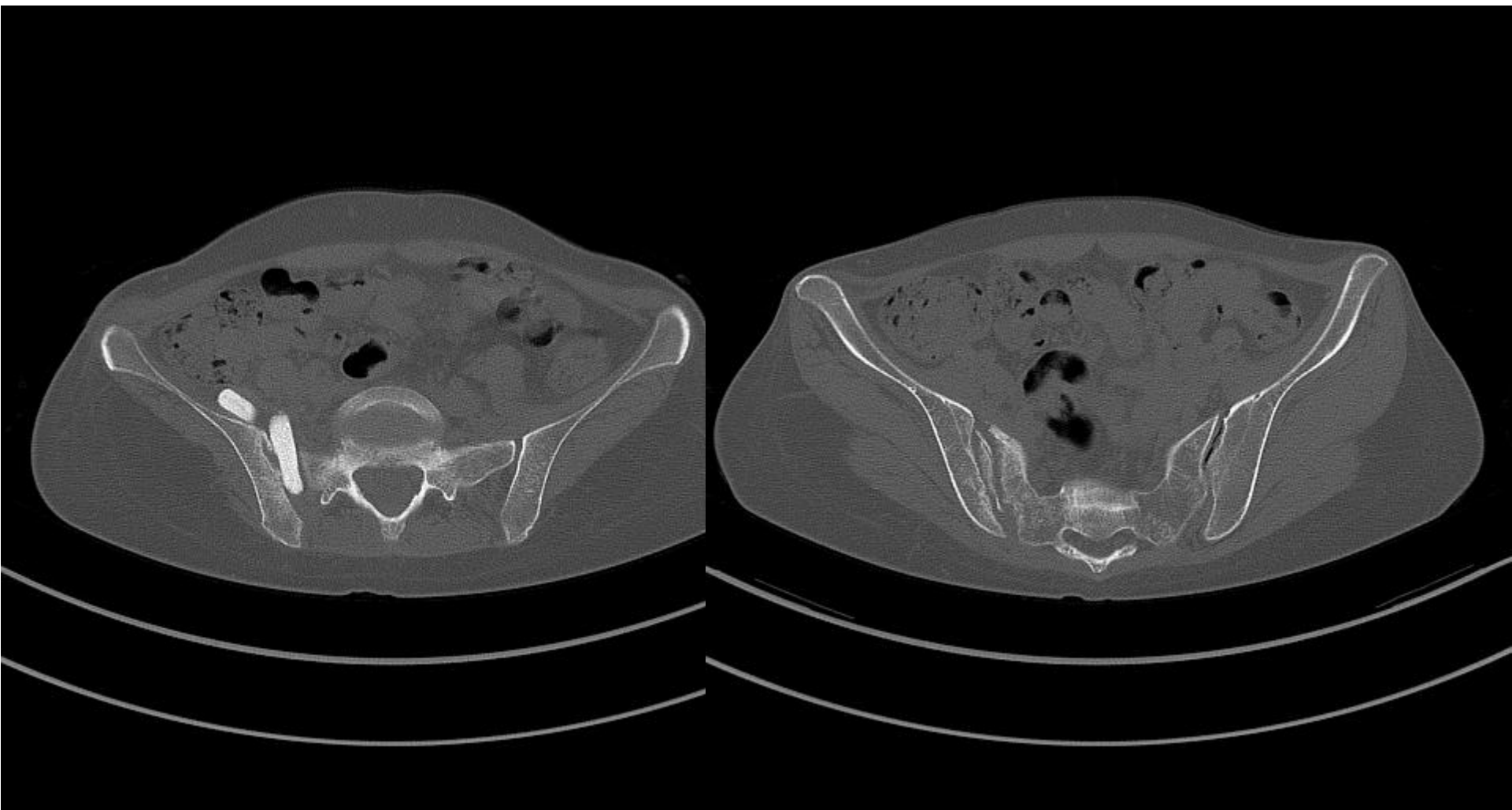

搔爬 抗生剤含有セメント2個留置



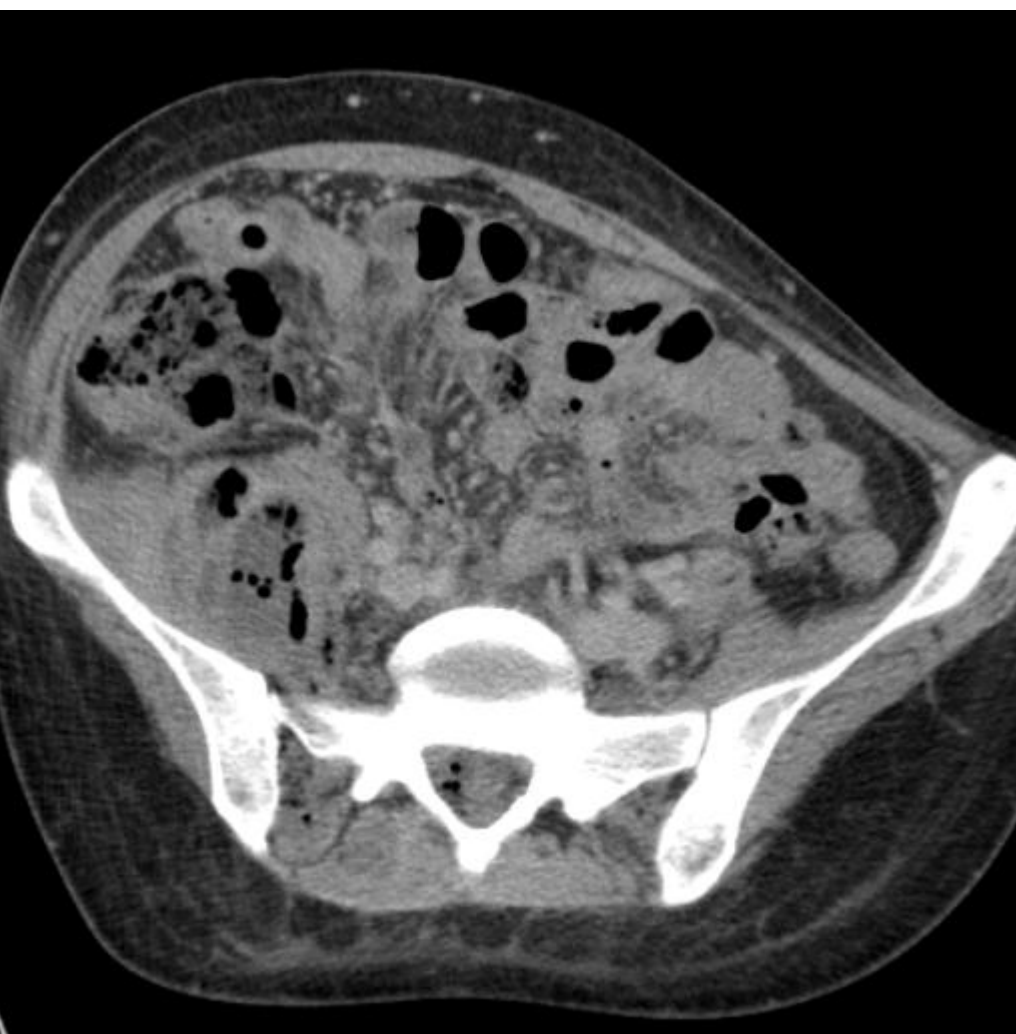

2013/01/08



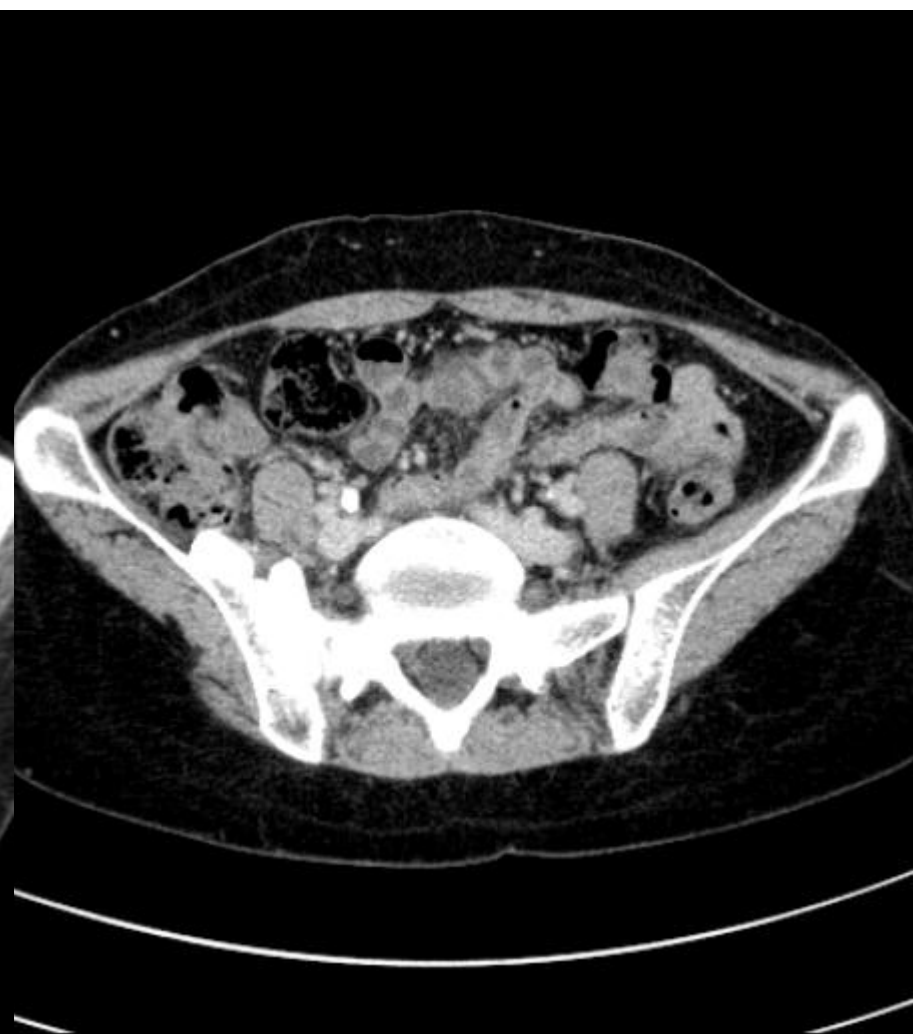

2014/03/24