# 子宮仮性動脈瘤 23F

- 2013/02/27 前医で流産手術
- TVSで約7cm大の左卵巢腫瘍(子宮内膜症性嚢胞または粘液性腫瘍)が描出される。壁在結節はない。第1子妊娠前の月経(2011/10/16)が最終
- 2013/03/22 MR: 内膜ポリープ、遺残内容
- 2013/04/04 VUS: 血流あり  
CT

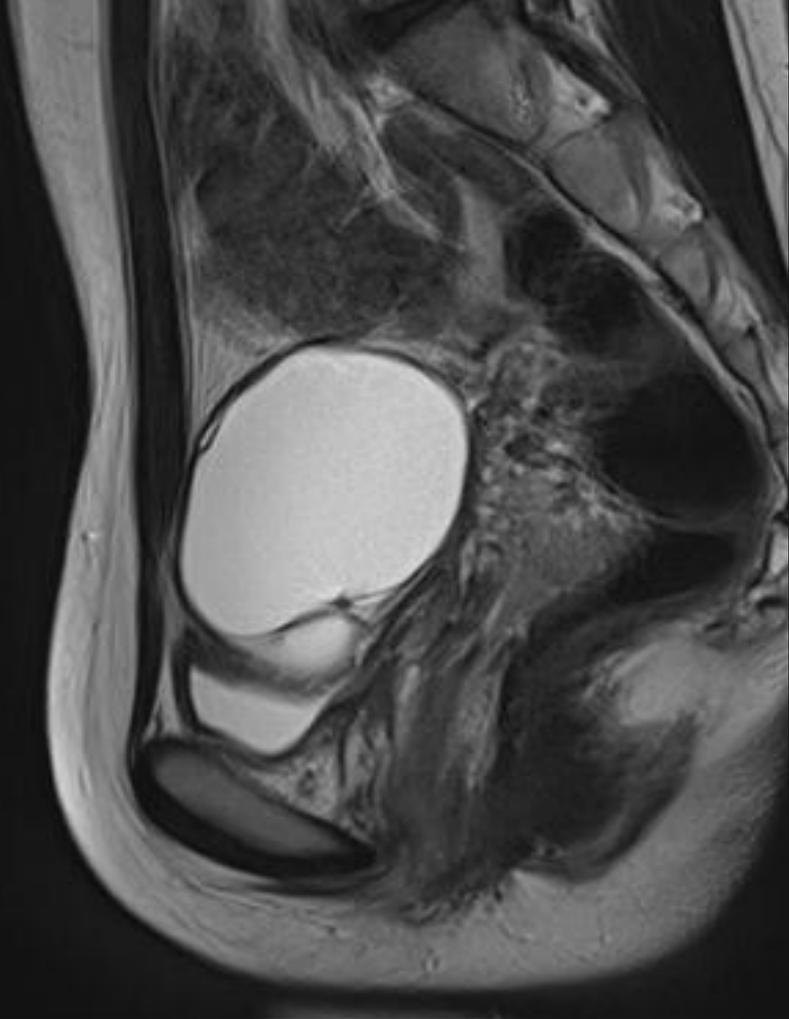

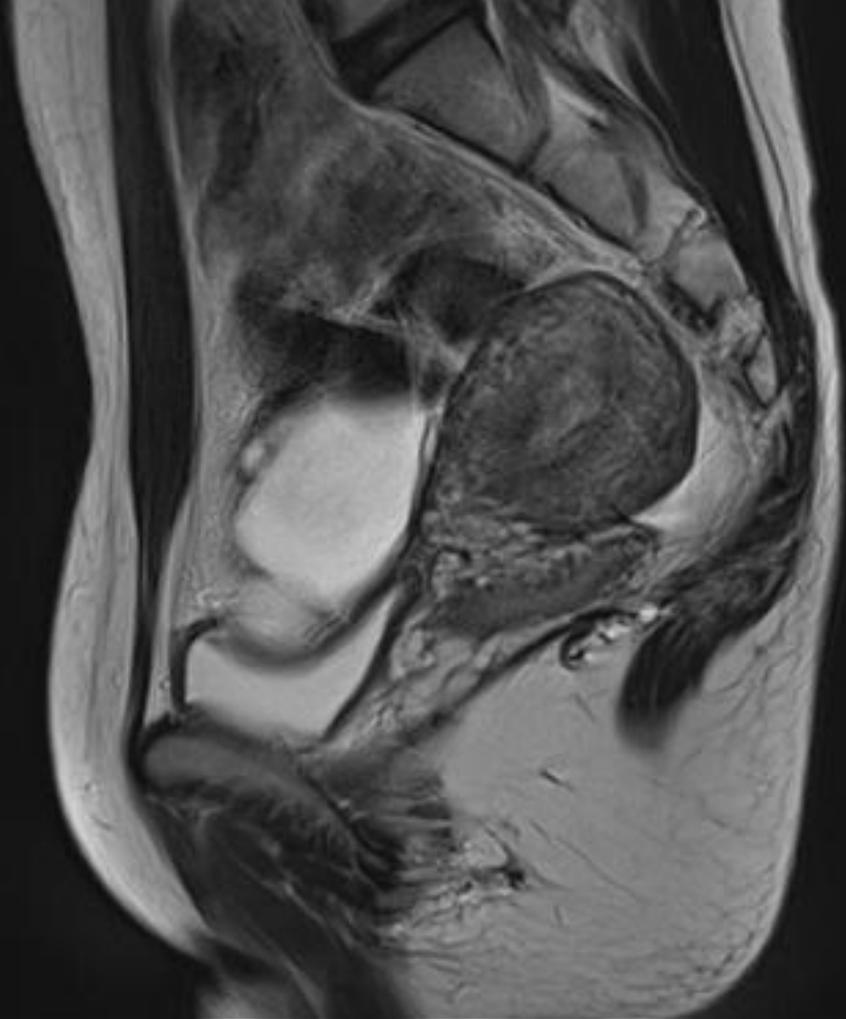

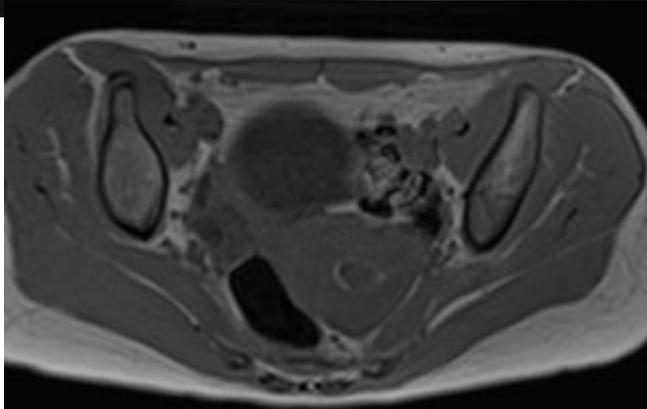

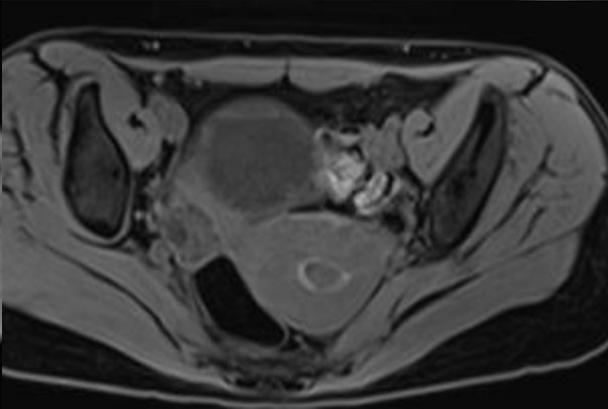

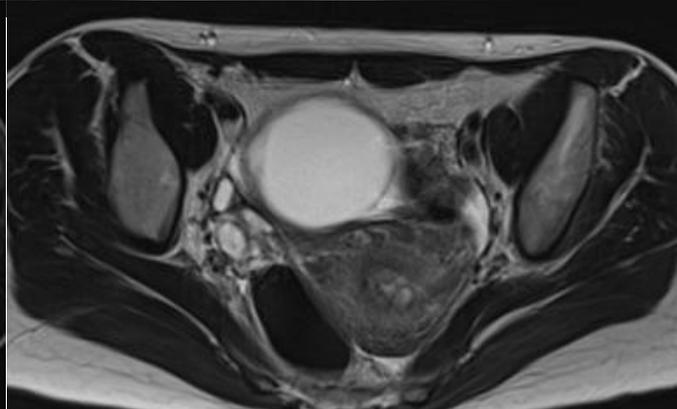

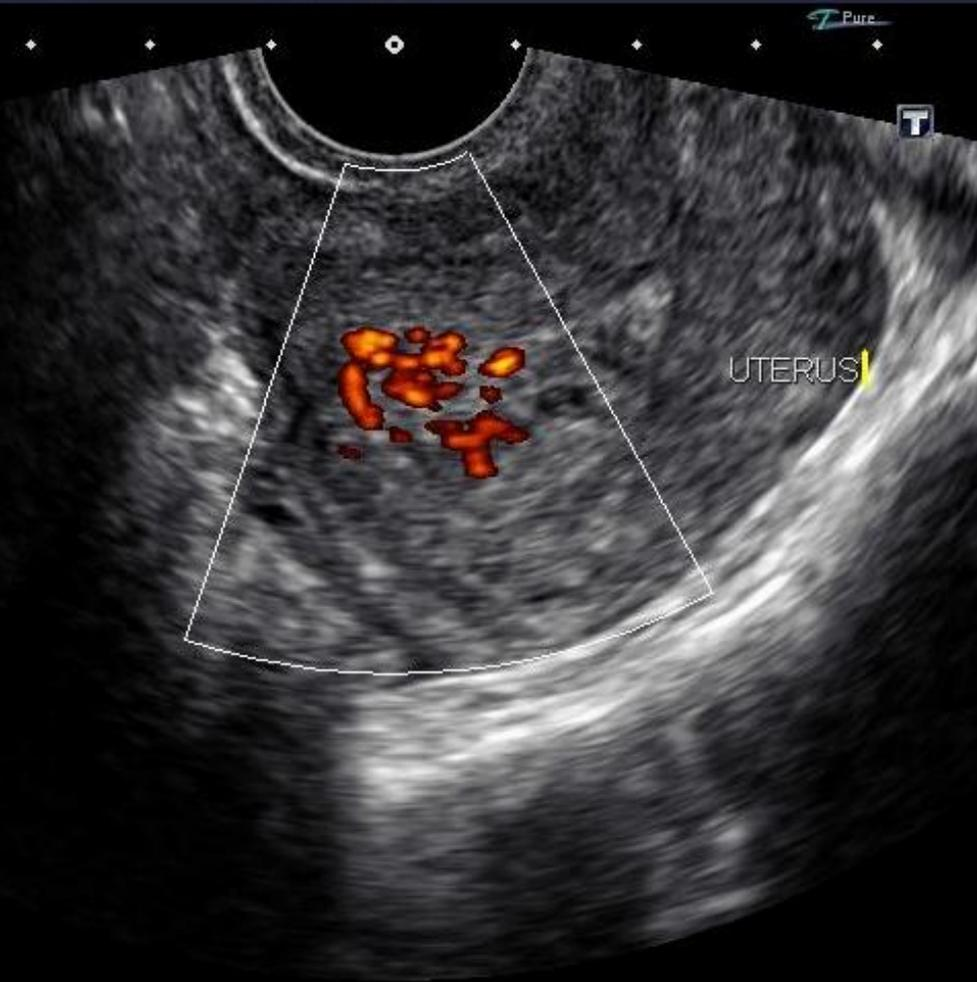

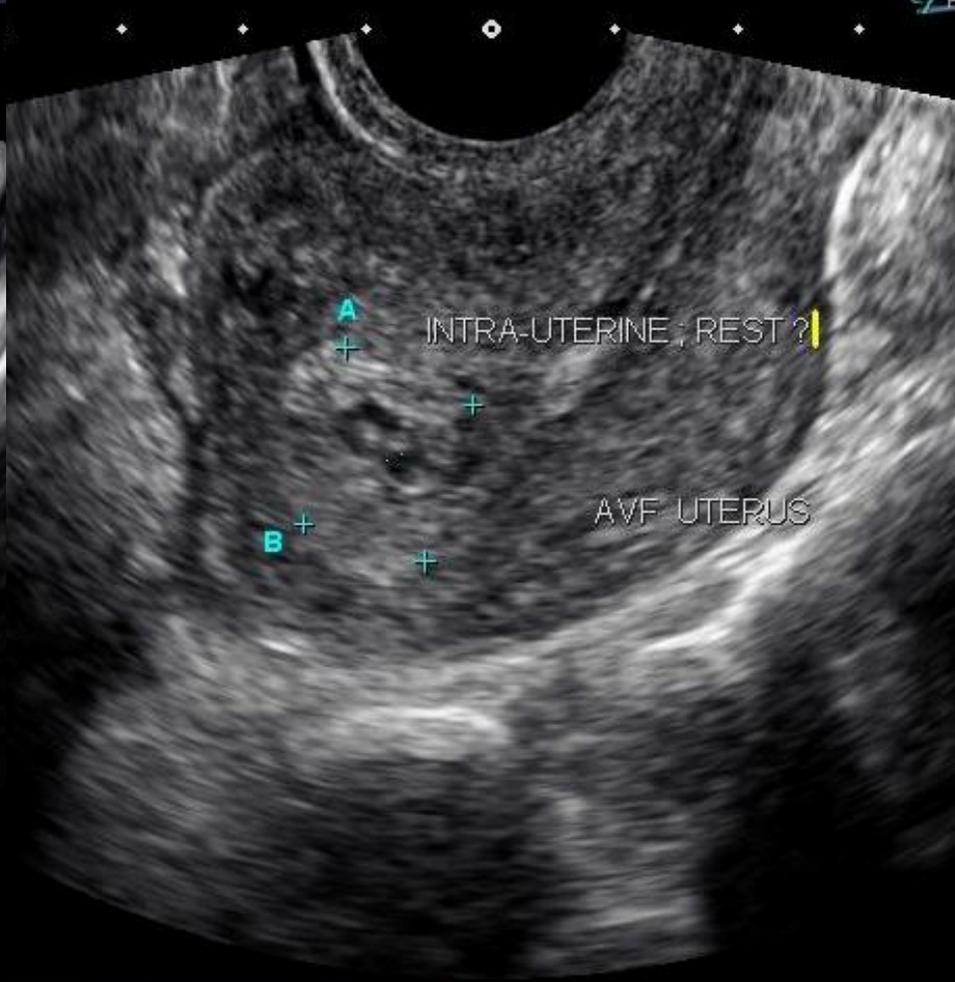

#127 m Dist B 16.9mm









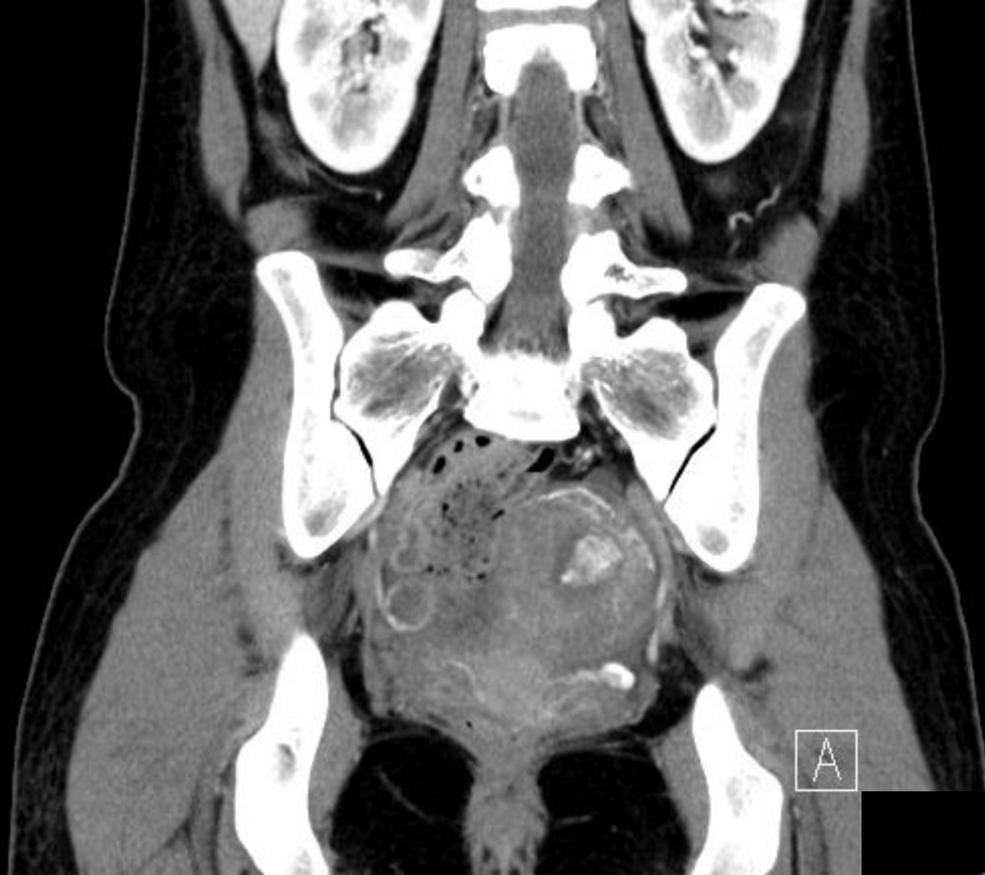

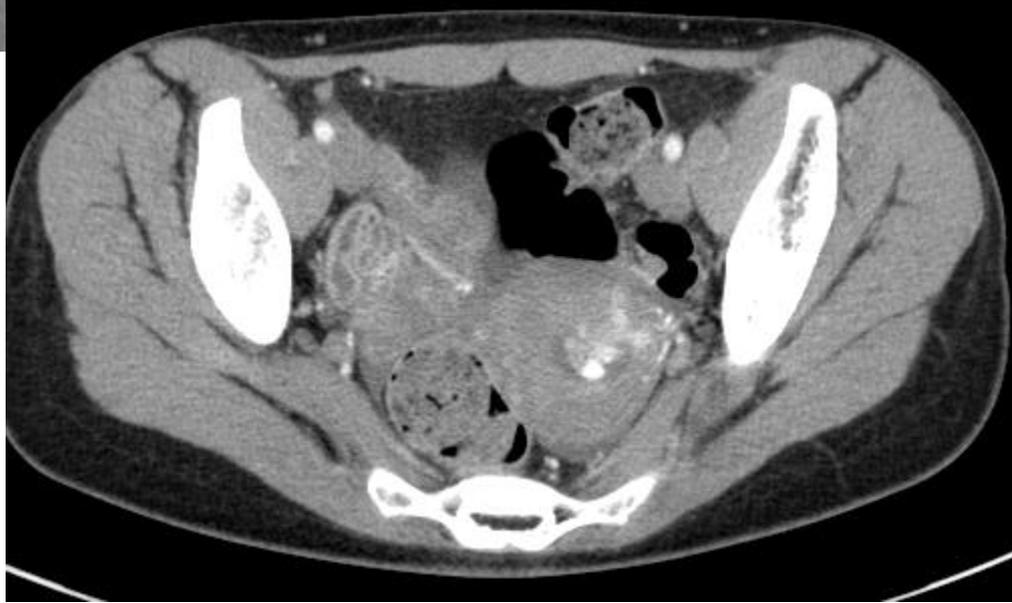

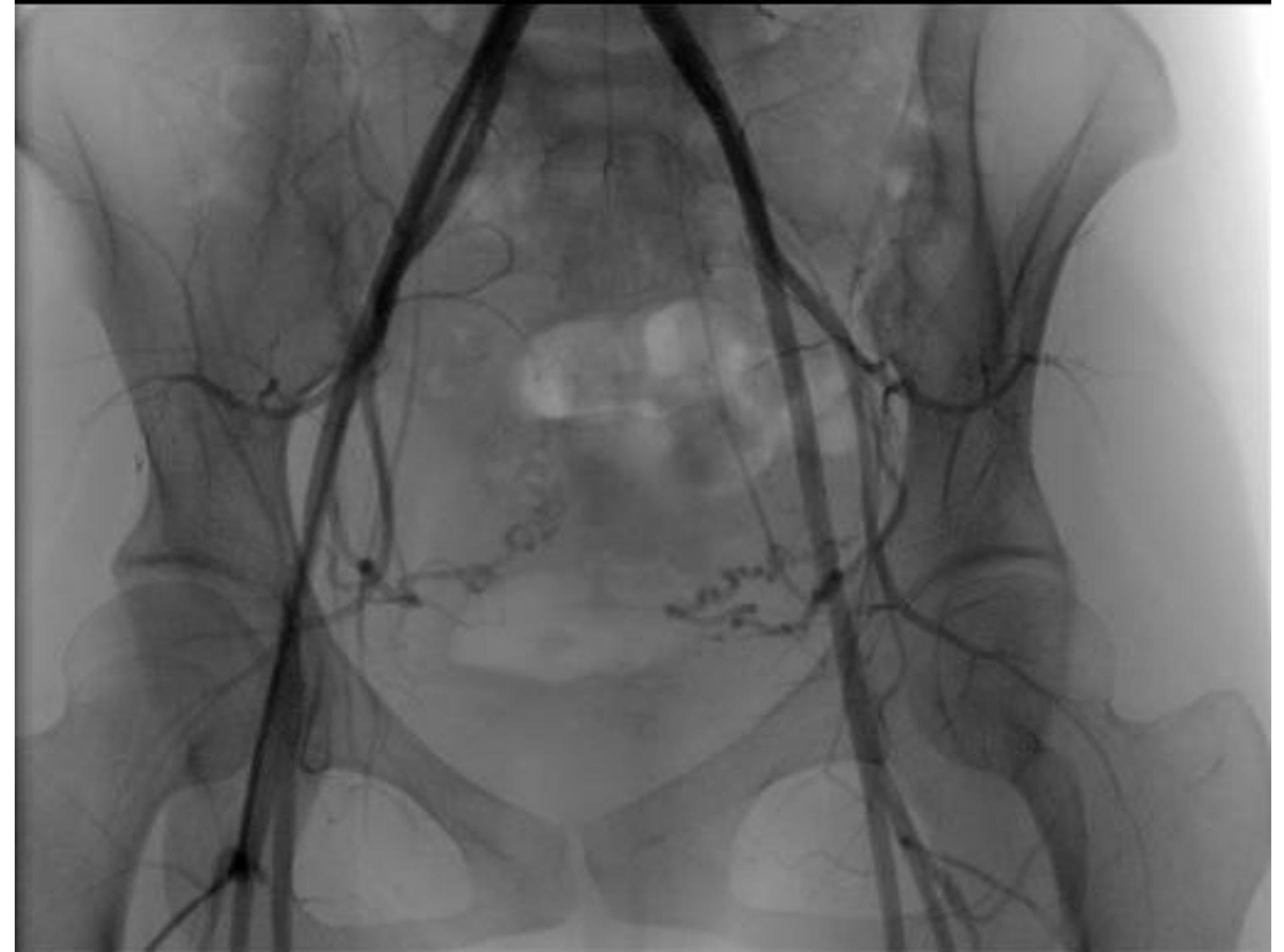

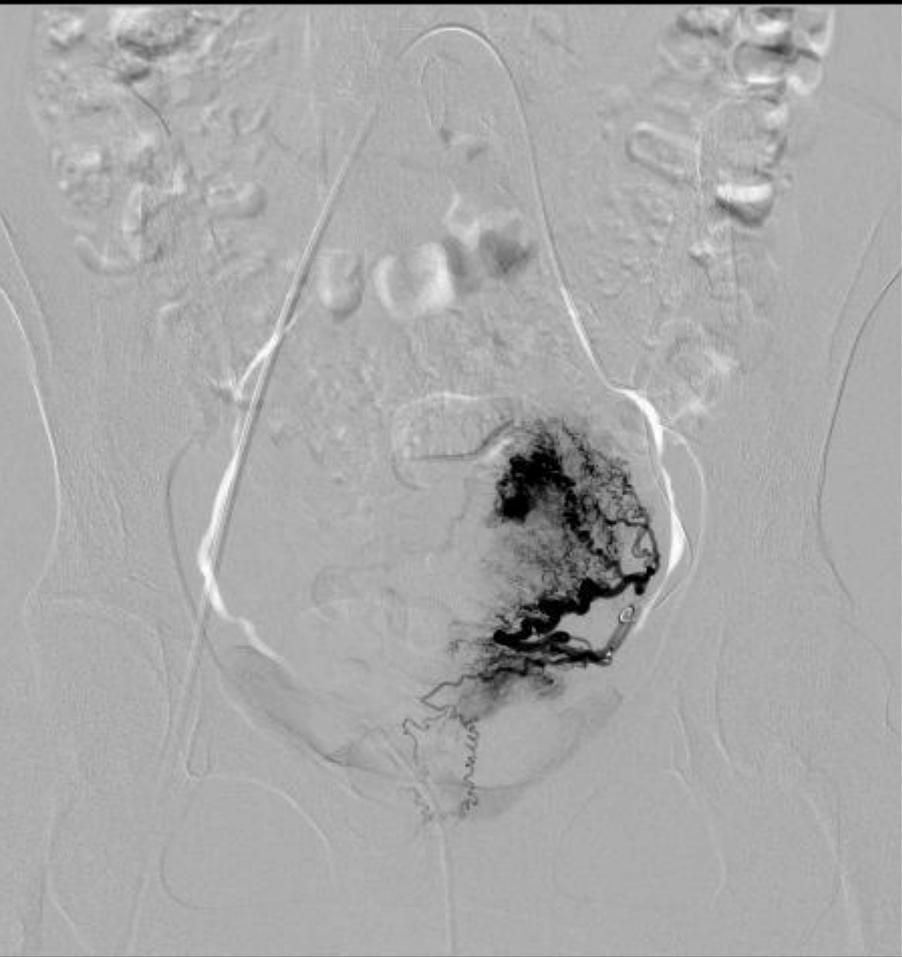

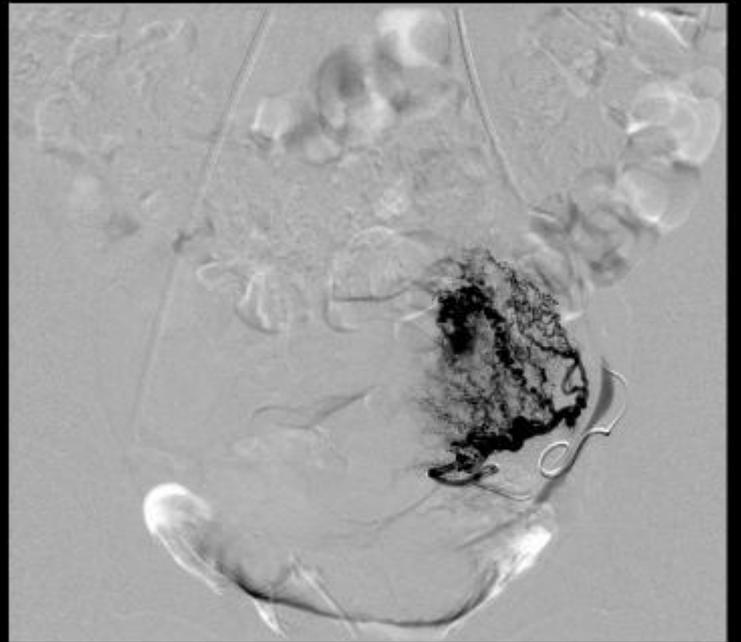

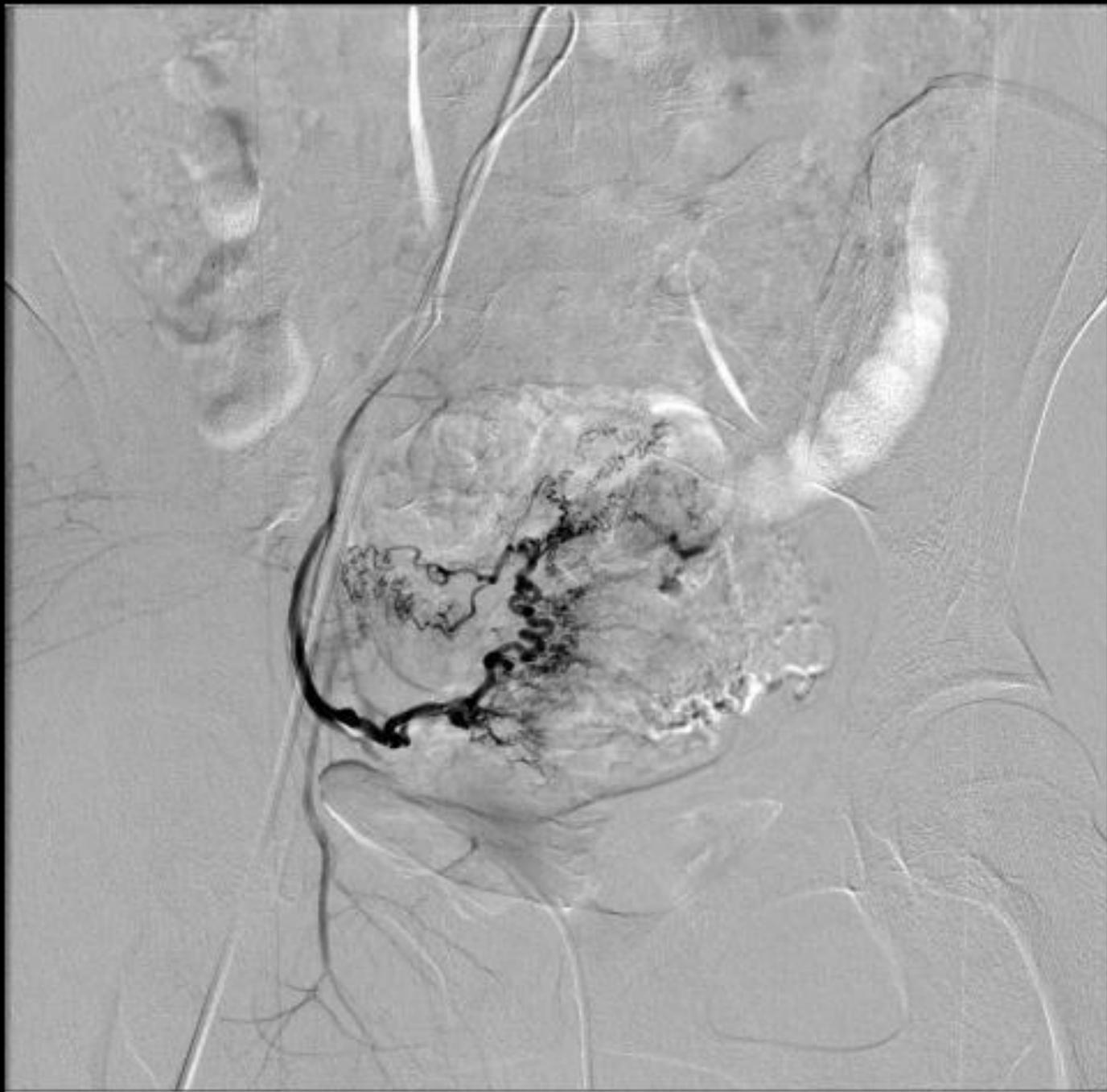

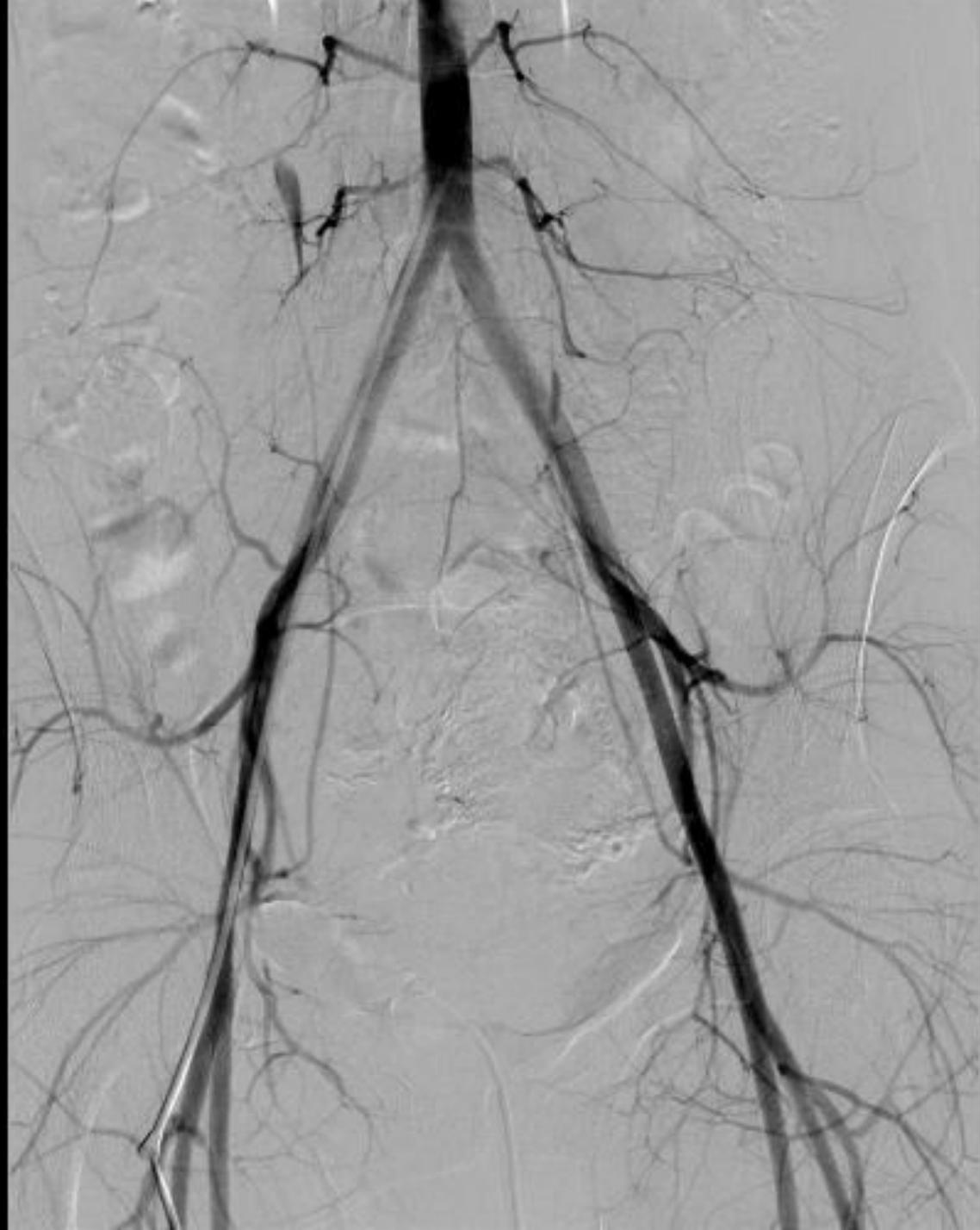

8.26



T Pure

P100%



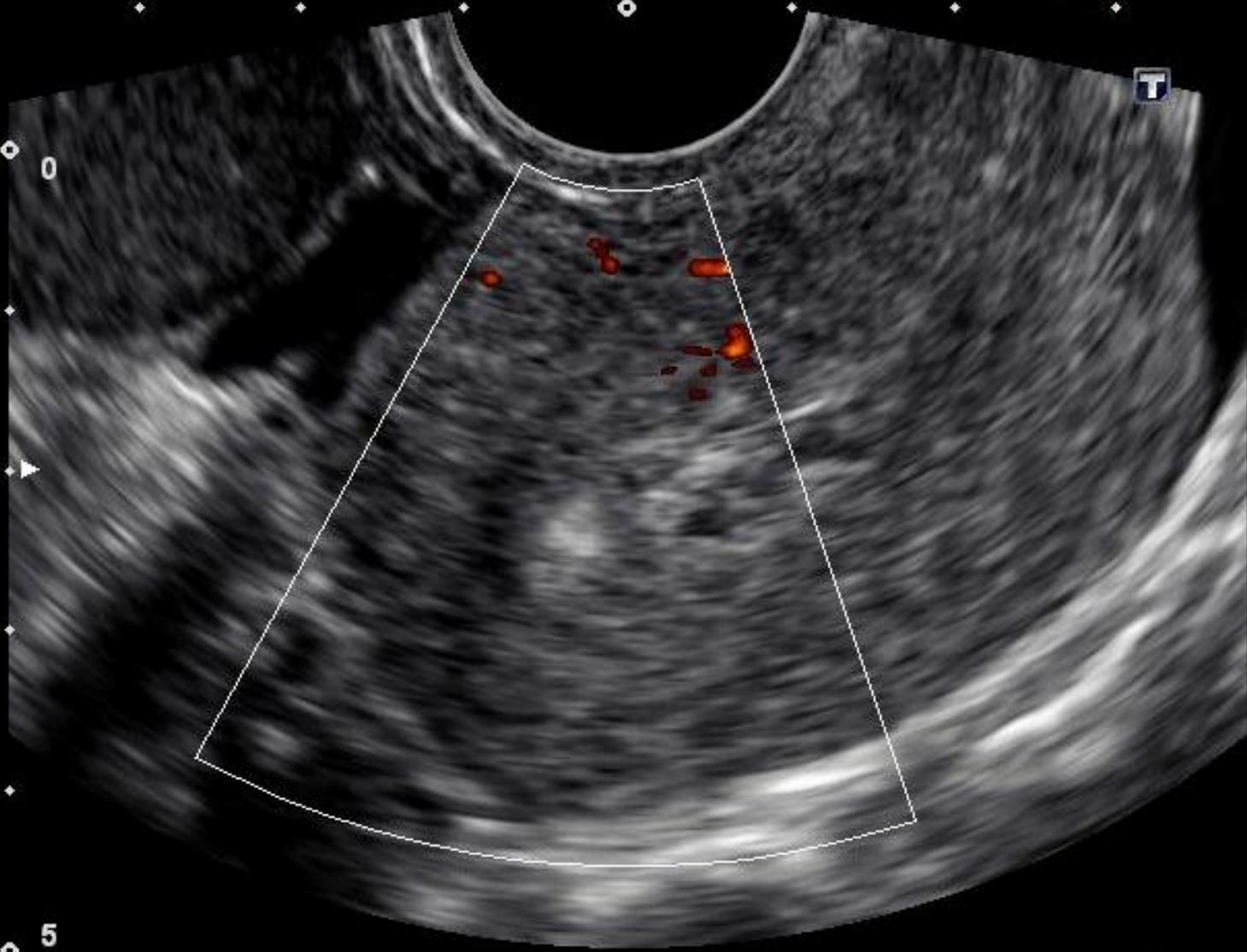

9C3

5.8

20fps

G83

DR60

CF5.0

CG40

C PRF

1.1

C fil

3

0

5

#81