# 腹腔動脈瘤

66歳 女性

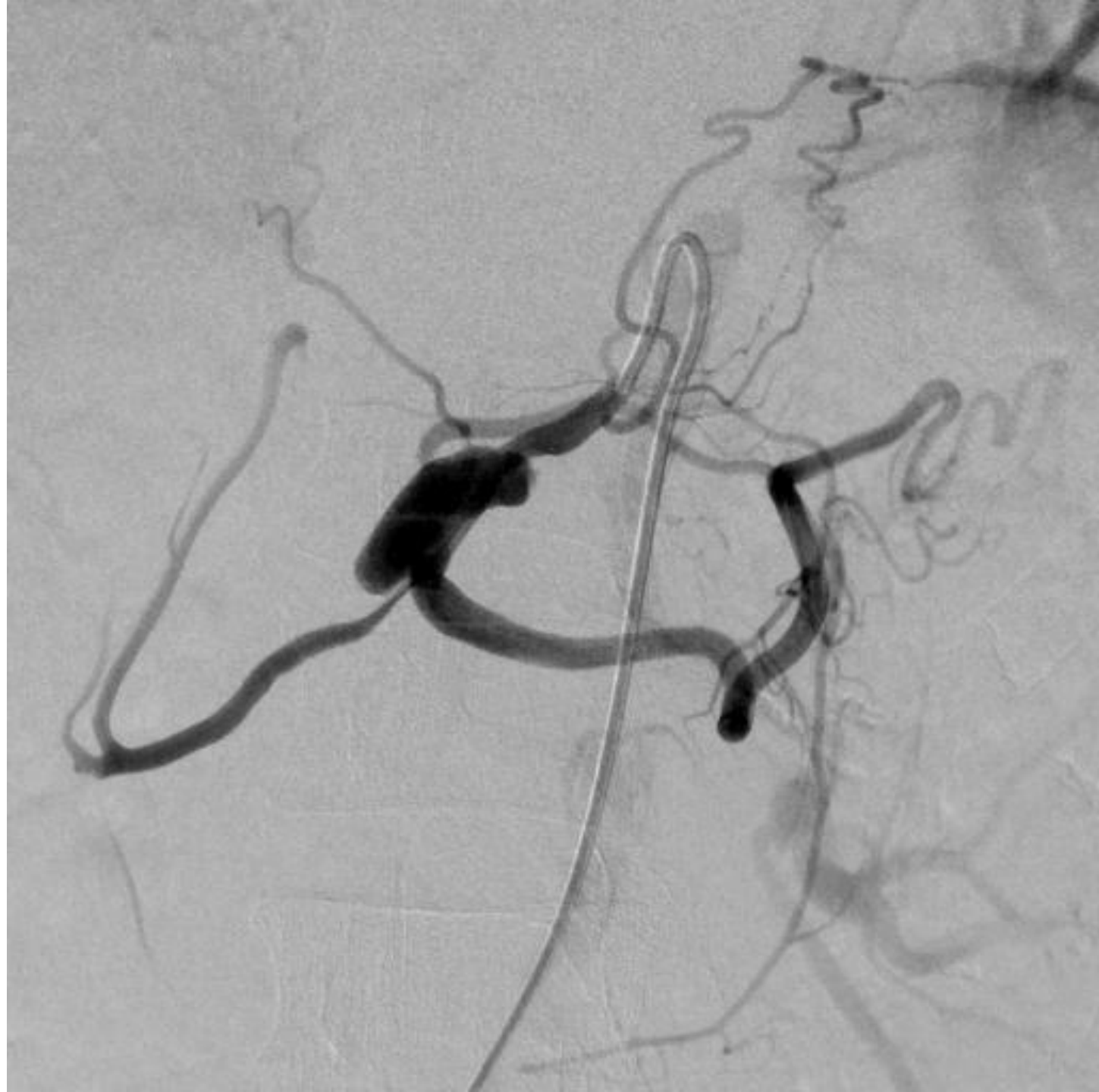

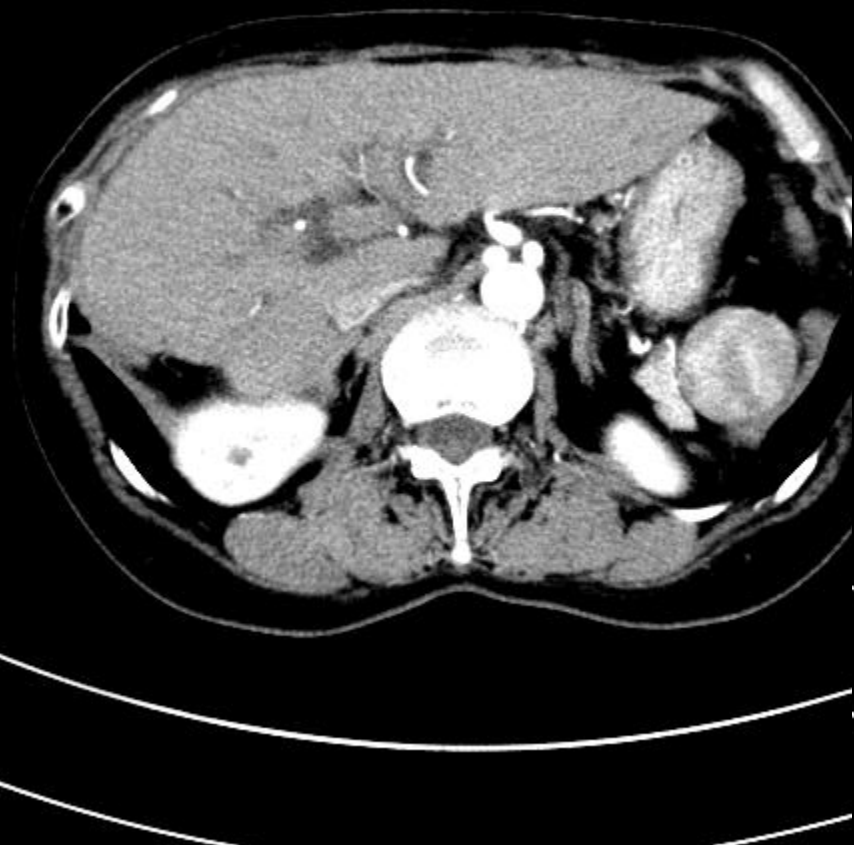

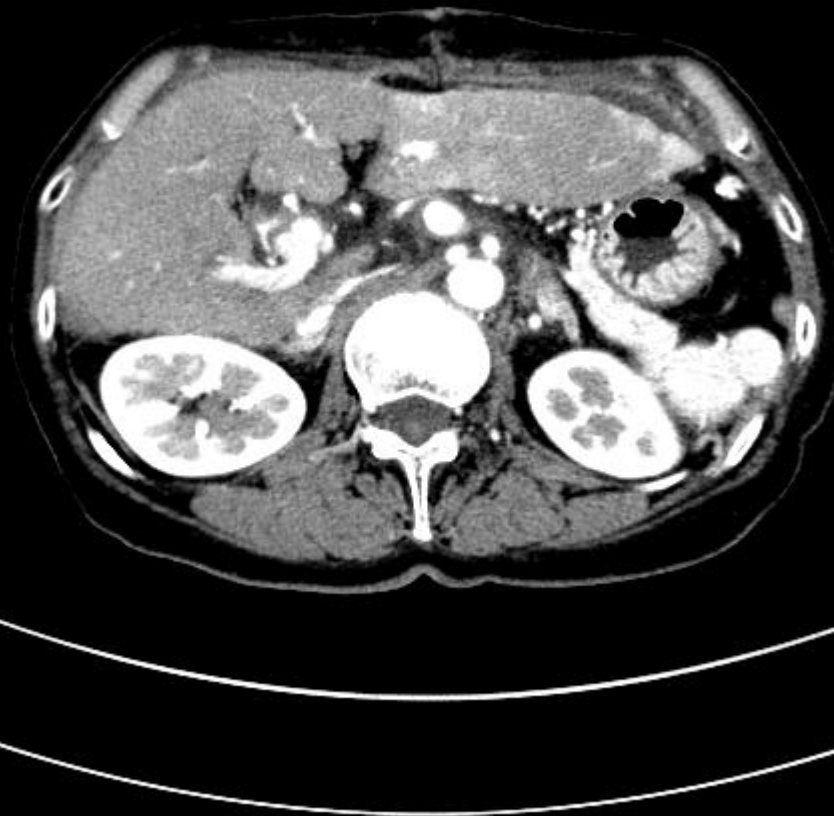

2013/9/4

2013/11/11

B/LC/HCC。S6/7部分切除後。  
今回S3再発で部分切除。5POD。  
フォーカスはっきりしない発熱、  
炎症反応高値遷延。

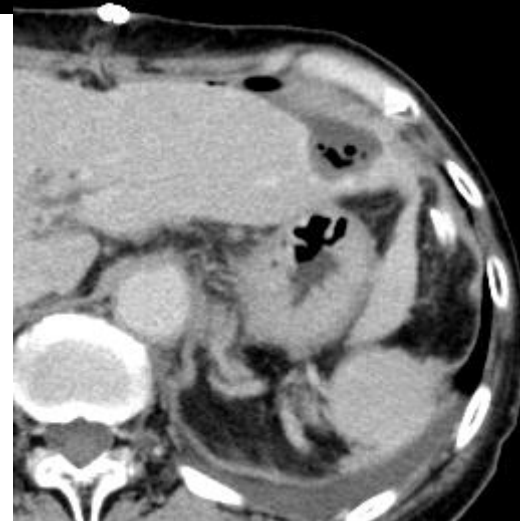

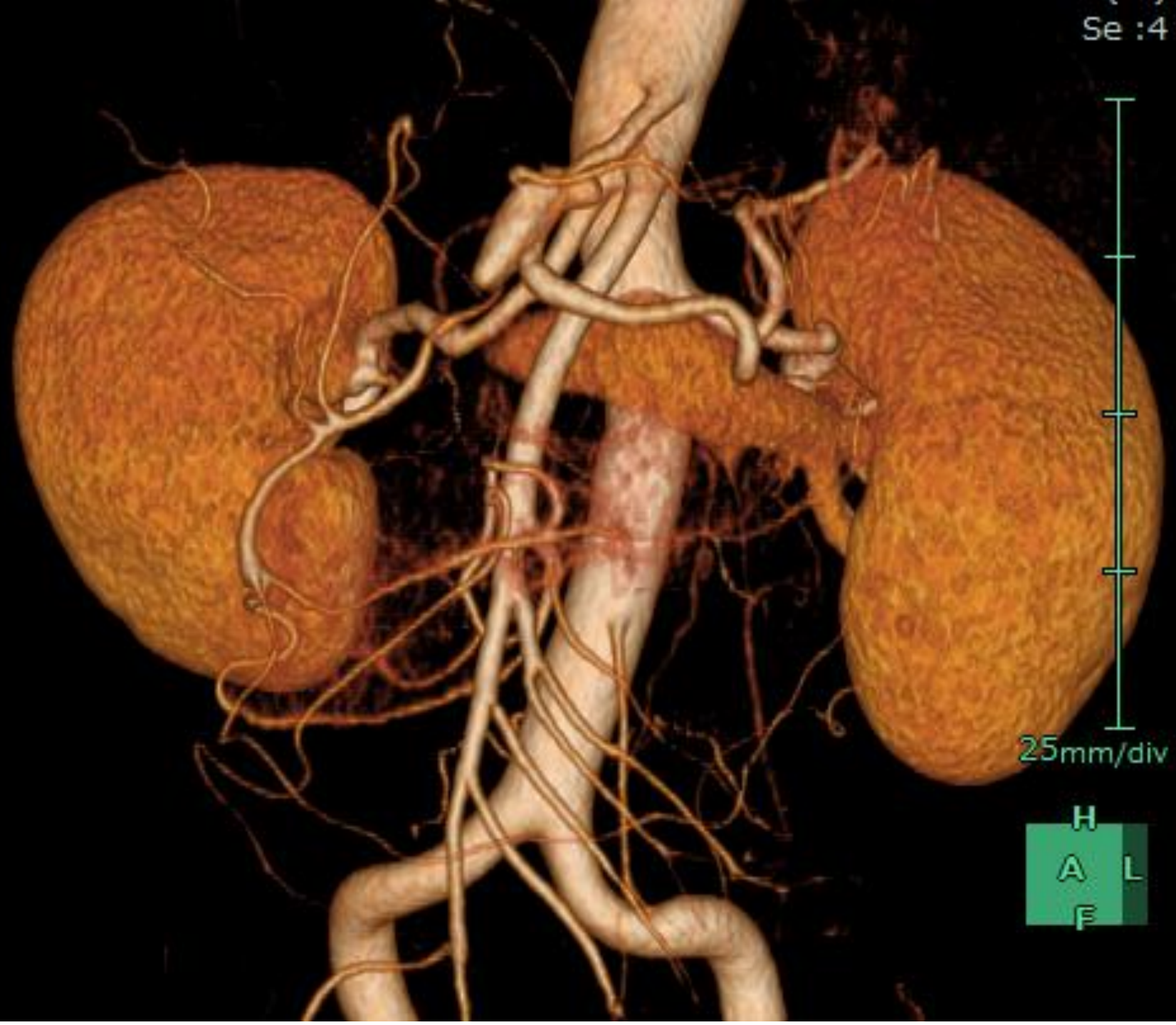

25mm/div

H  
A  
F

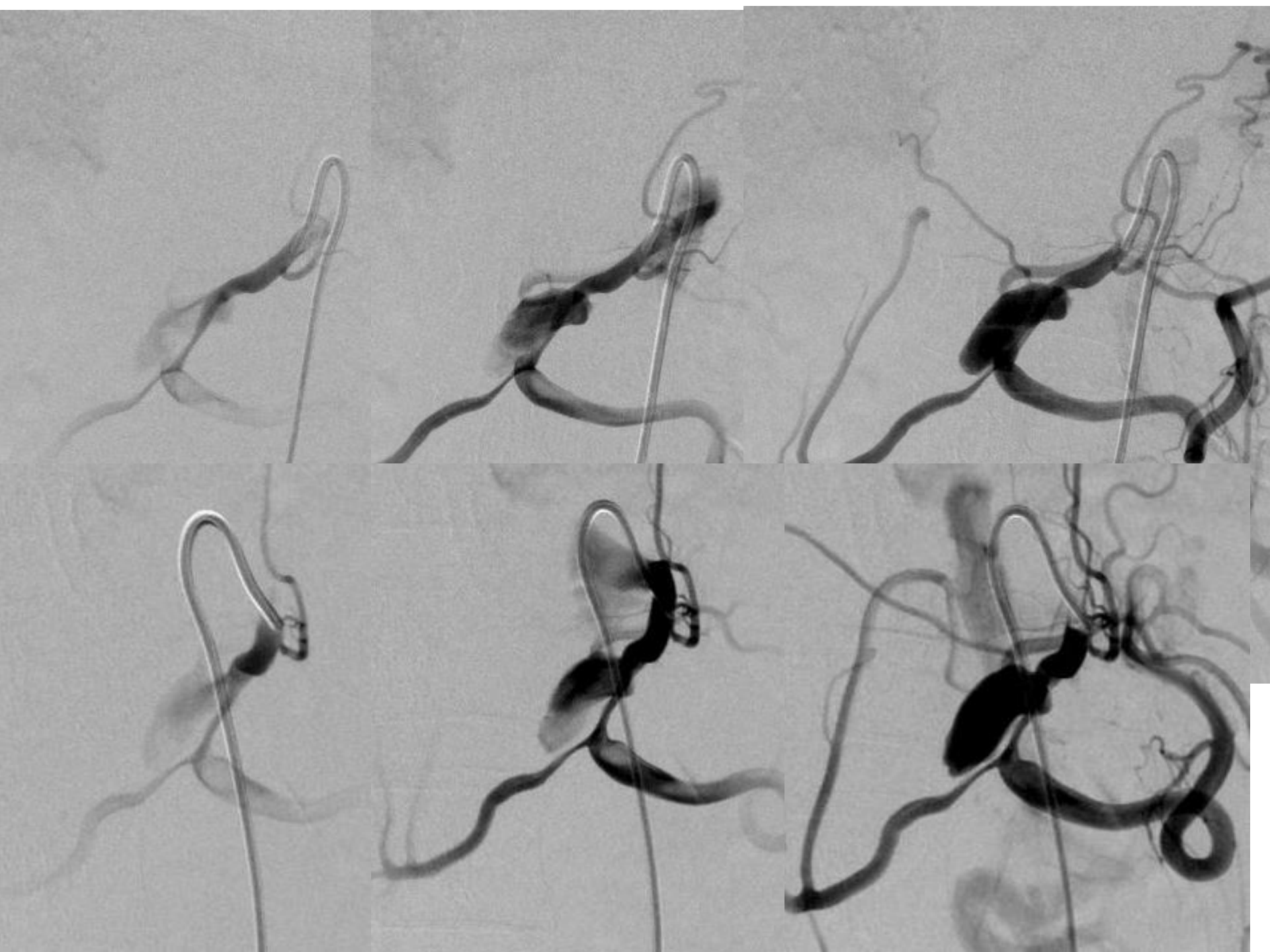

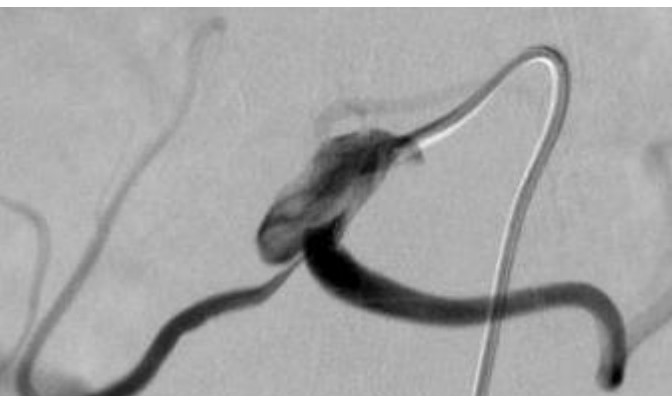

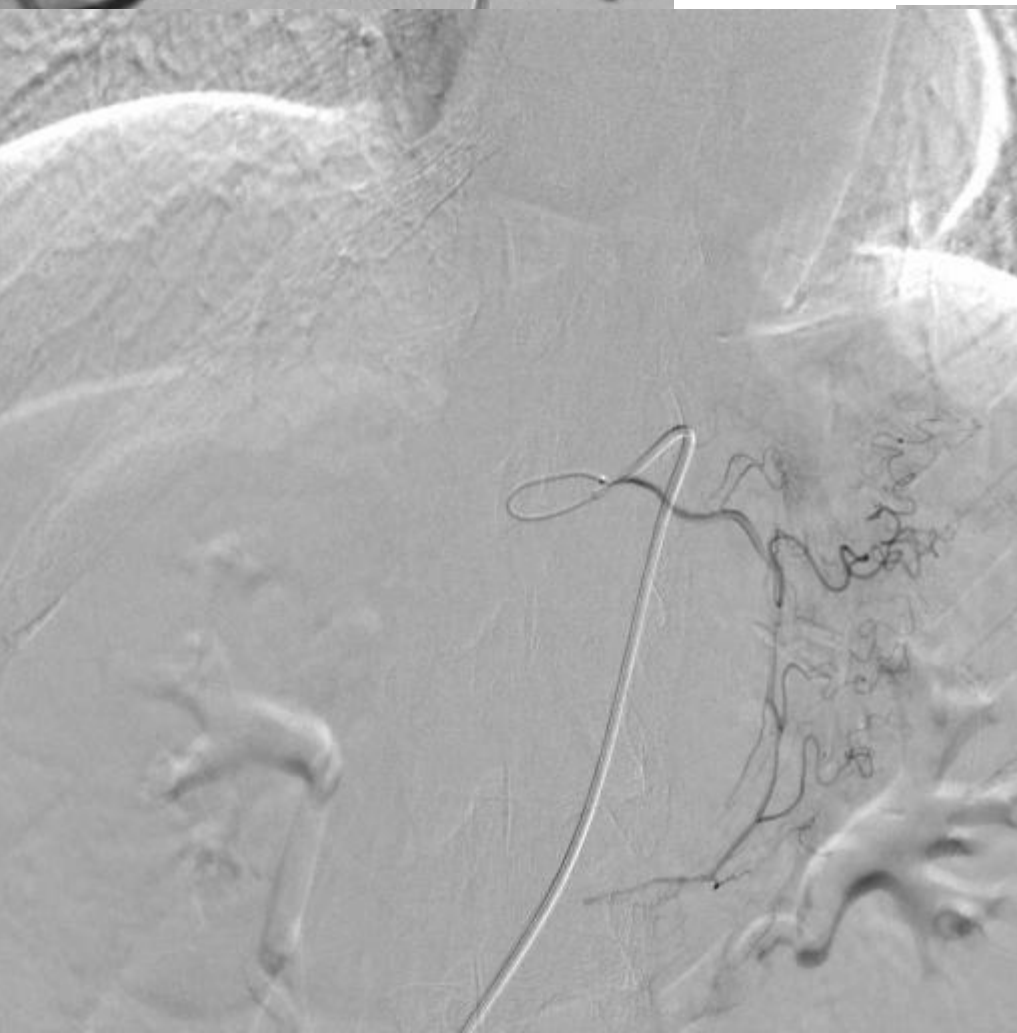

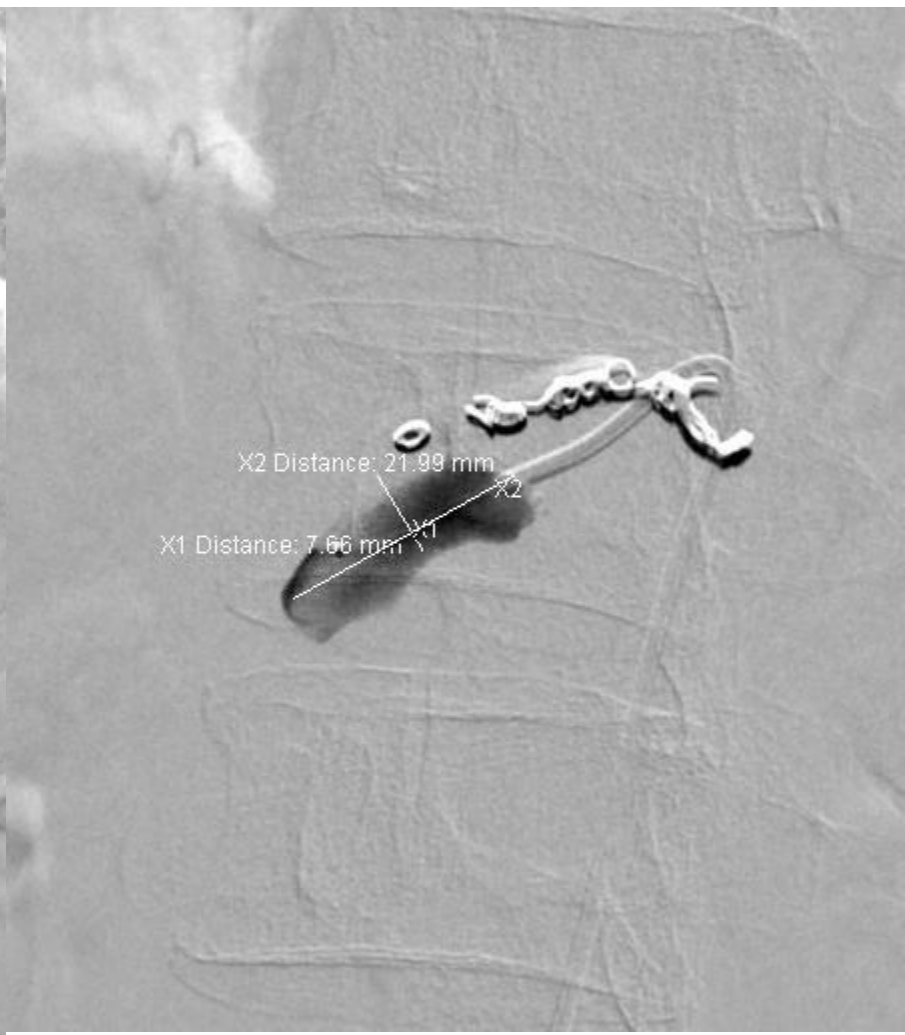

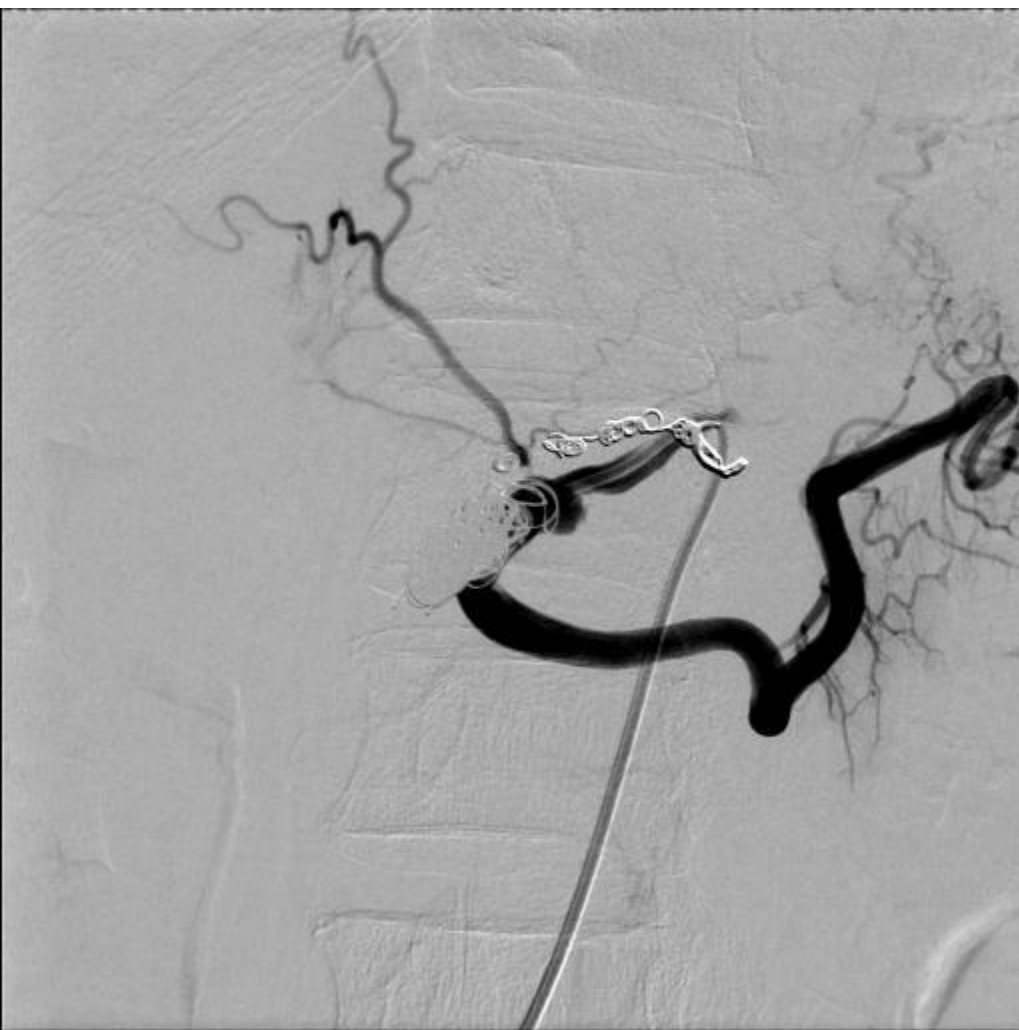

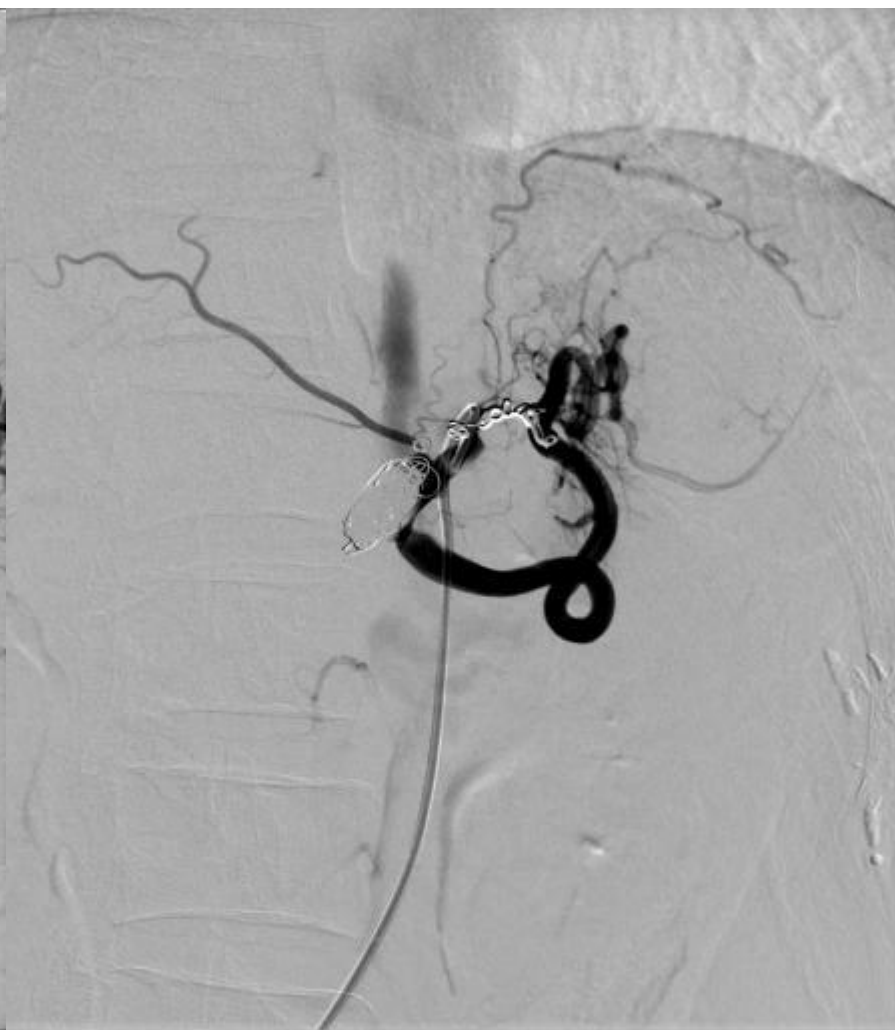

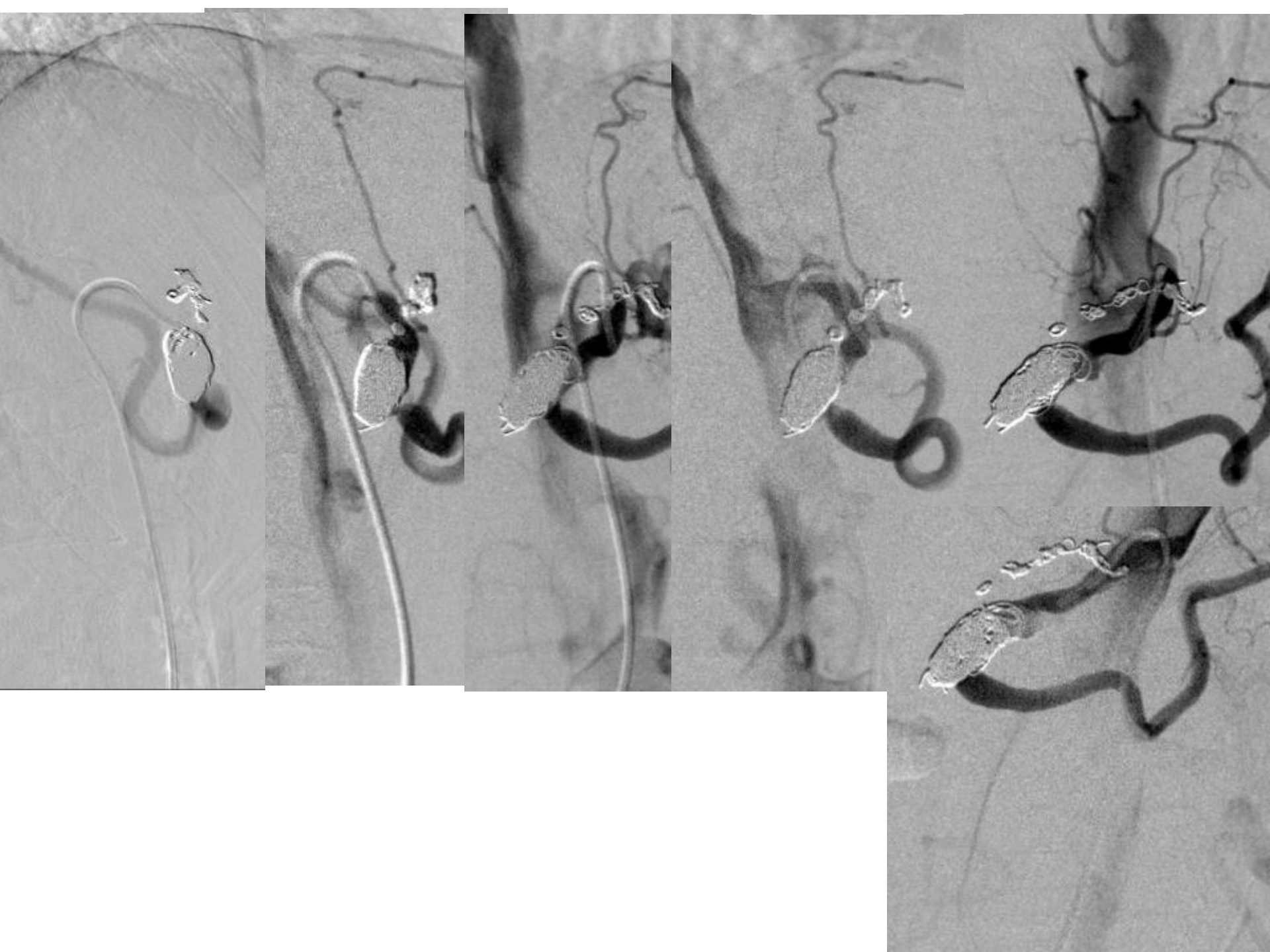

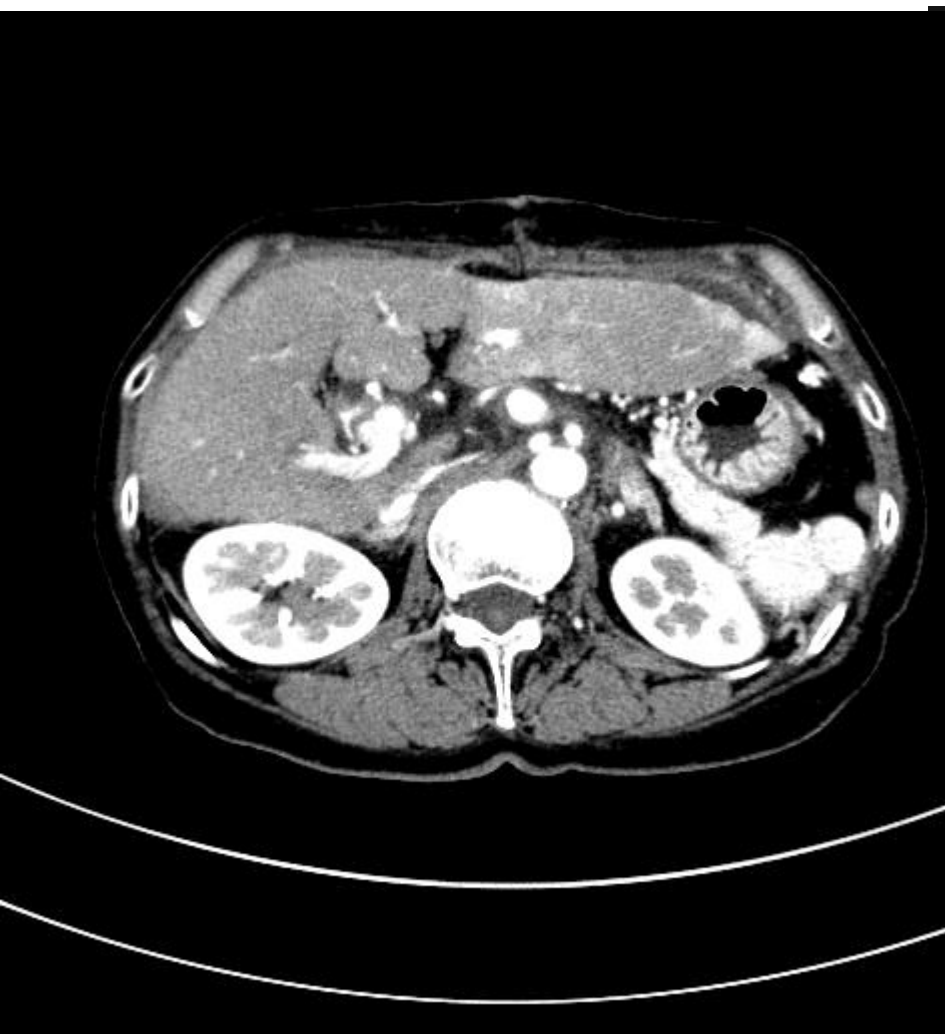

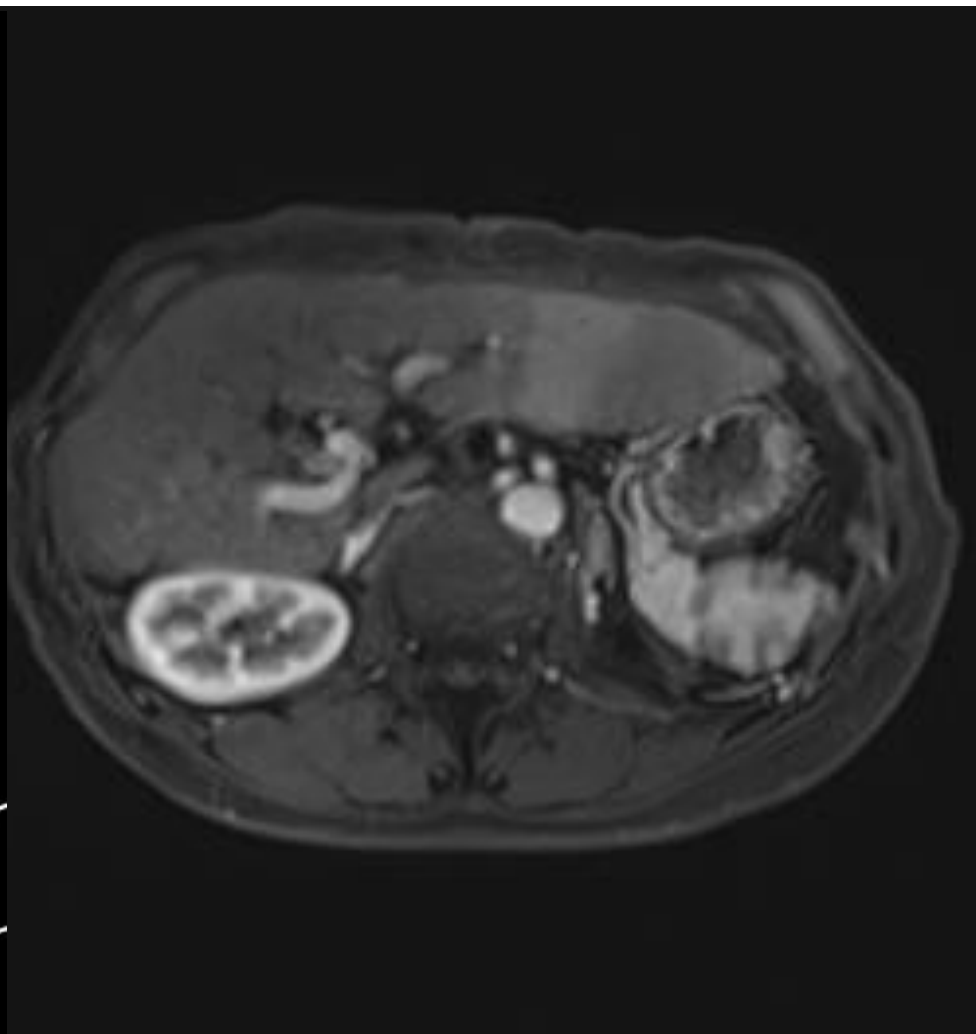

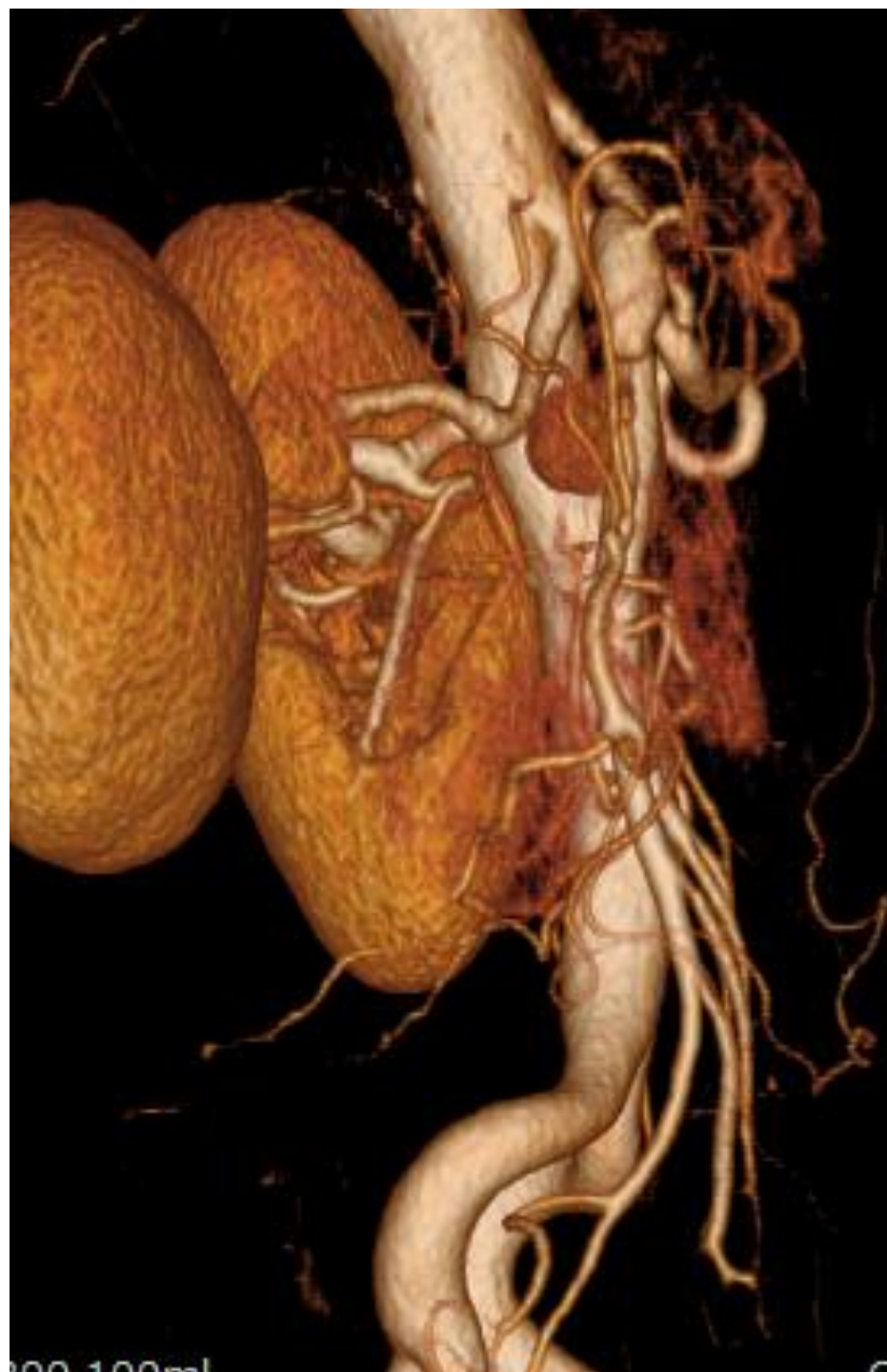

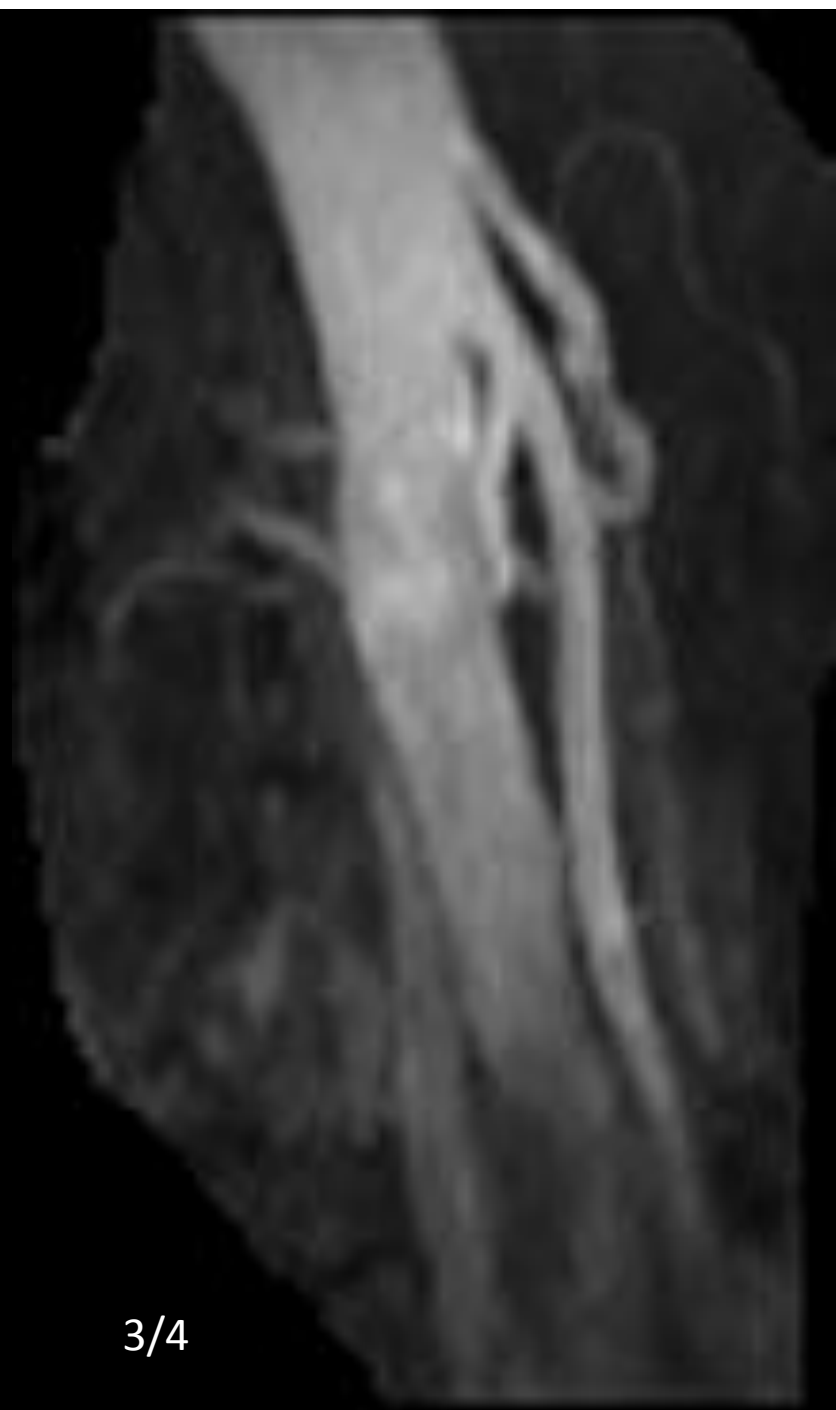

3/4