咯血

- 2014/06/11 朝、喀血
 - CT: 肺血栓塞栓症
- 2014/06/13 再度喀血
 - 両側肺動脈血栓塞栓の増加
- 獨協医大へ紹介(血管塞栓術)



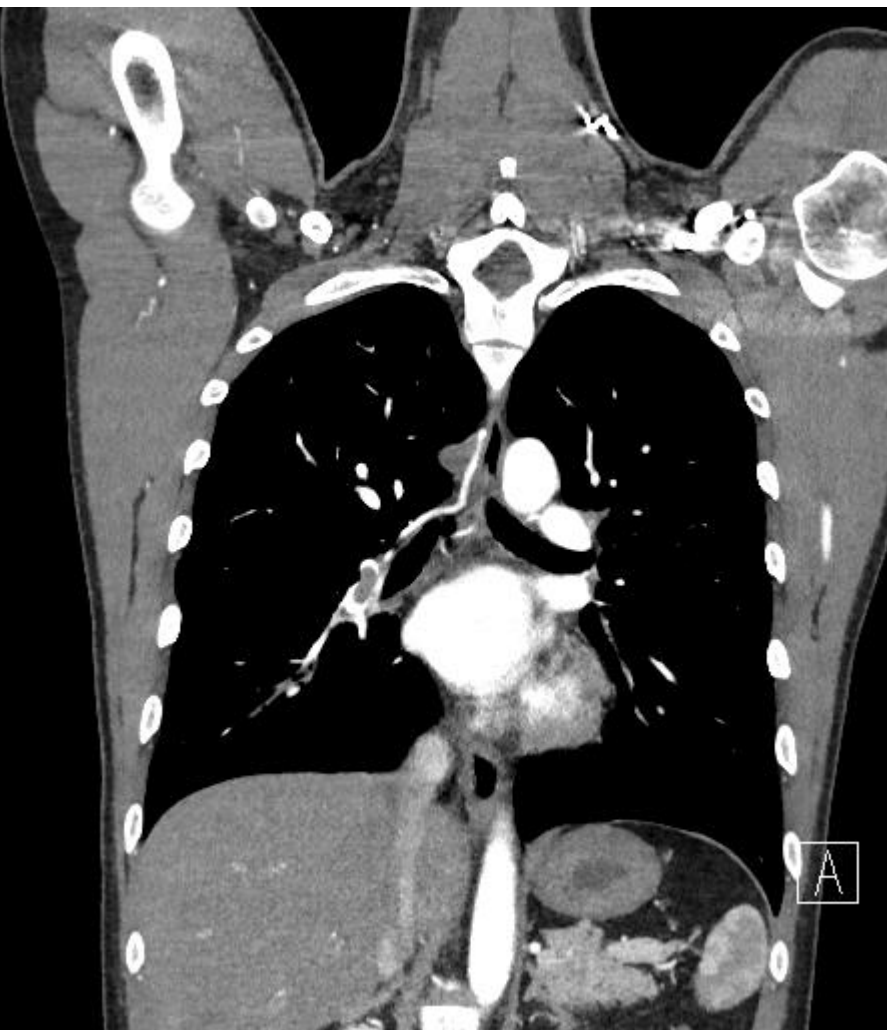

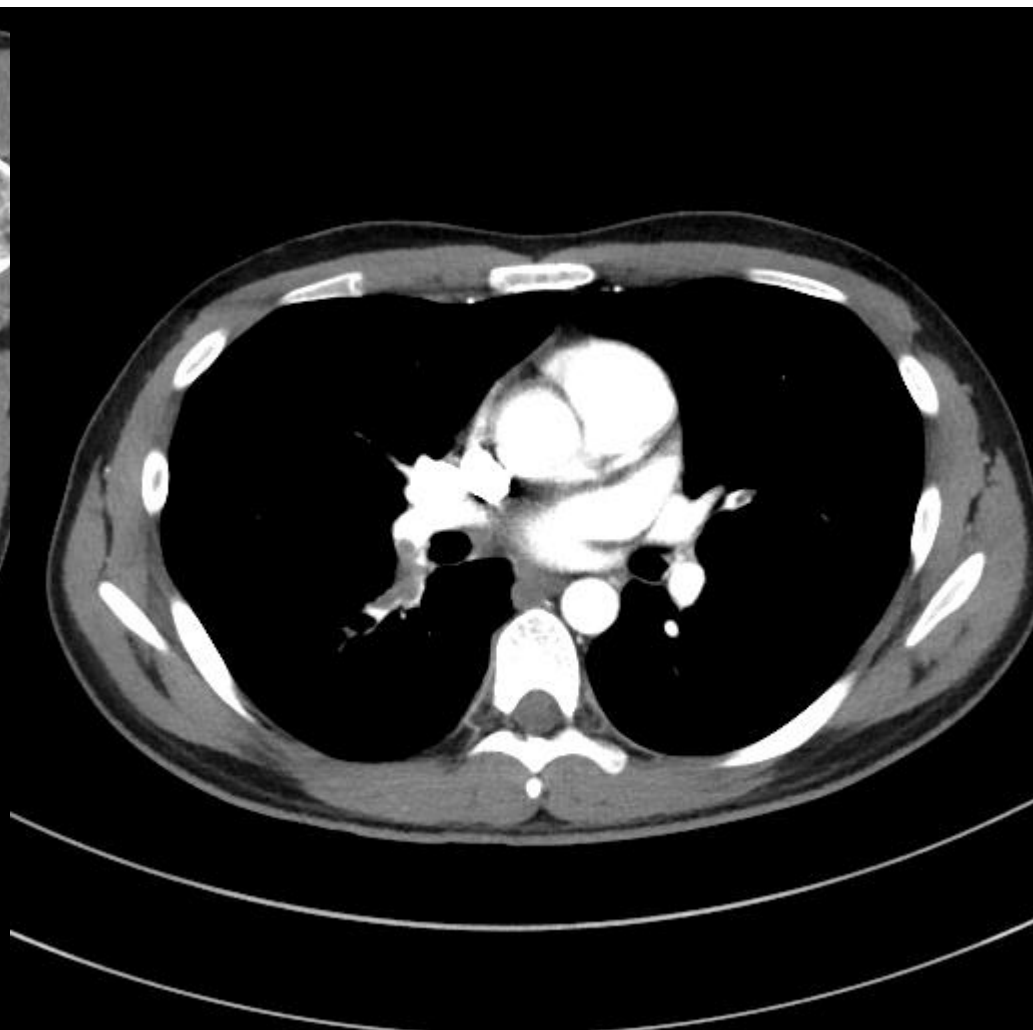

2014/06/11

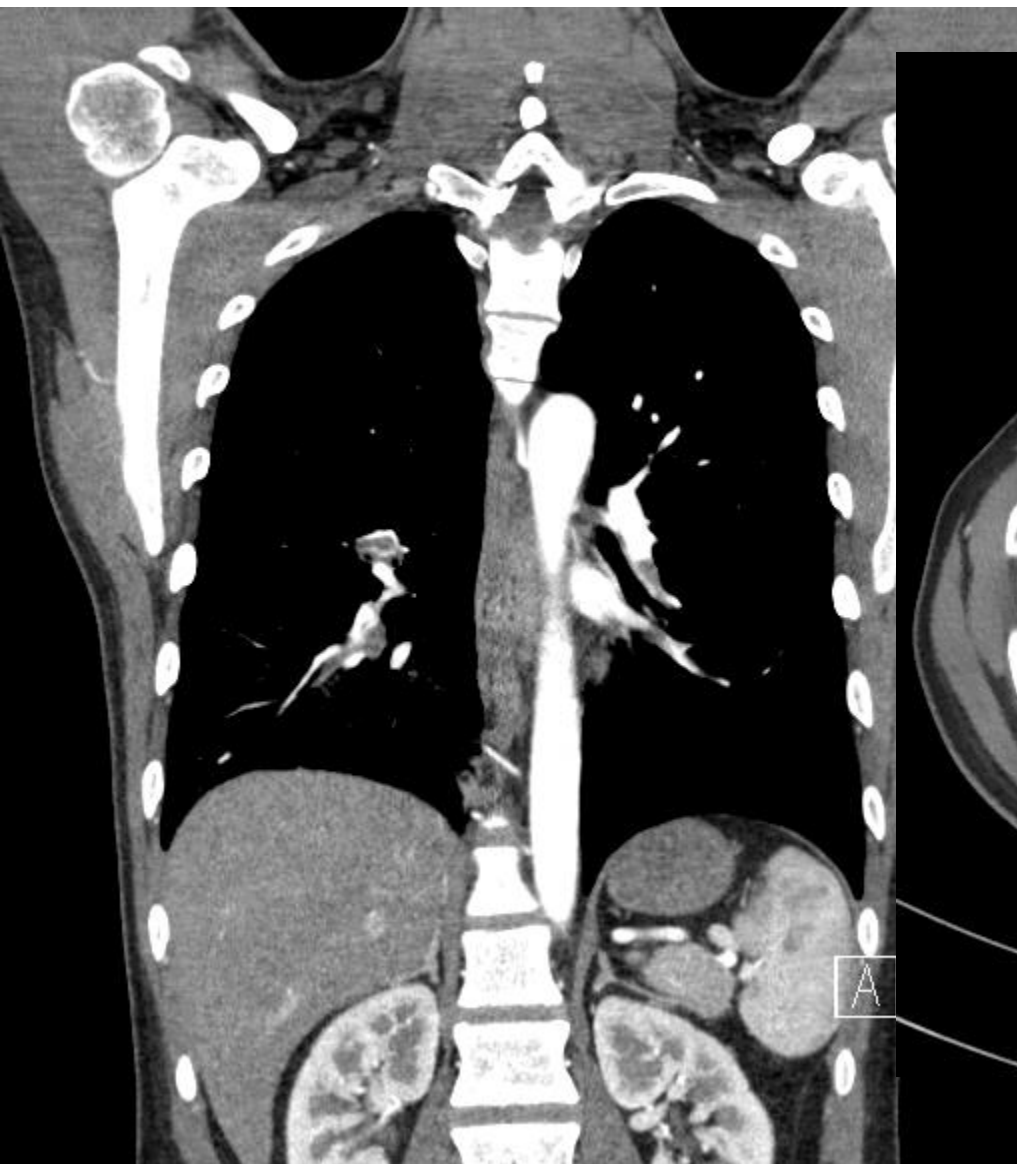

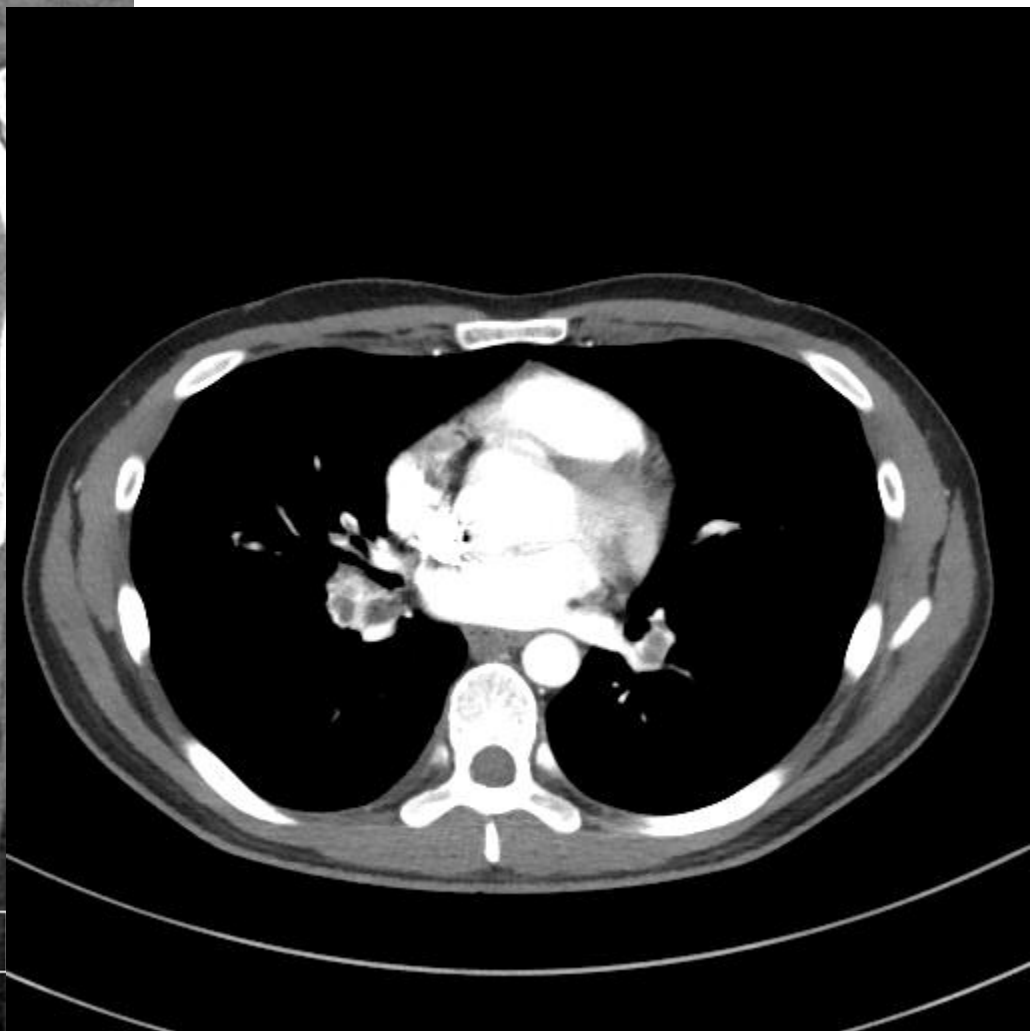

2014/06/13



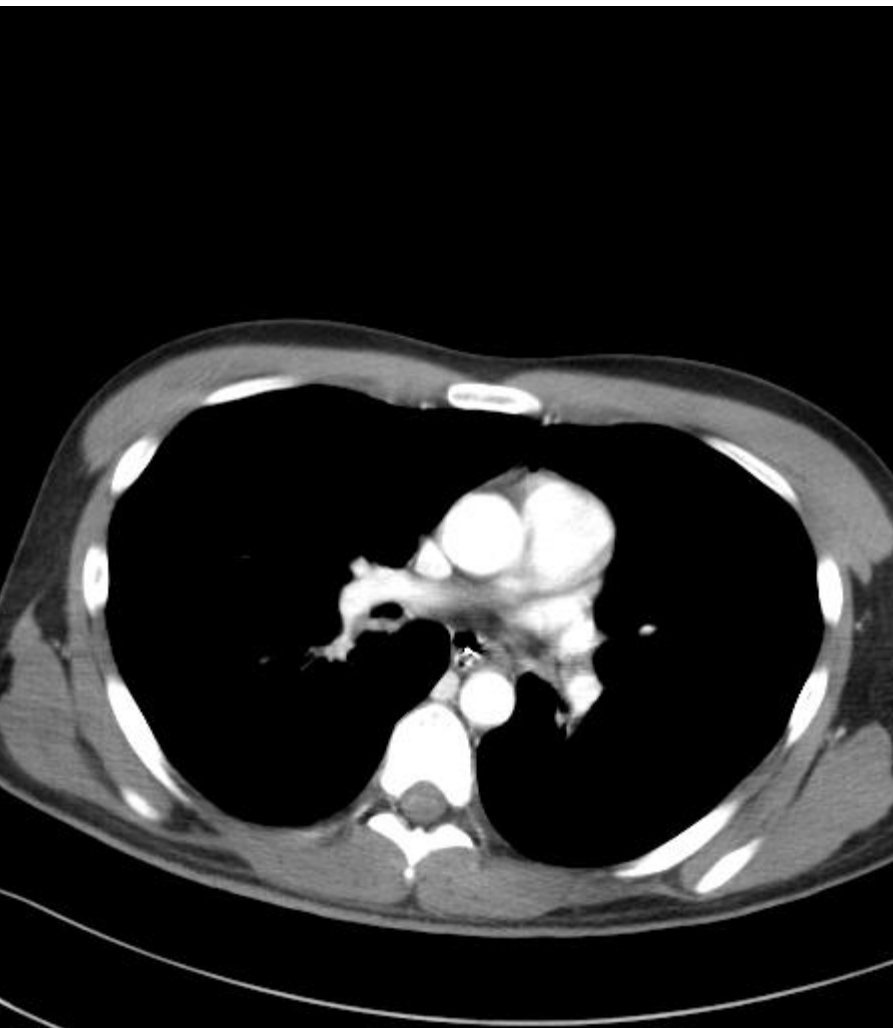

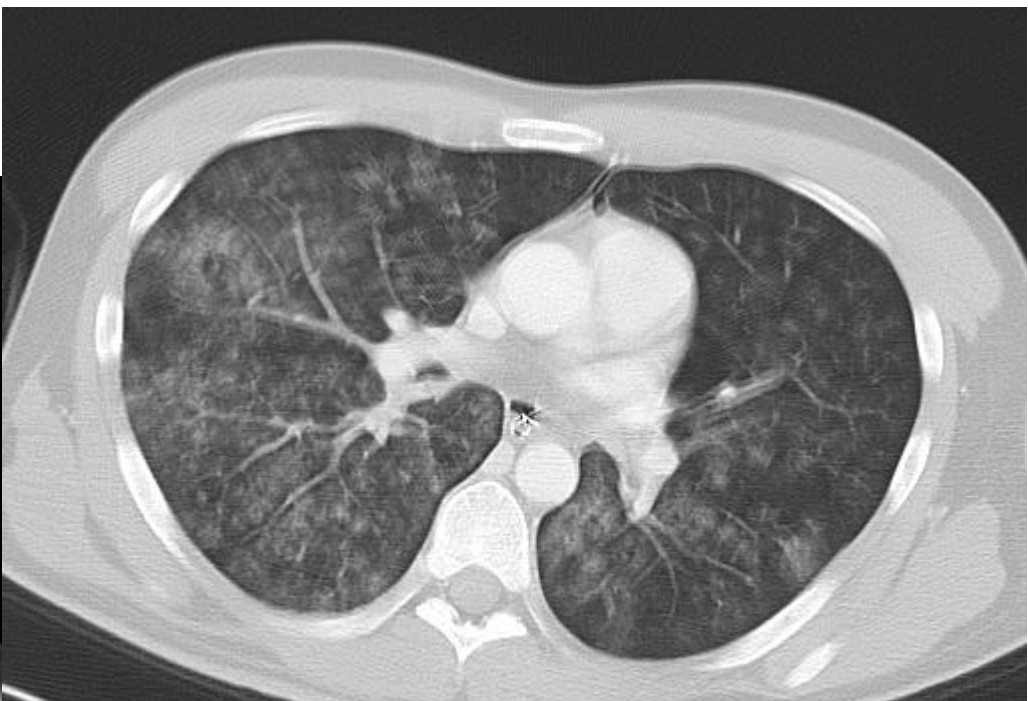

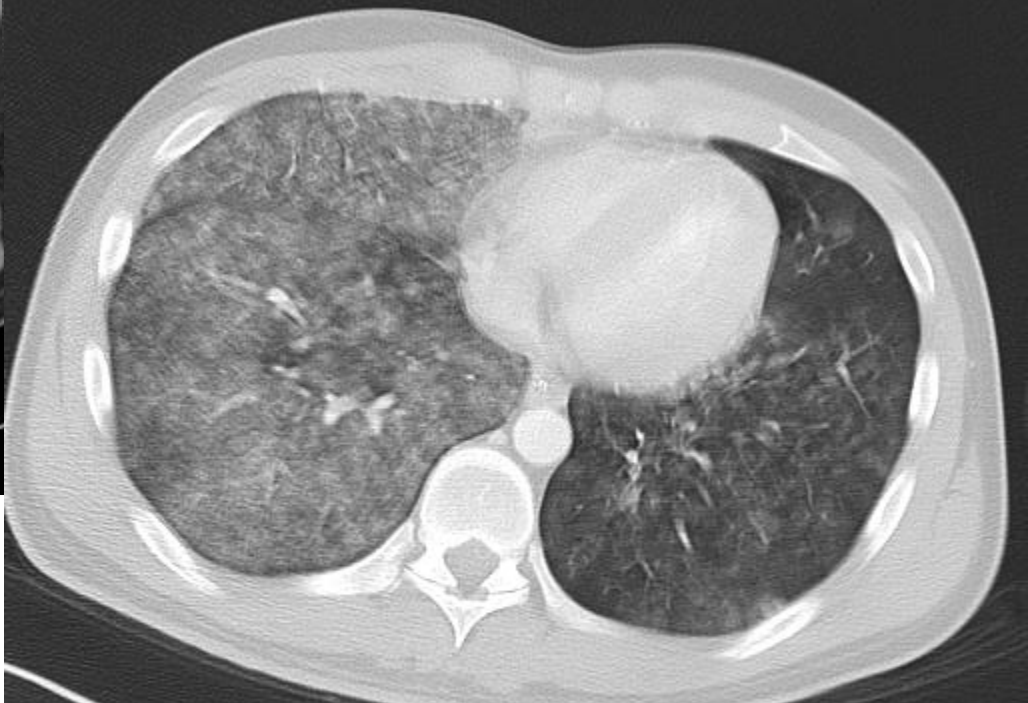

2014/09/24

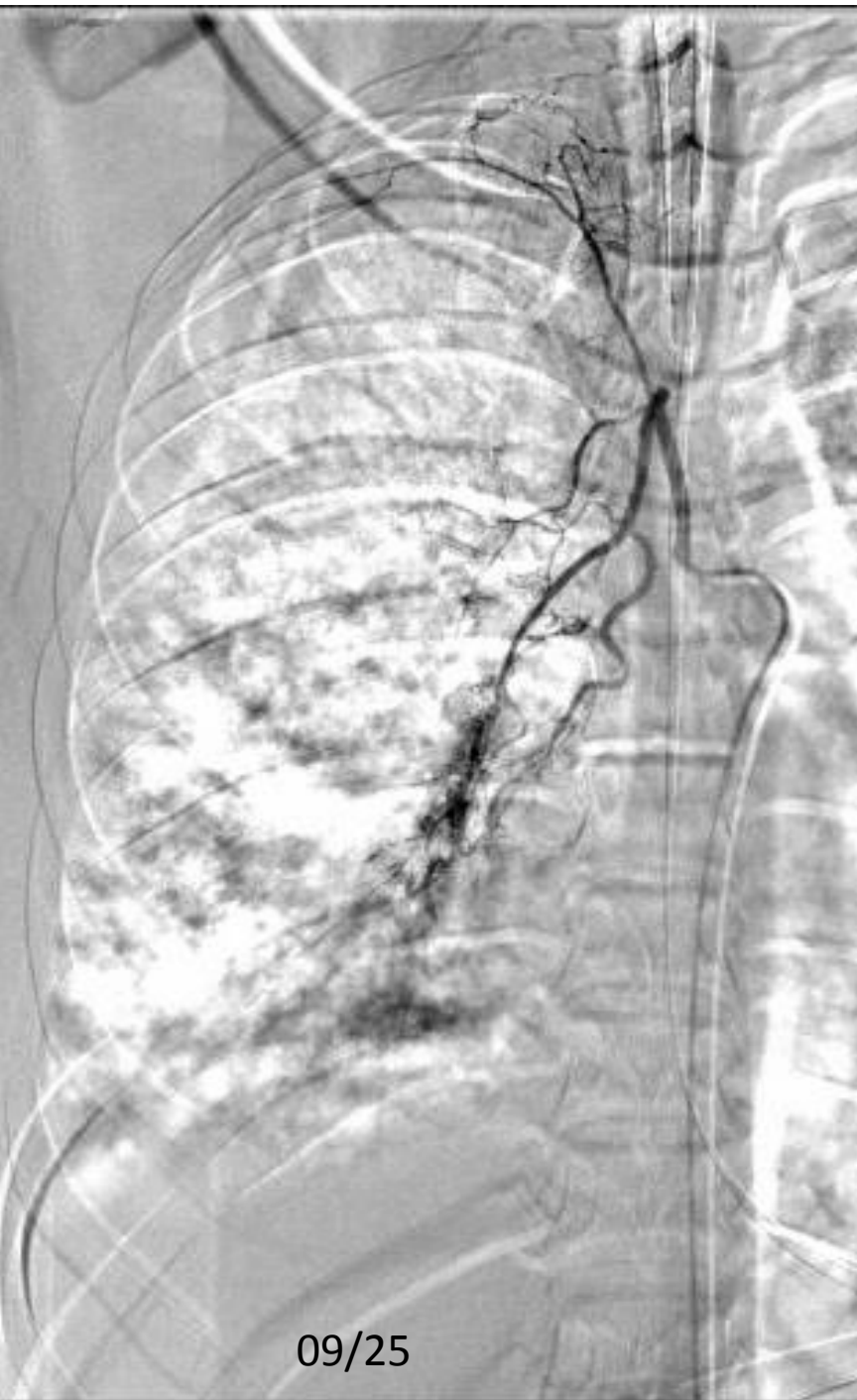

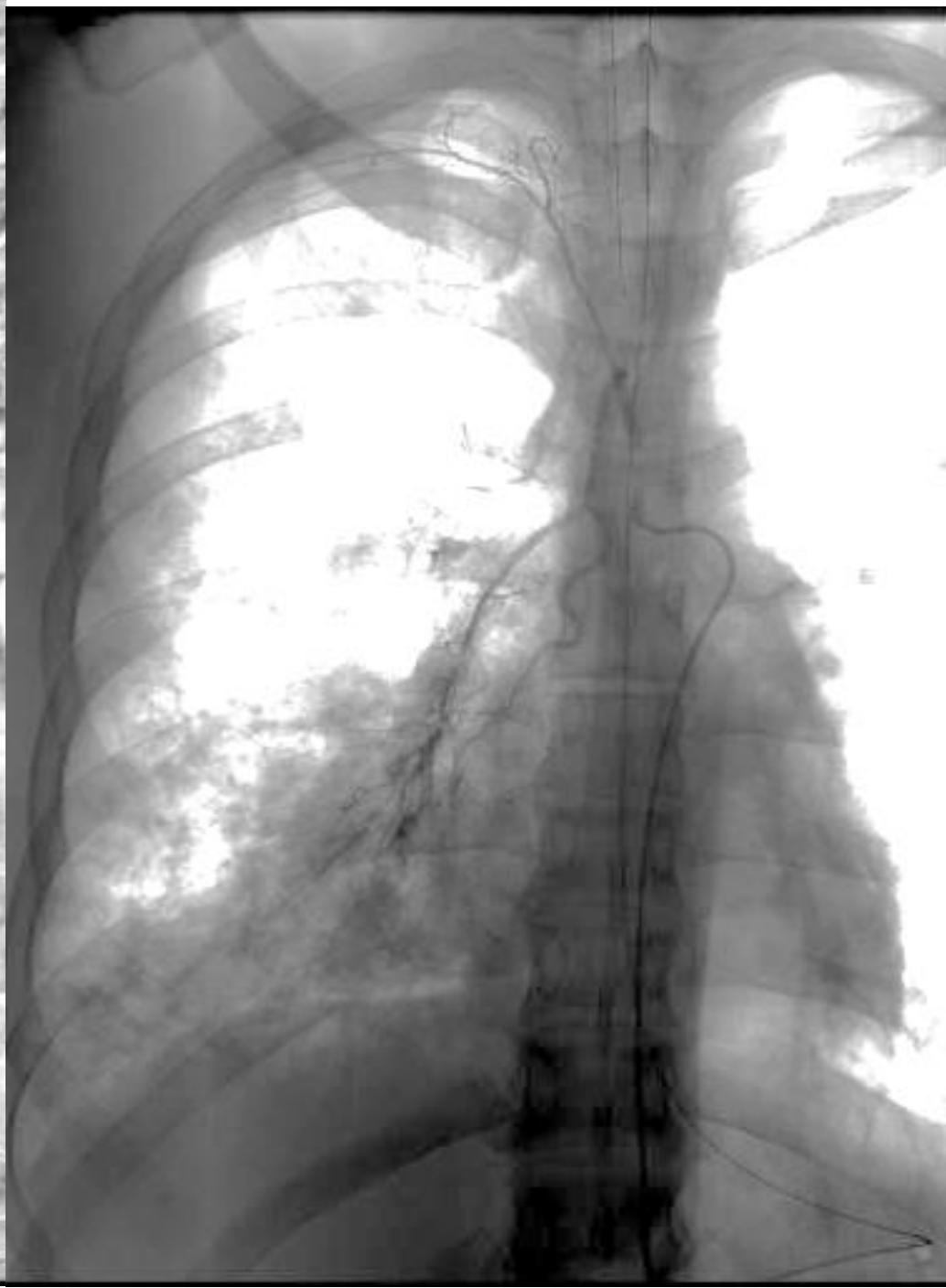

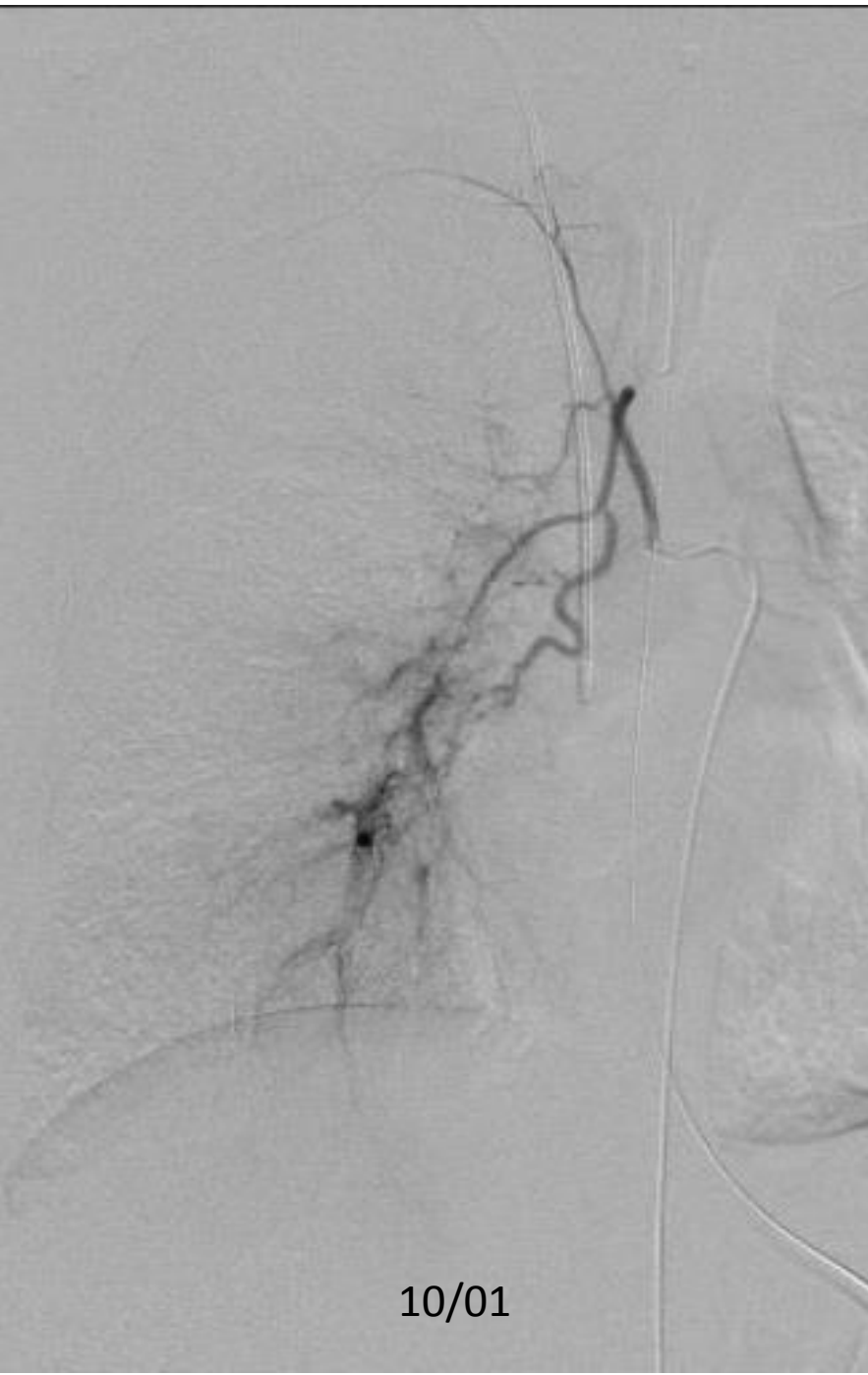

10/01



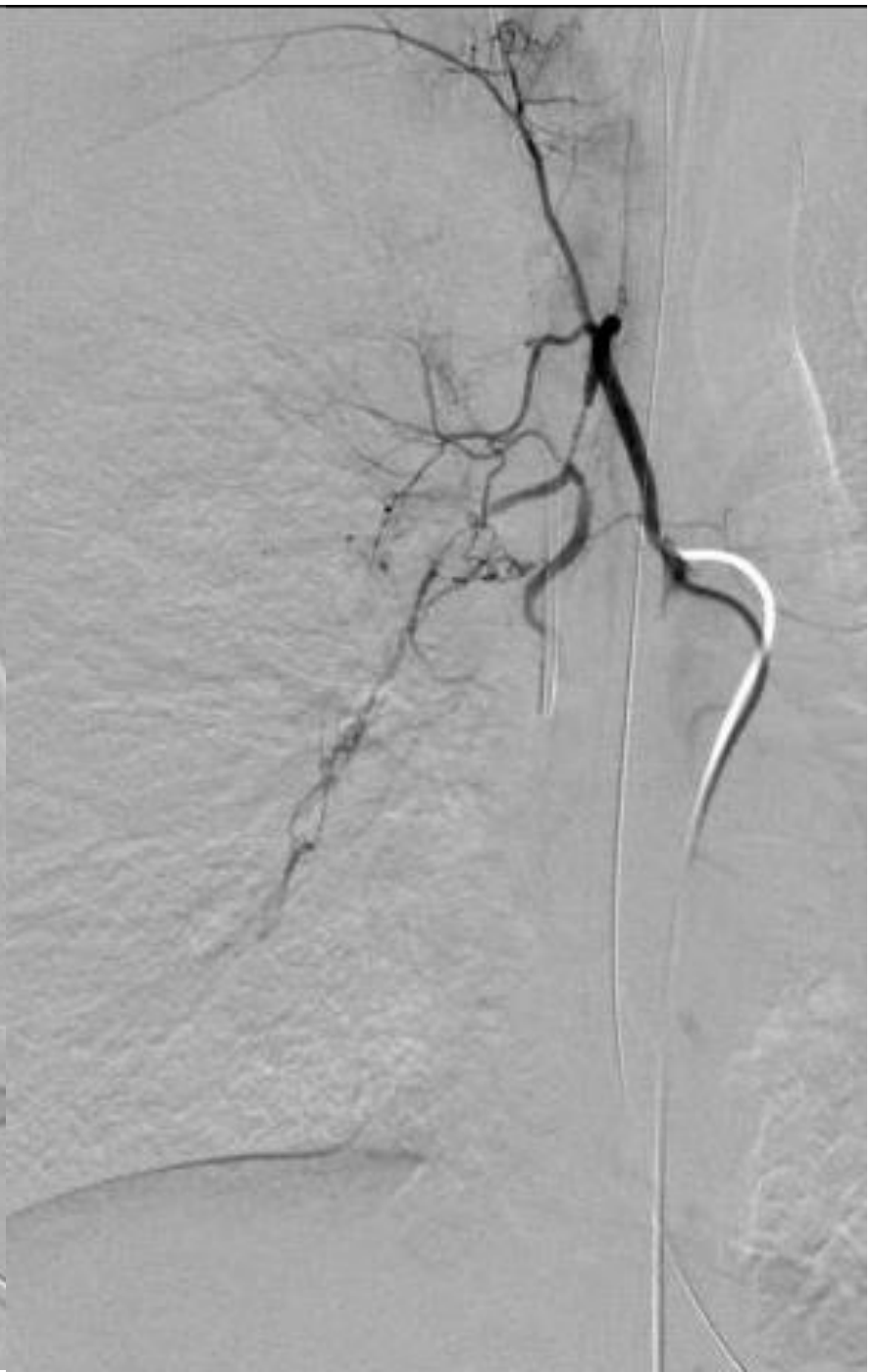

10/21







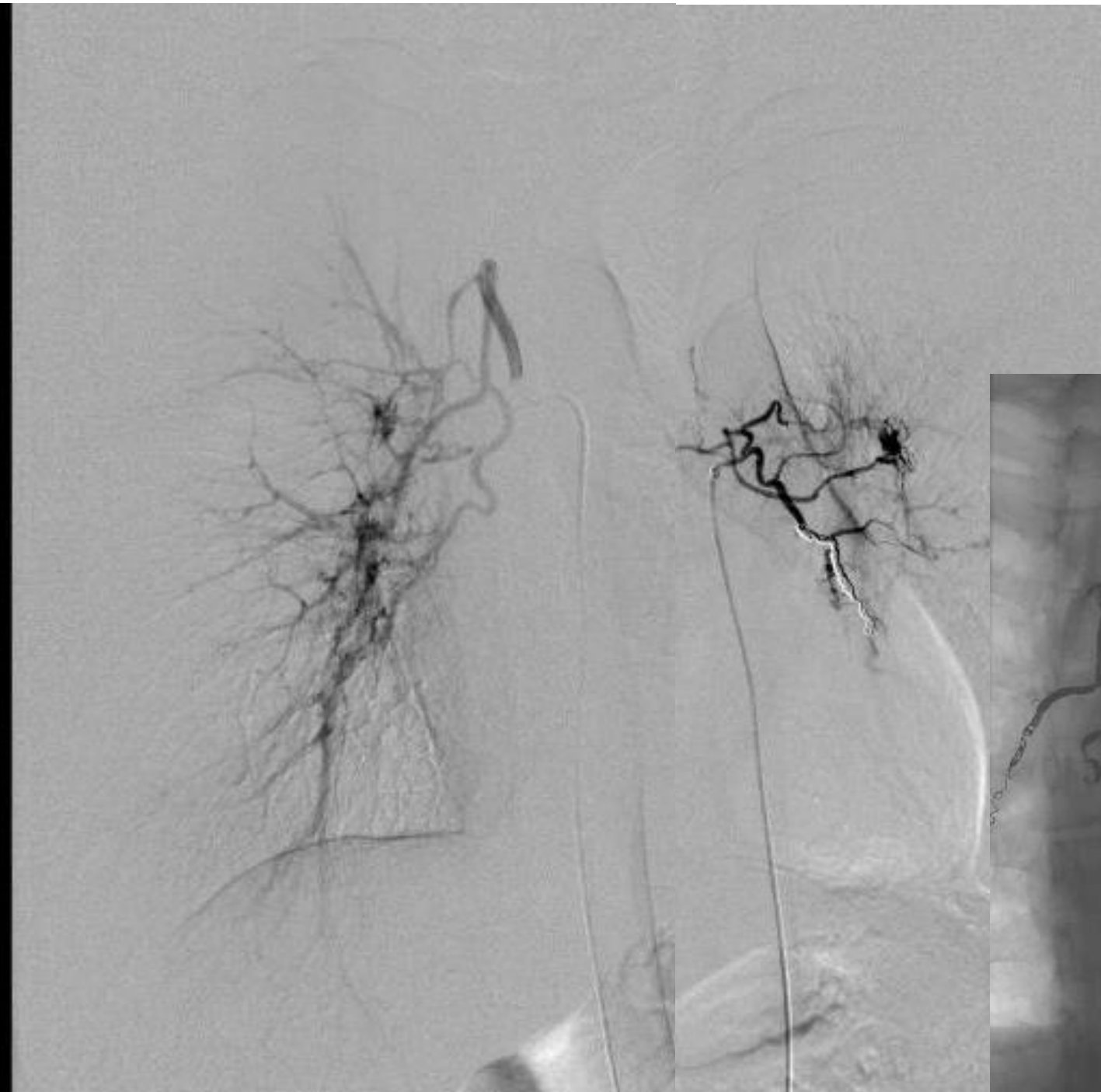

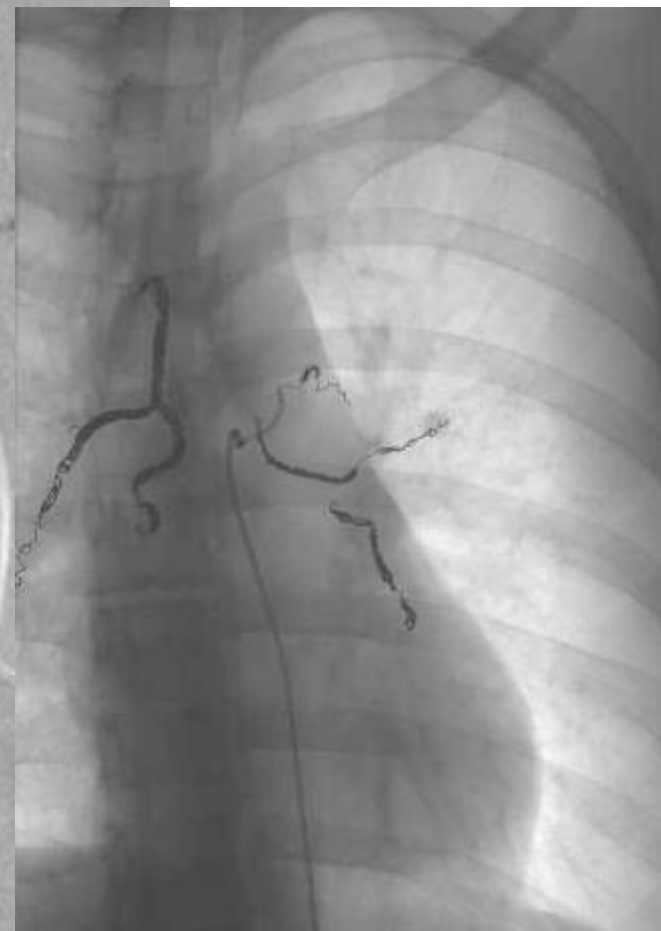

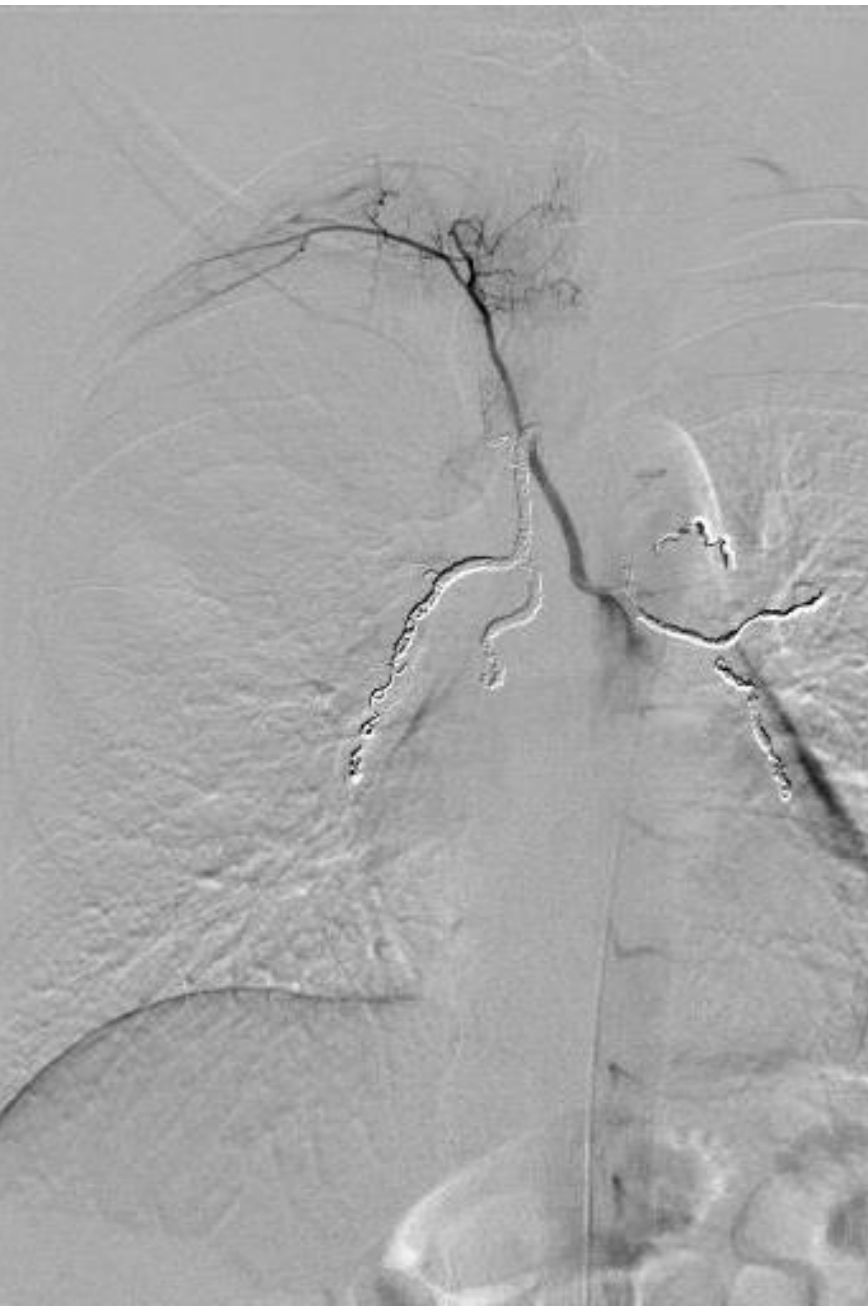

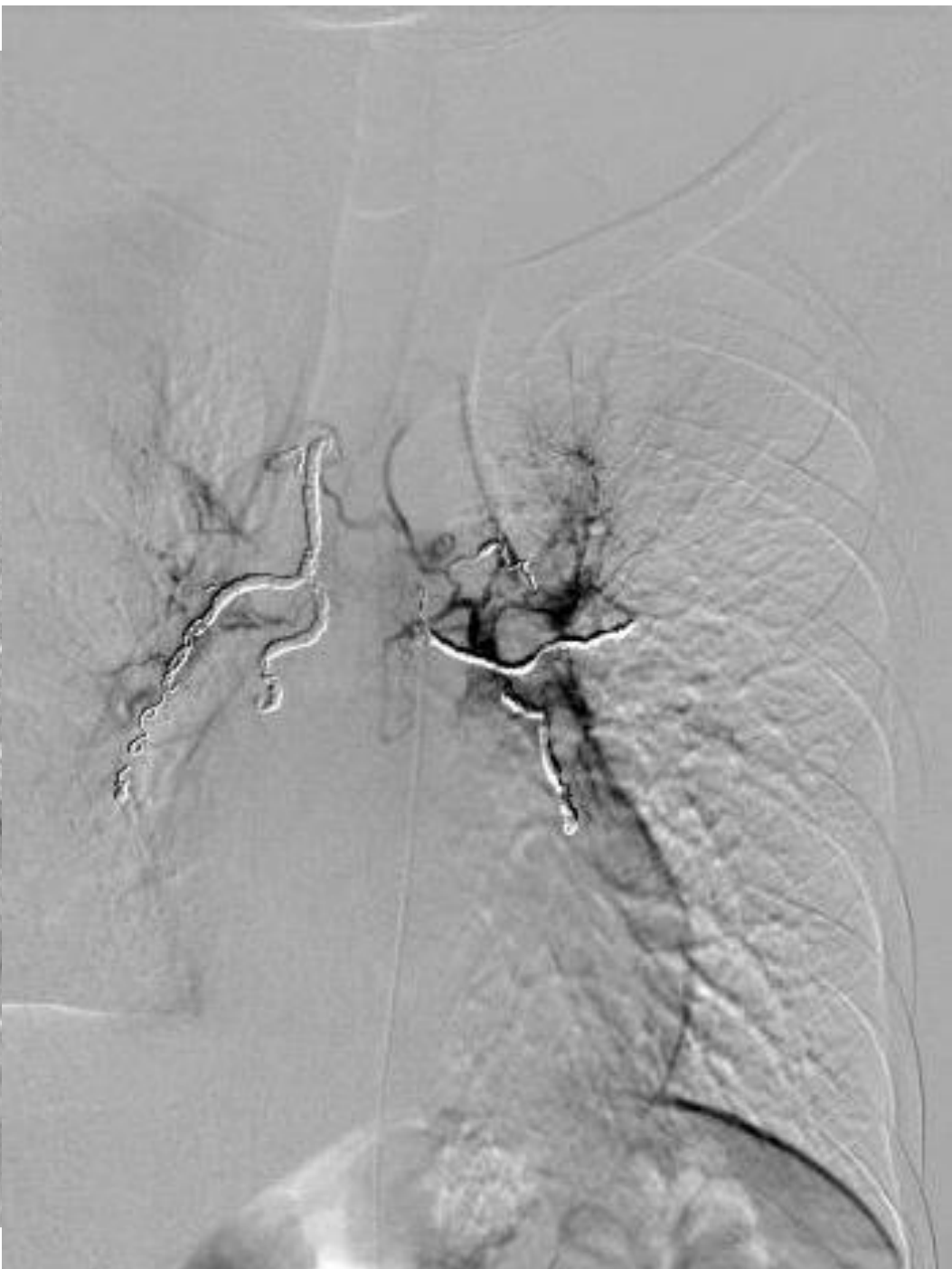

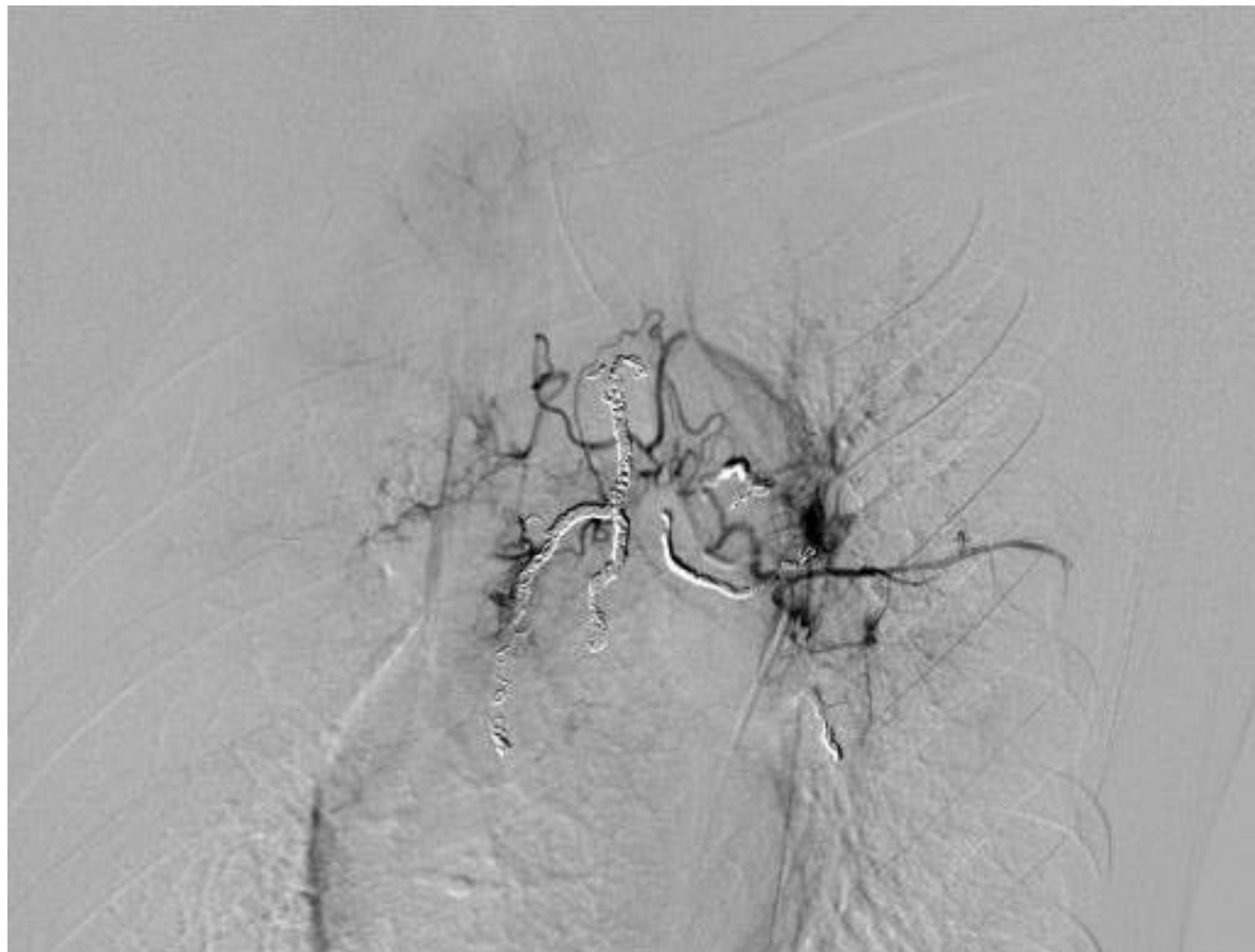

10/24

