左卵巢粘液腺腫再発／経皮的 ドレナージ

肝硬変、糖尿病



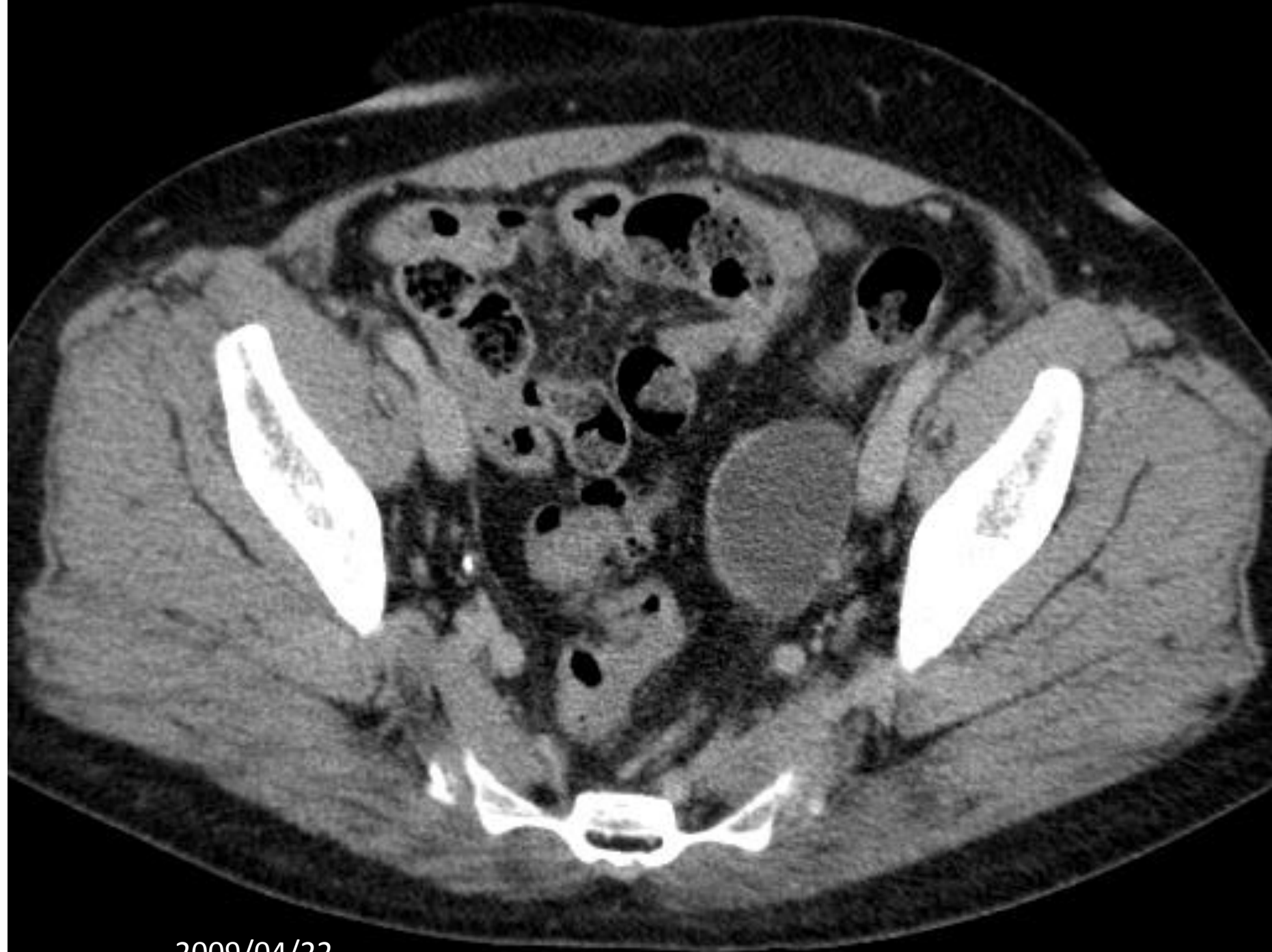

2009/04/22



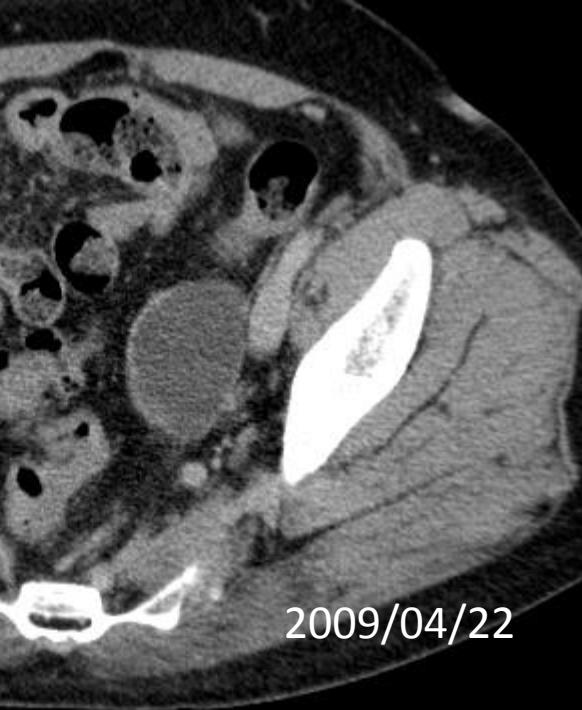

2009/04/22



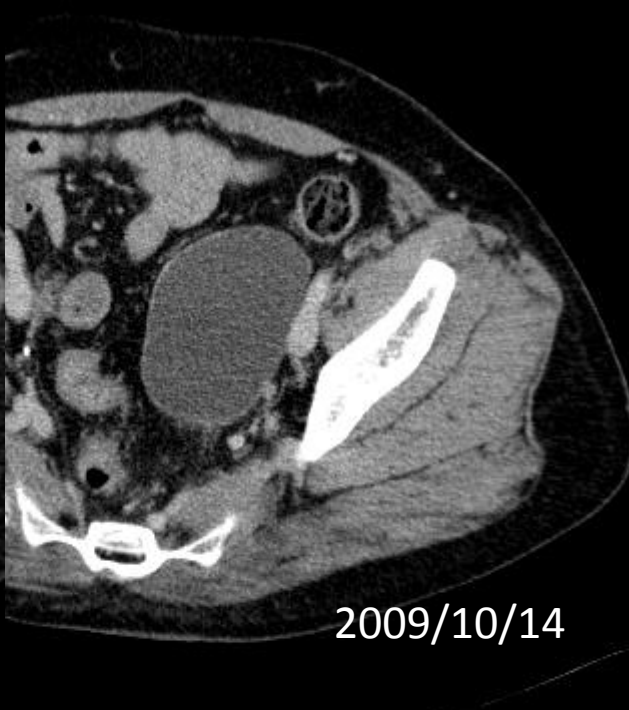

2009/10/14



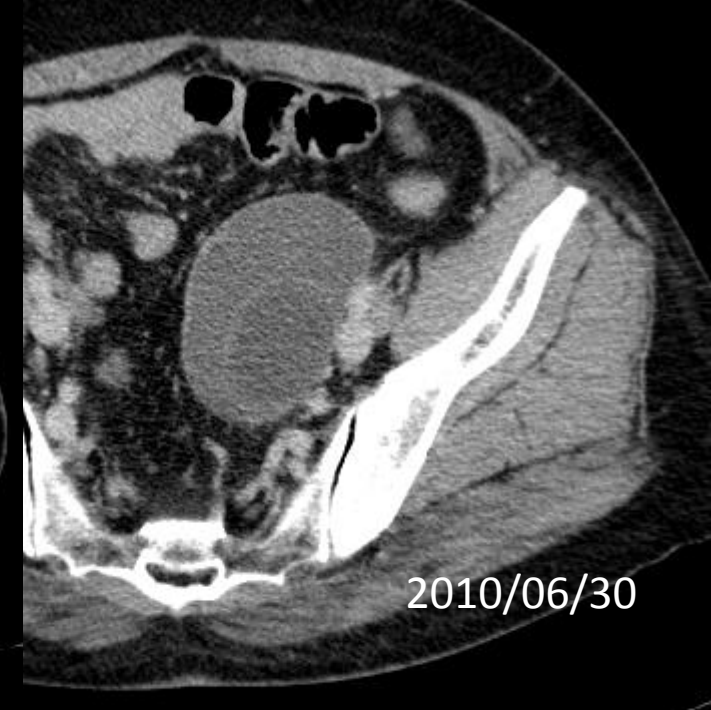

2010/06/30



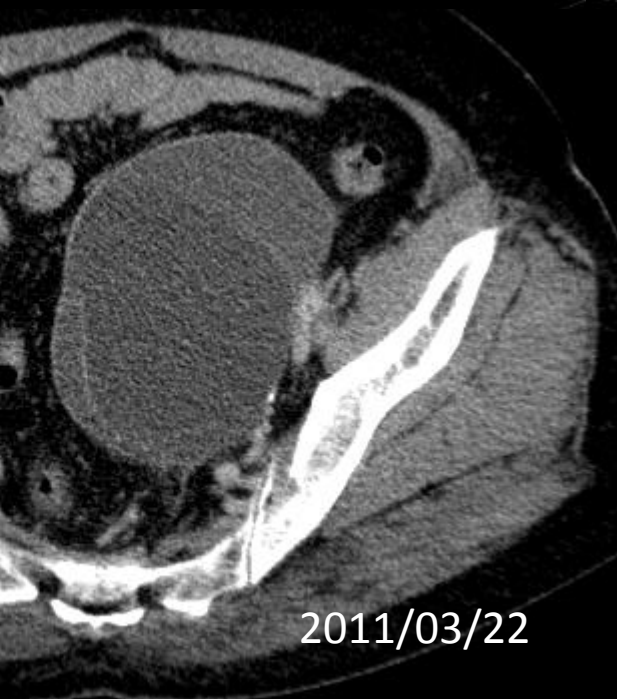

2011/03/22

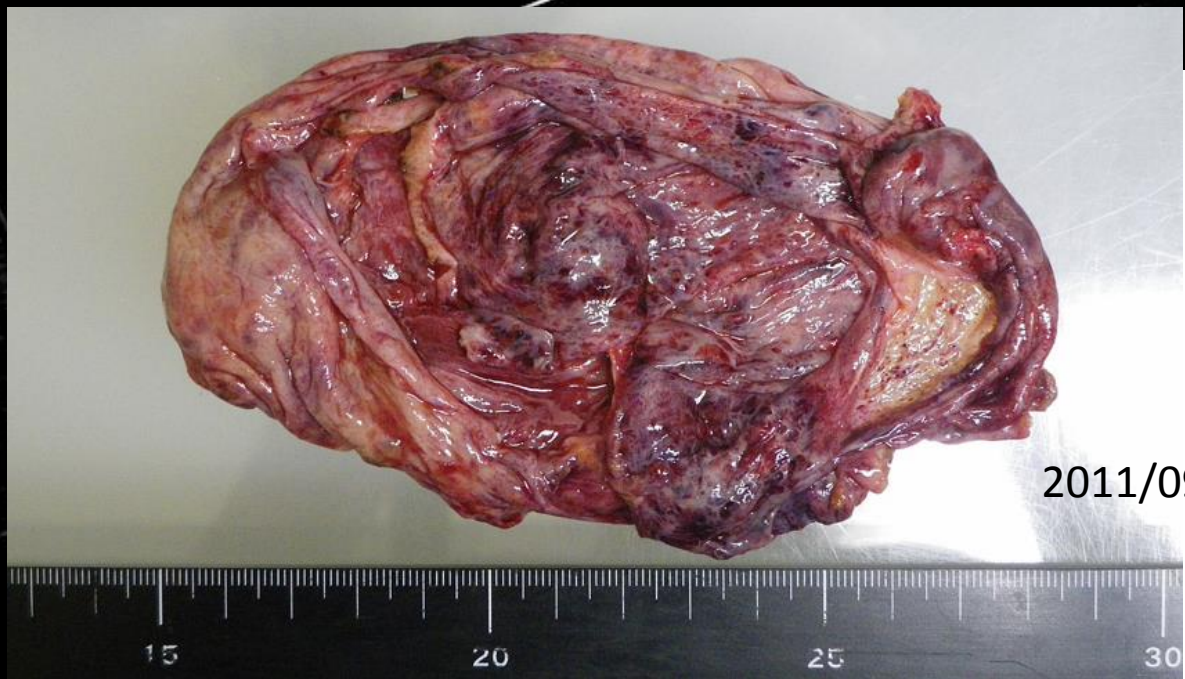

2011/09/28

2011/10/07



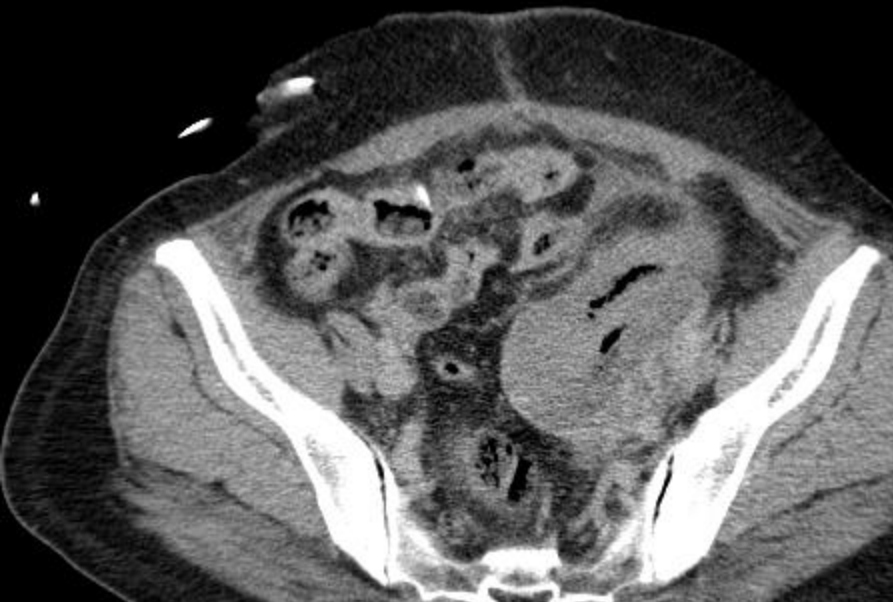

2012/07/06



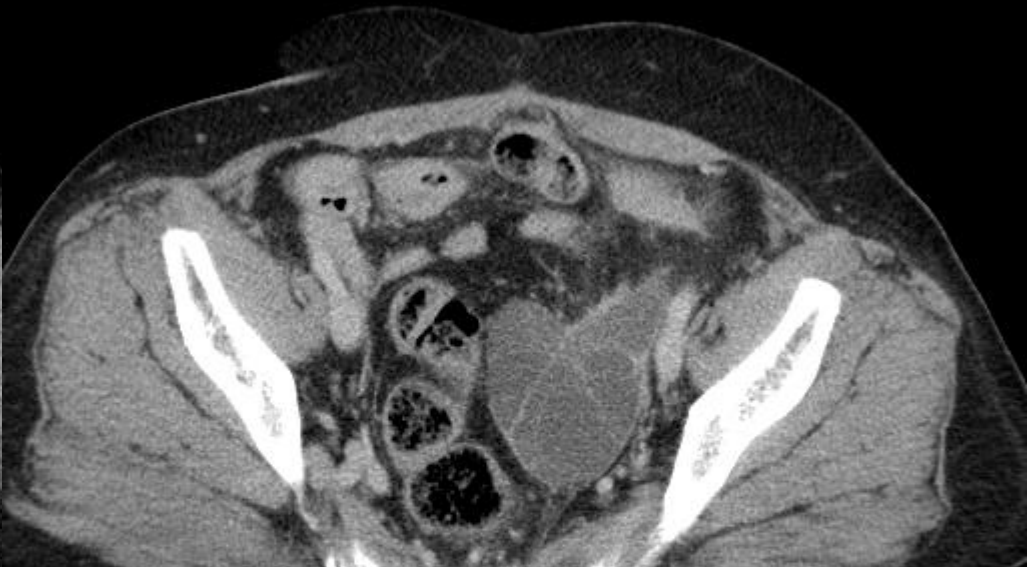

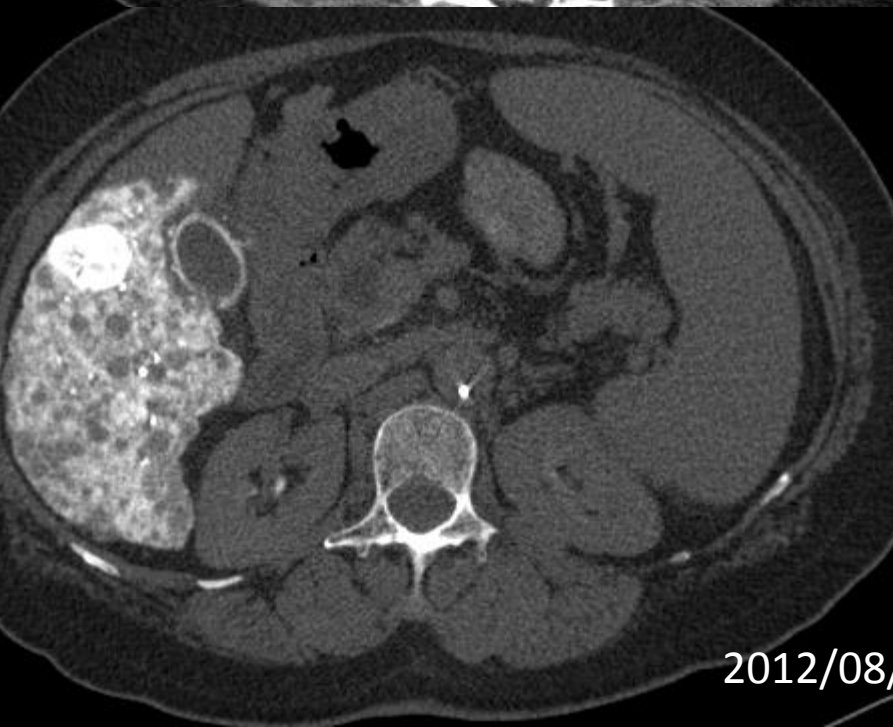

2012/08/13 TACE



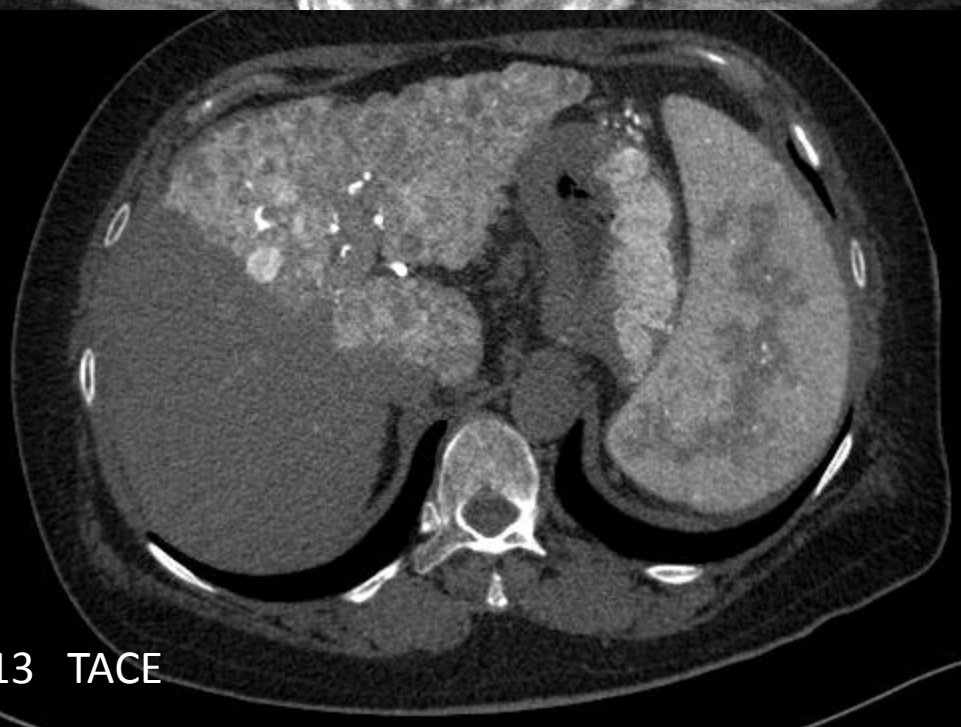

2012/09/26



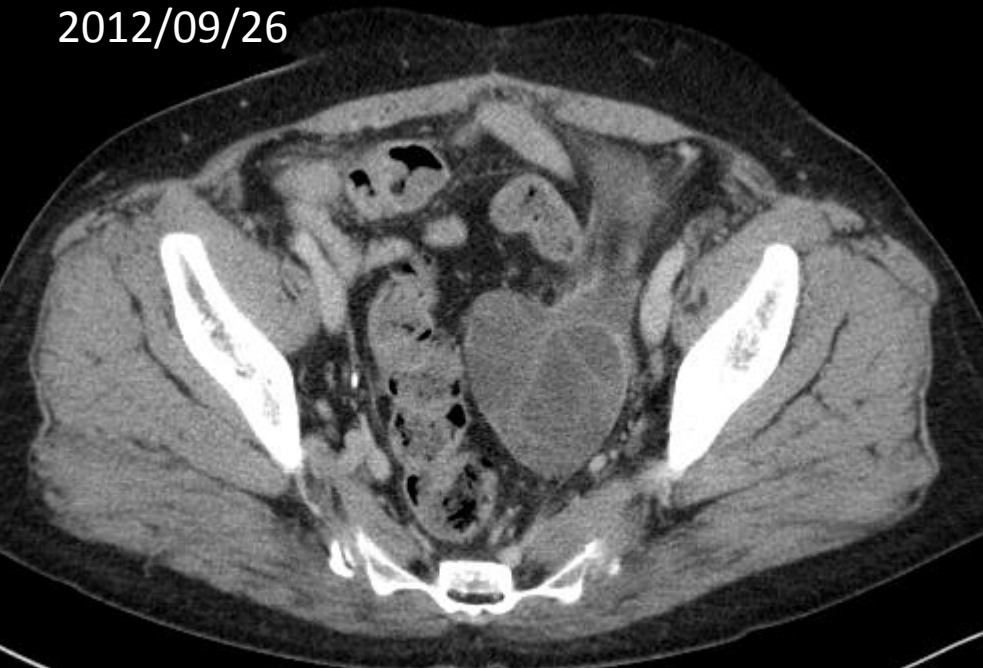

2012/10/15 #2TACE

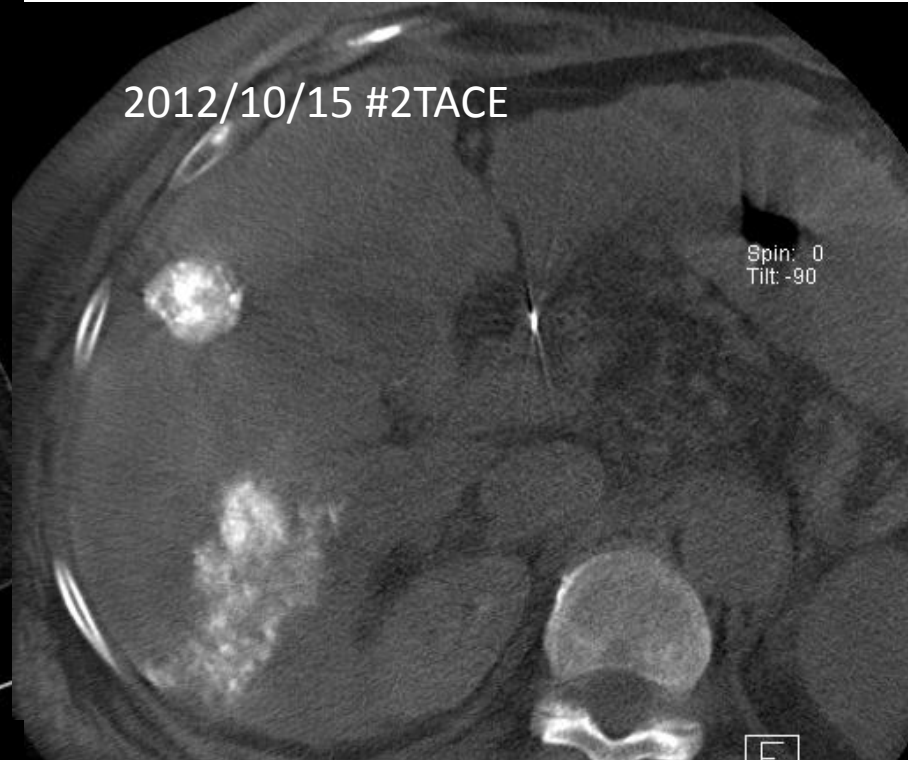

2012/12/21



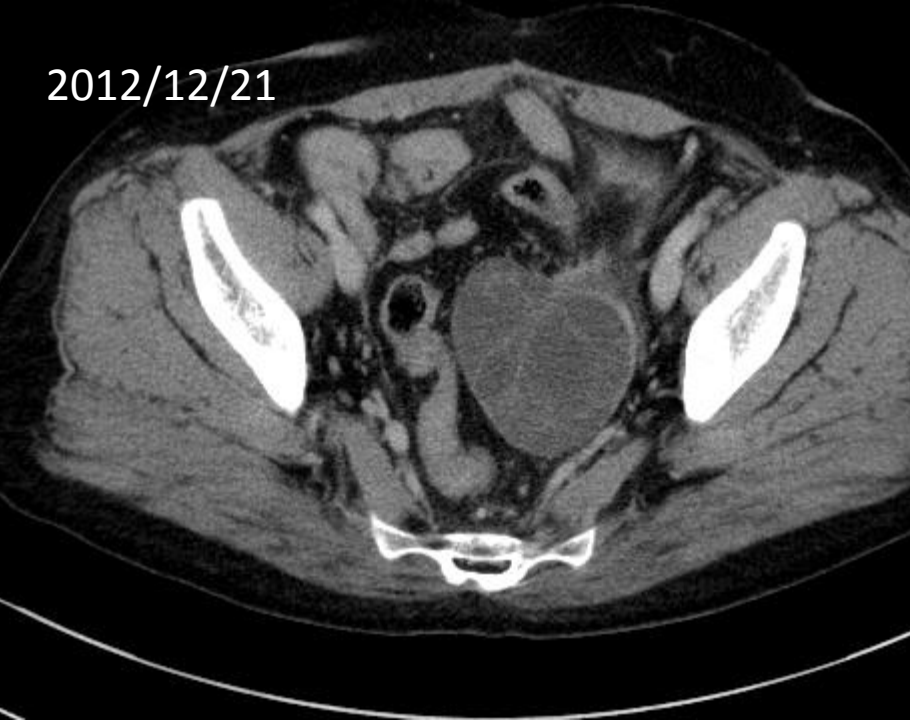

2013/02/05







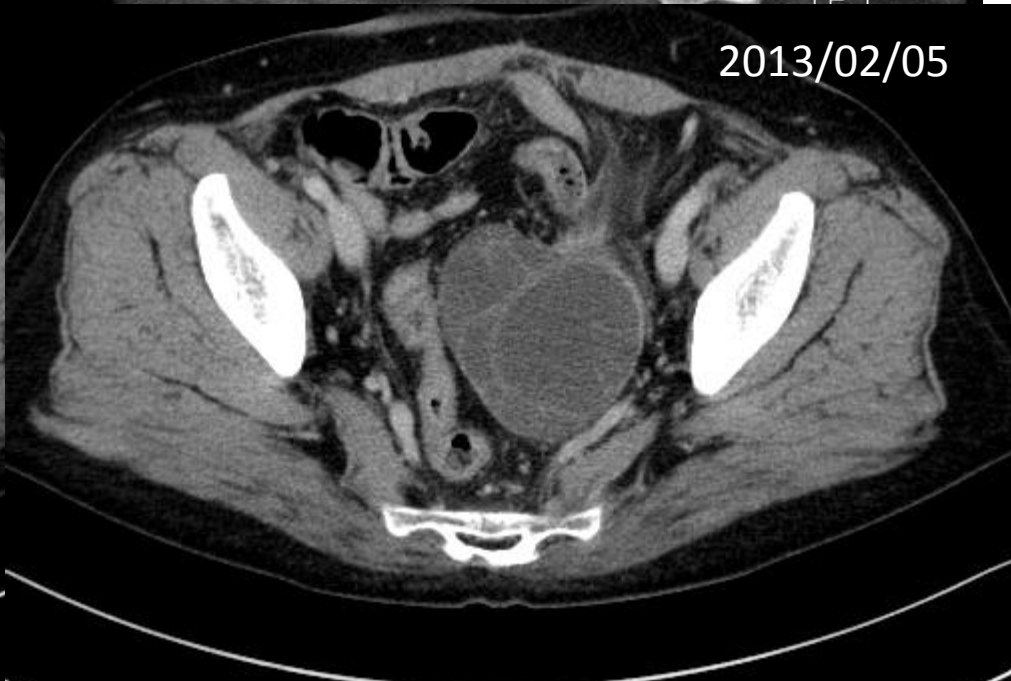

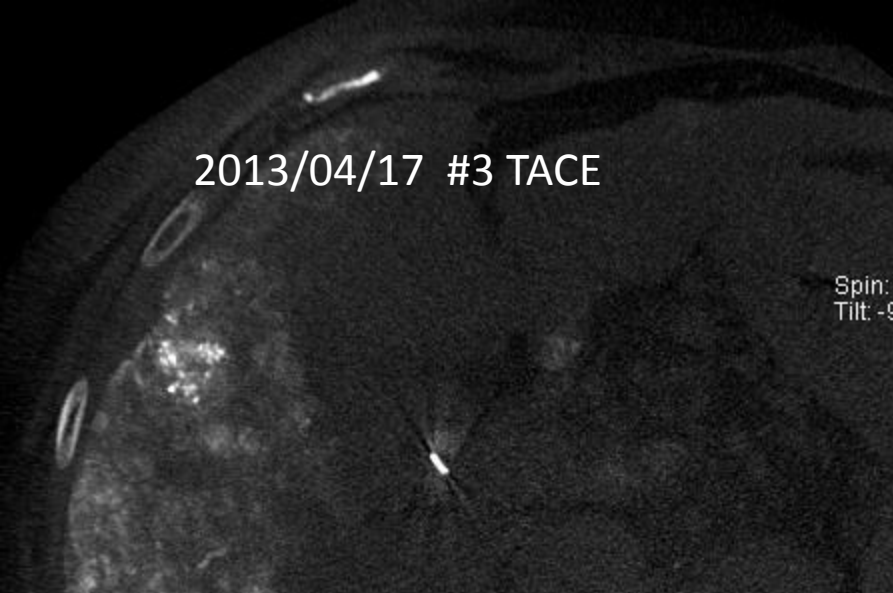

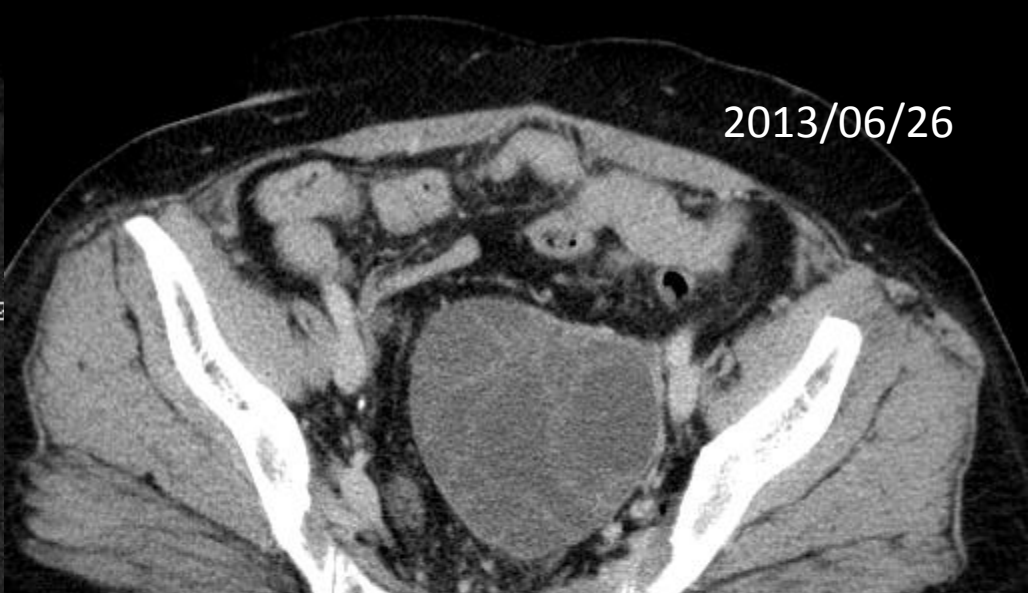

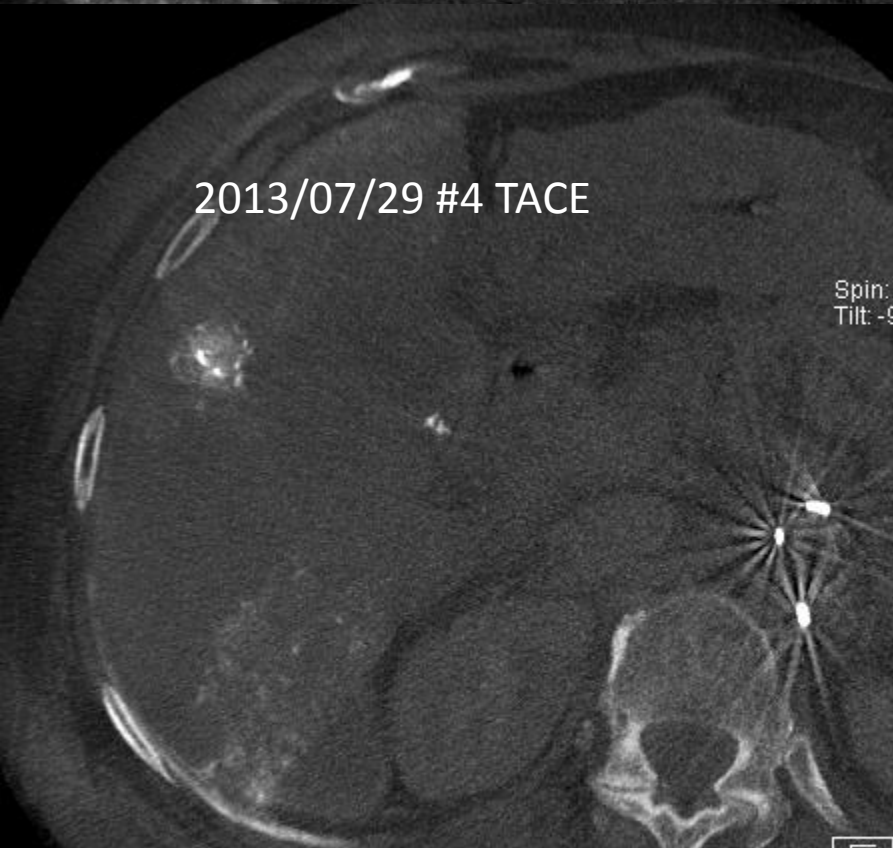

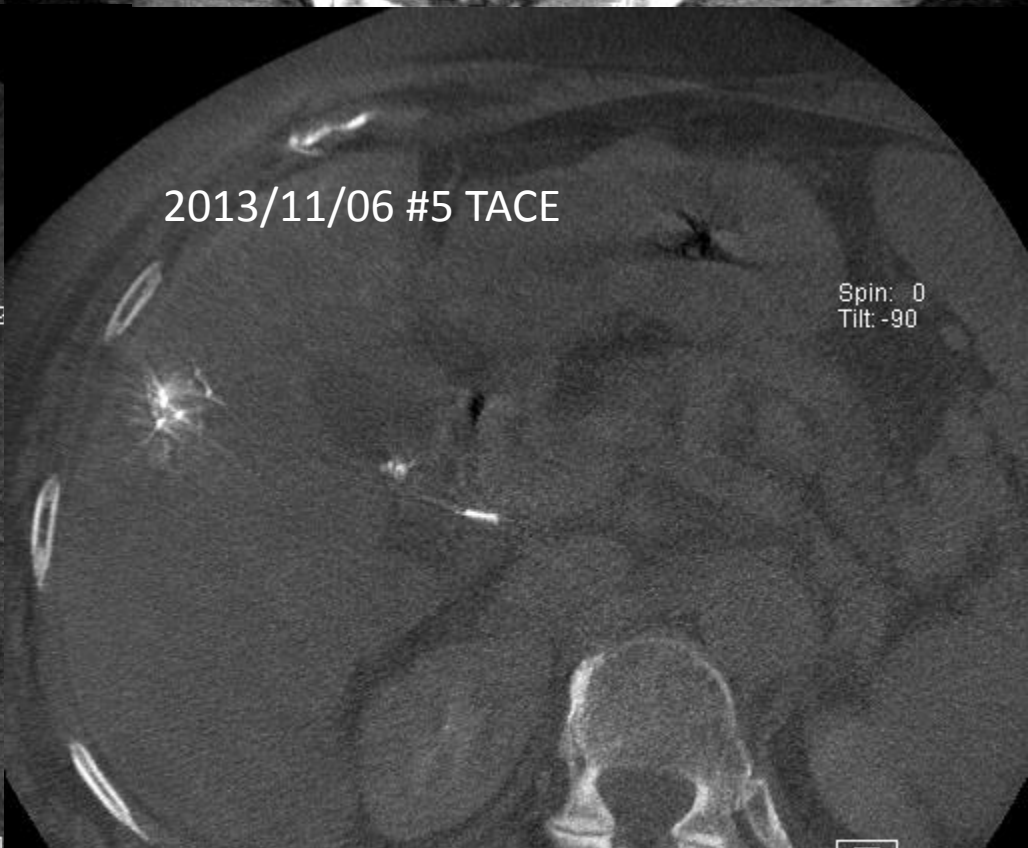

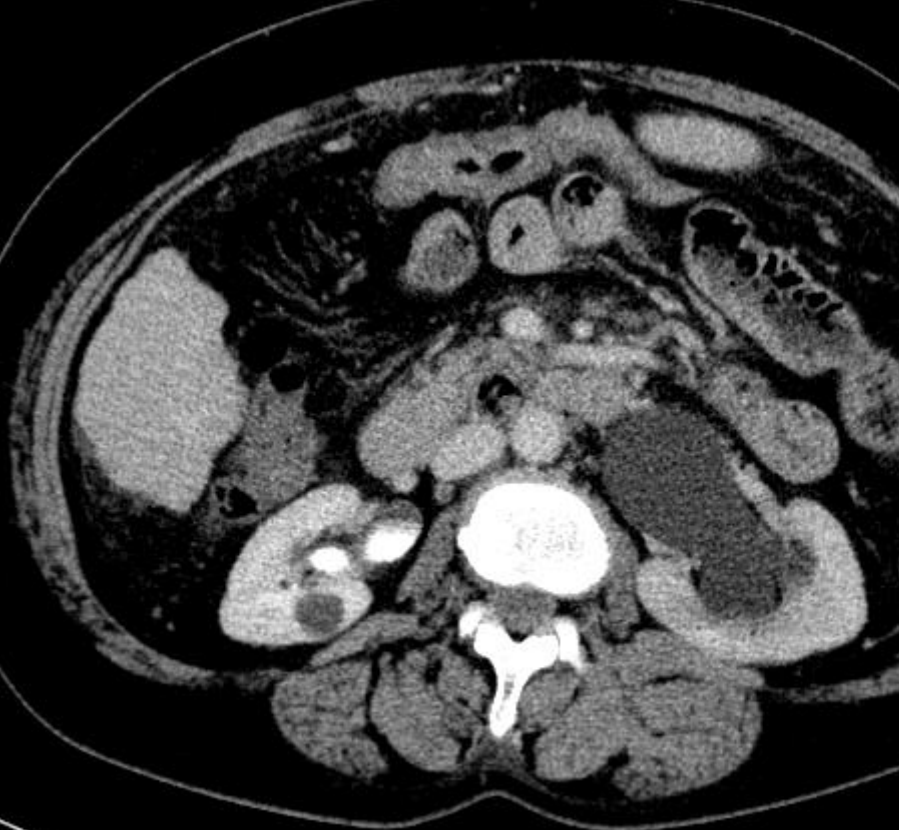

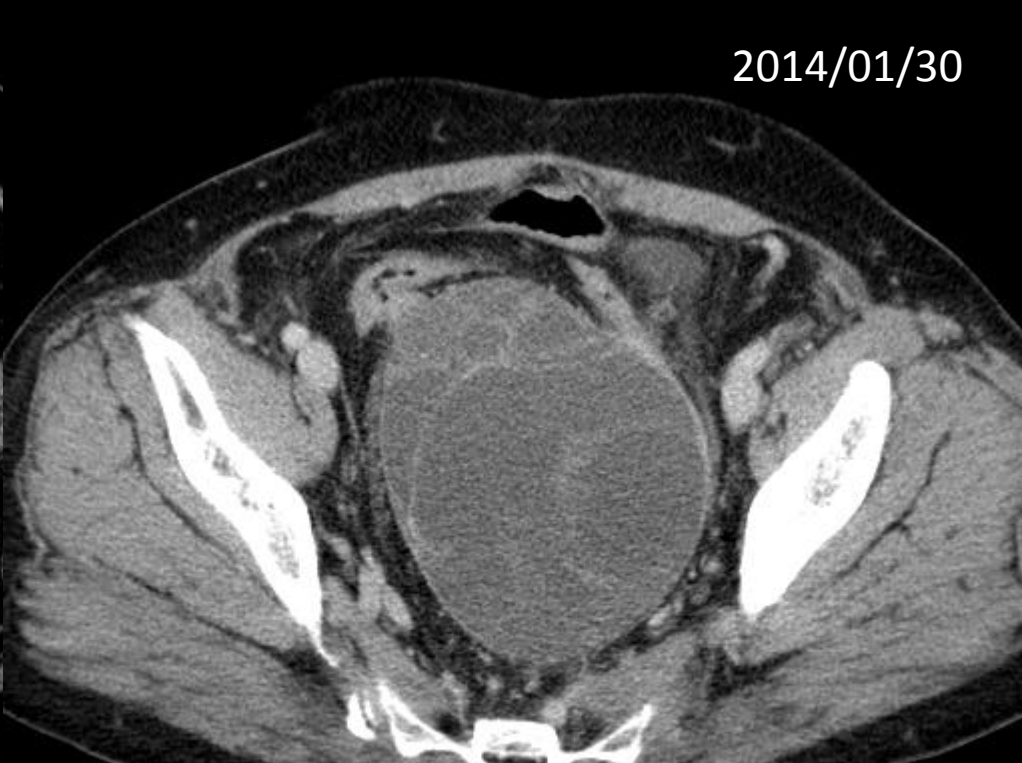

2014/01/30



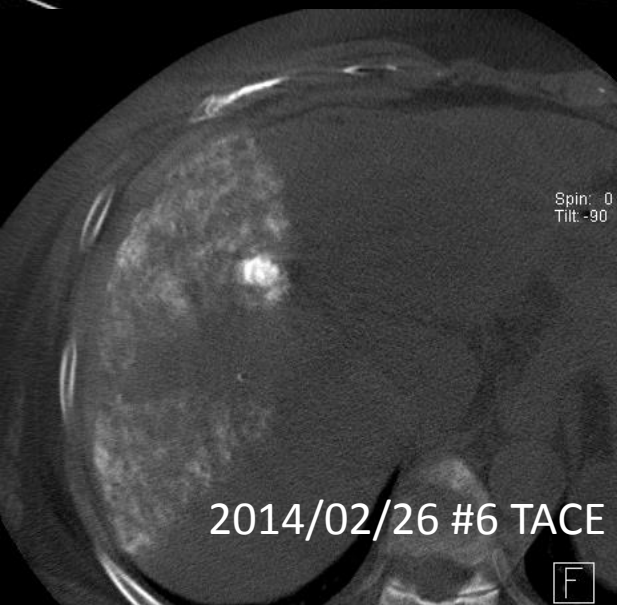

Spin: 0
Tilt: -90

2014/02/26 #6 TACE



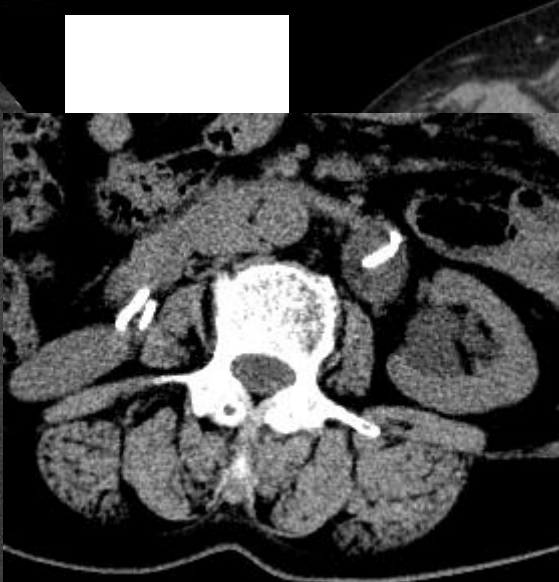

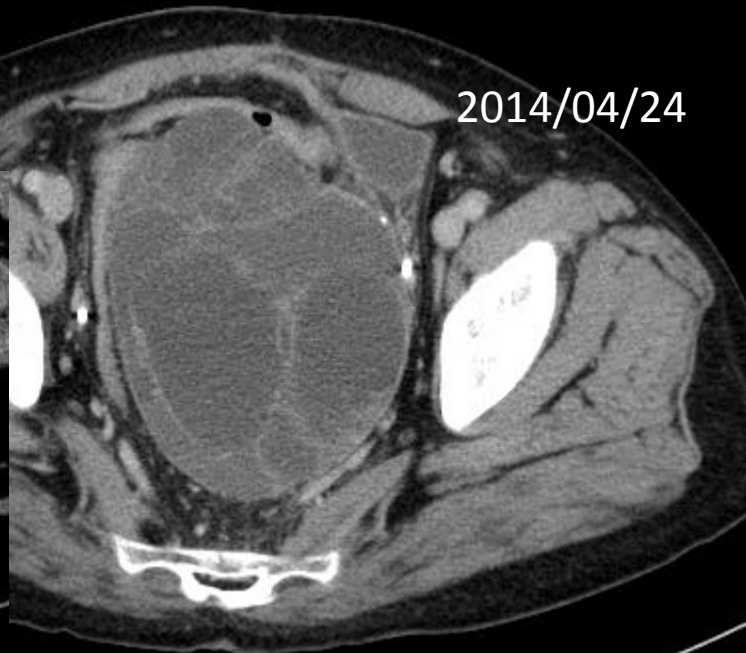

2014/04/24

2014/10/08



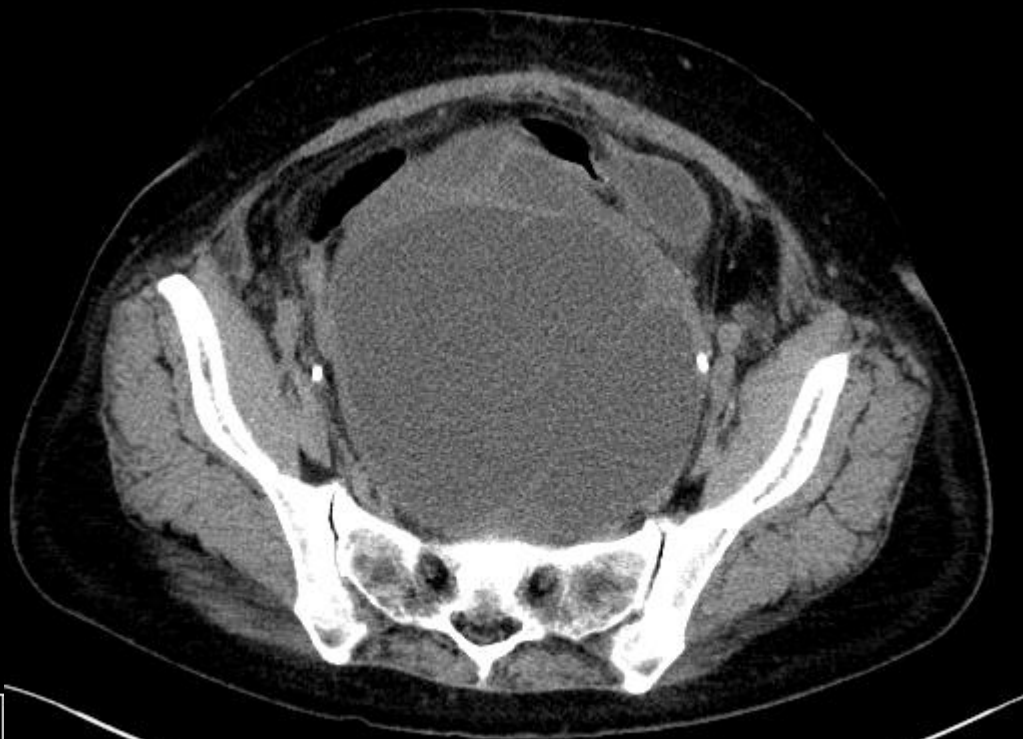

A



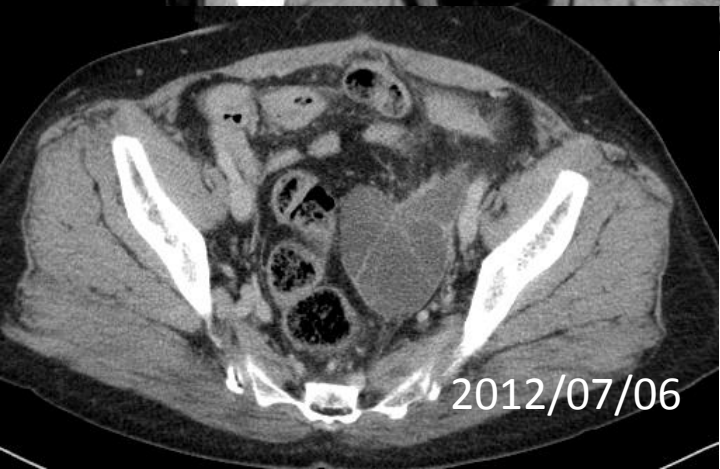

2012/07/06



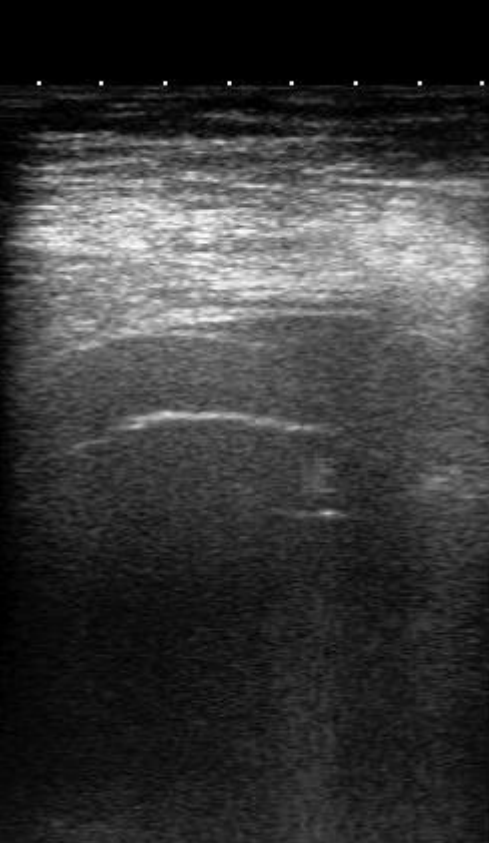

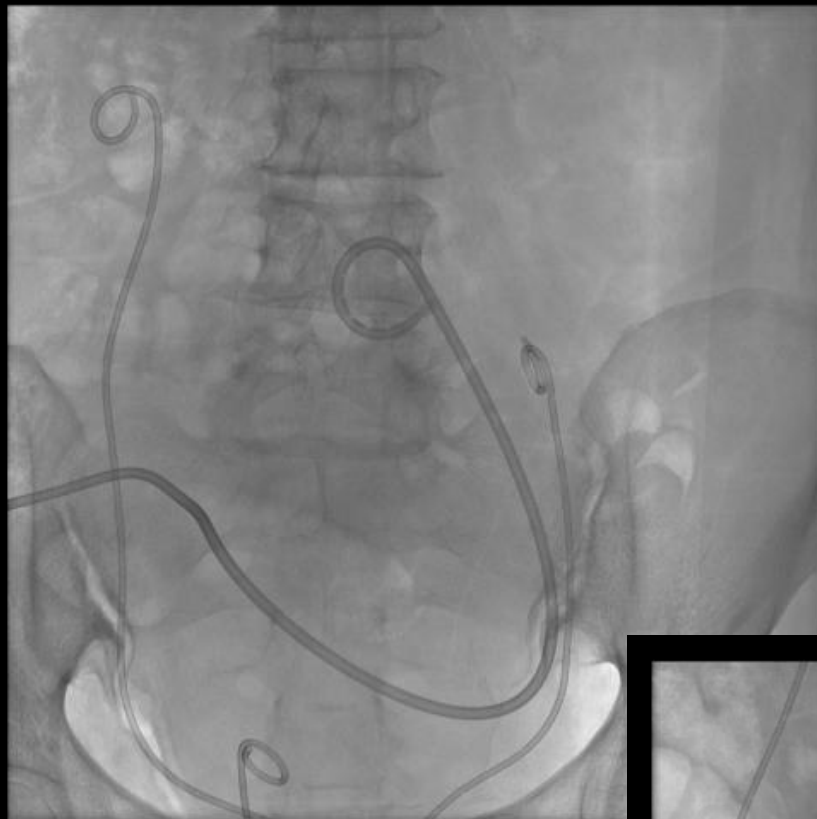

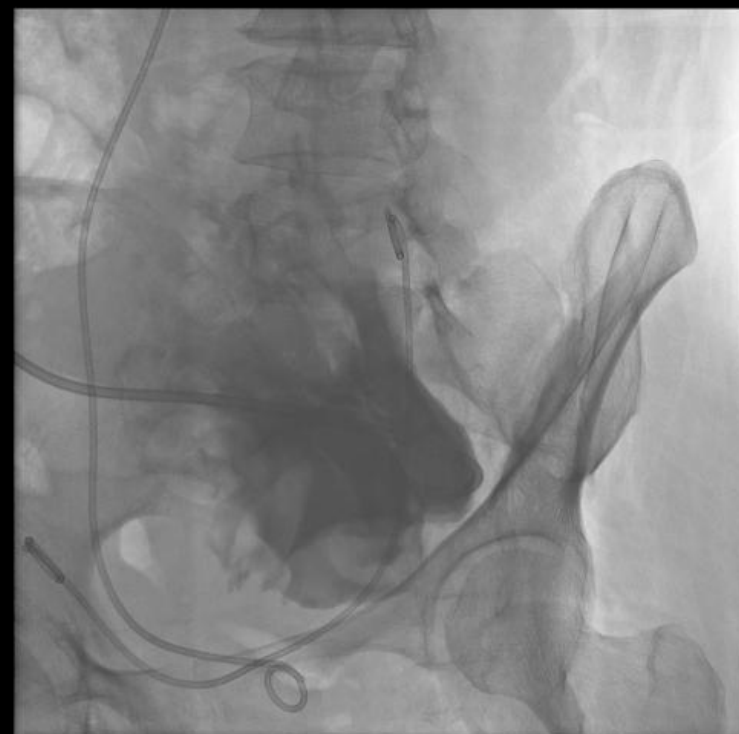

2014/11/04

