2回目のBRTOが出来なかった症例

- 2010 C型肝炎のため、近医通院中。
- 2013/9/11 食道静脈瘤加療のため紹介となる。
- 9/18内視鏡： 胃静脈瘤Lg-cf F3 RC(-)
食道 Lm F2 Cb RC(-)
- 9/27 EIS EVL
- 2014/3/24 BRTO#1



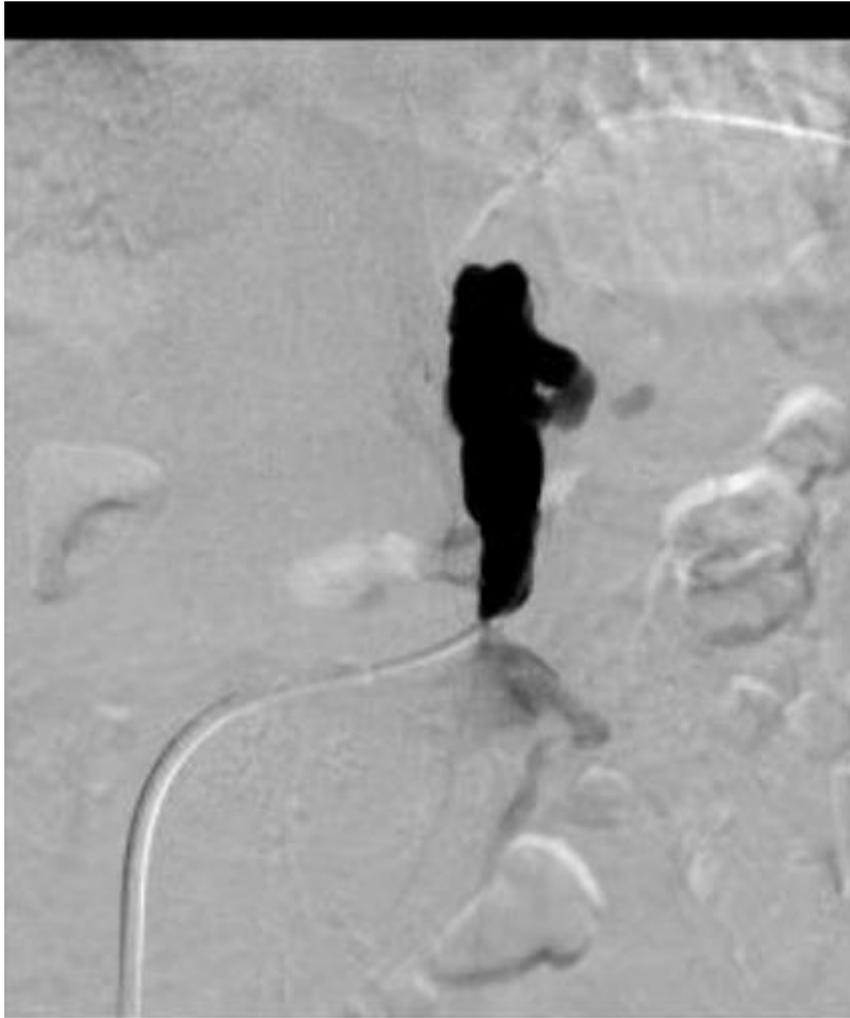

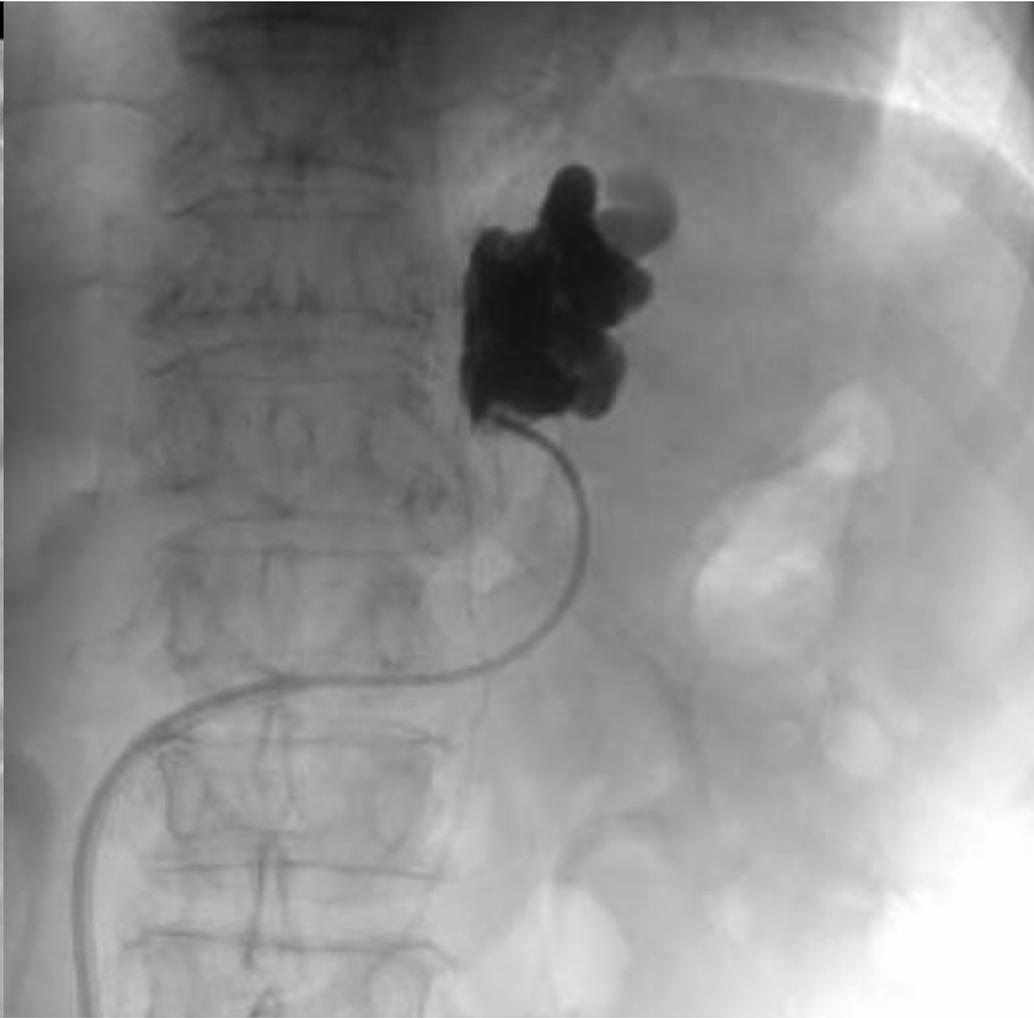

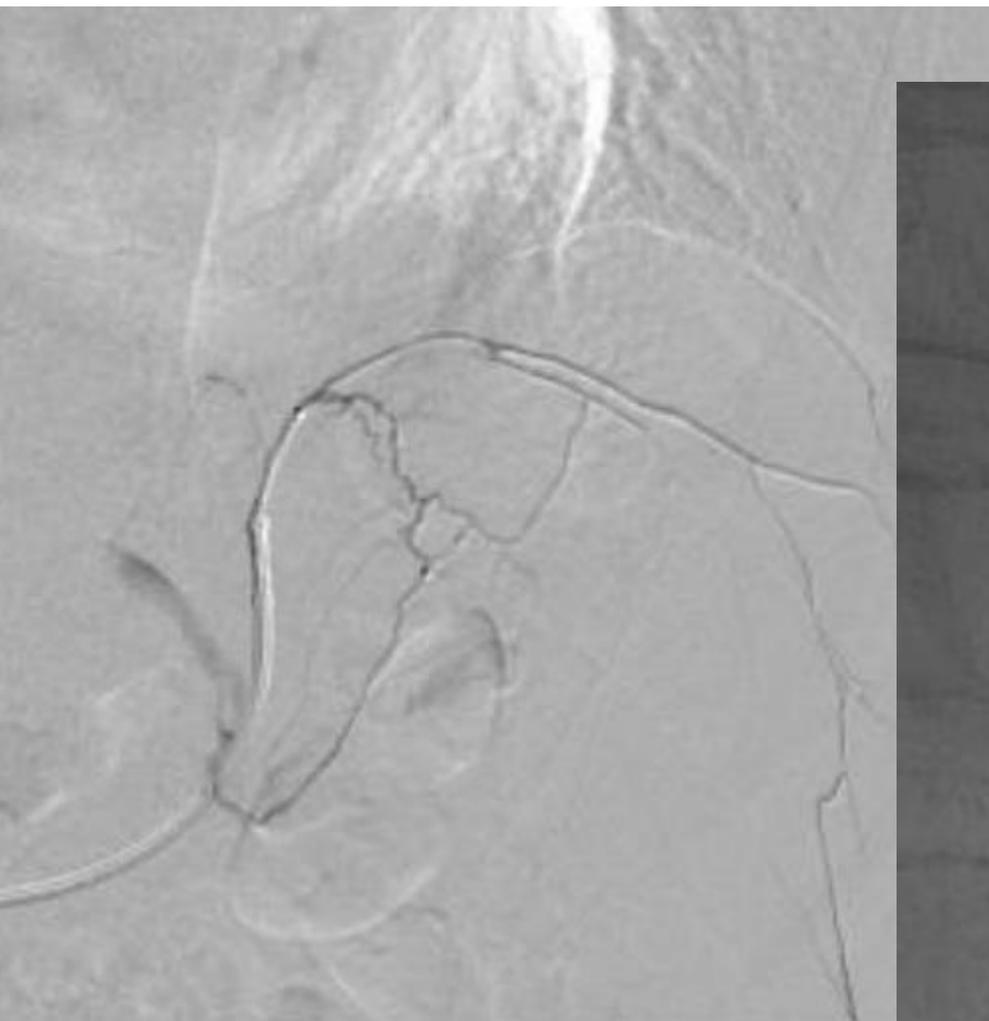

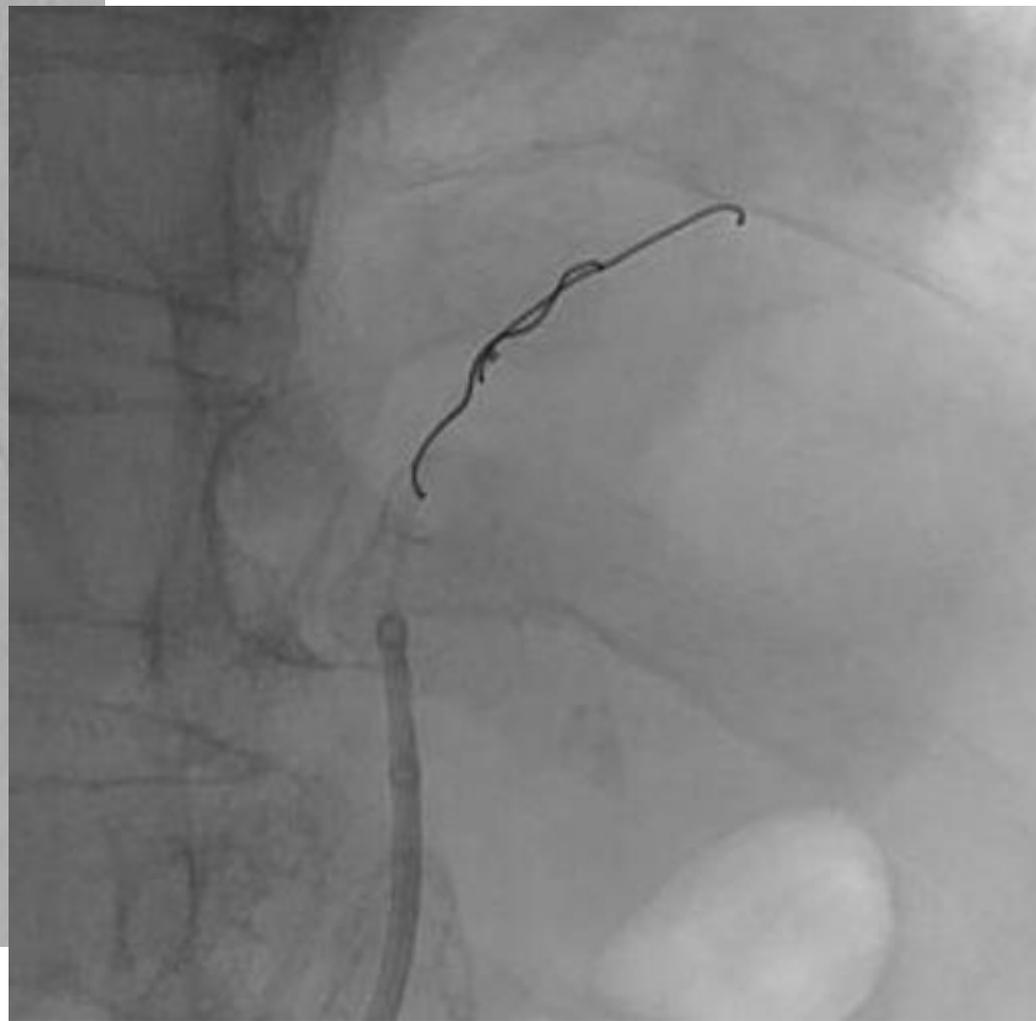

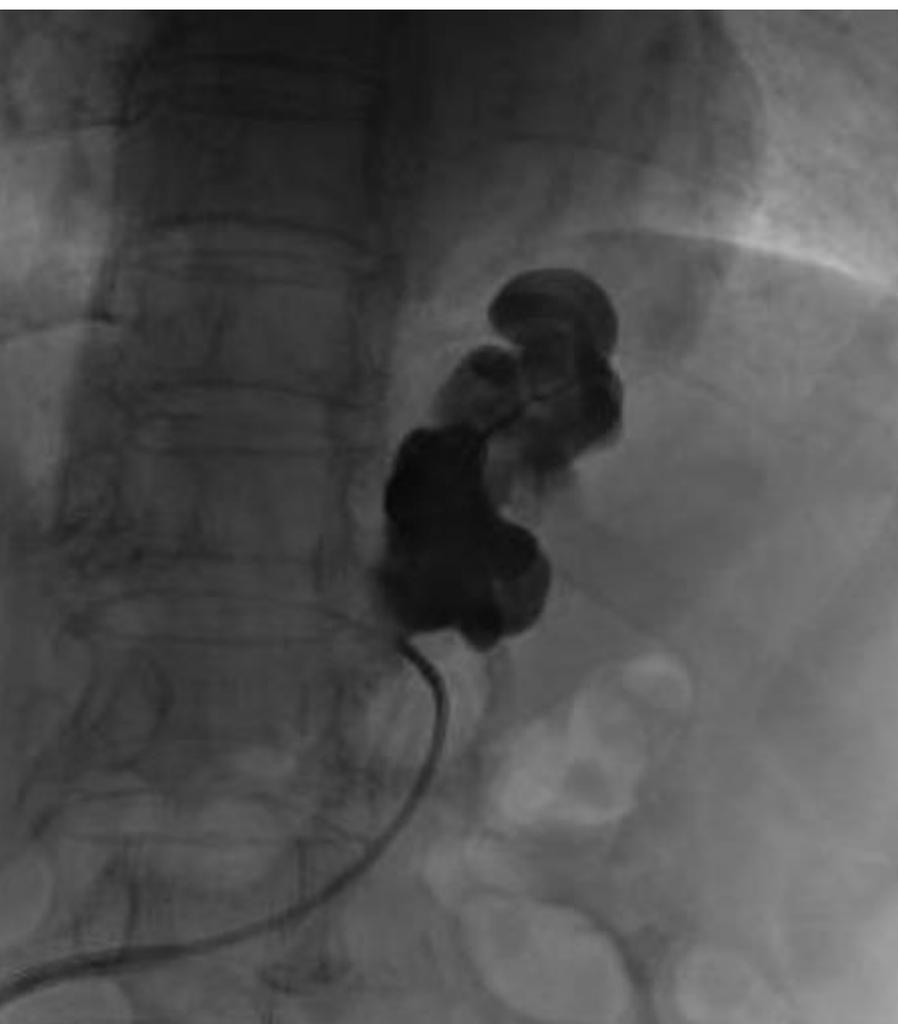

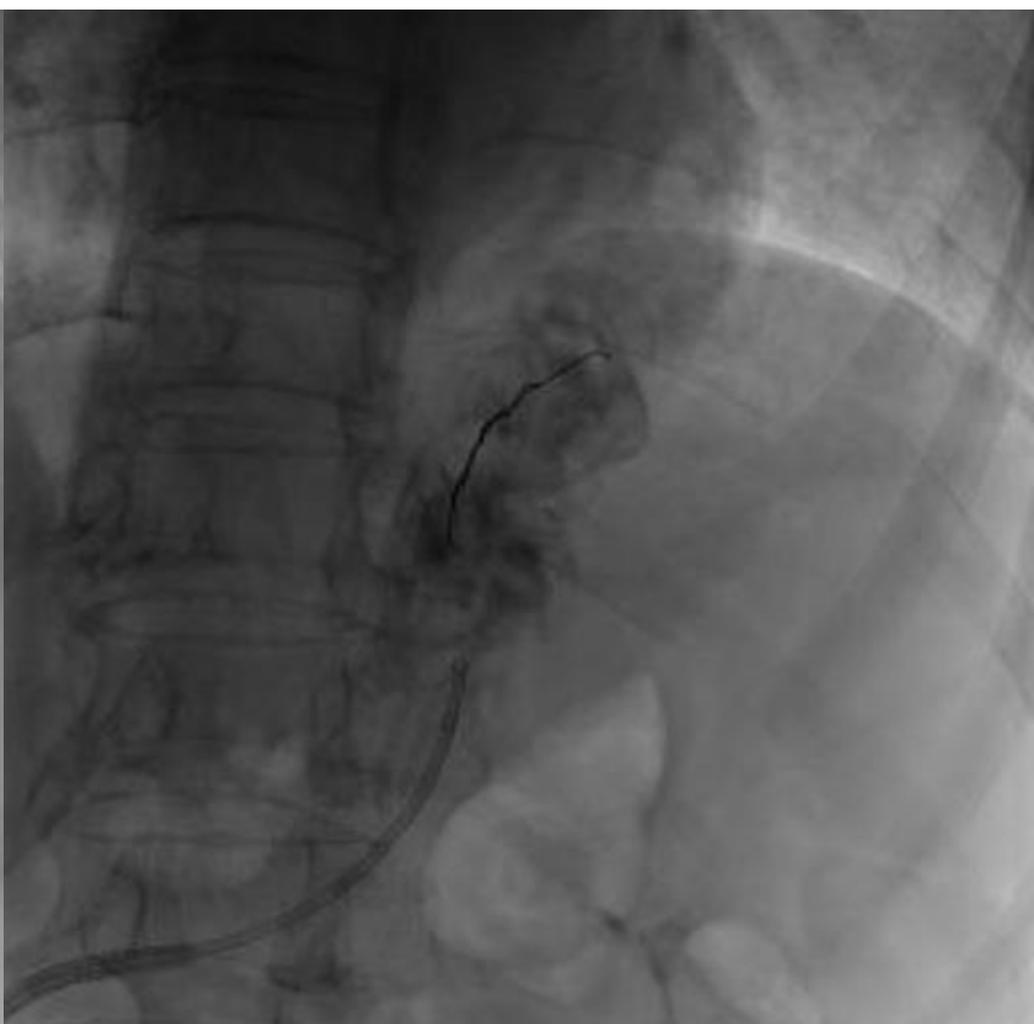

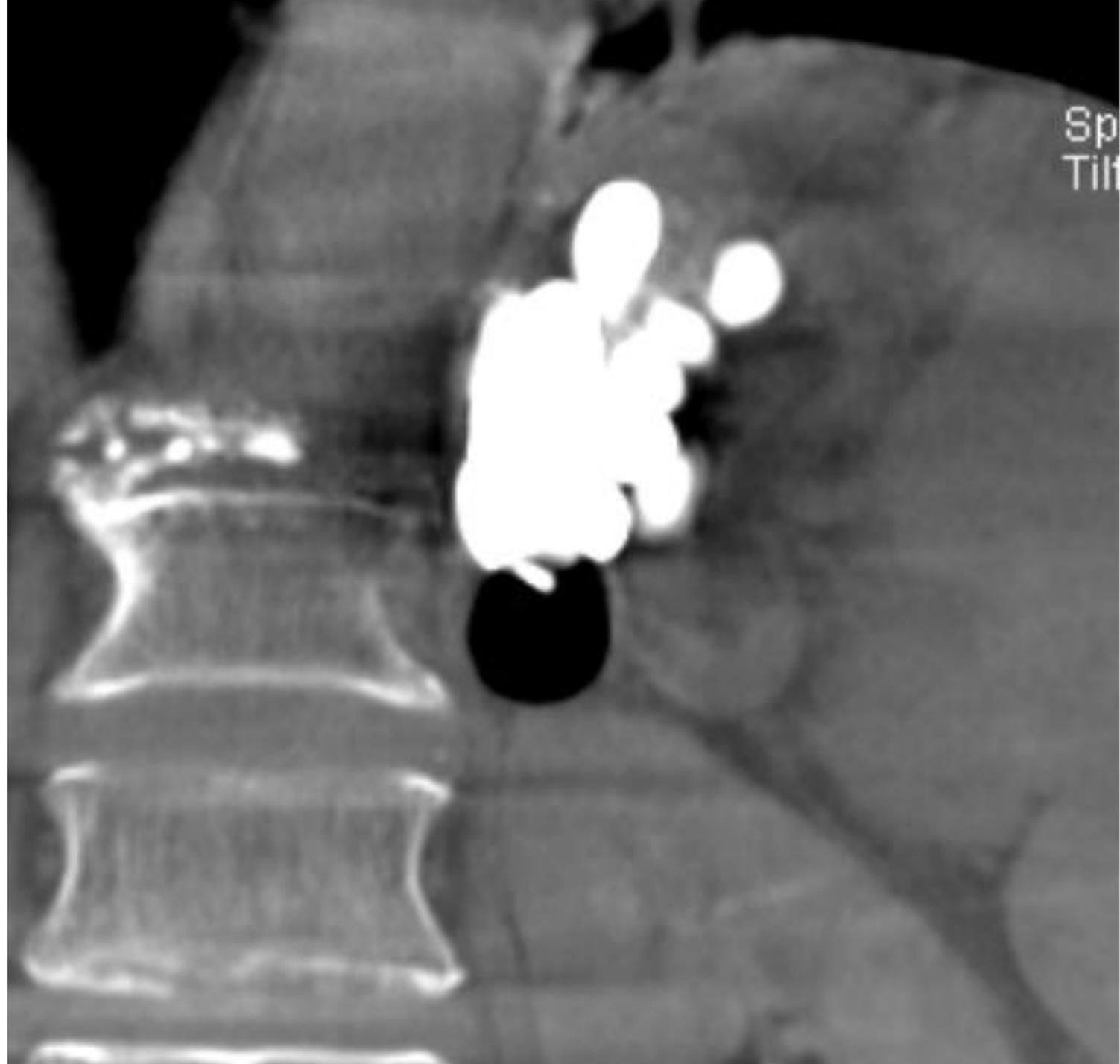

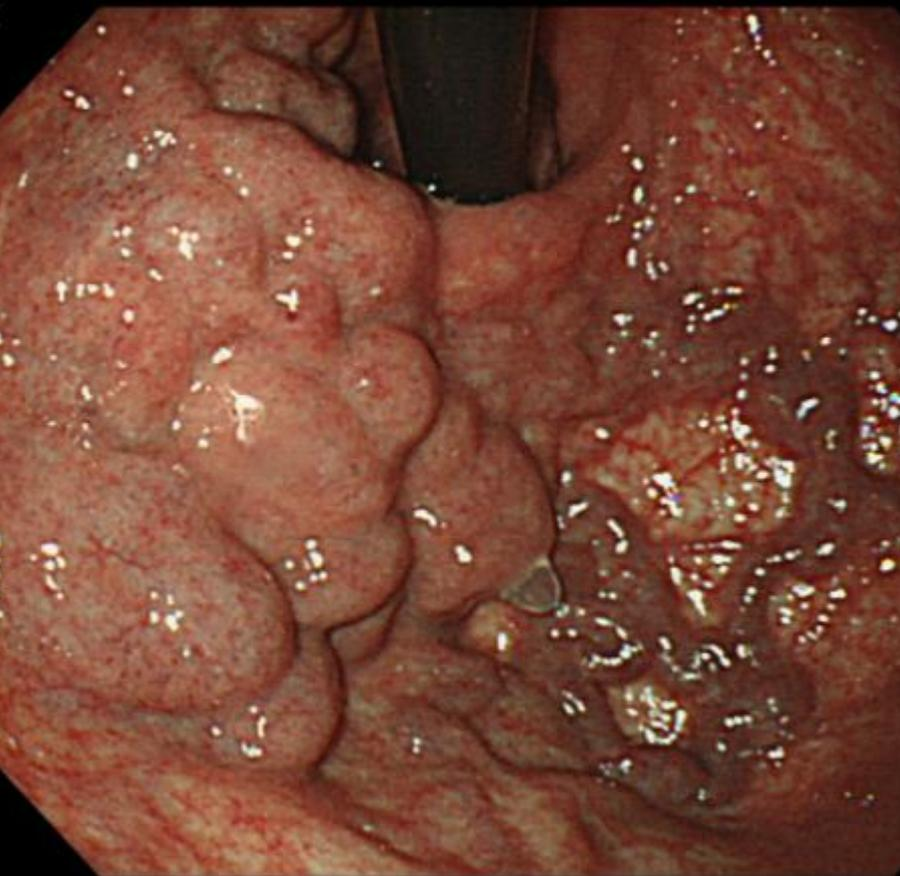

2014/03/19



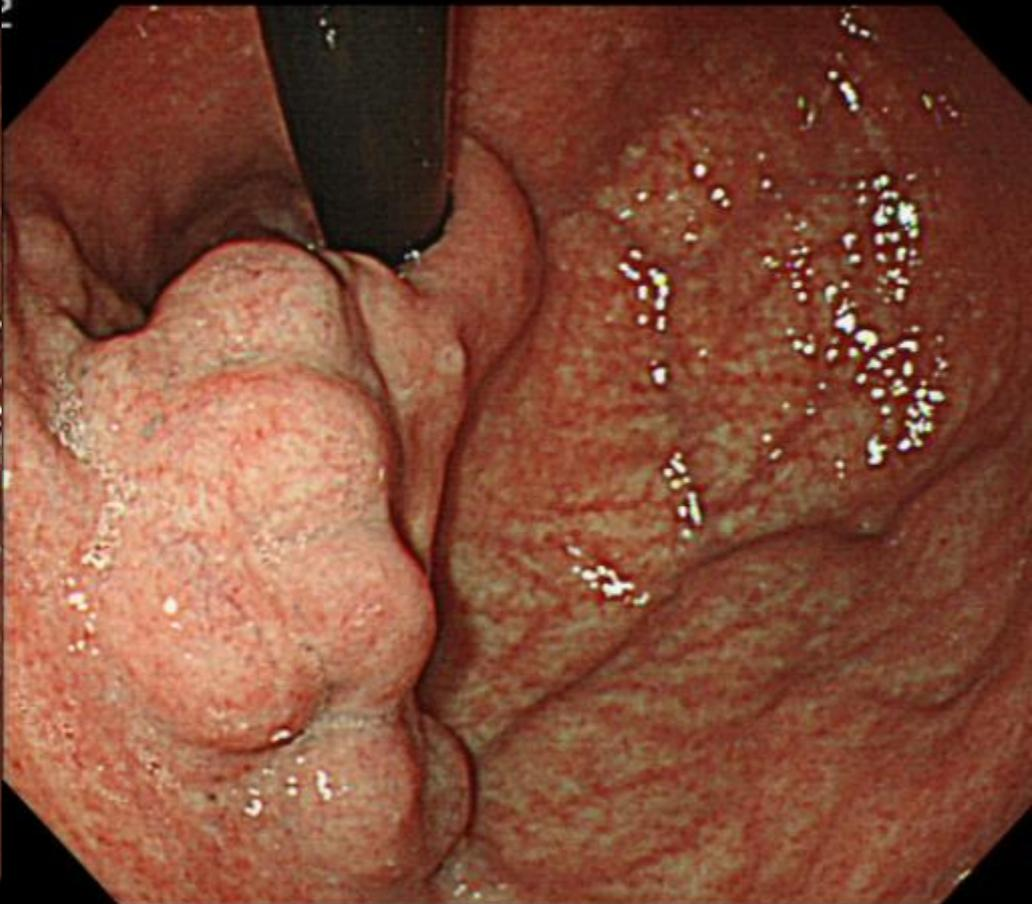

2015/04/01

- 内視鏡 前回よりやや目立つ印象、
CTの評価は？
- 腹部CT 胃静脈瘤：前回より目立ちます。

新しいHCC出現 自治医大でRFA予定





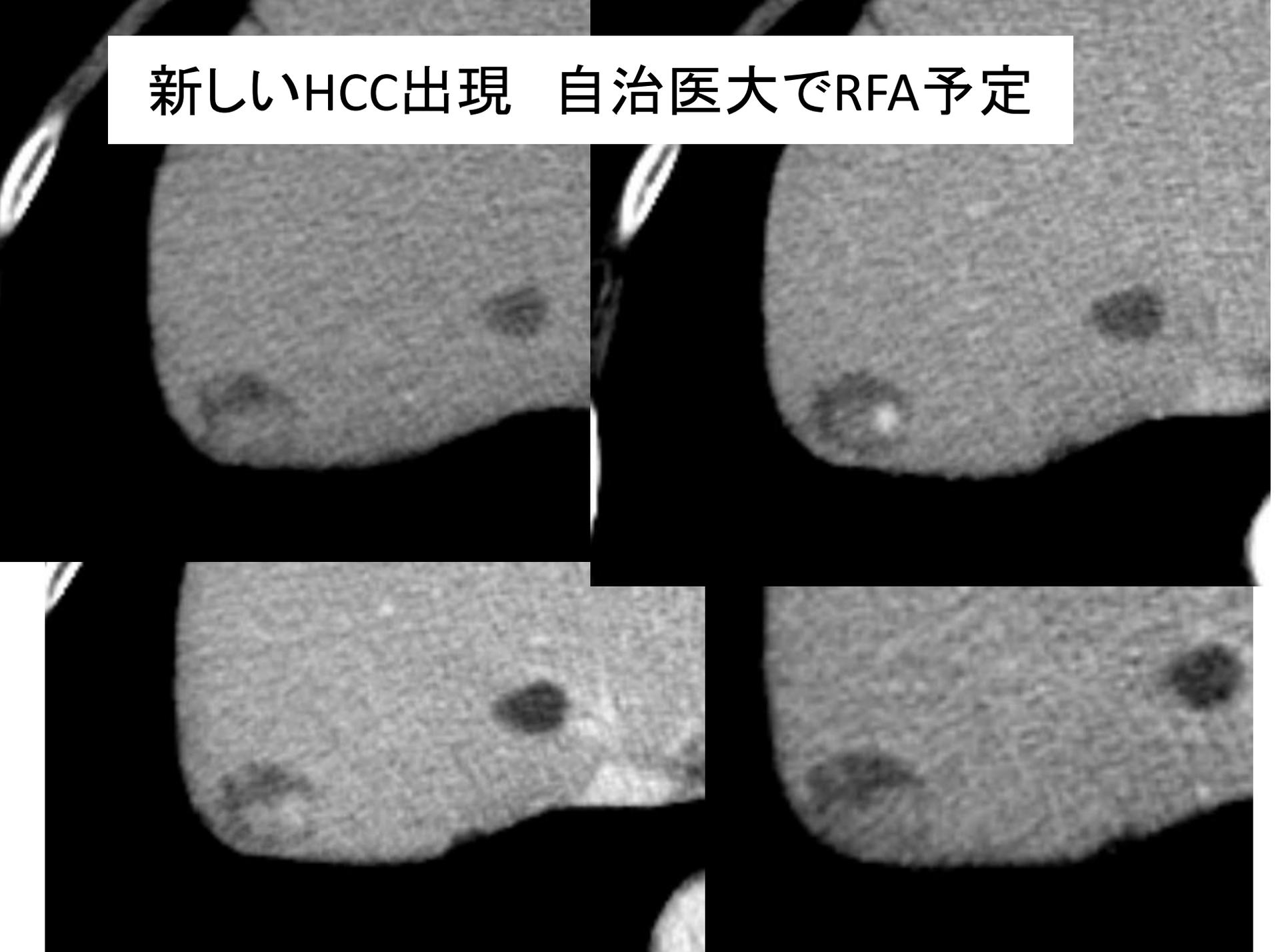

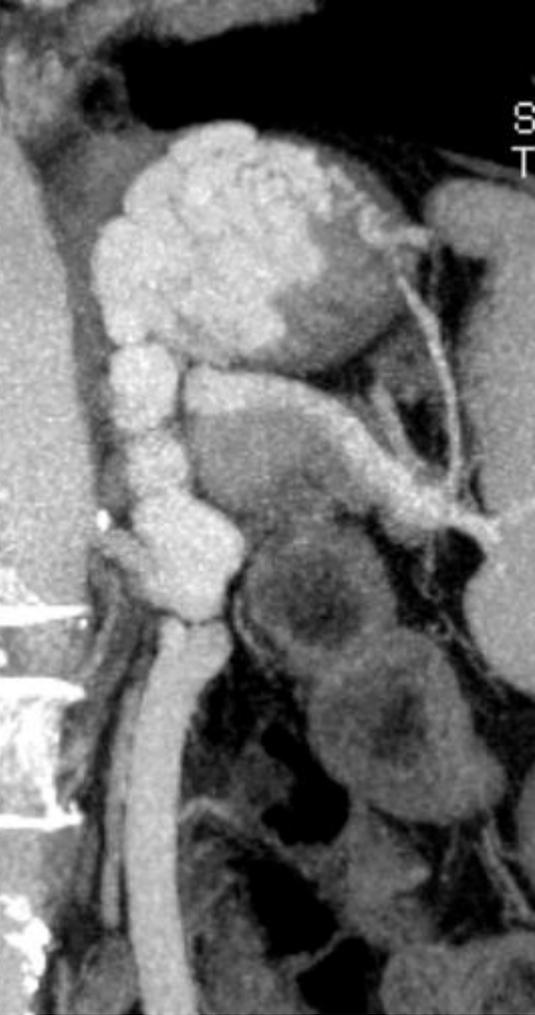

2014/02/26

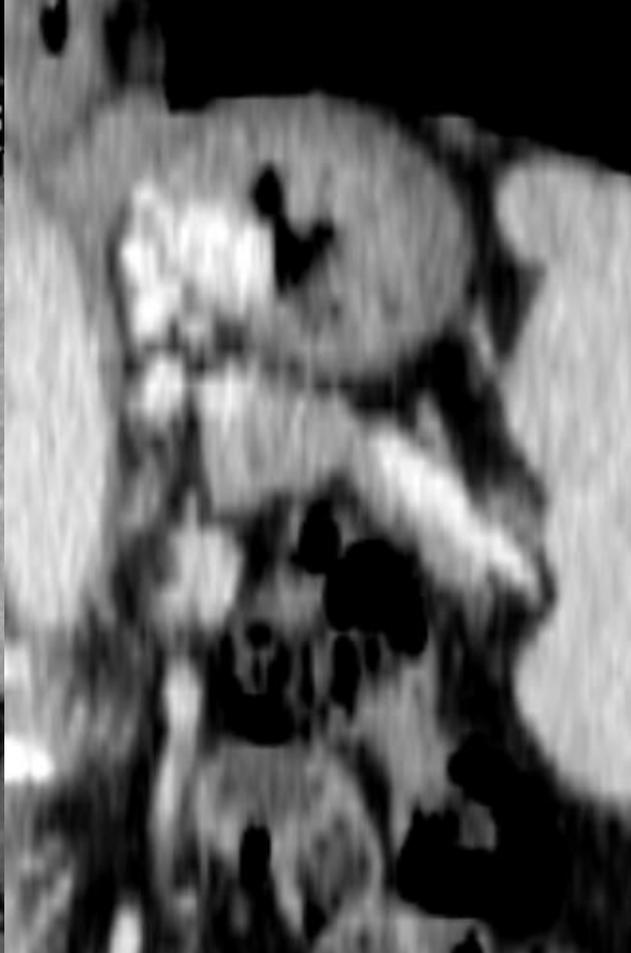

11/26

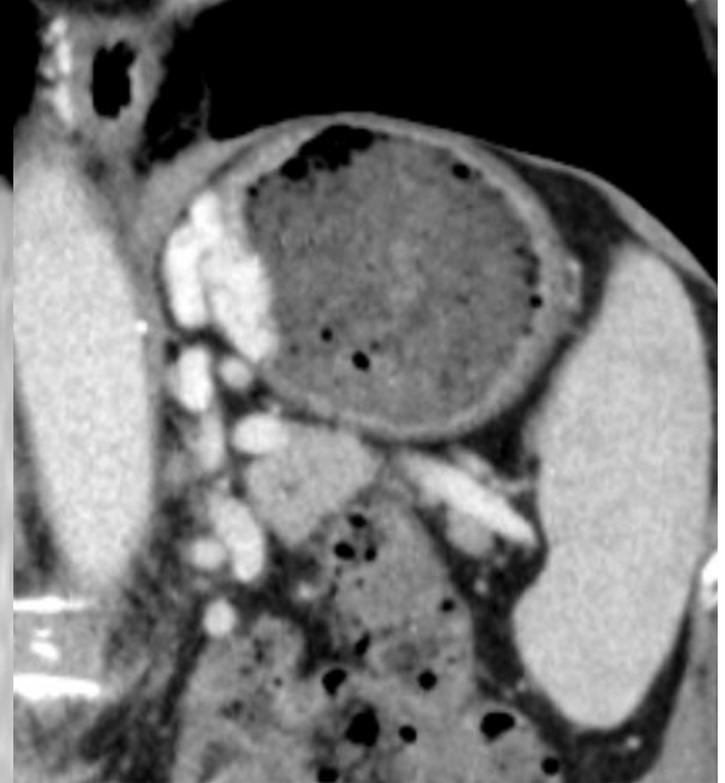

2015/04/06

RFA前に当院でBRTOを！



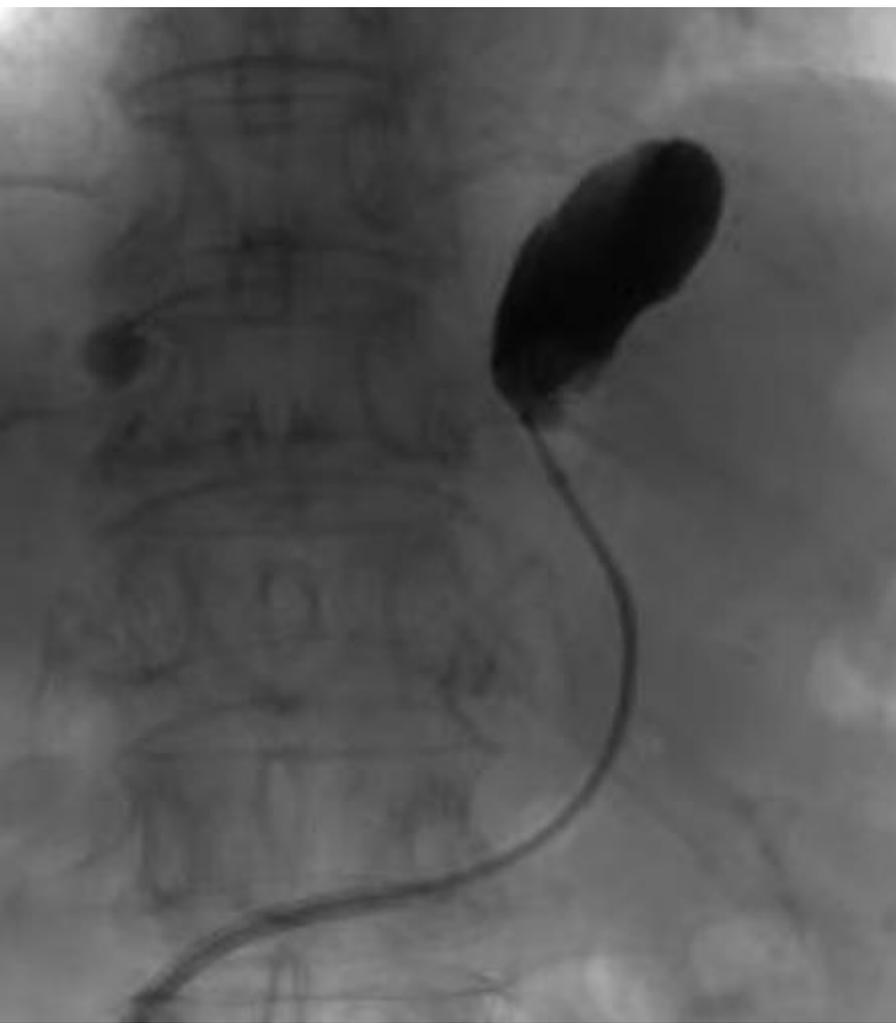

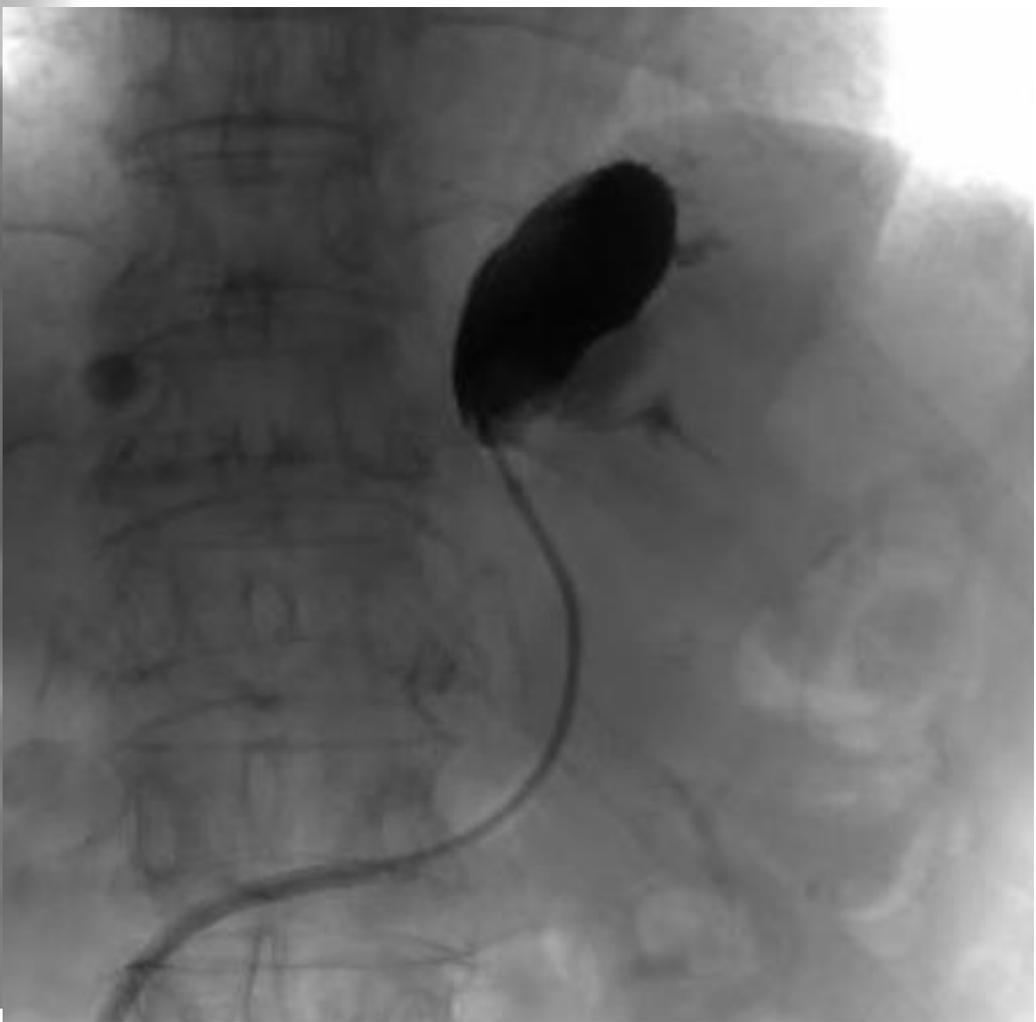

2015/05/08



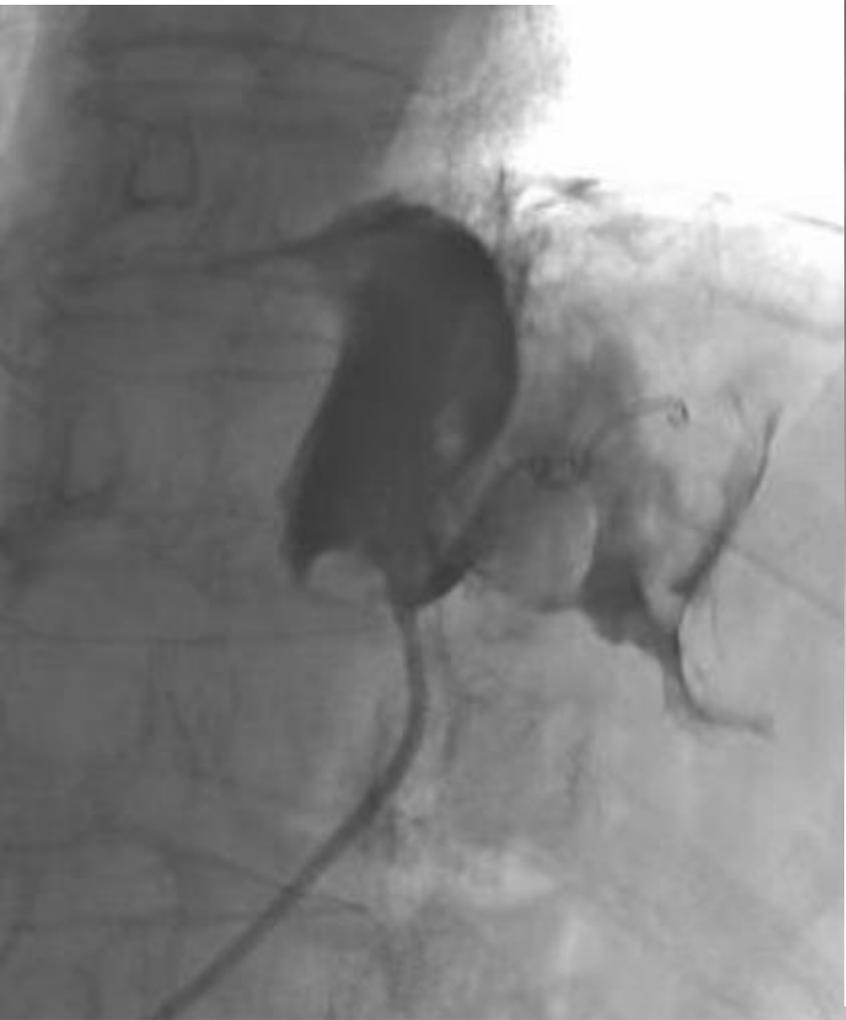

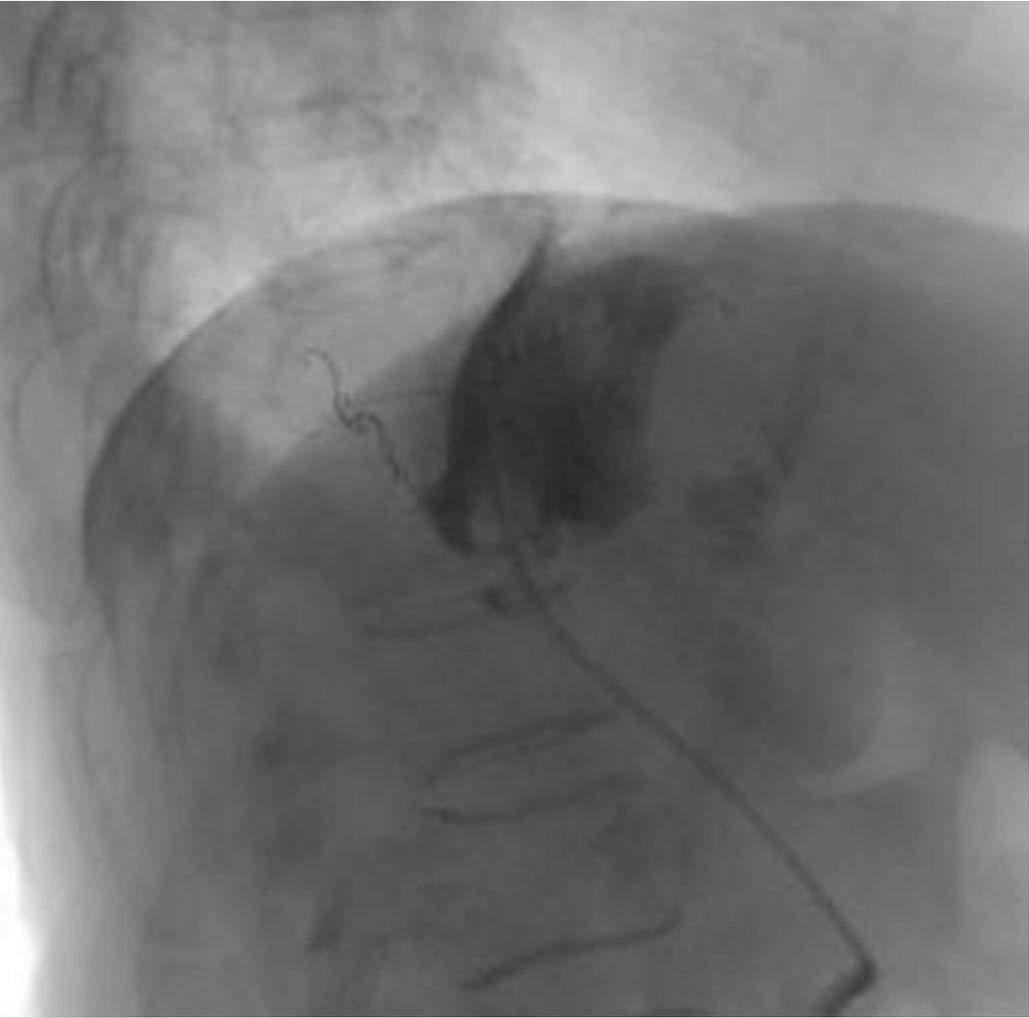

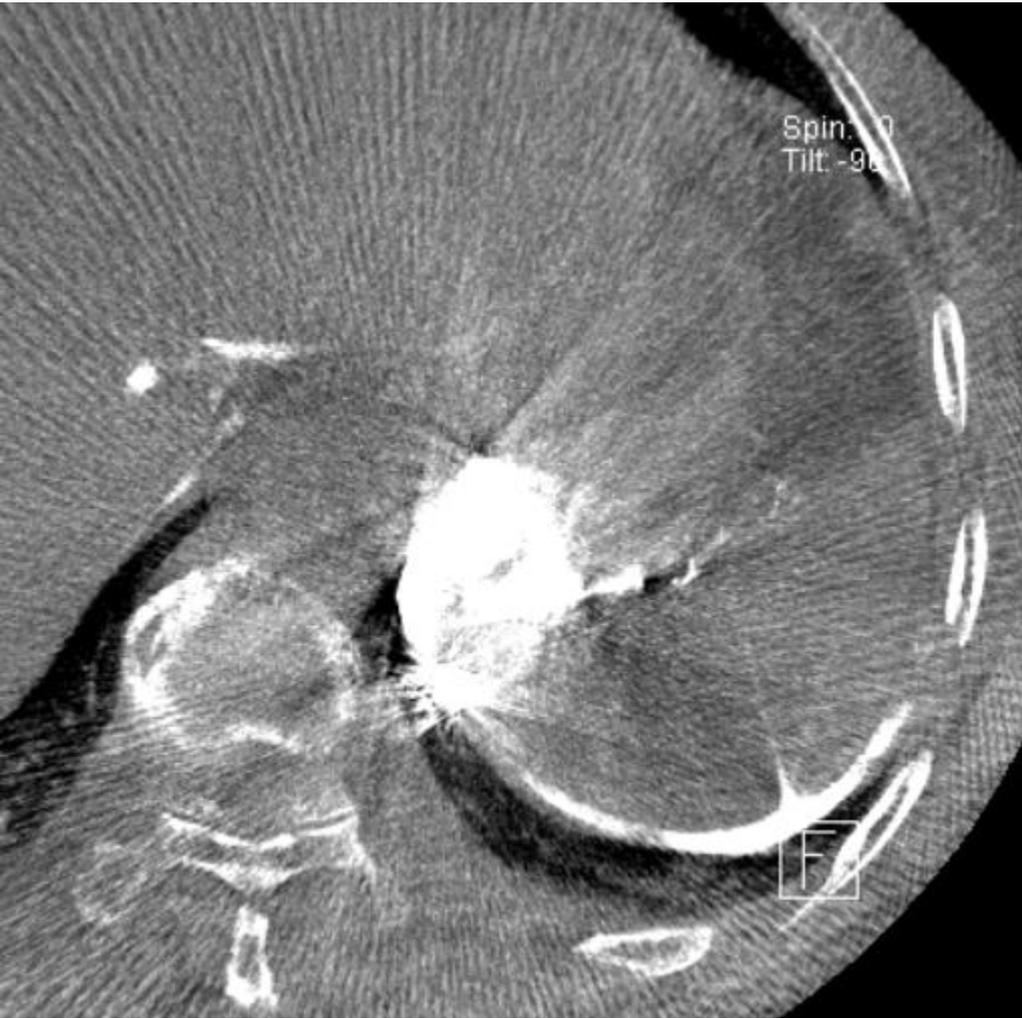

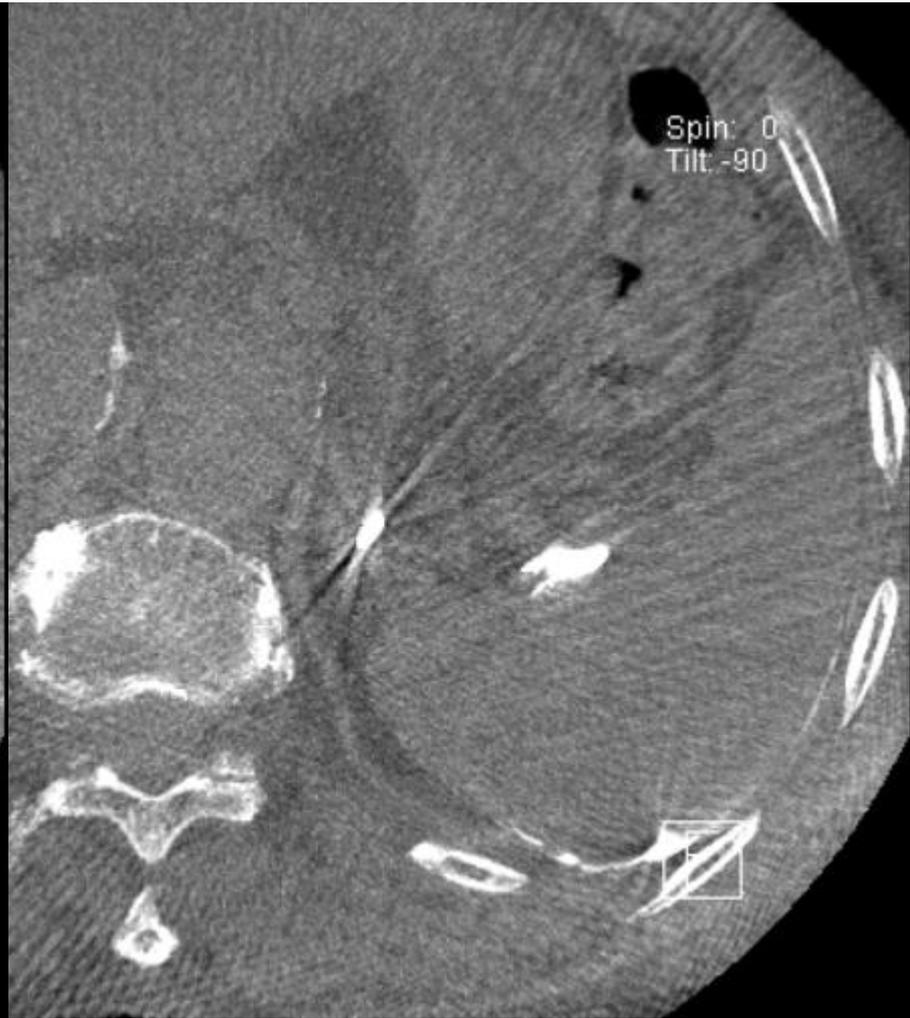

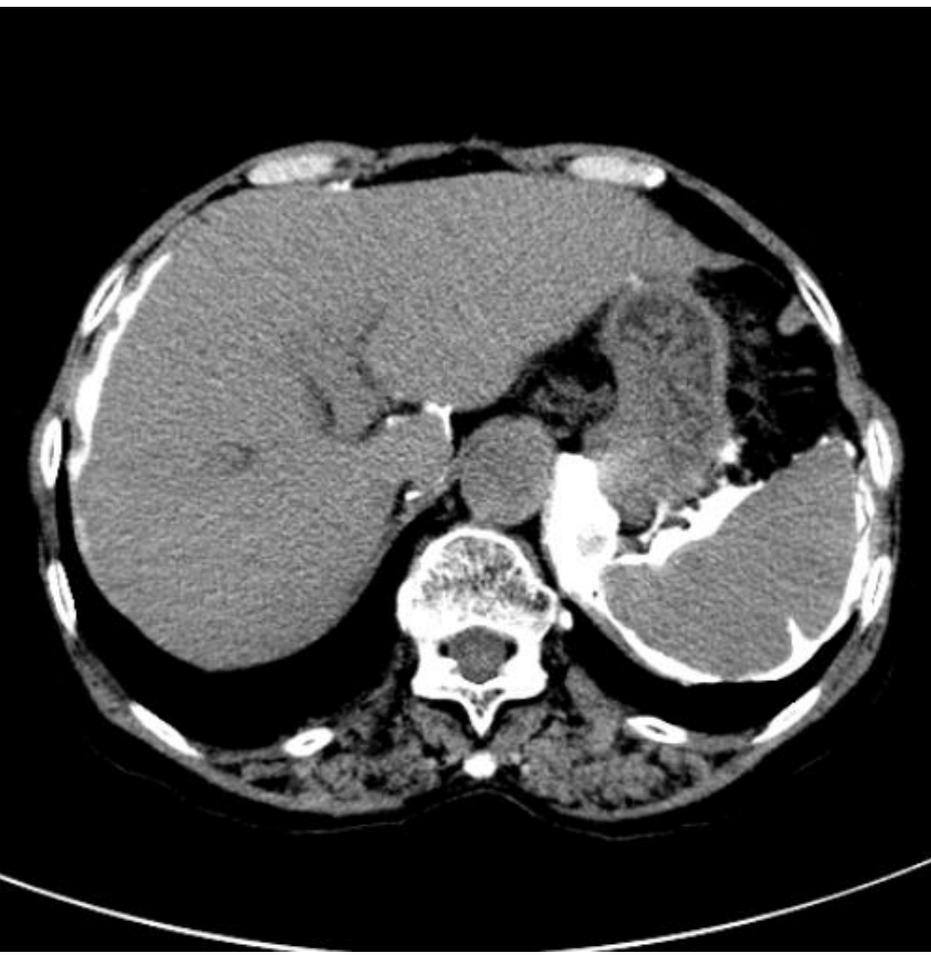

10:19



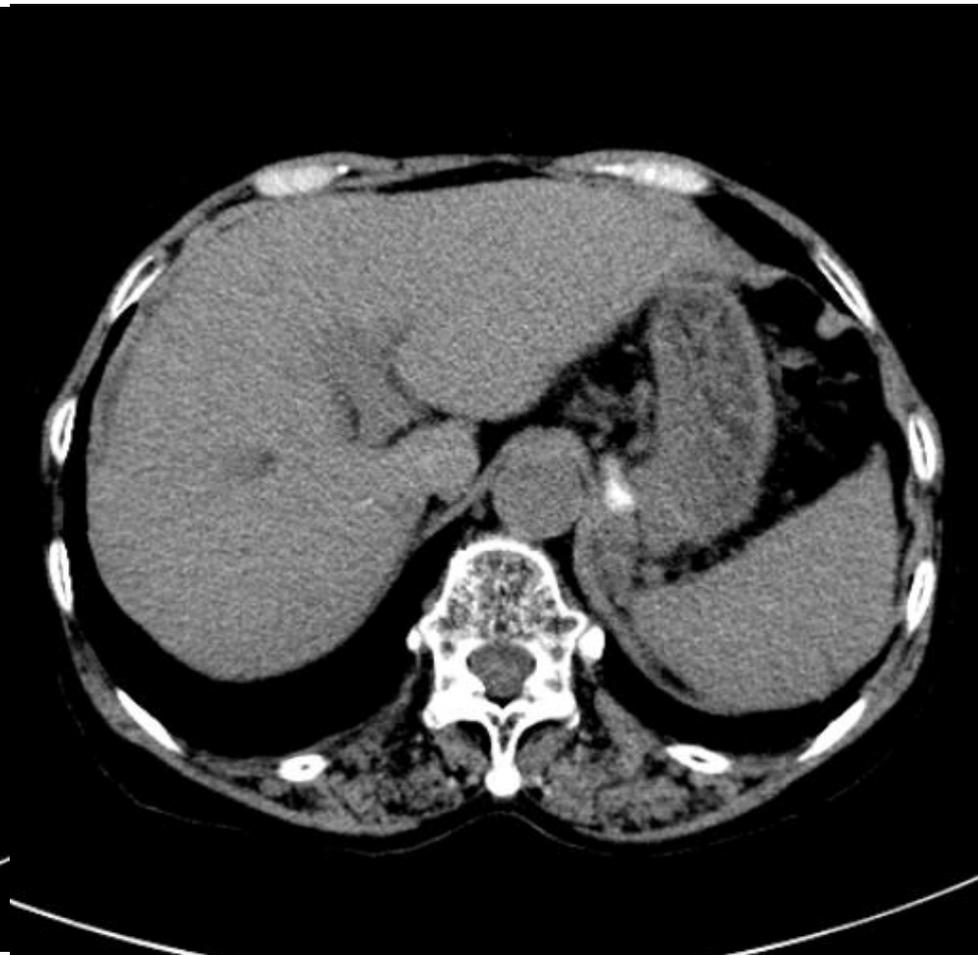

14:02



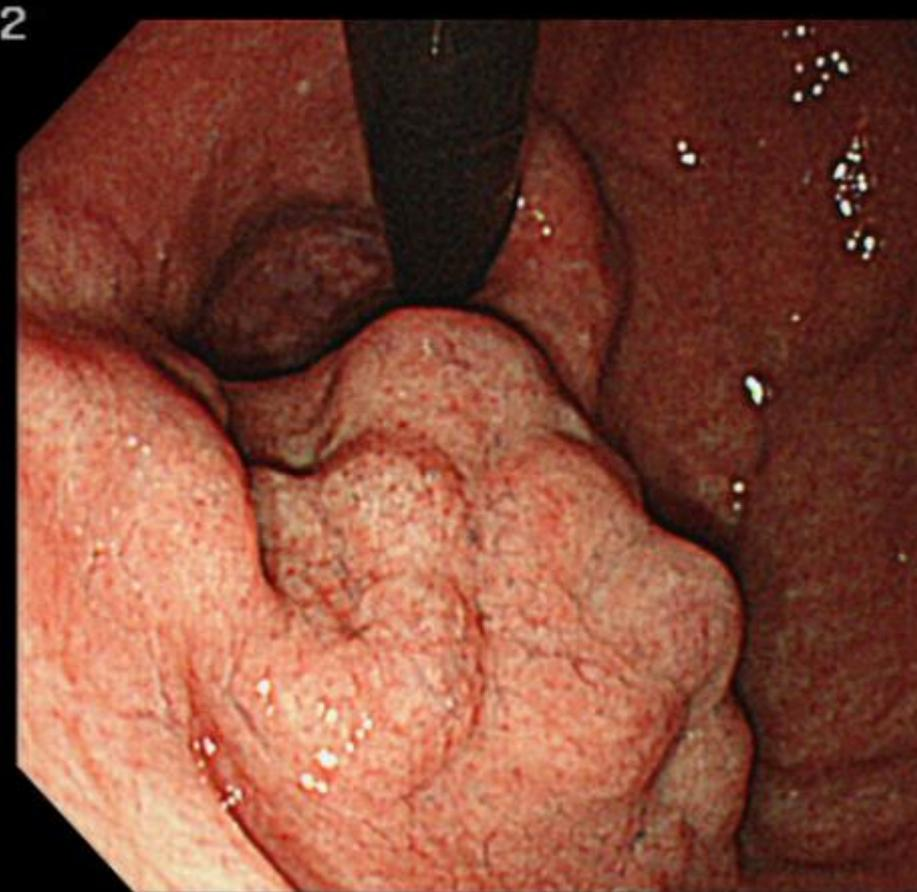

5/11



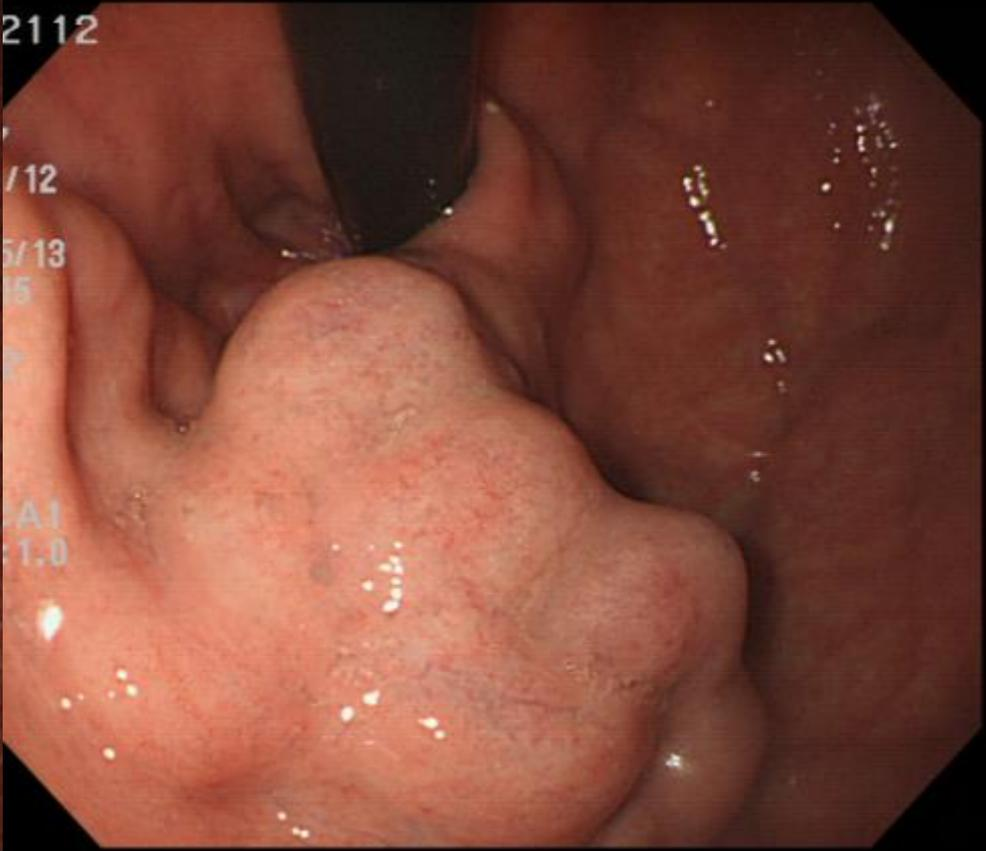

5/12



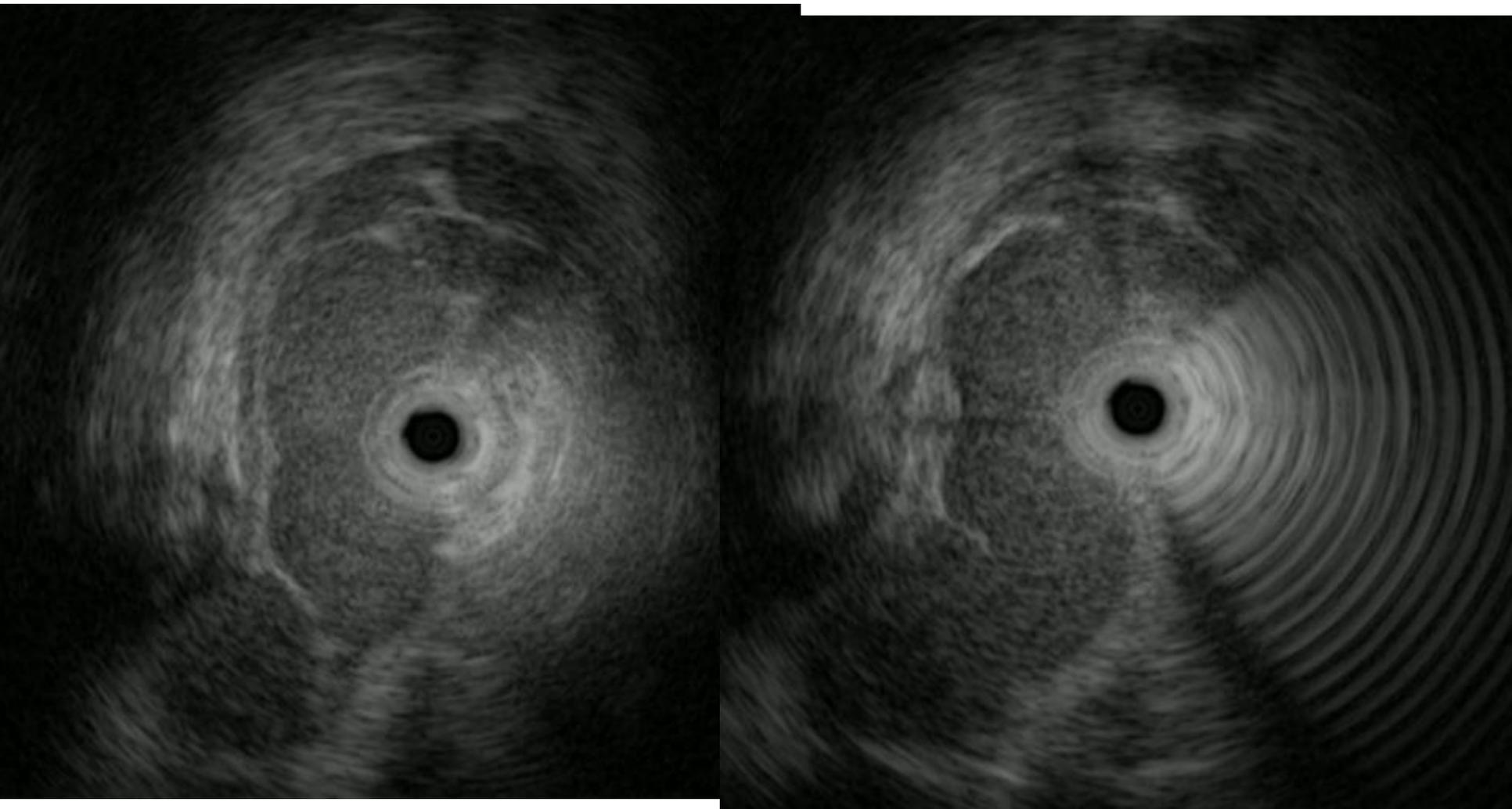

内視鏡超音波では血栓化している