

第42回 那須IVR研究会

破裂肝癌に対するTAE

73M

那須赤十字病院 放射線科
三浦剛史 水沼仁孝

前立腺癌。ステージング予定。
8/8右胸背部～肩の痛み。
転移を含めた原因検索でCTをお願いします。



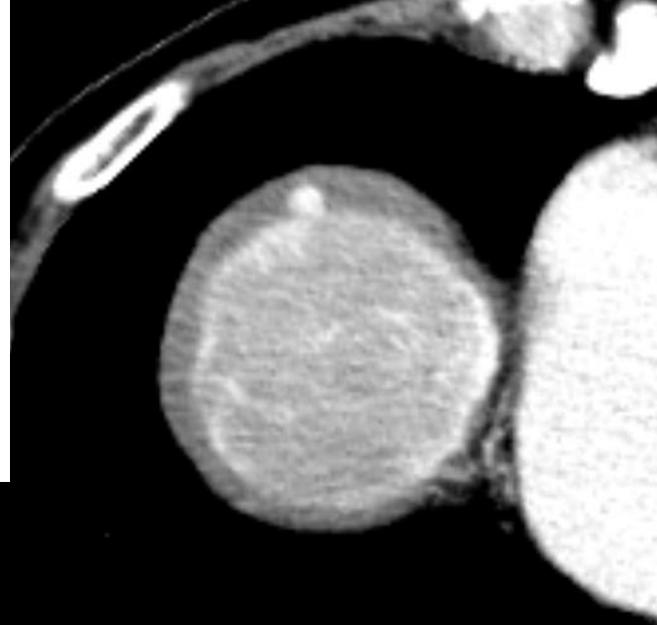

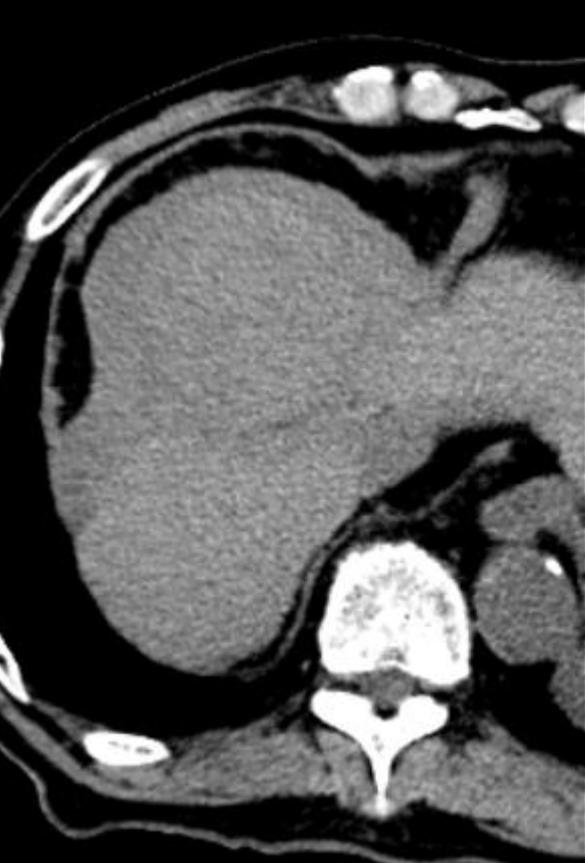

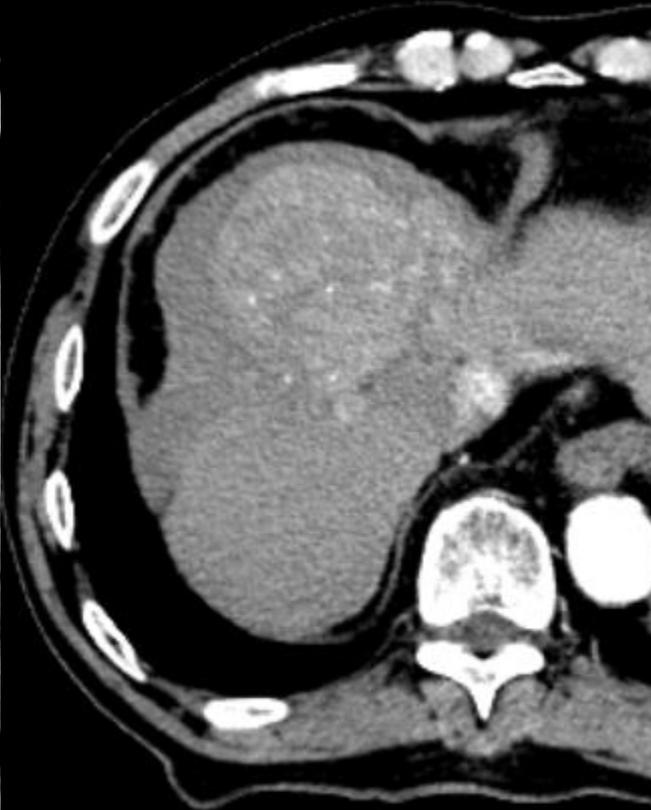

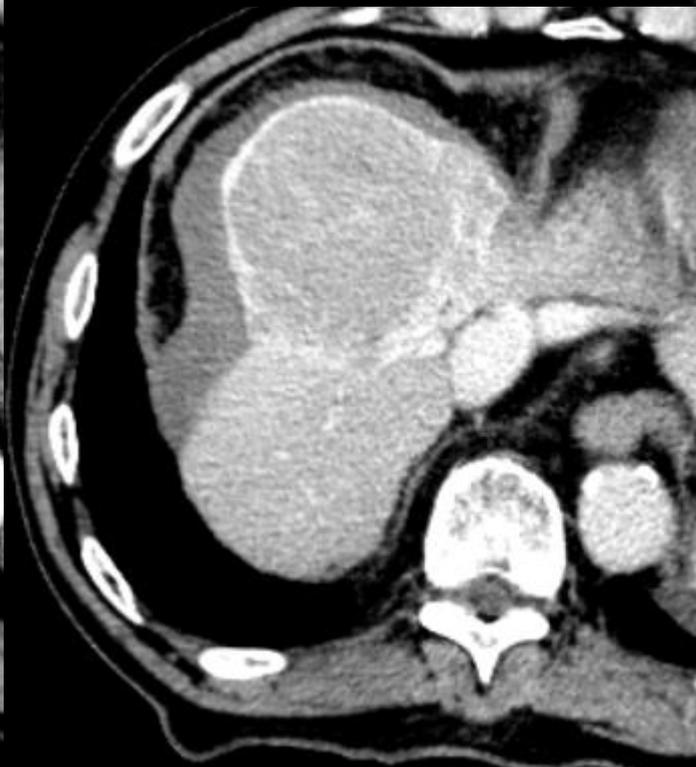

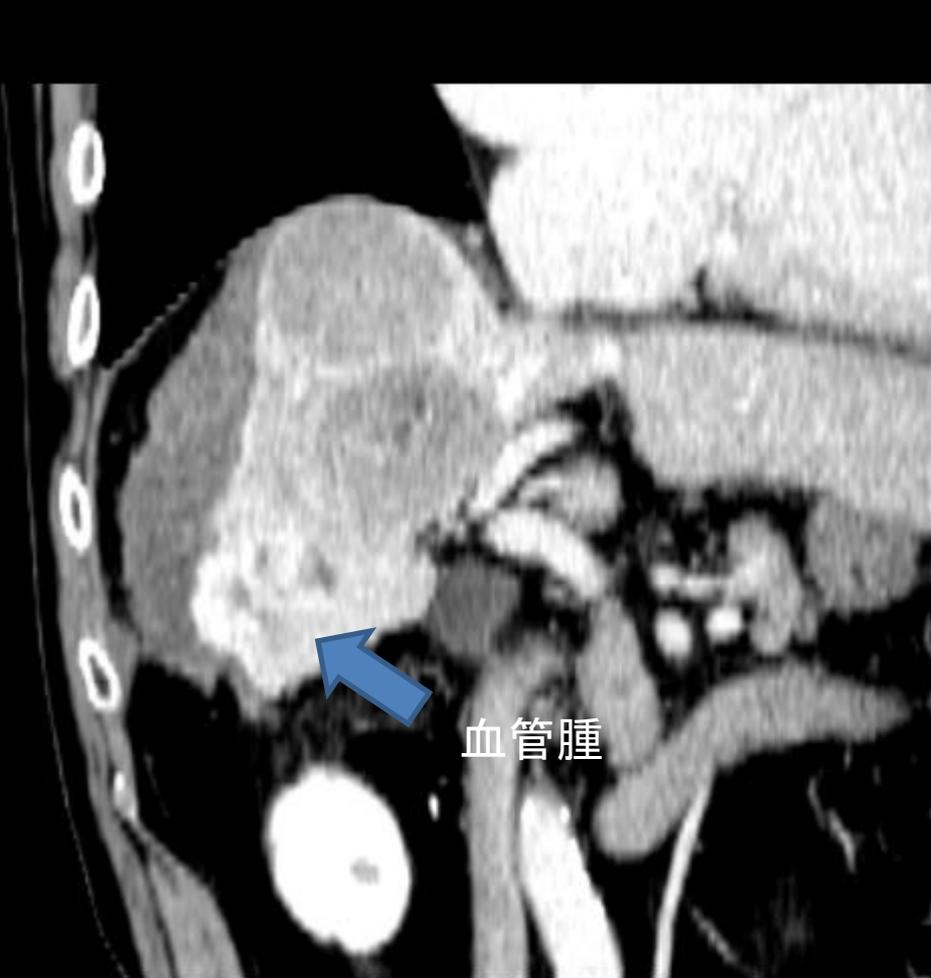

血管腫

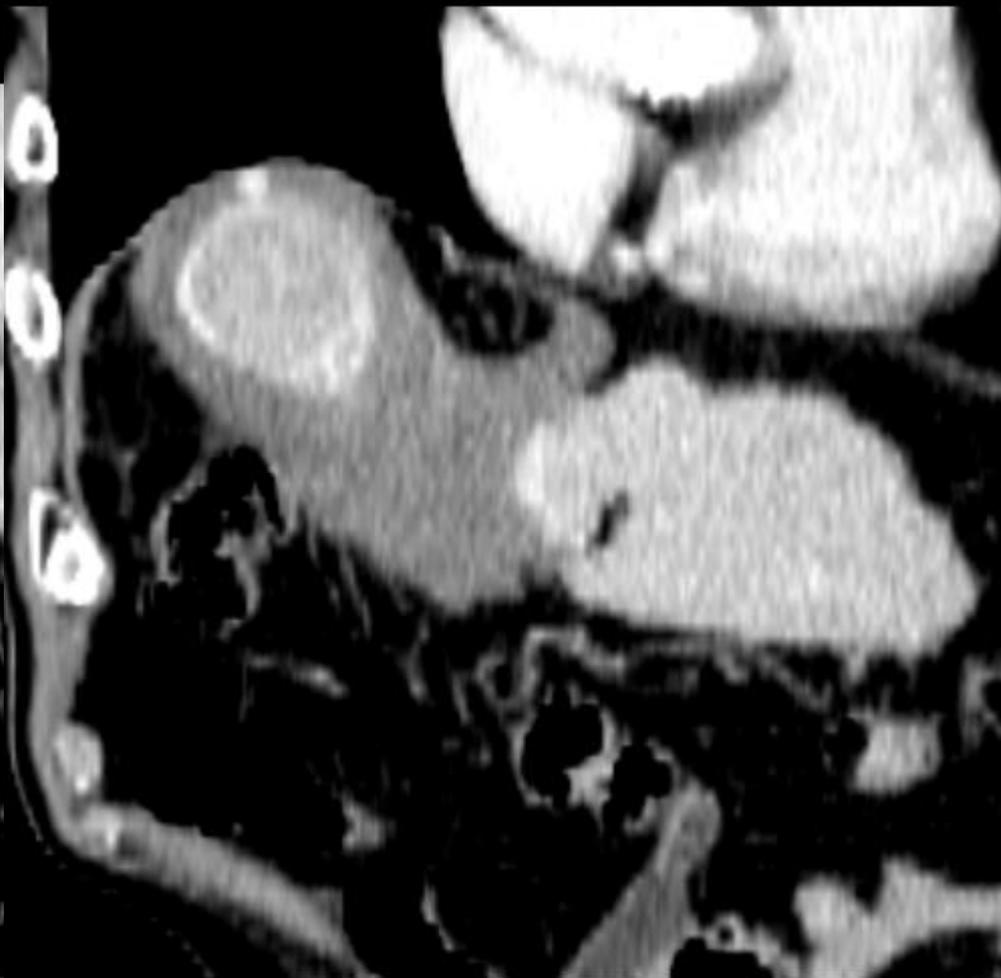

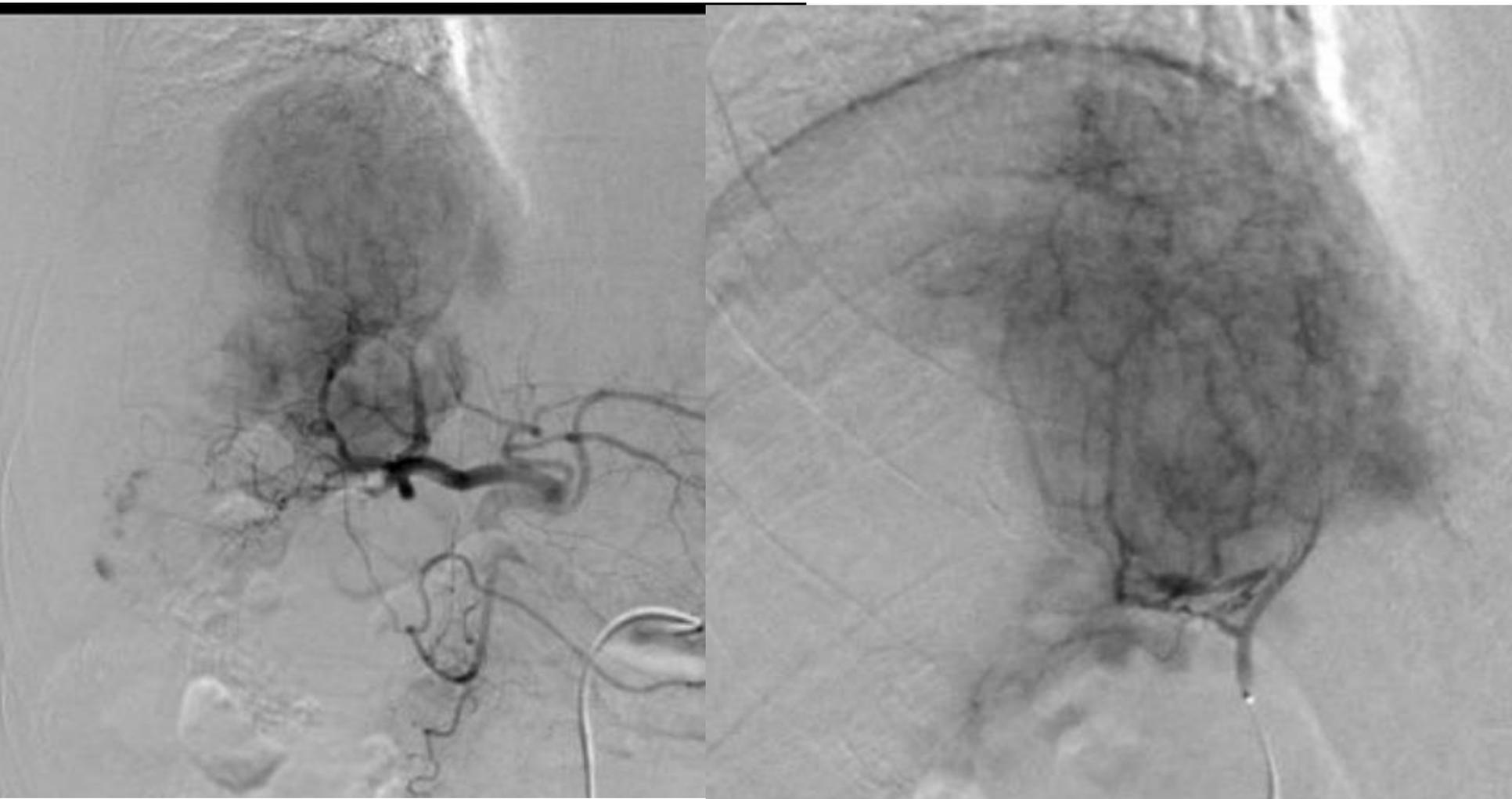

イグザレルト服用のため間1日を空いてのTAE



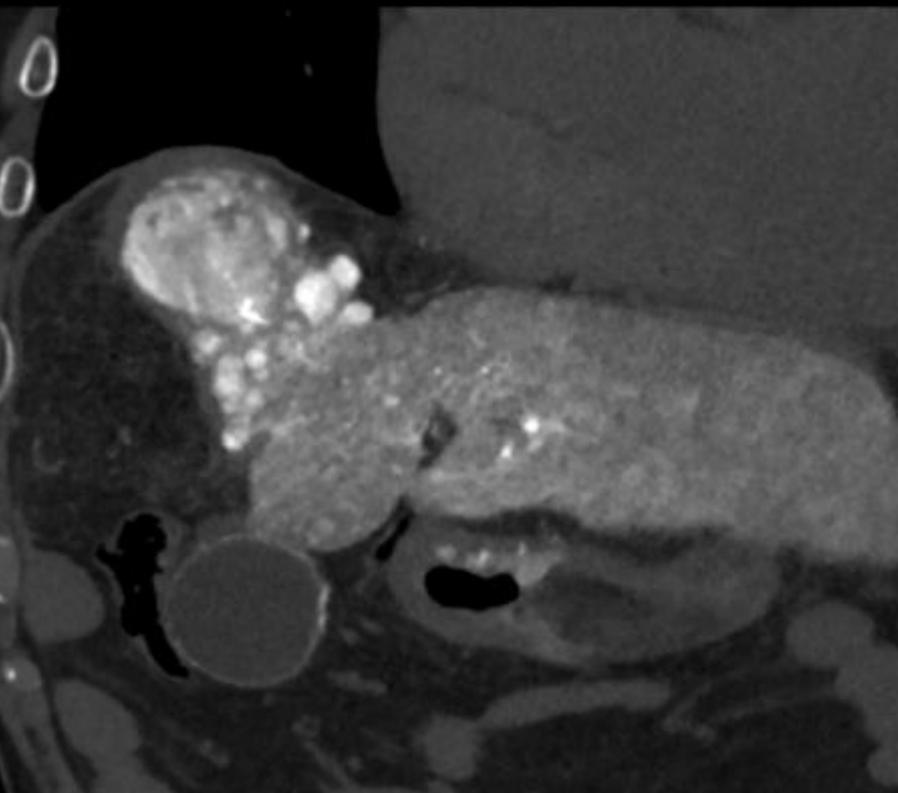

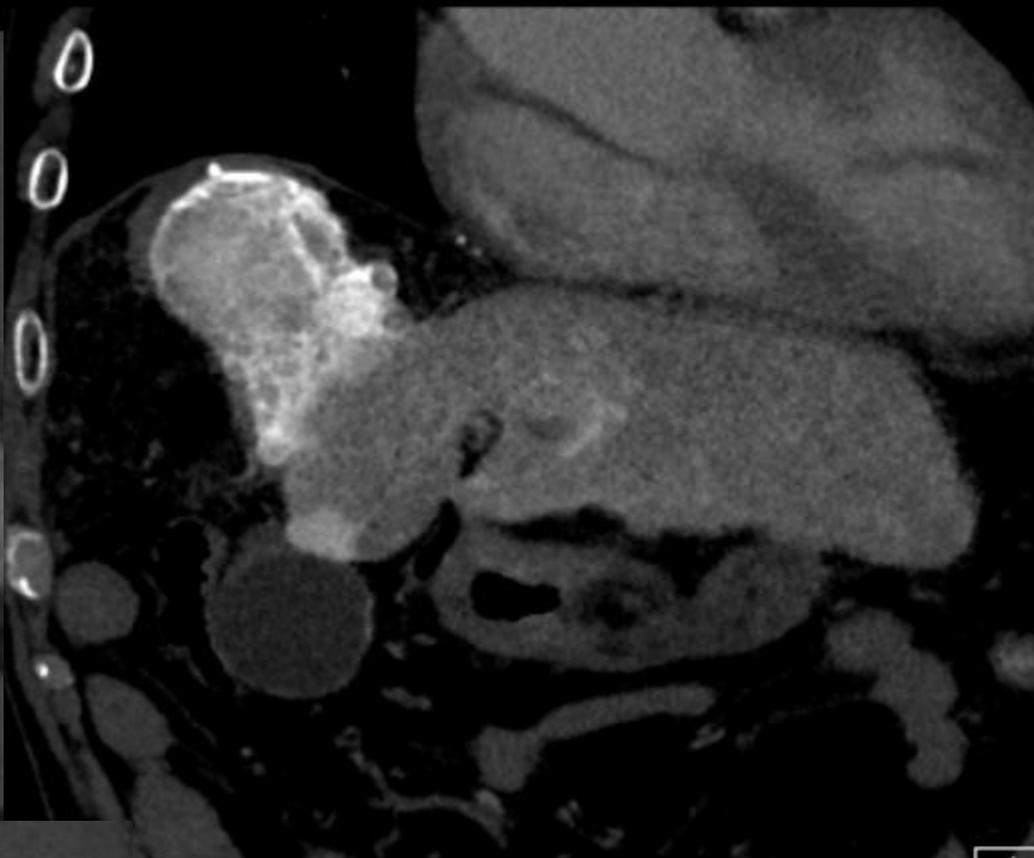

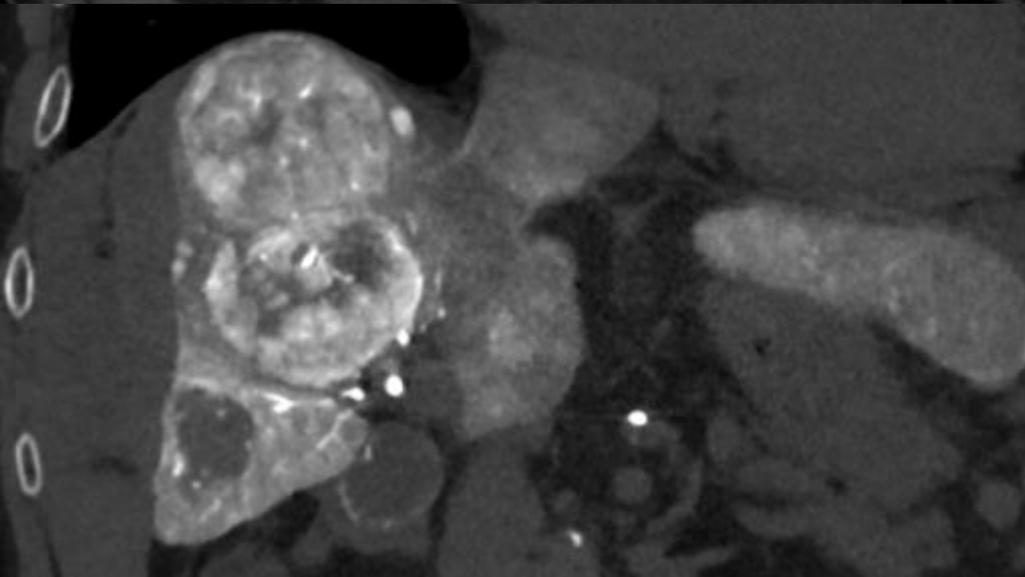

A







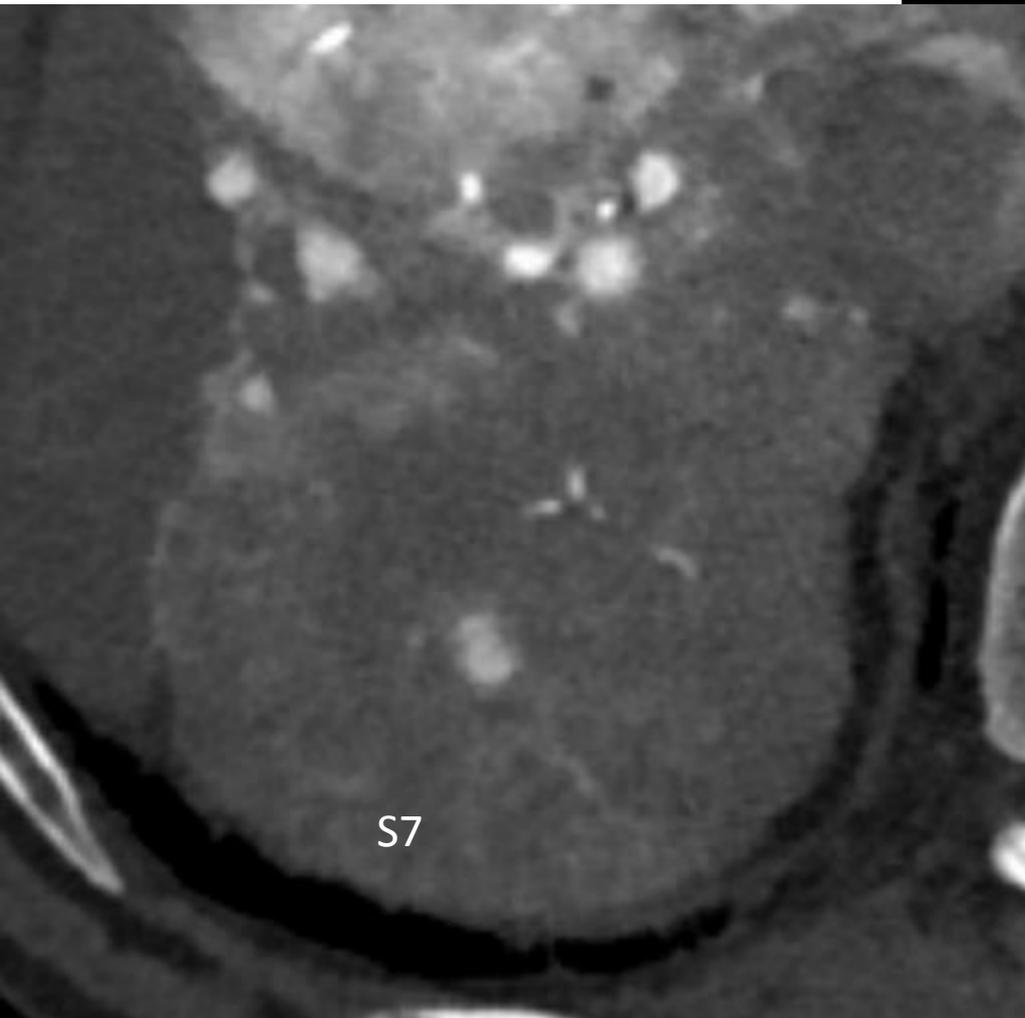

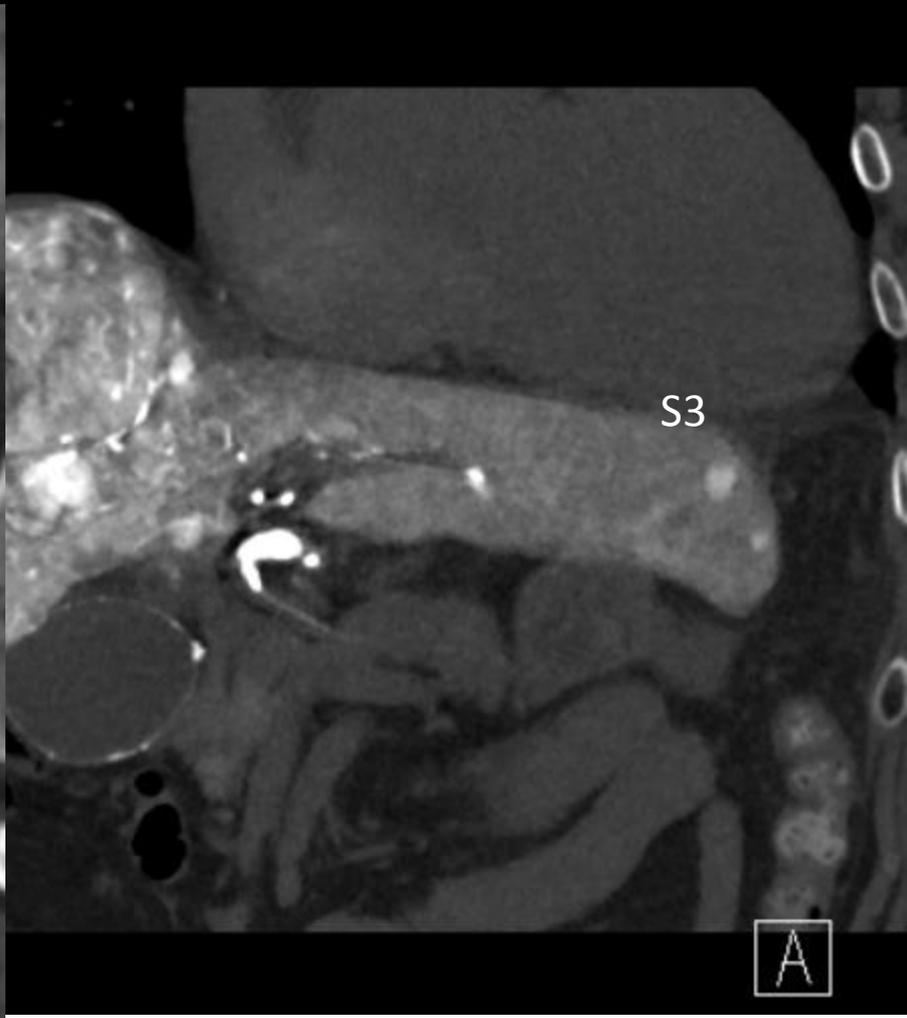

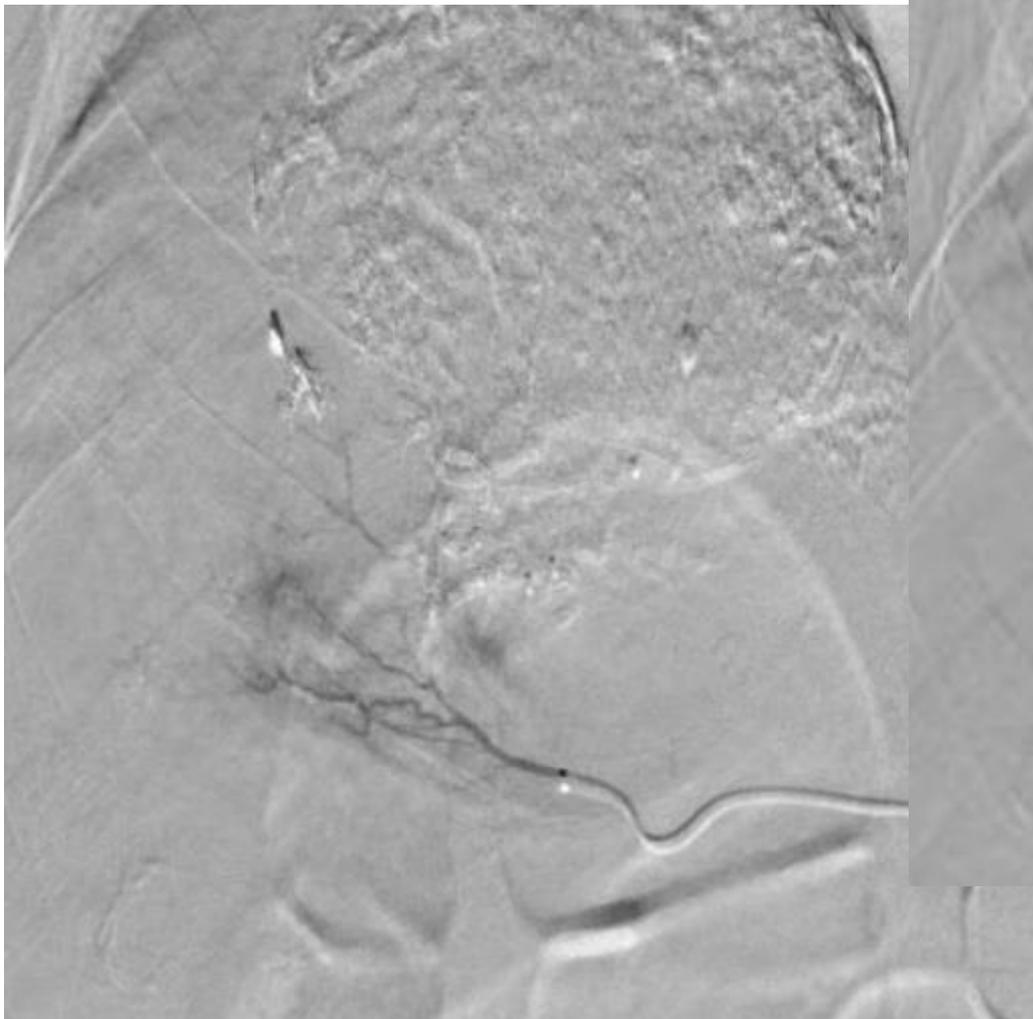

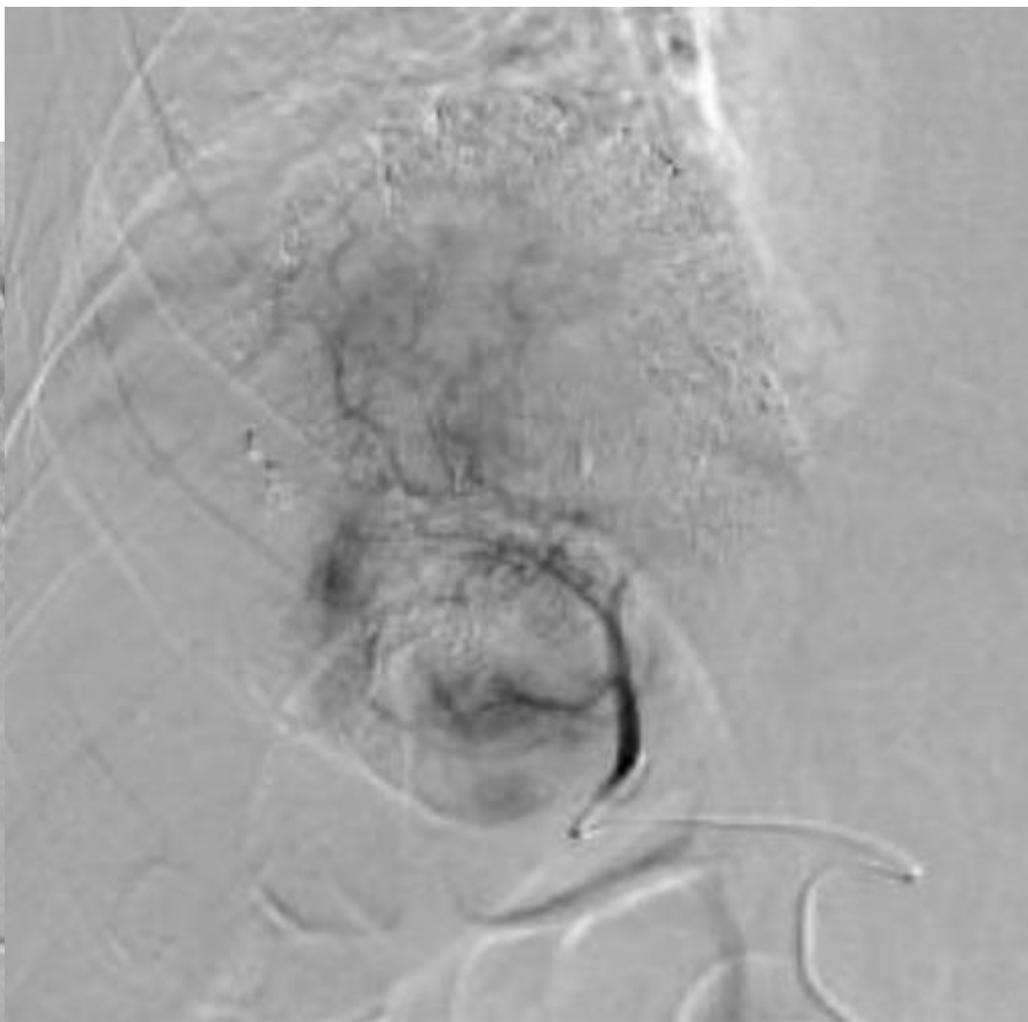

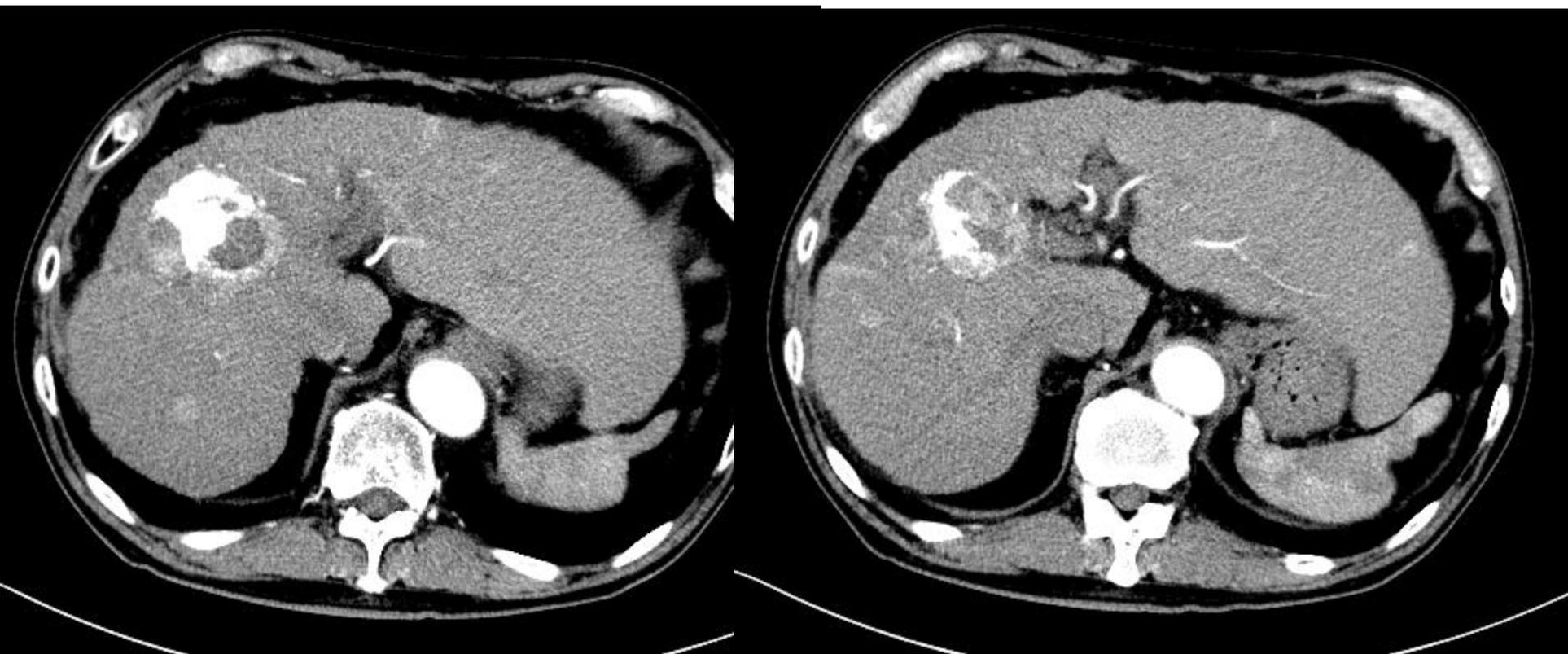

2ヶ月後