

第45回那須IVR研究会
平成30年5月19日

中央区域HCC:ナビゲーション有 効例

那須赤十字病院放射線科
水沼仁孝

2012/01/18 1st TACE

今回4回目

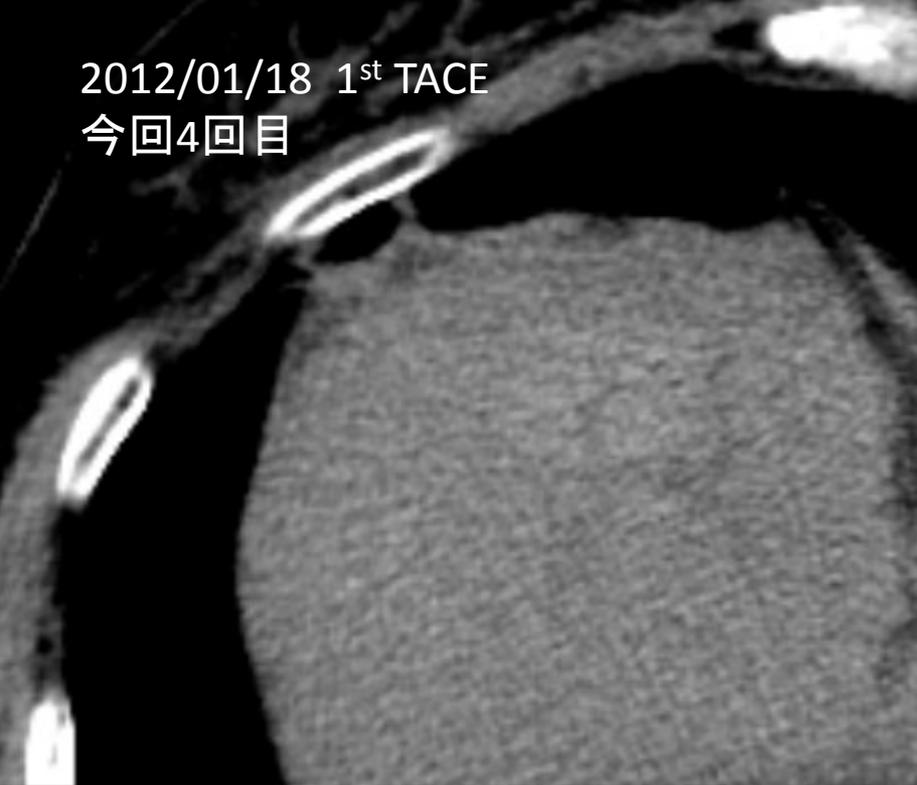

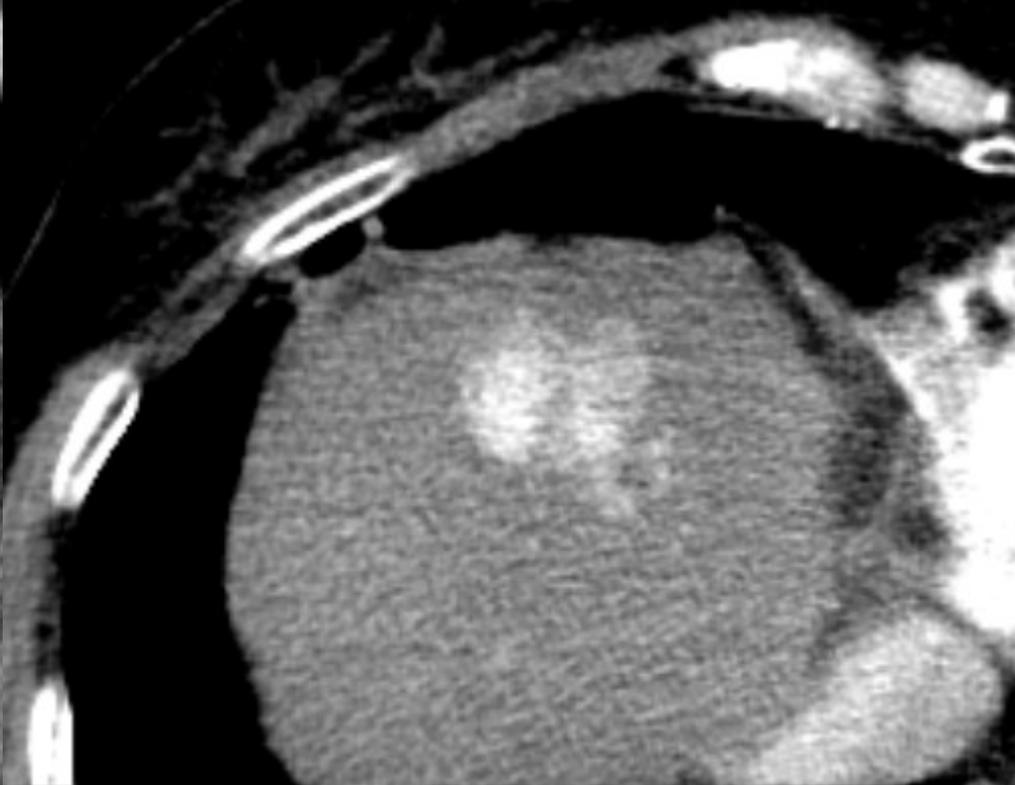

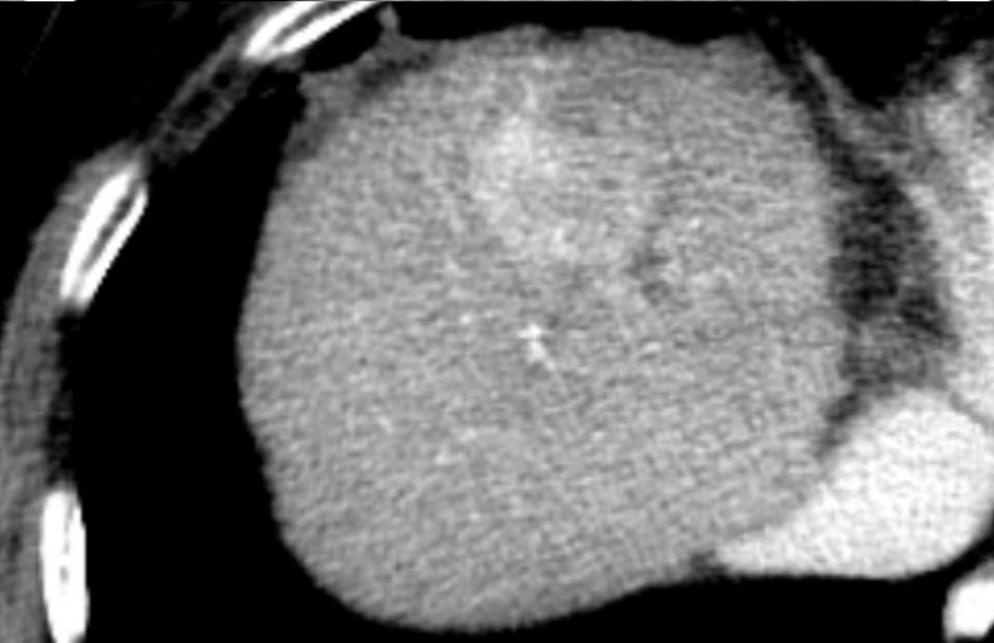

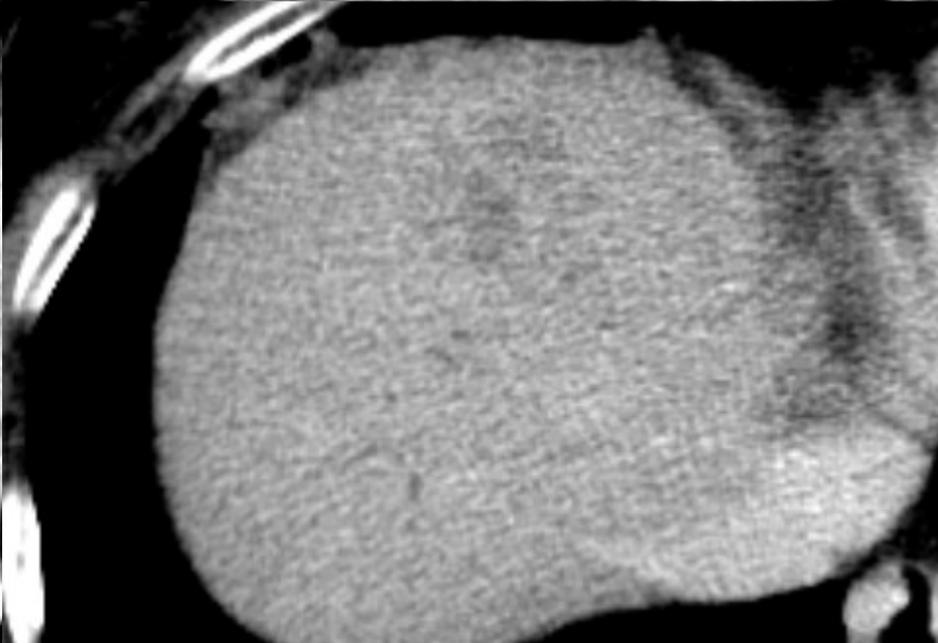

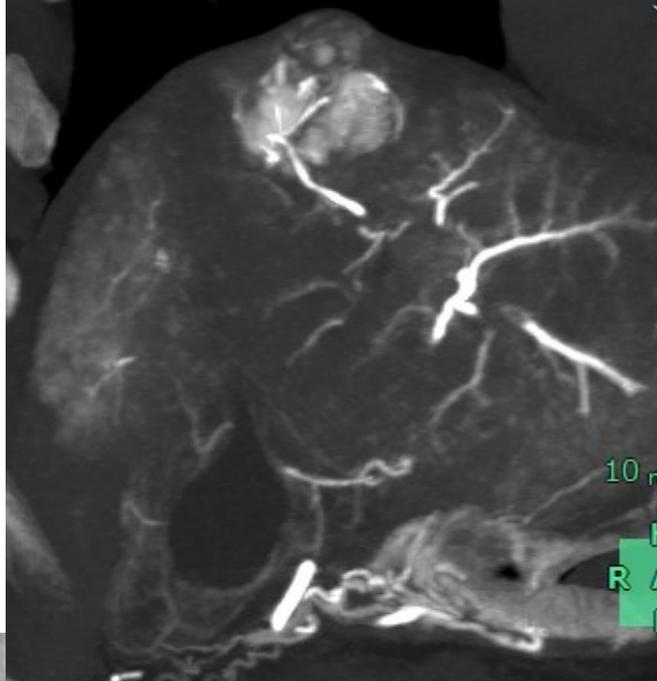

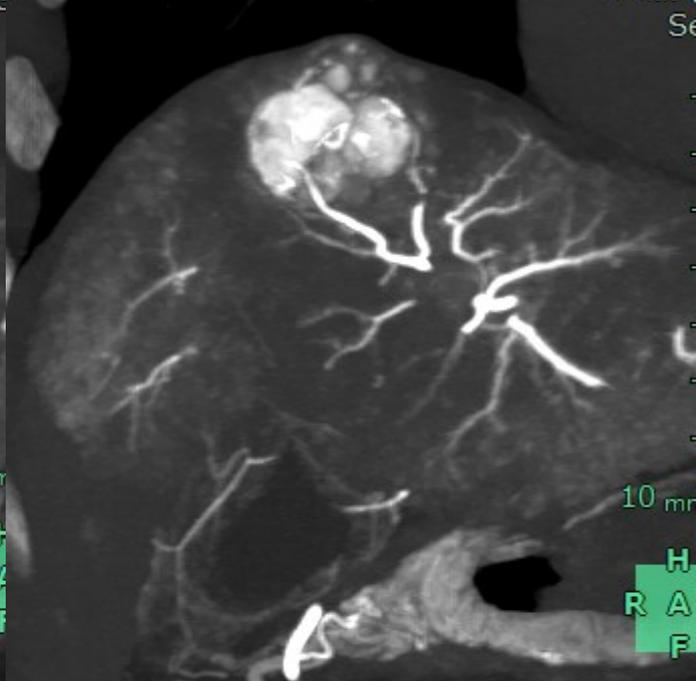

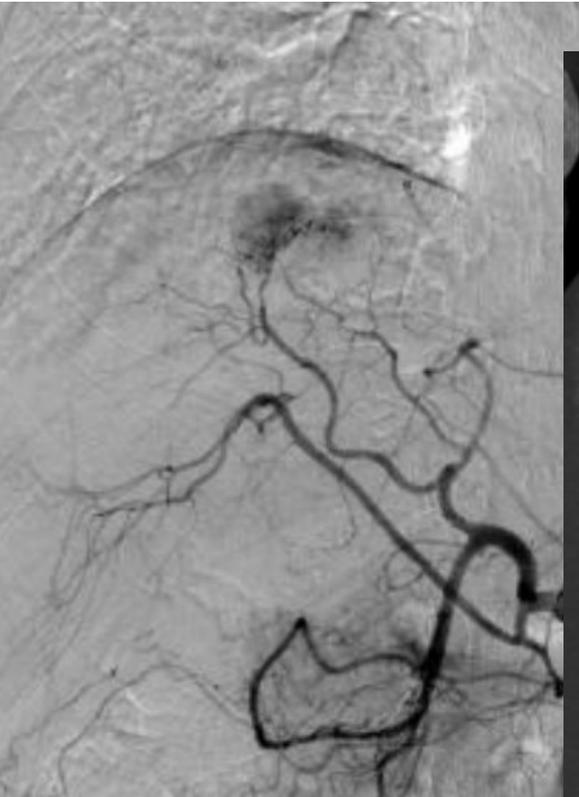

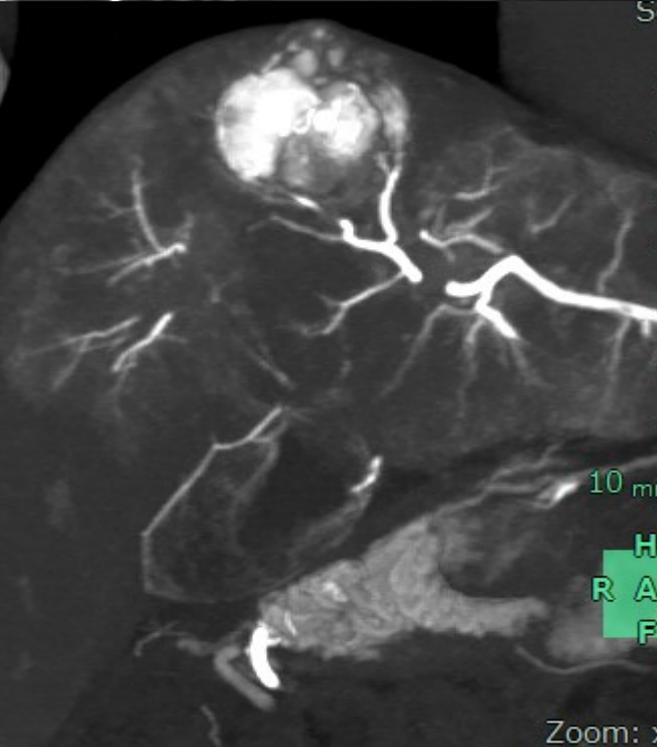

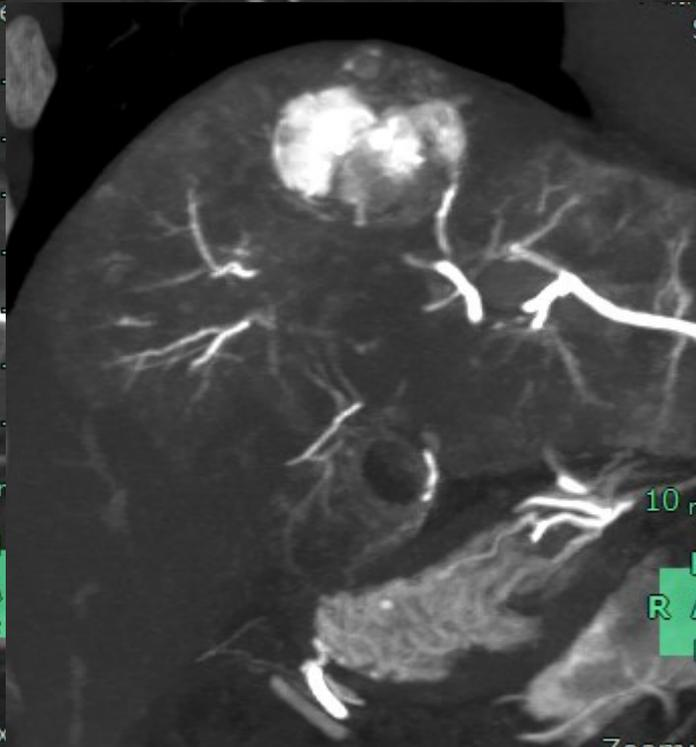

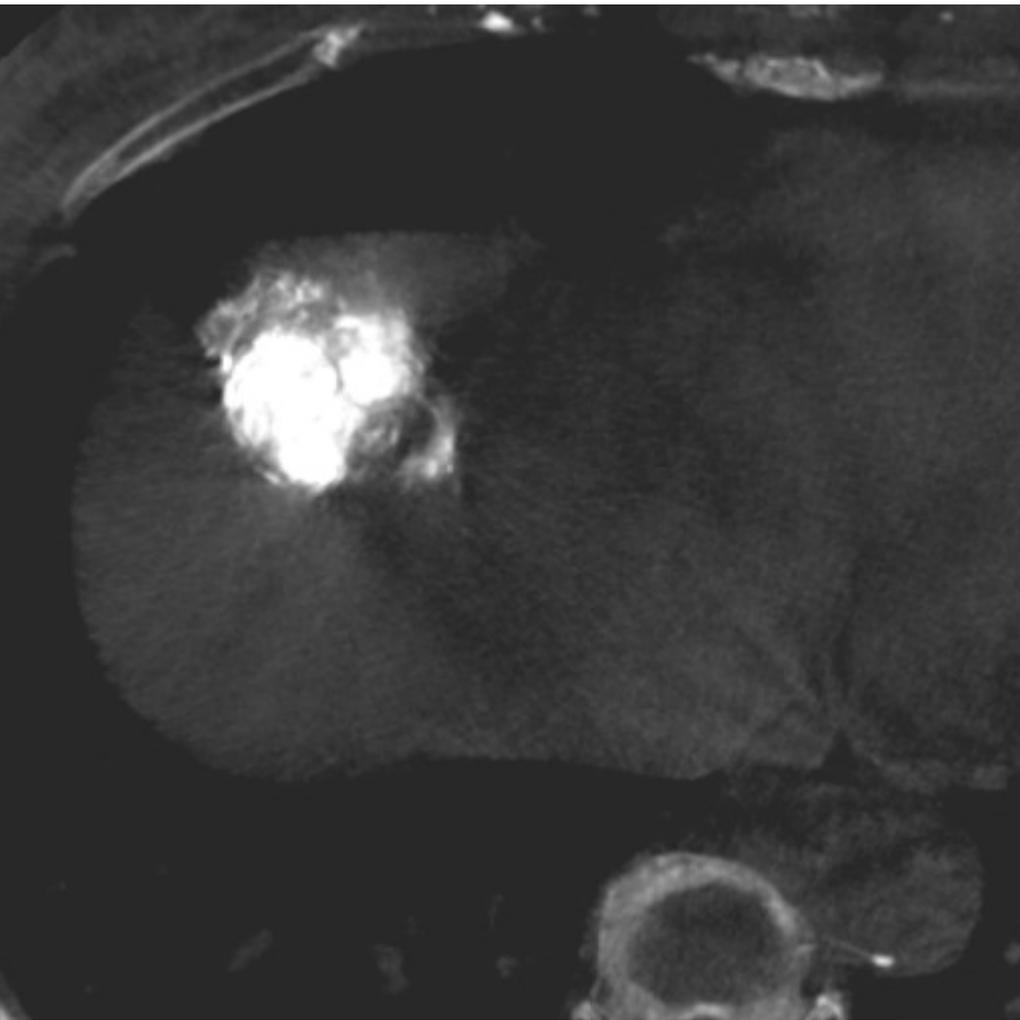

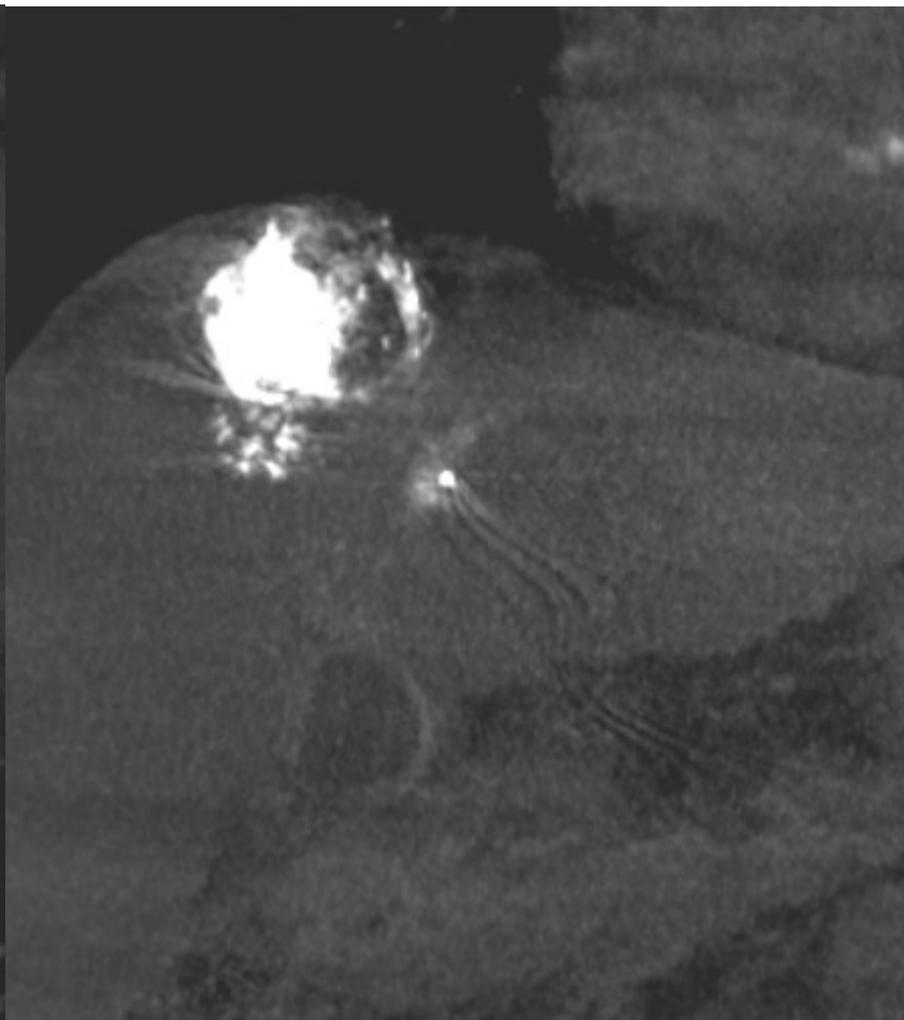

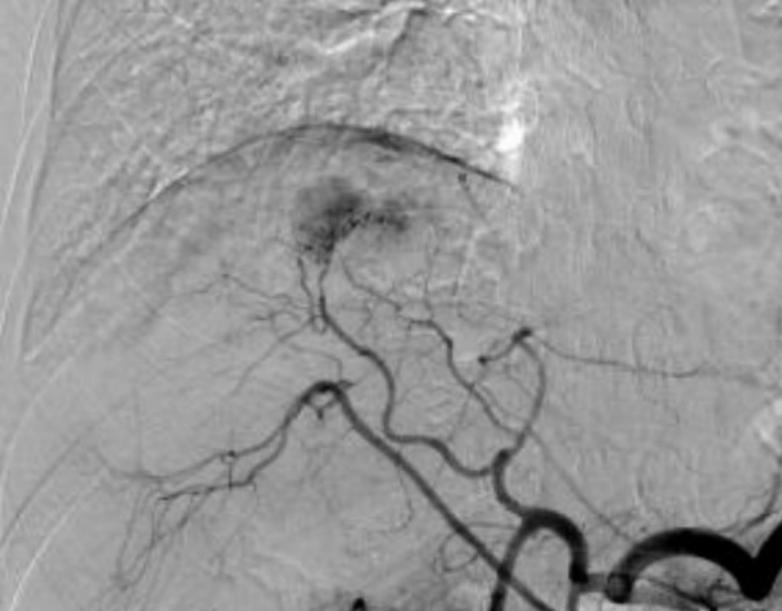

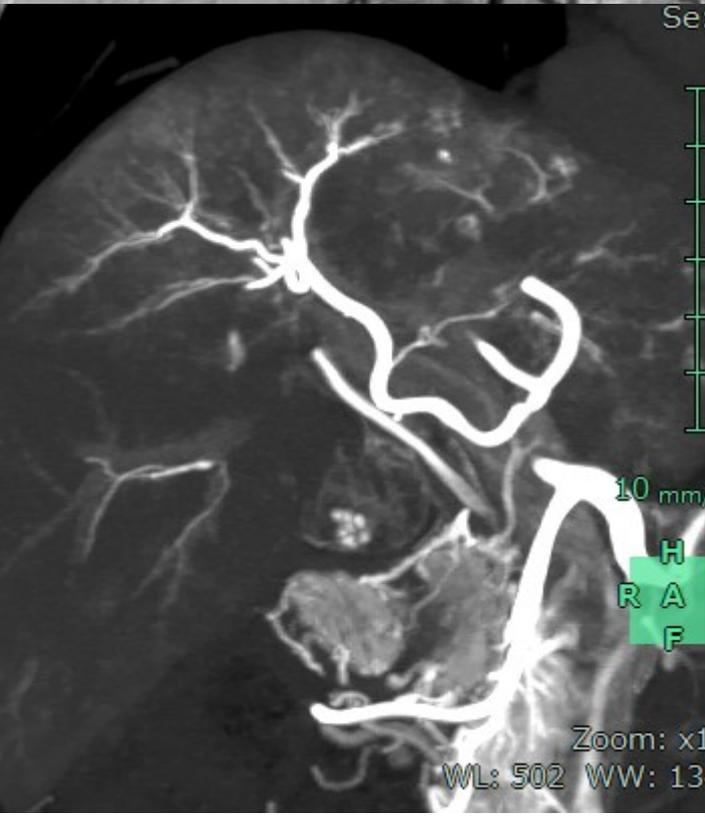

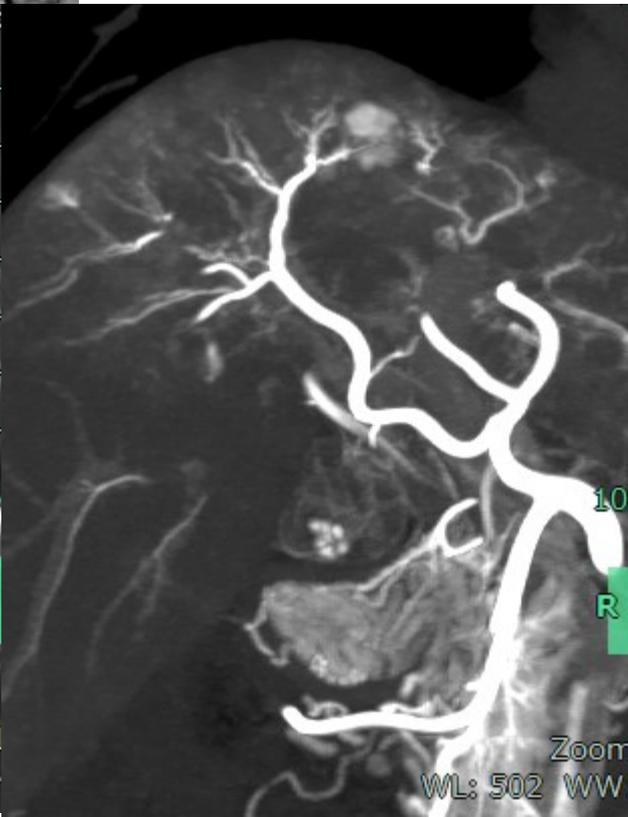

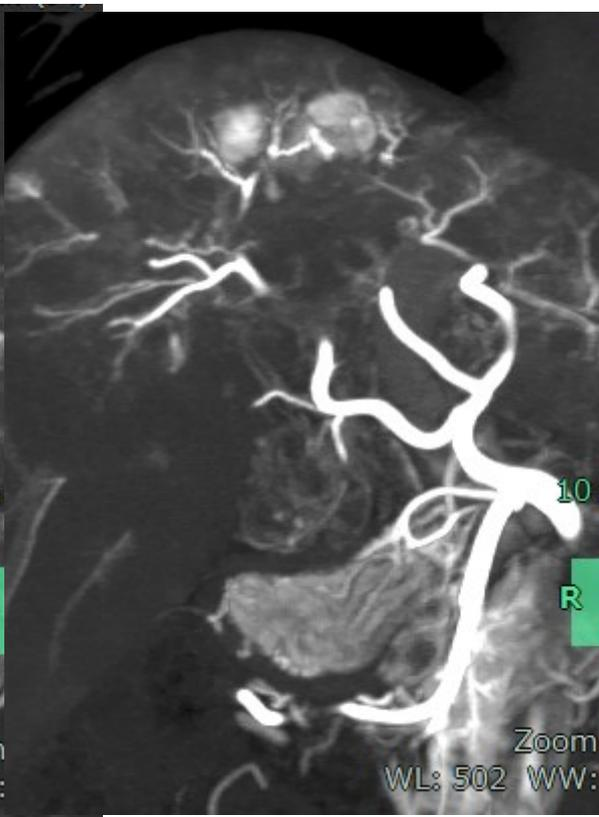

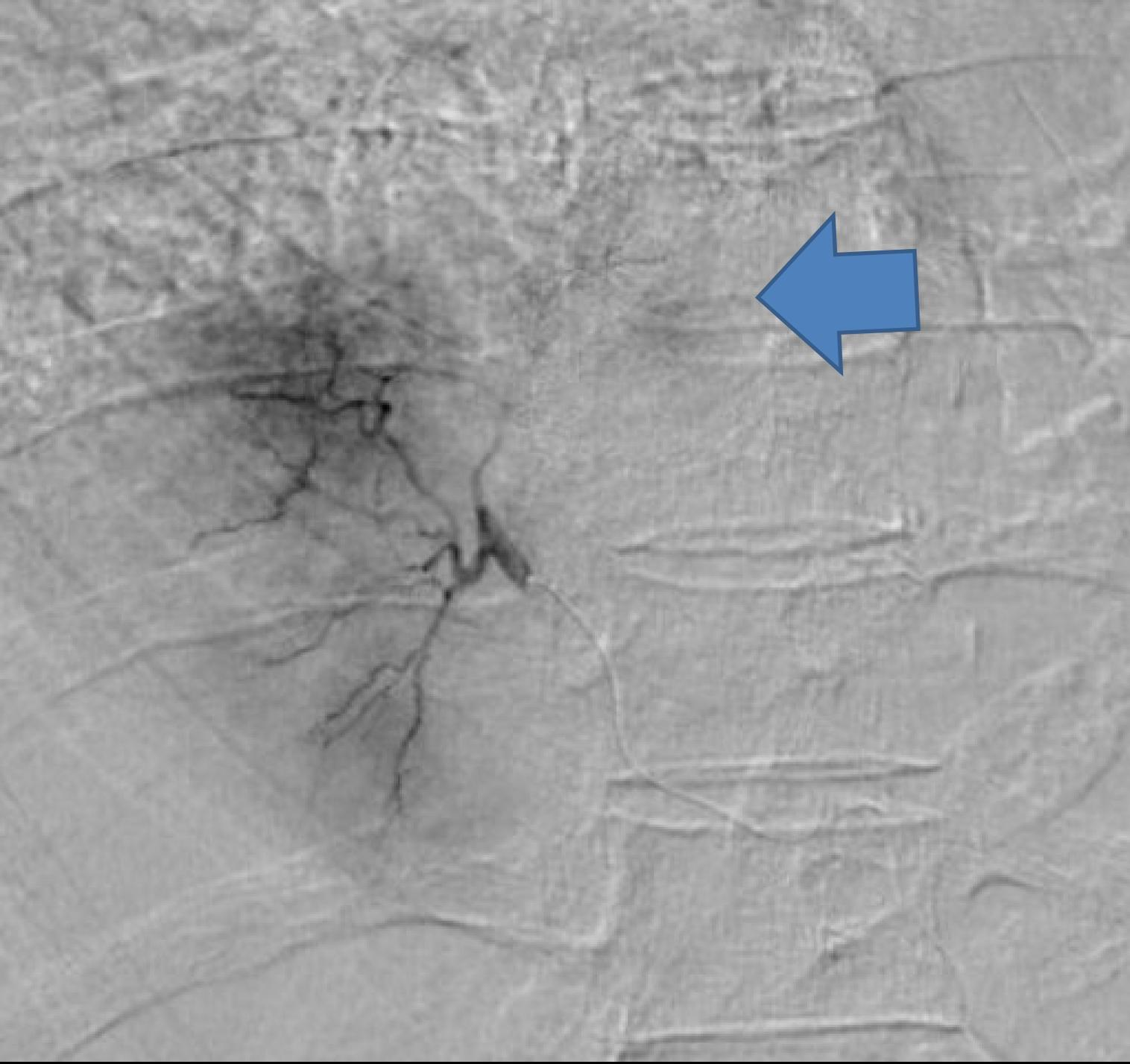

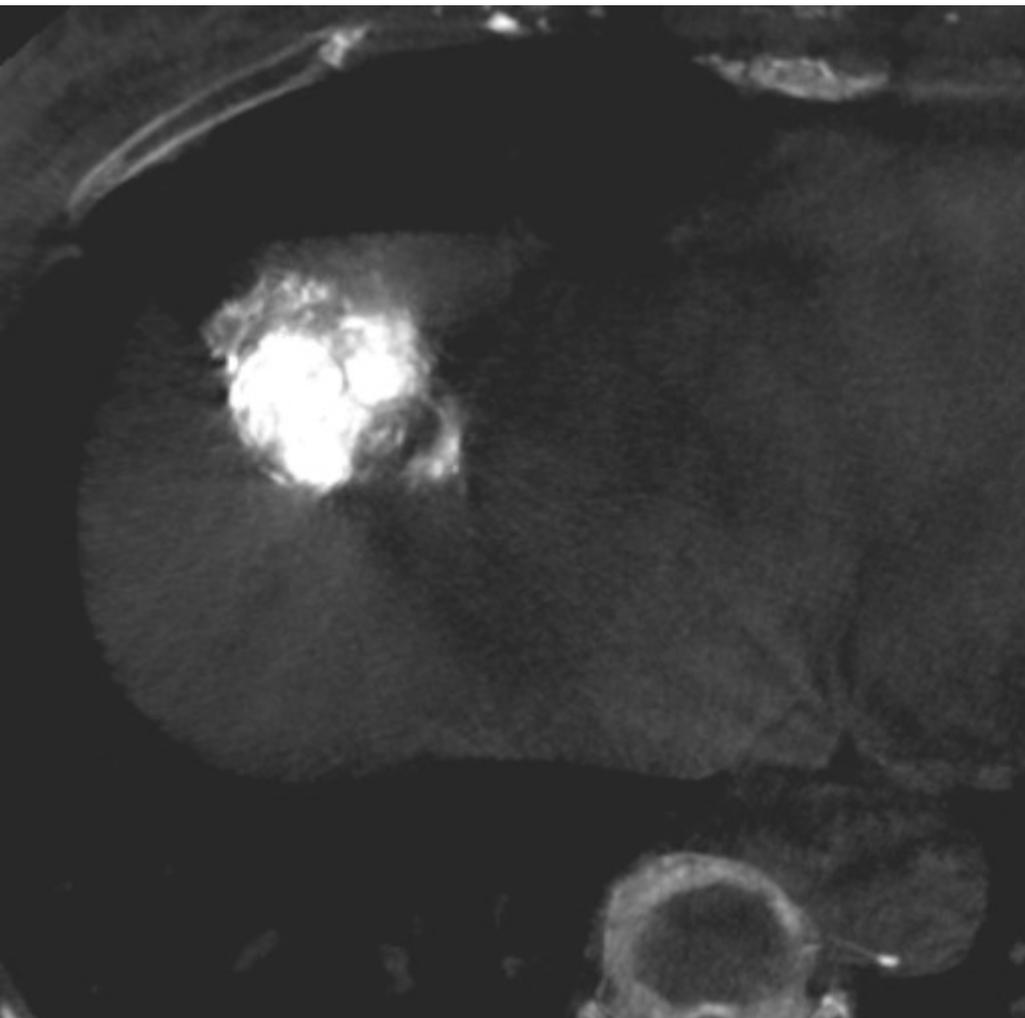

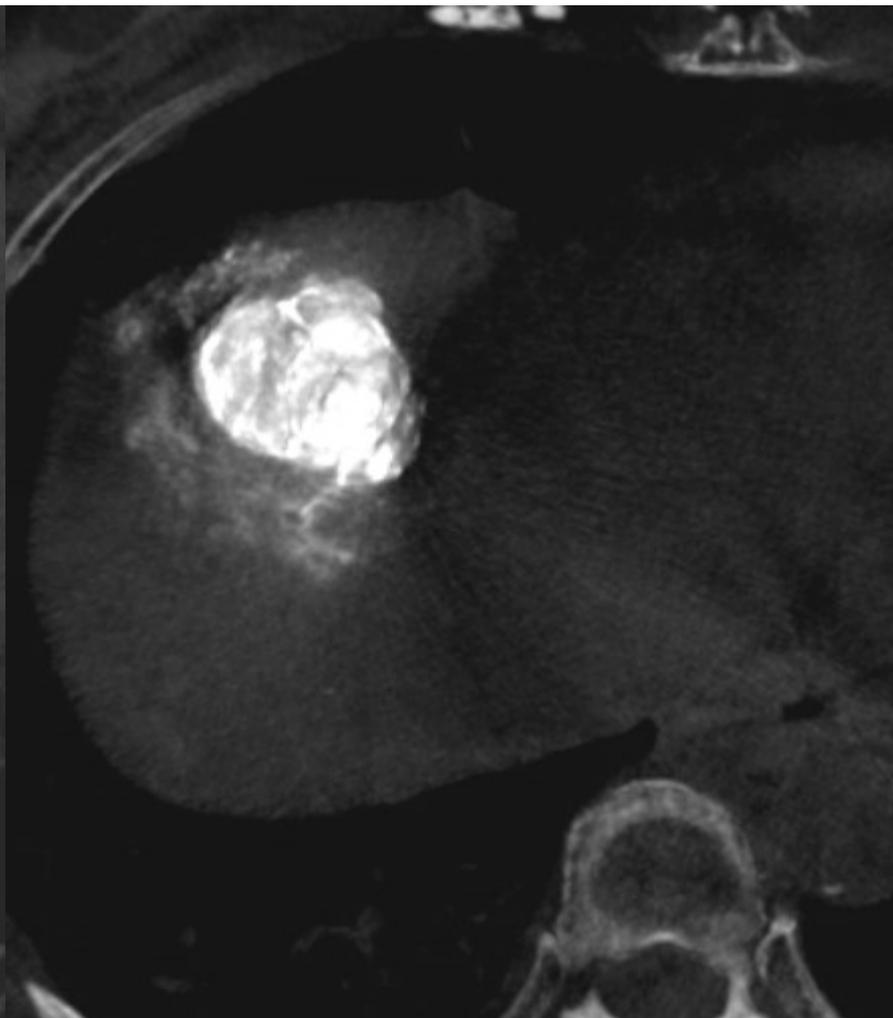

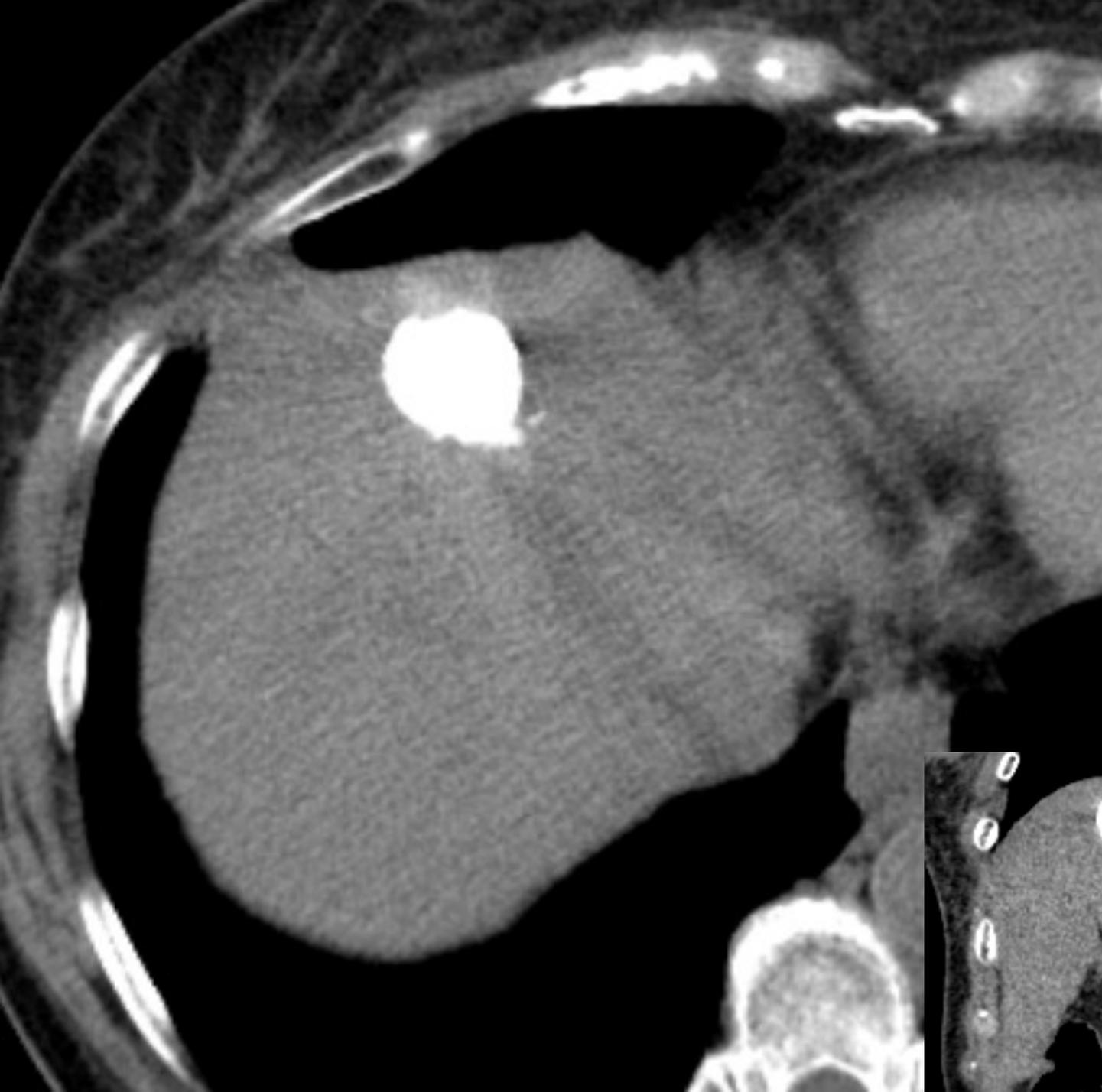

2ヶ月後のCT

