血管内リンパ腫  
(B細胞性 asian variant)  
Asian variant of Intravascular  
large B cell lymphoma

54M

不明熱にて近医より血液内科へ紹介



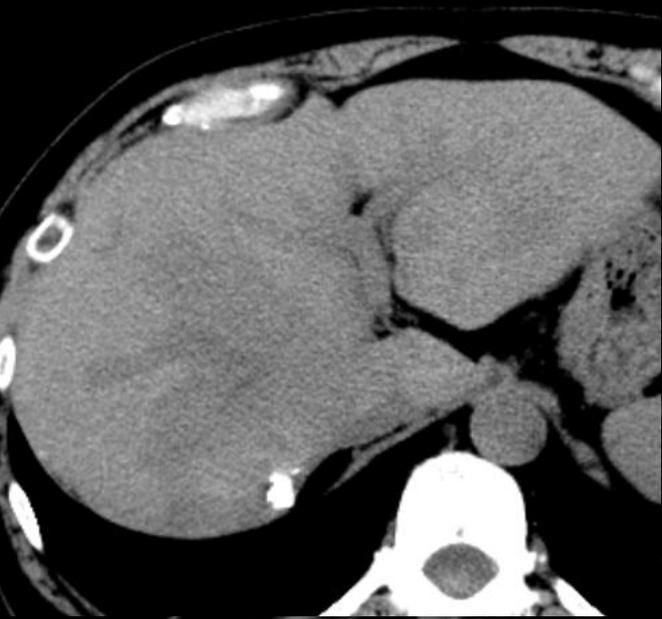

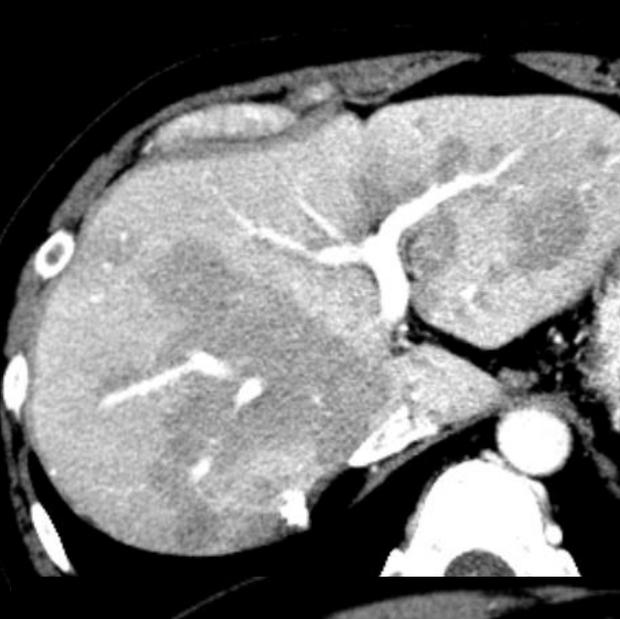

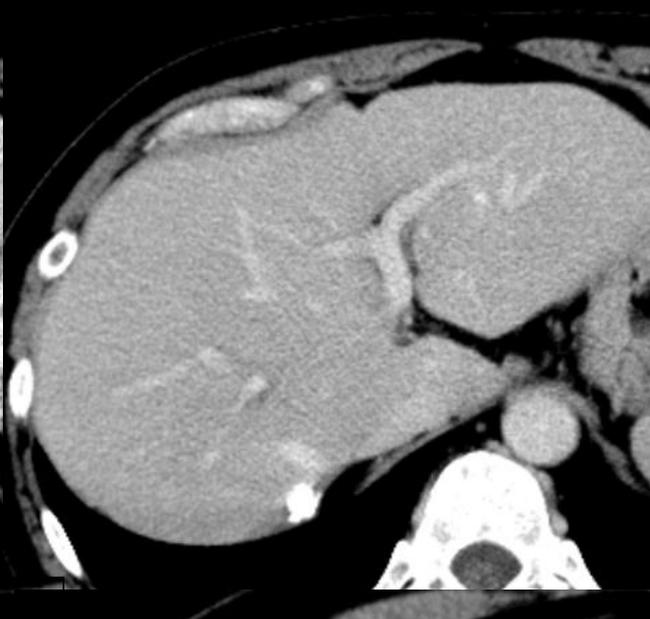

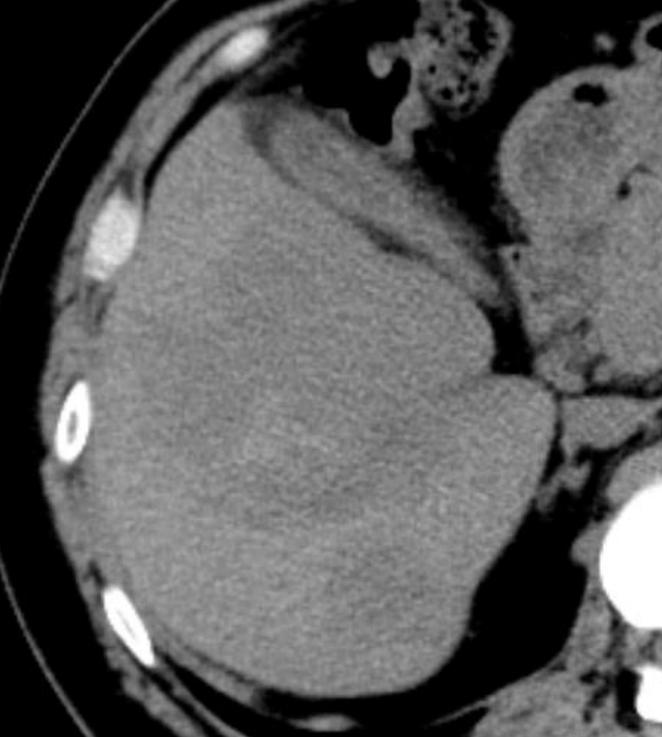

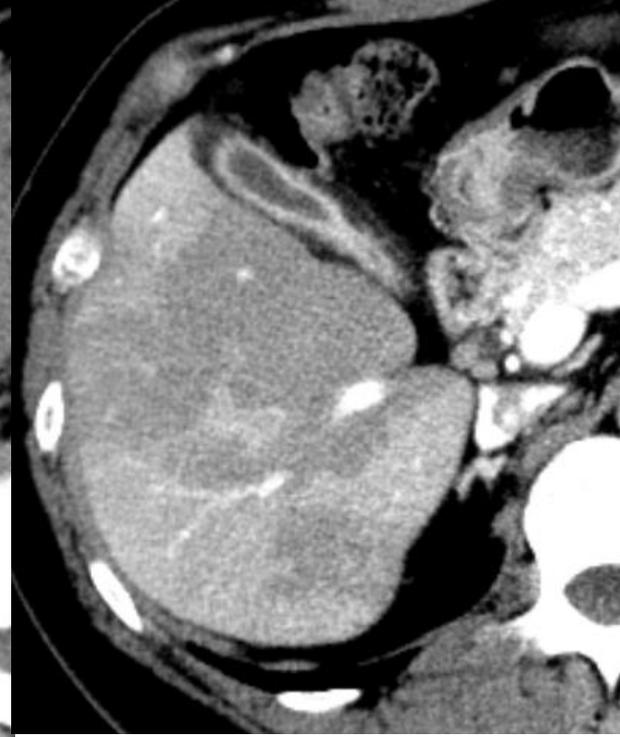

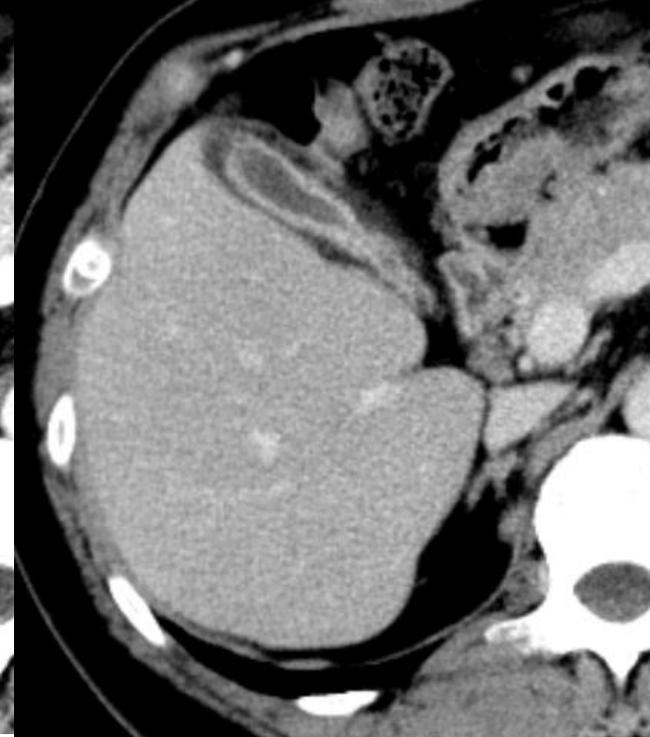

FT1



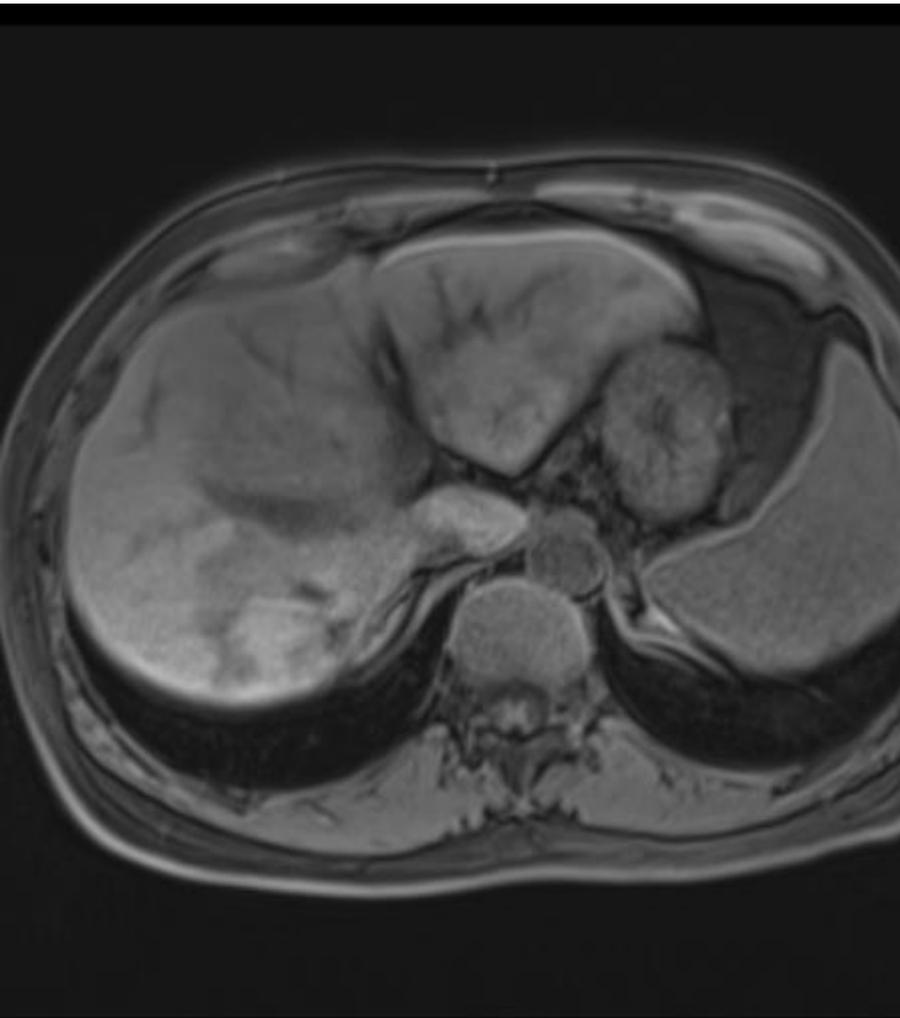

FT2



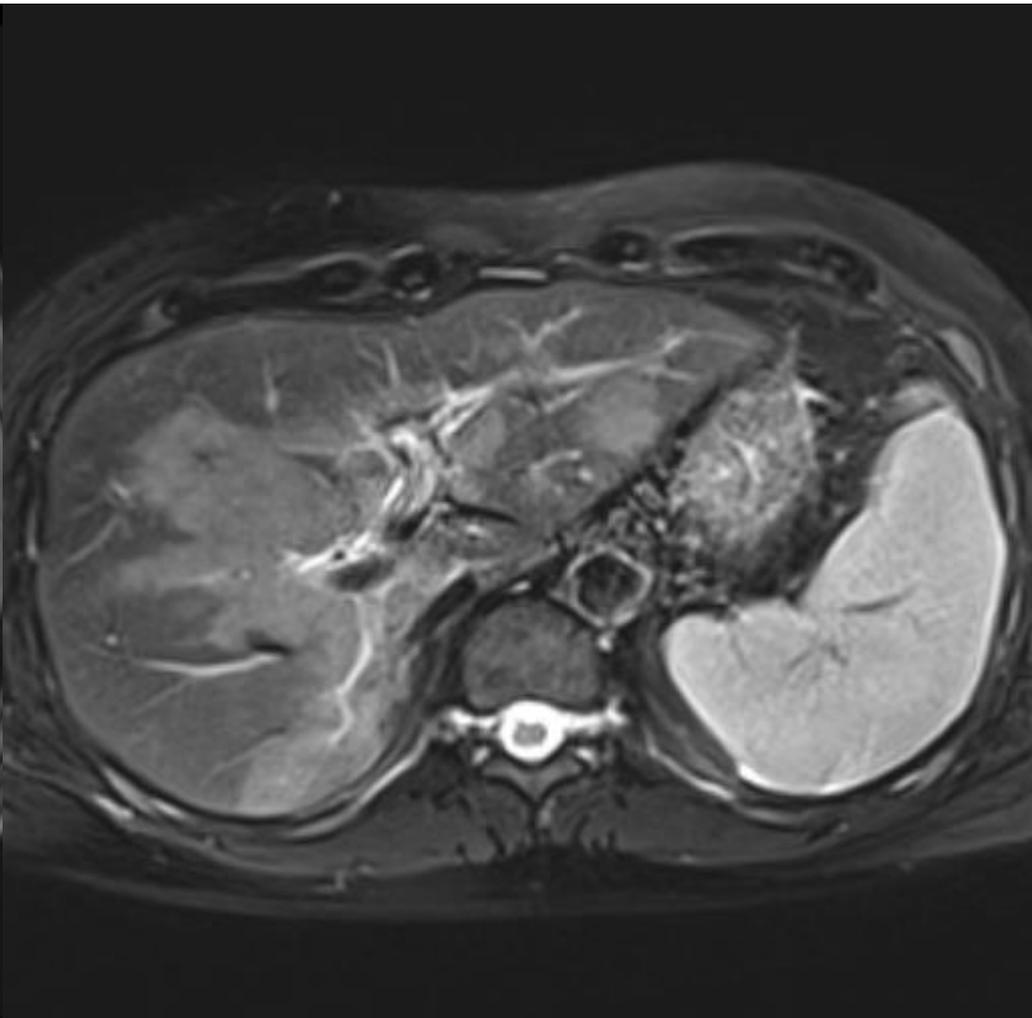

Dynamic early



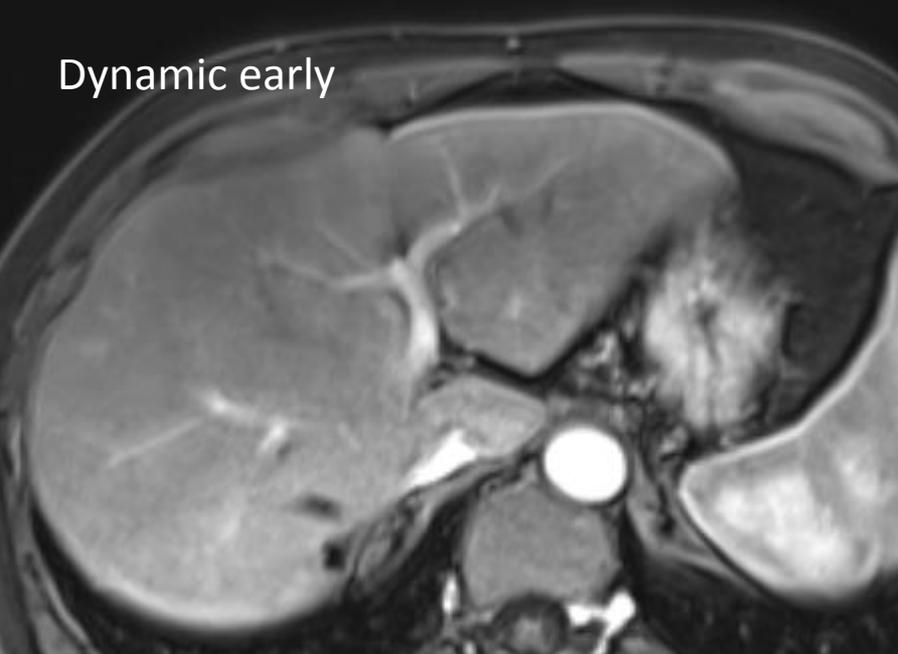

EOB 15 min



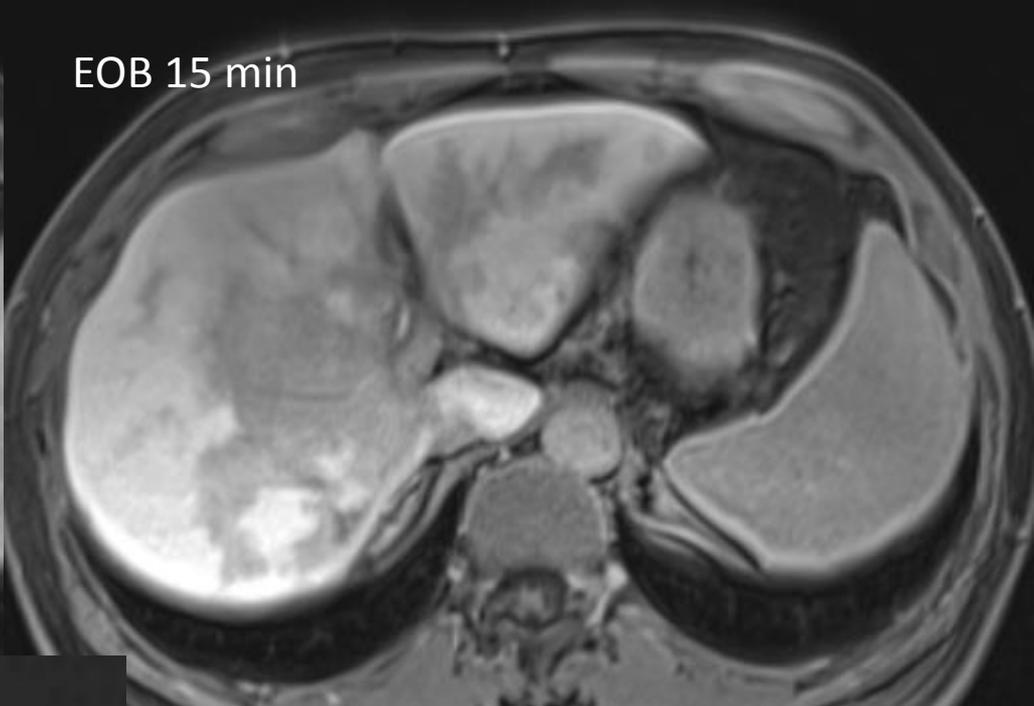

b1000



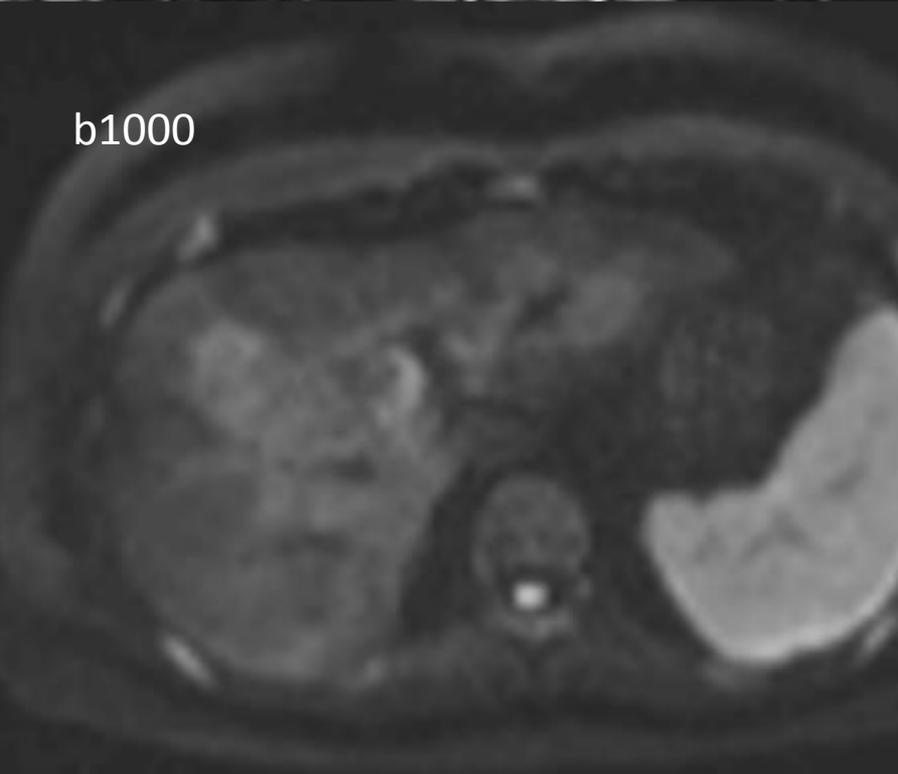

ADC

