# 第5椎間板炎による脊柱管内硬 膜外膿瘍、腹膜外腔膿瘍

52M

- 1/1 腰痛：朝入浴時、出現。鎮痛薬を2回服用するも軽減せず、救急要請、23:40病院着。坐薬、経口鎮痛薬され、帰宅するも収まらず、
- 1/3 右下肢痛、筋力低下
- 1/6 福島整形外科受診、硬膜外膿瘍疑いにて紹介となる。
- 1/8 当院受診、感染性心内膜炎疑いにて入院となる。

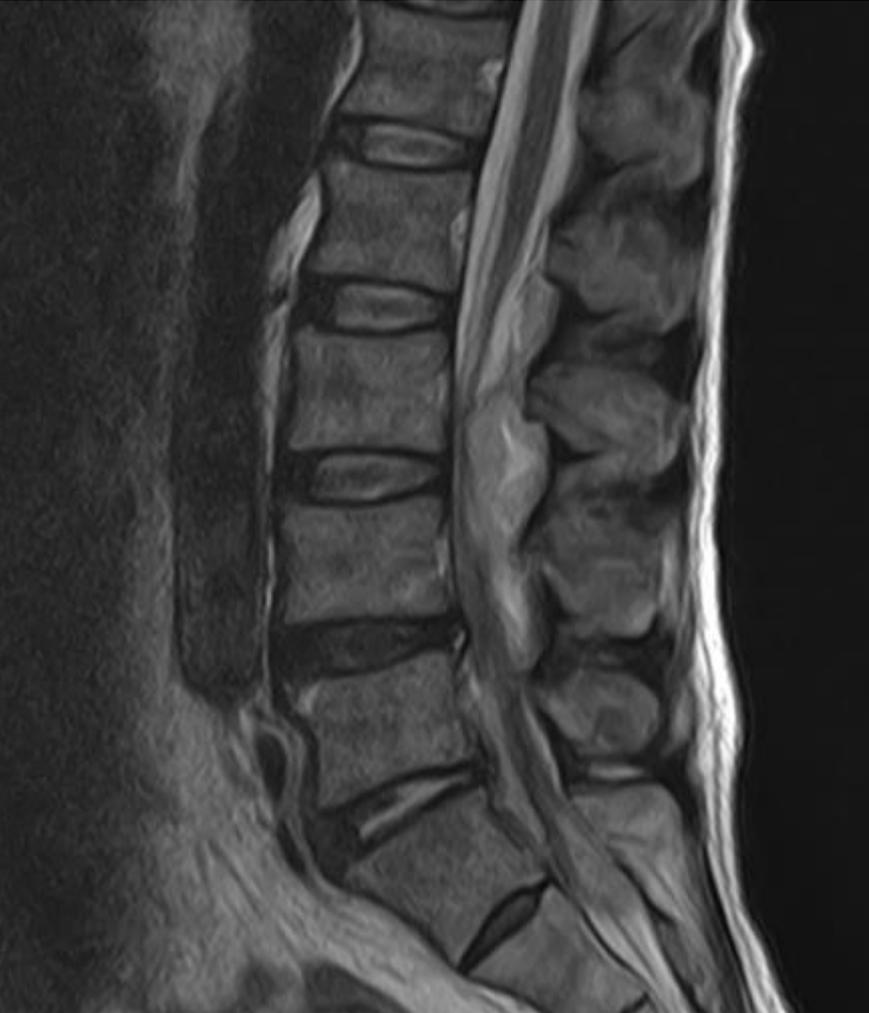

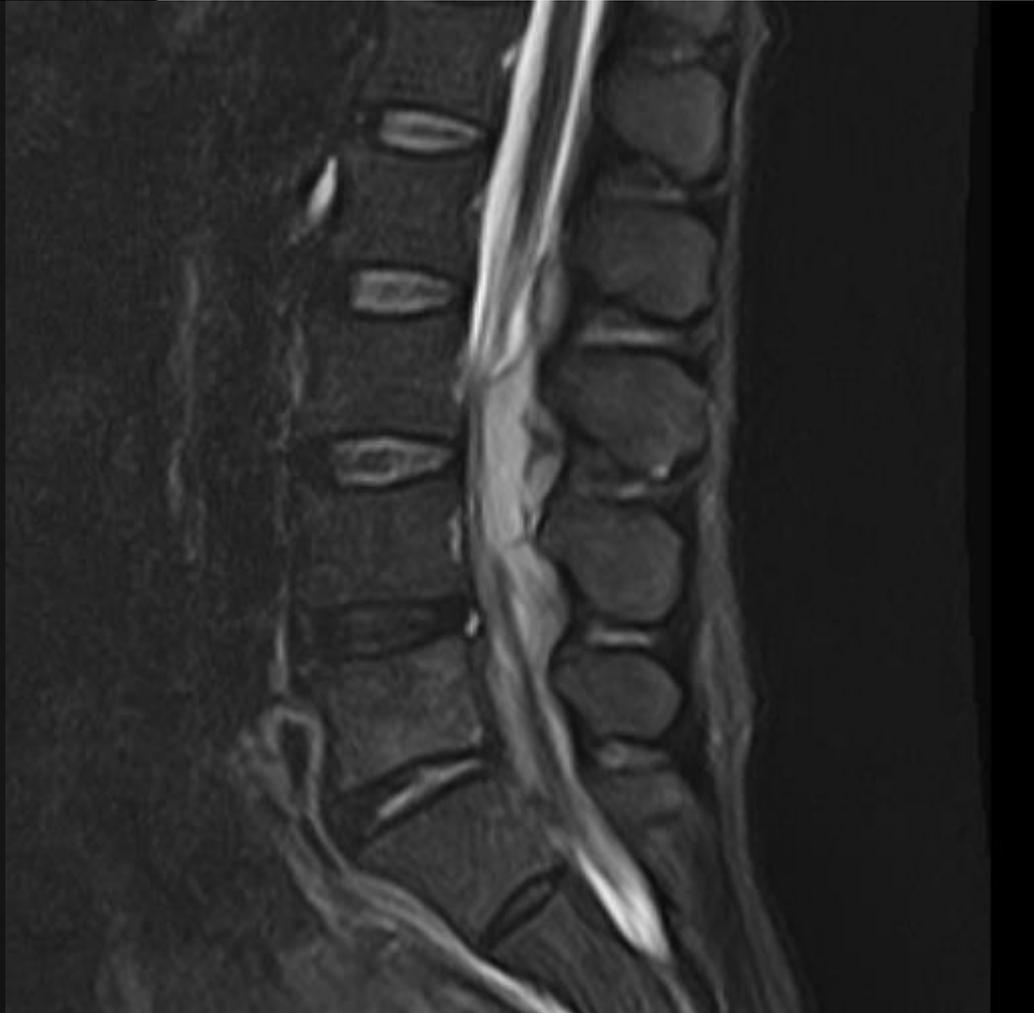

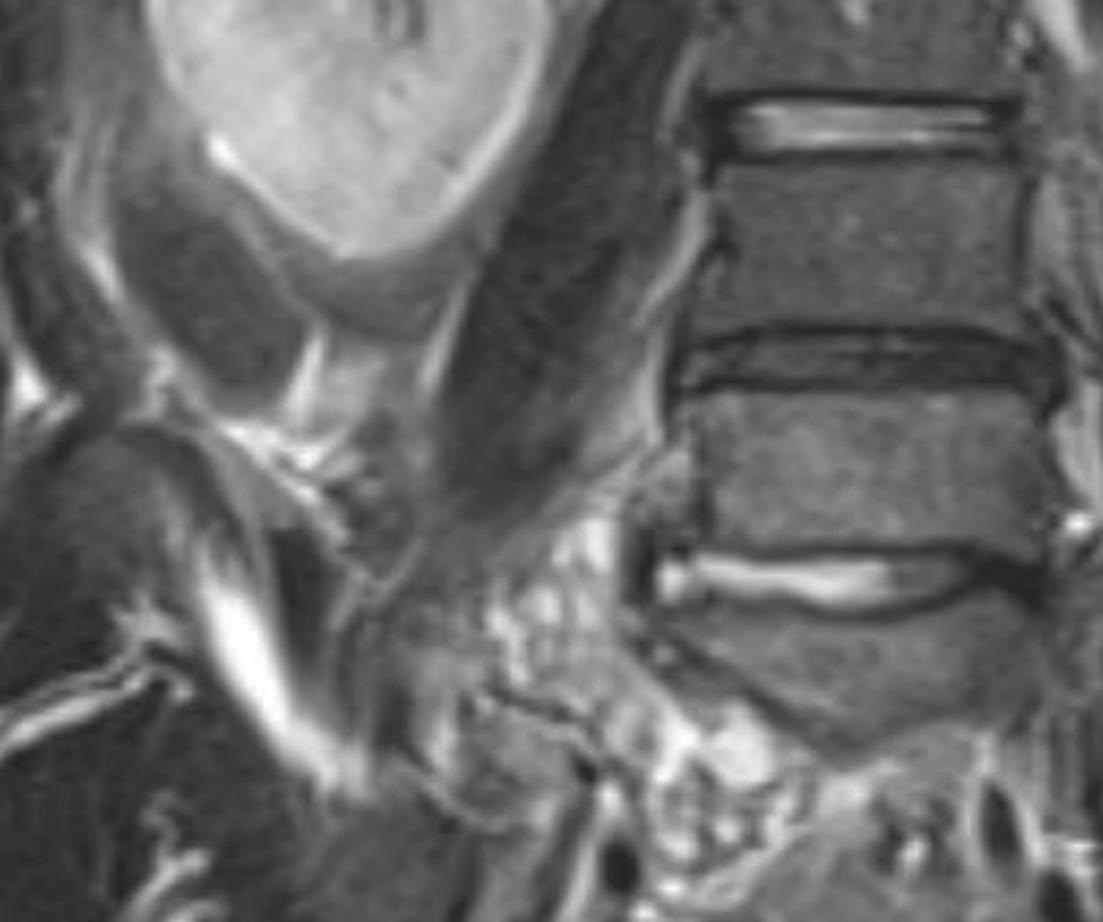

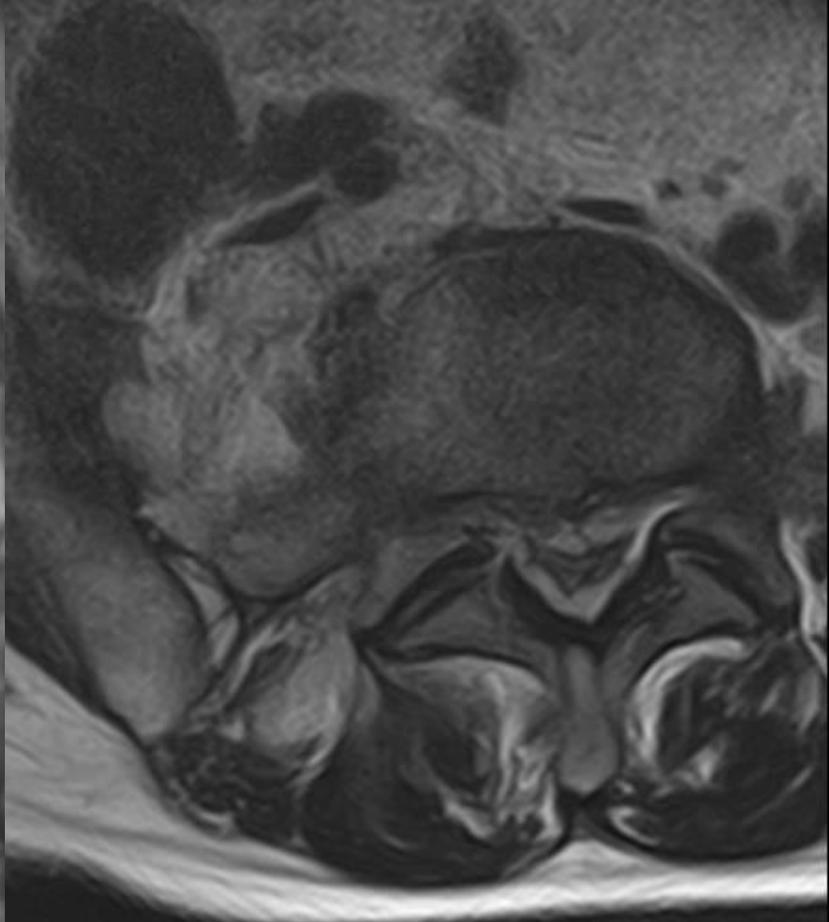

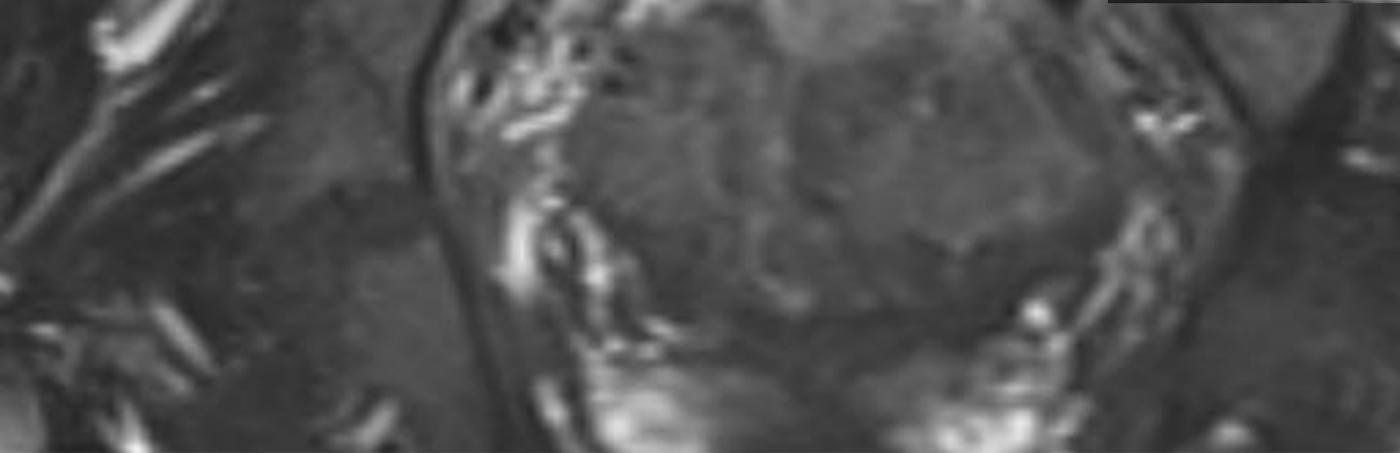

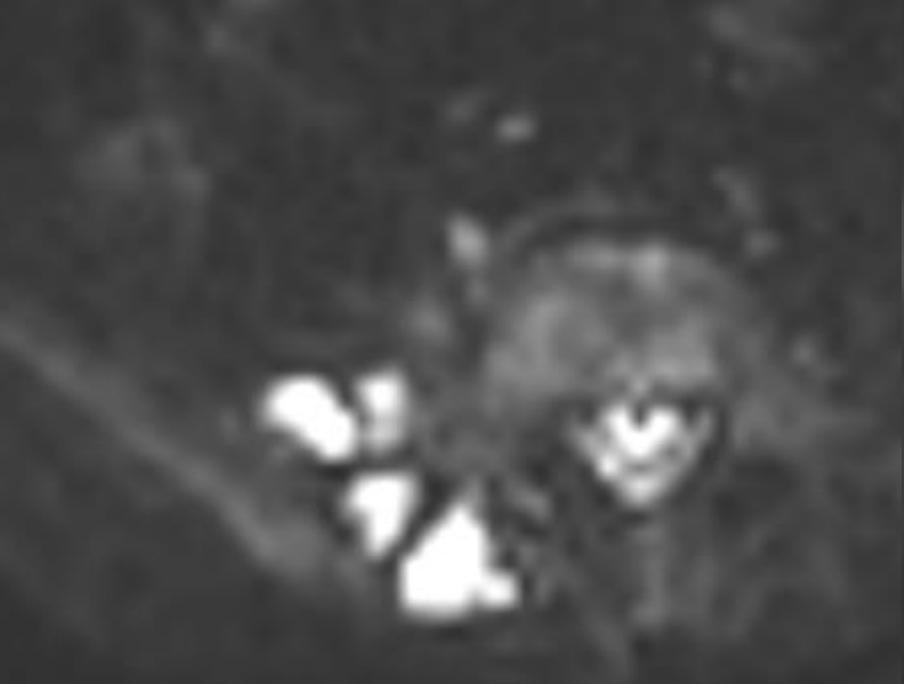

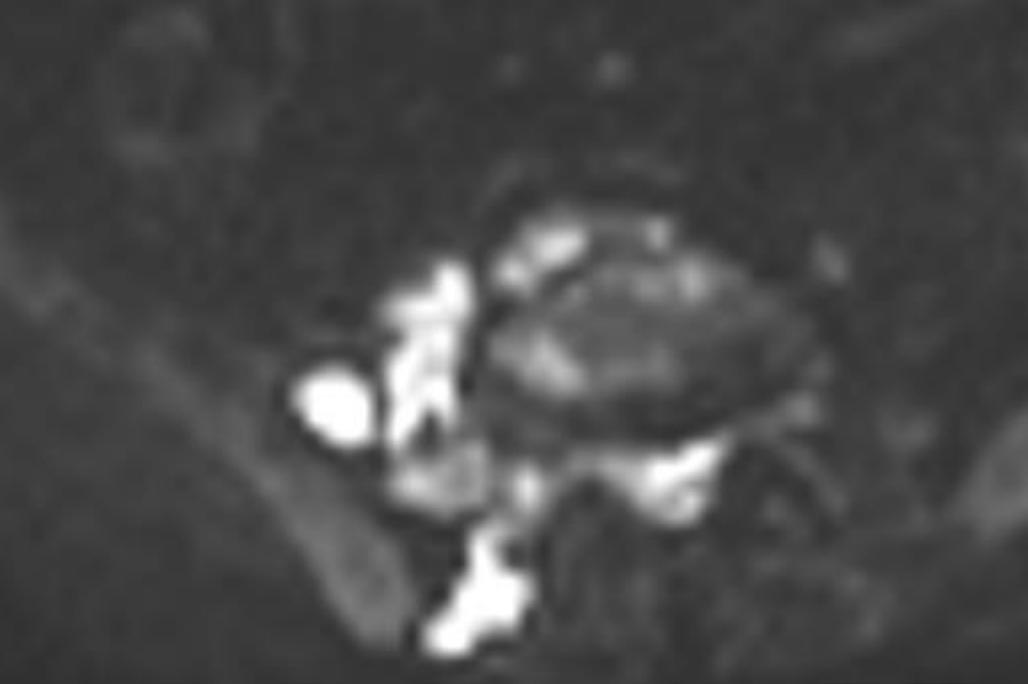

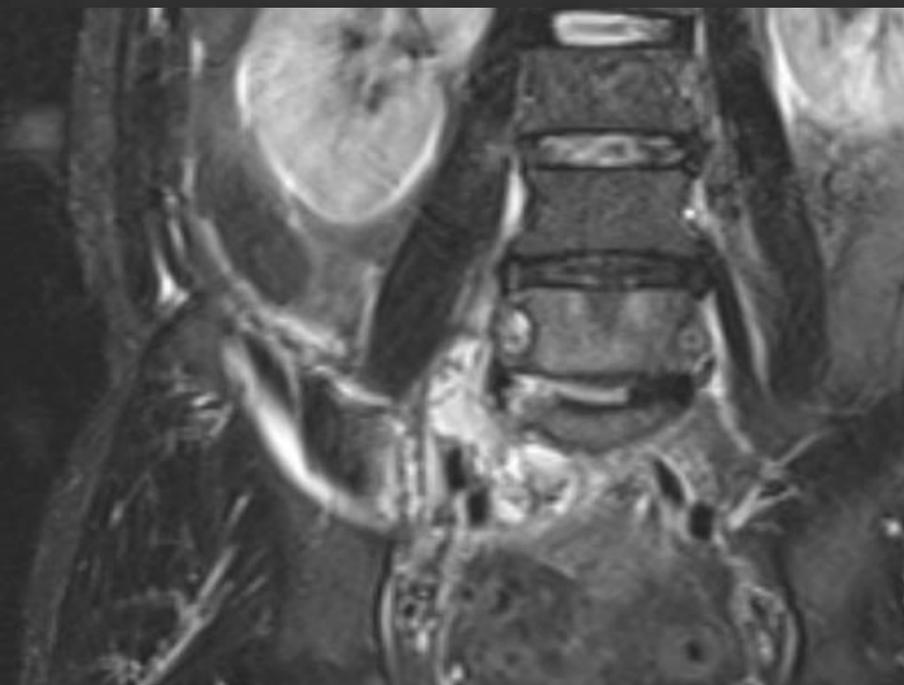

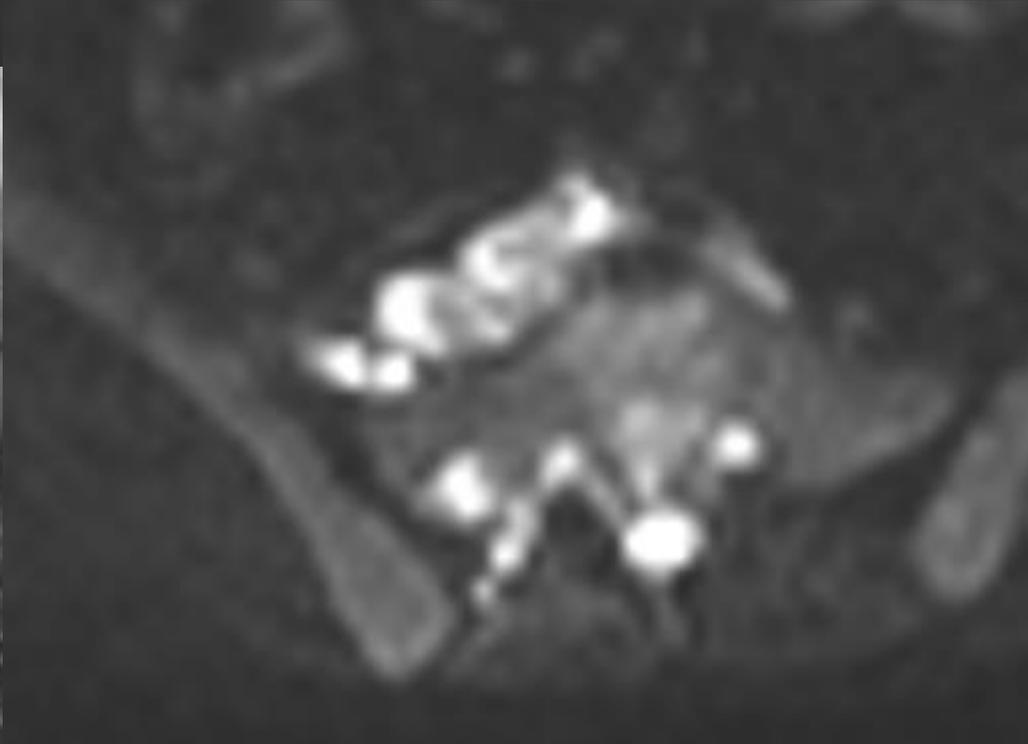

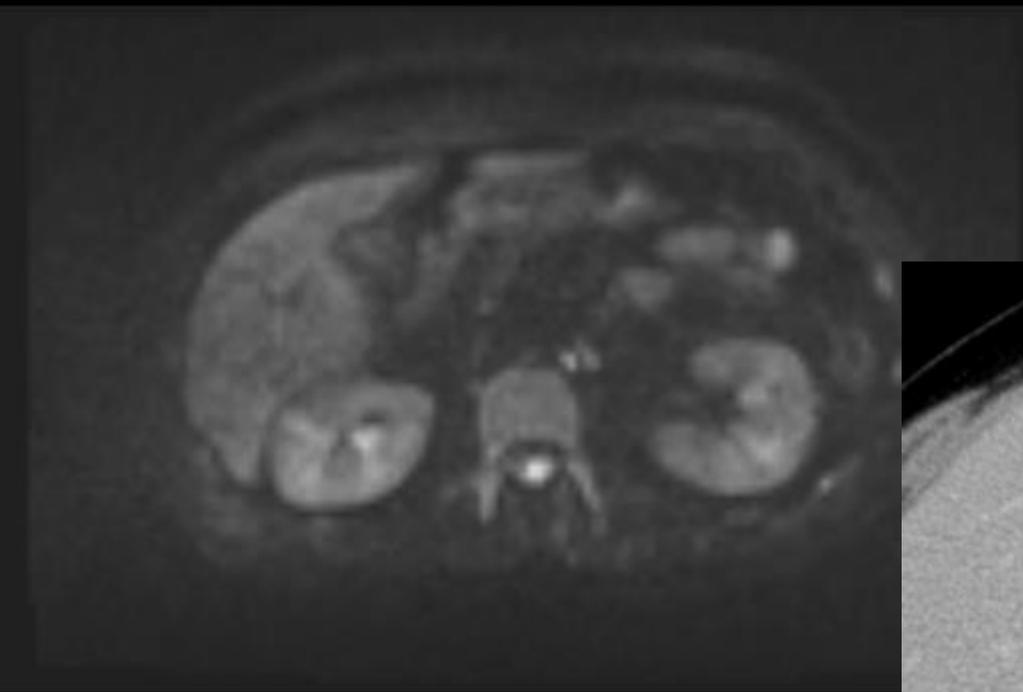

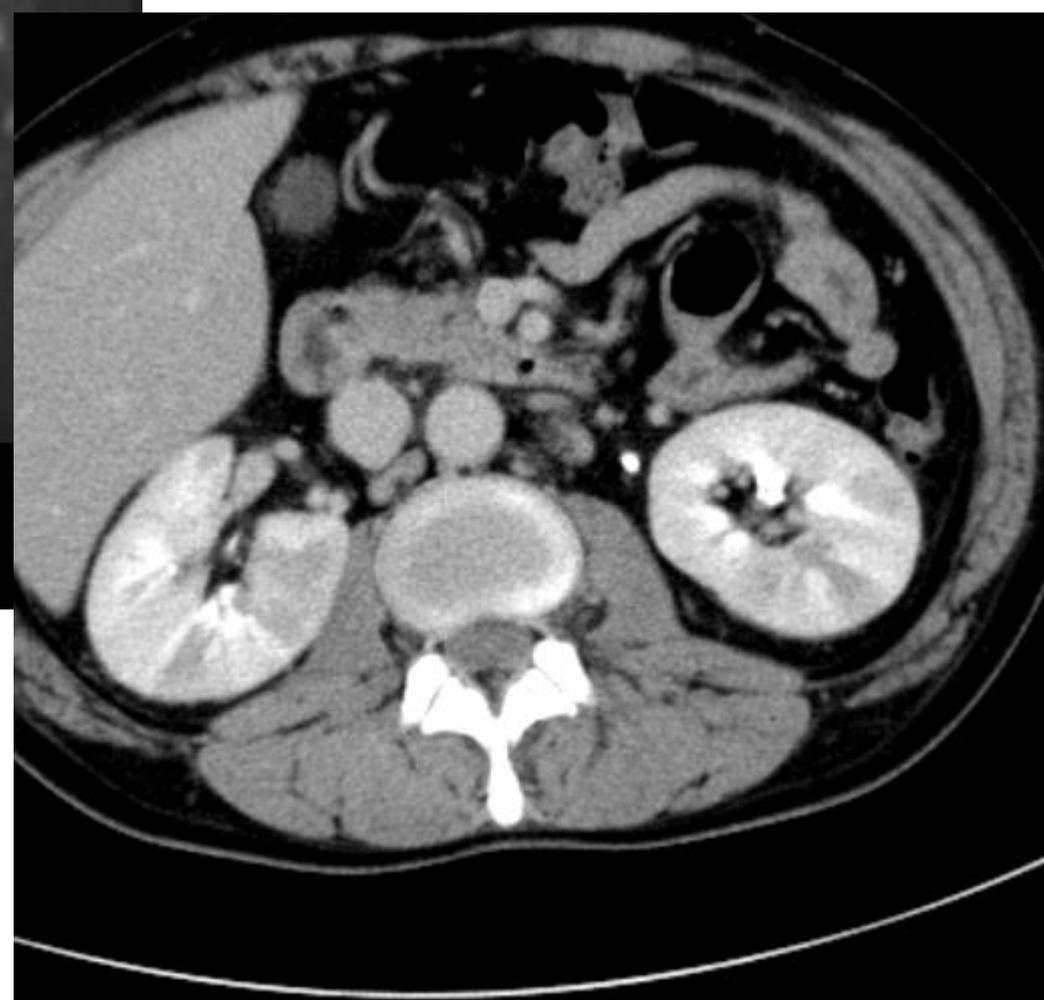

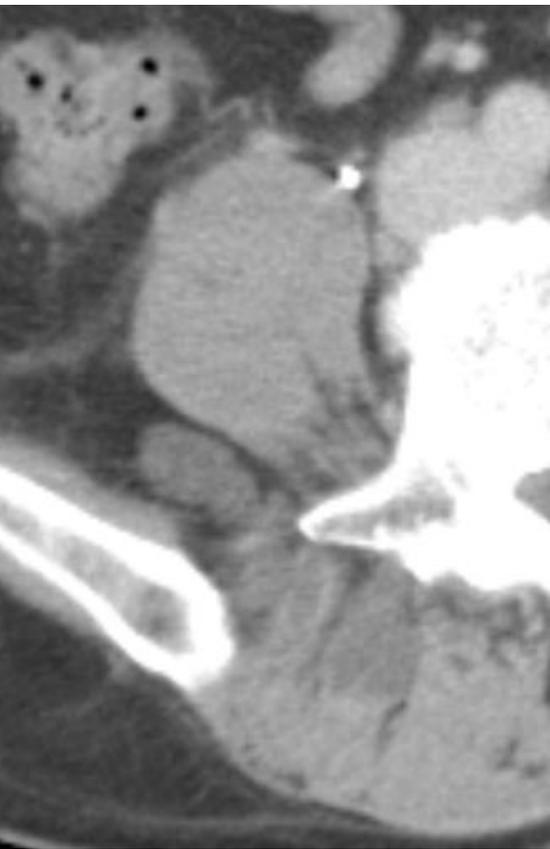

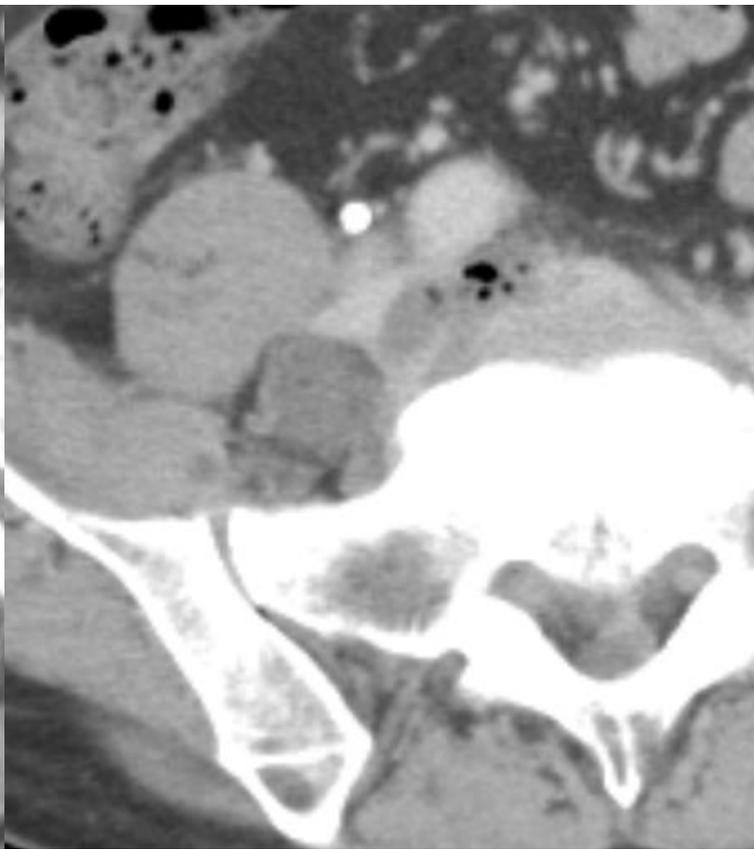

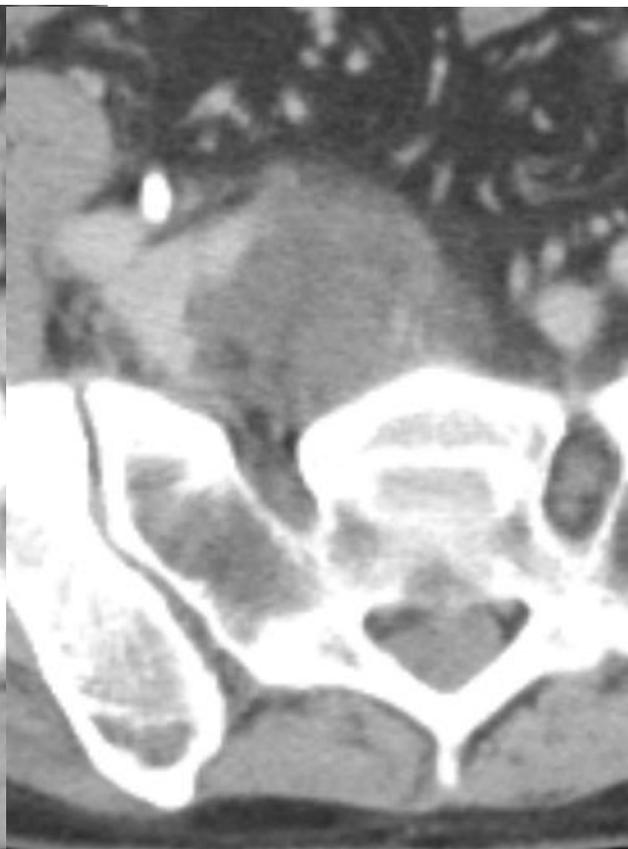

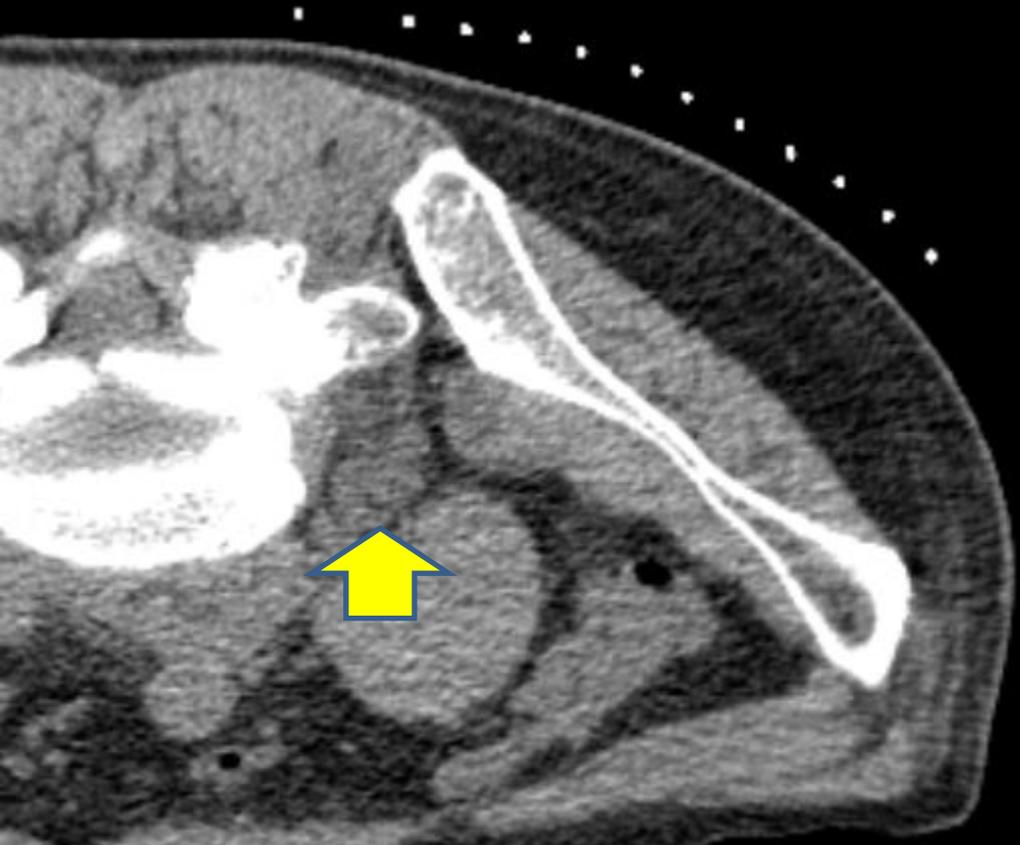

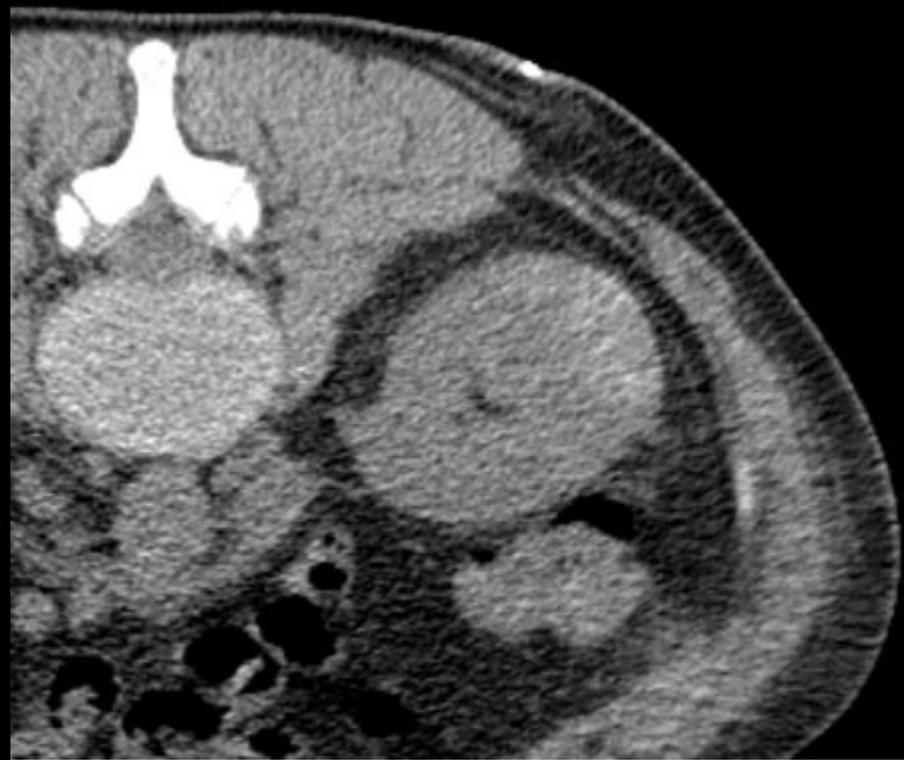

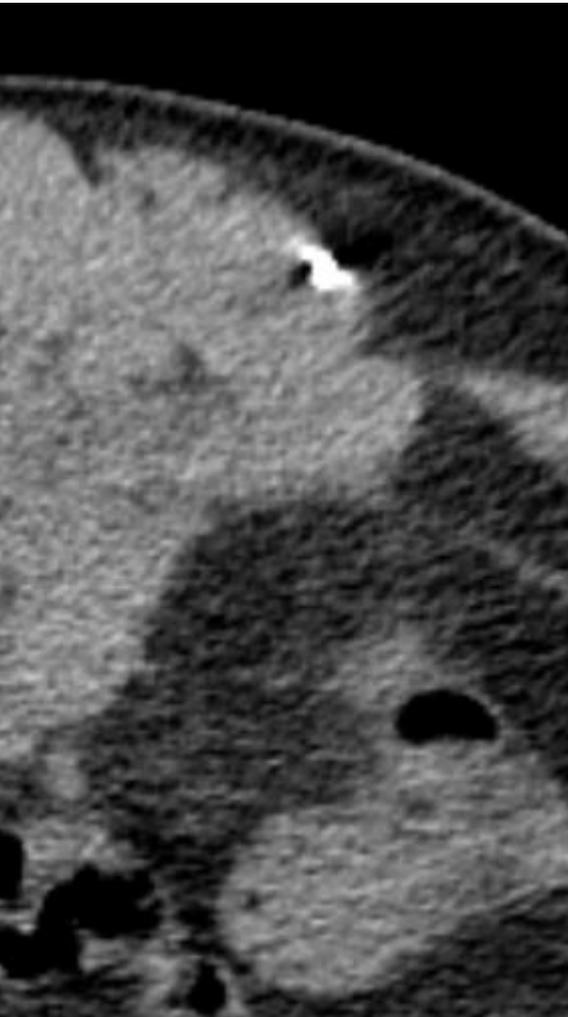

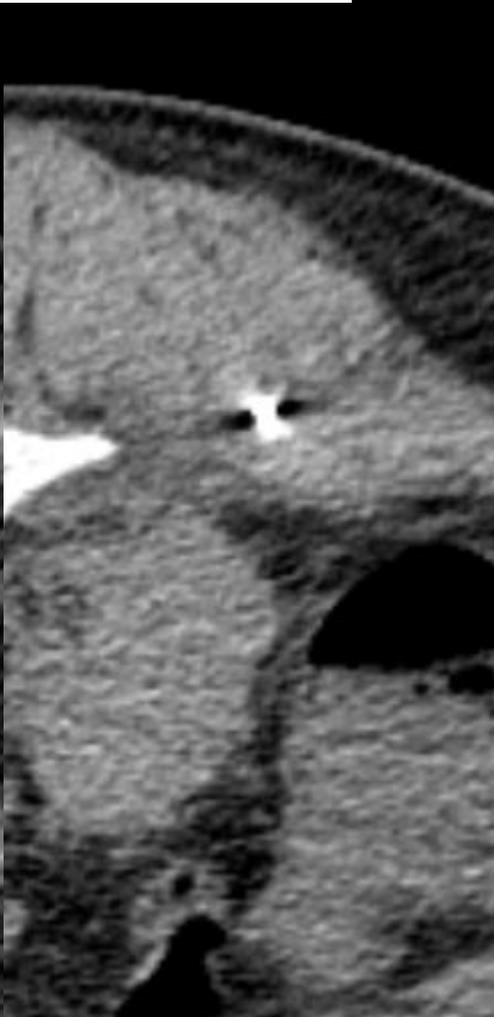

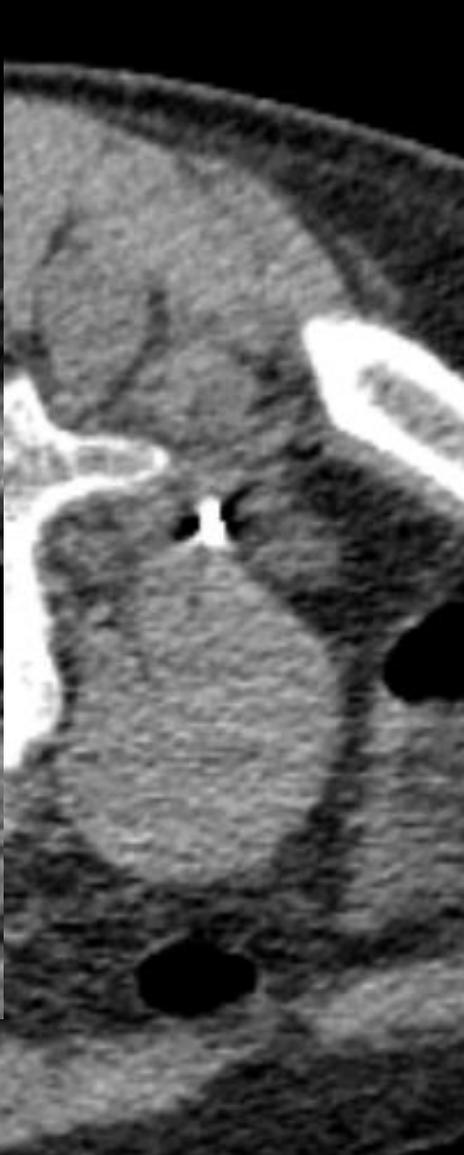

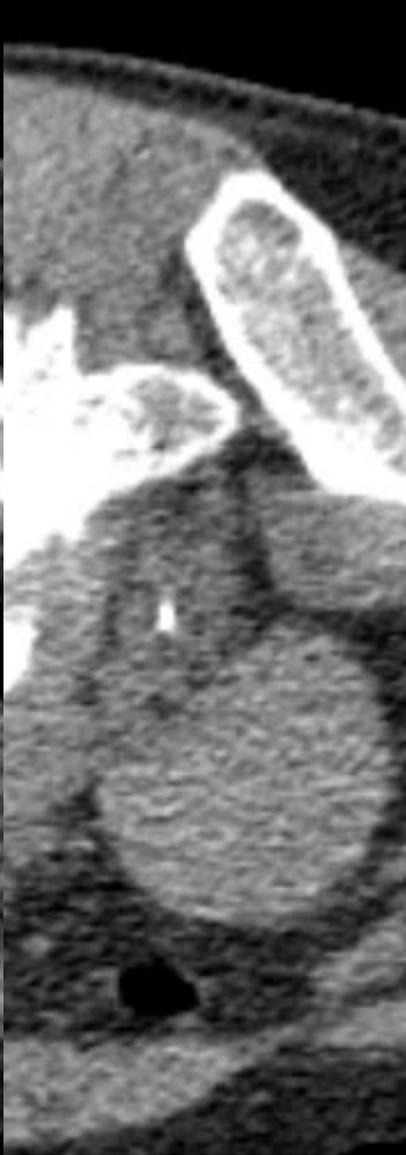

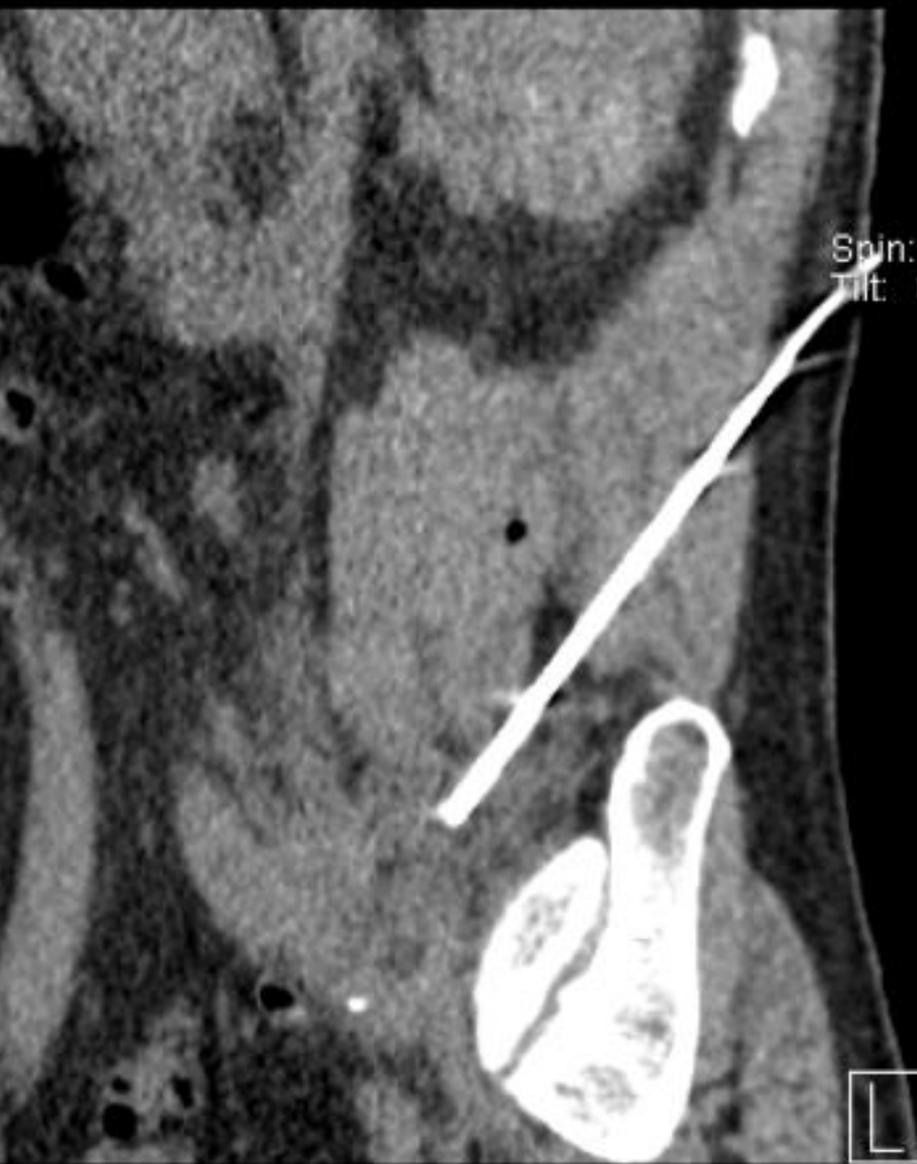

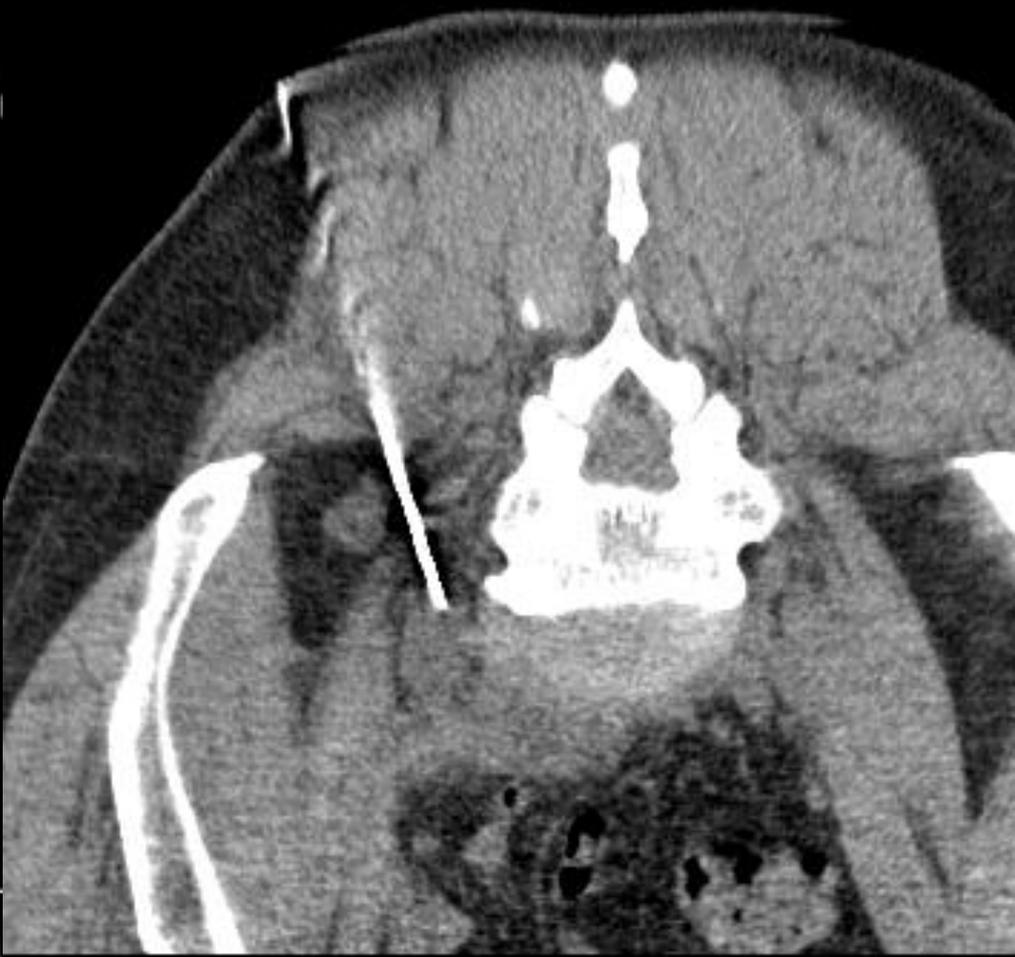

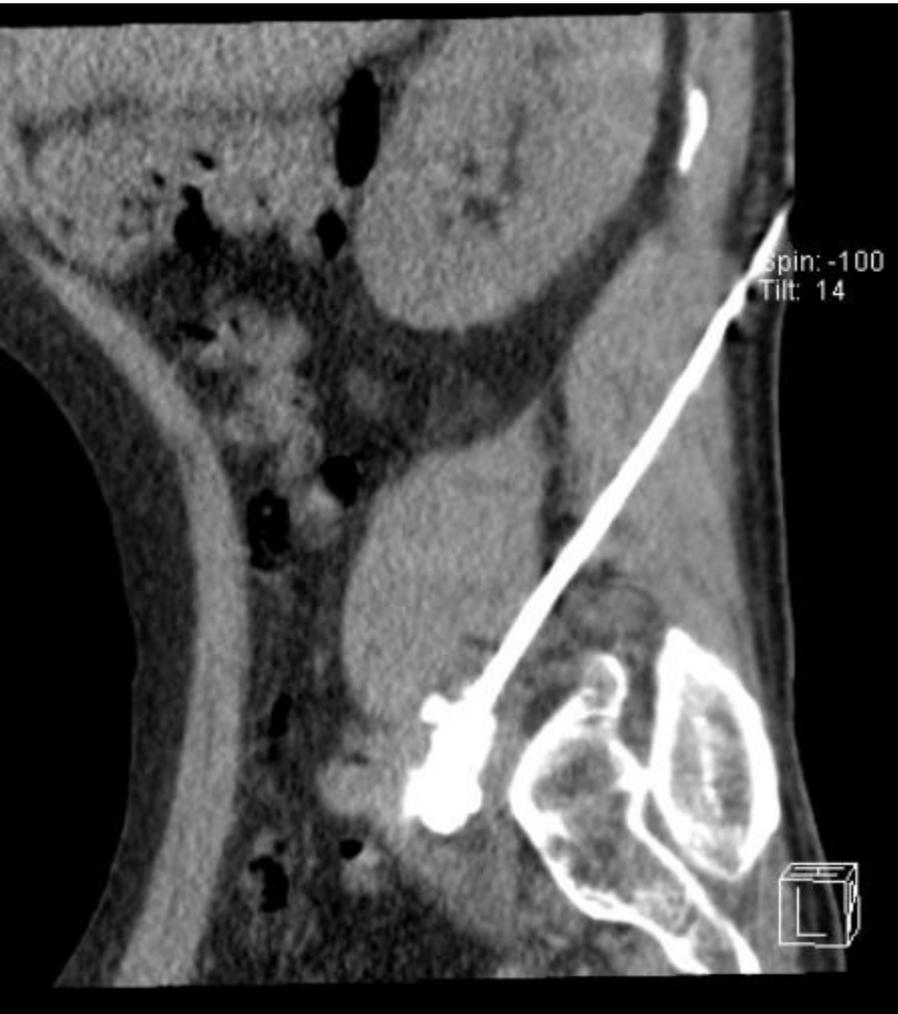

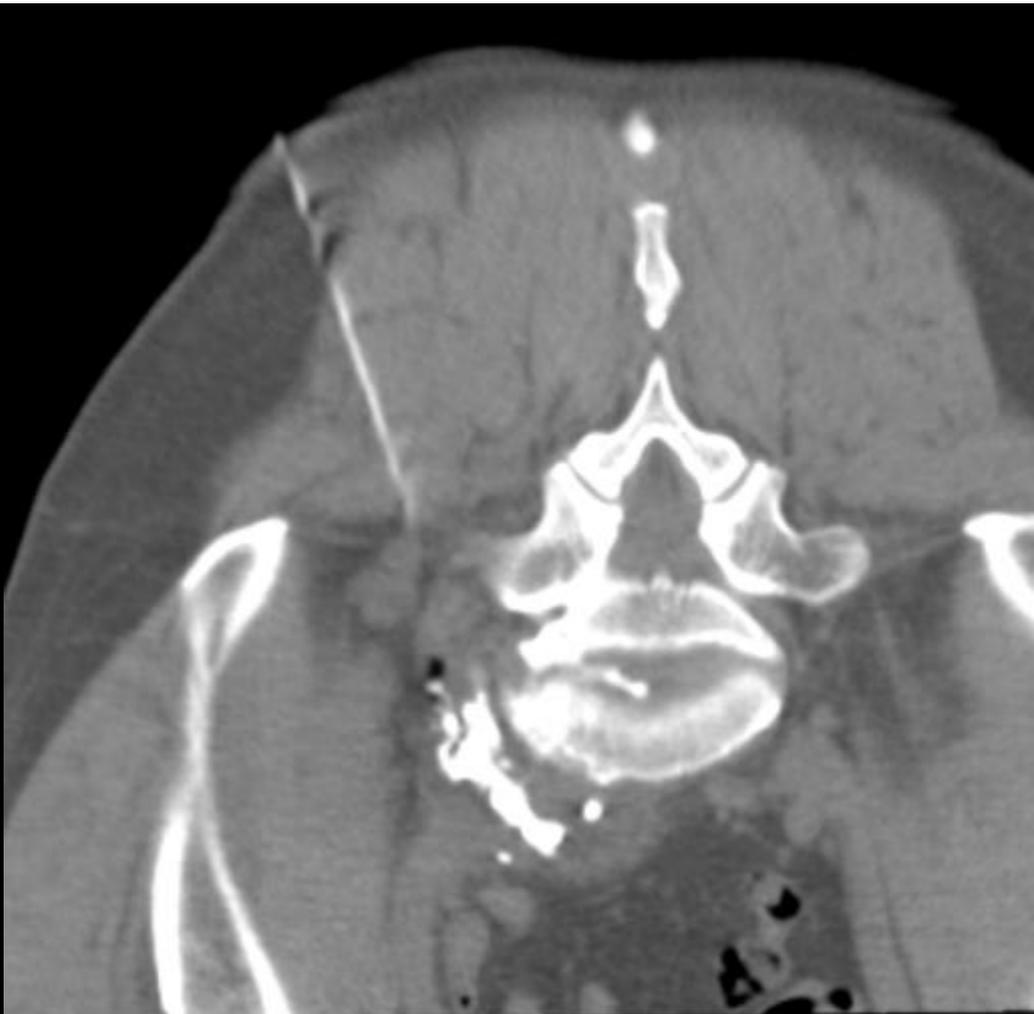

前

後

