

症例：70歳代、女性

平成20年11月脳出血で当院脳外科に緊急入院
2週間後、突然プレショック状態、低酸素症が出現、肺塞栓と診断

CT及び超音波検査にて肺動脈に血栓、下大静脈～
左下肢深部静脈に血栓がみられ、左下肢の腫脹あり

下大静脈フィルター挿入が計画された

*脳出血後のため、抗凝固療法は困難
(コミュニケーションも困難)

入院時頭部CT



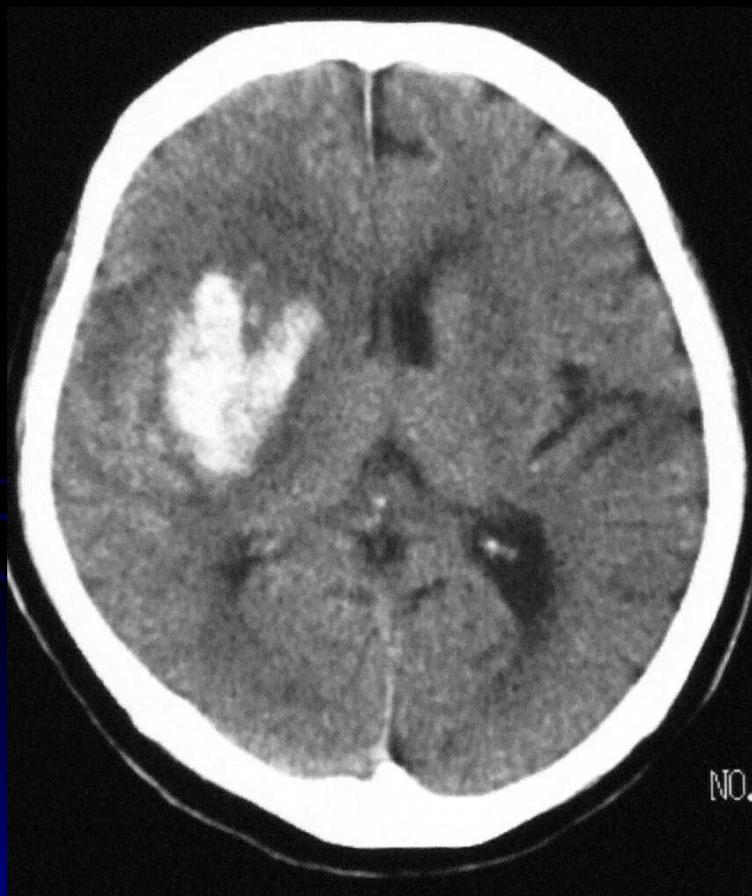

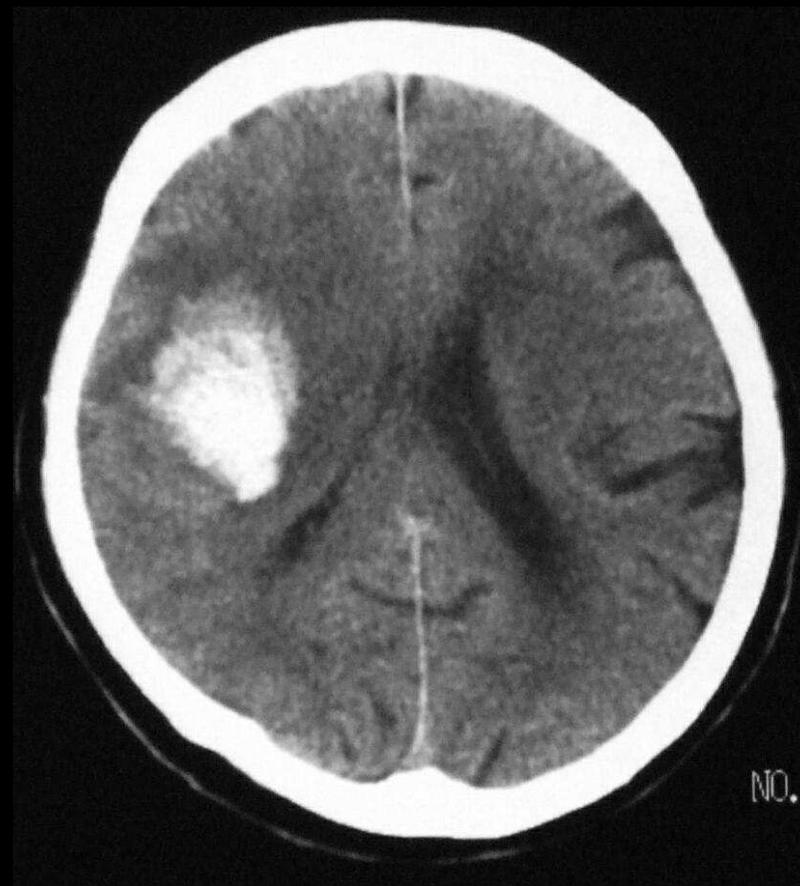

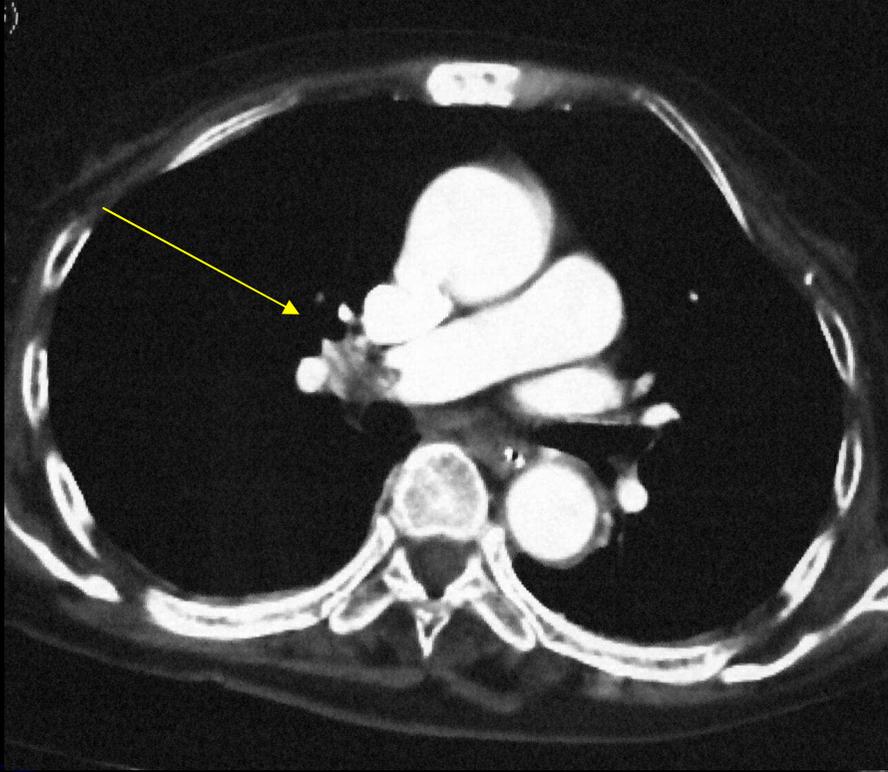

造影CT

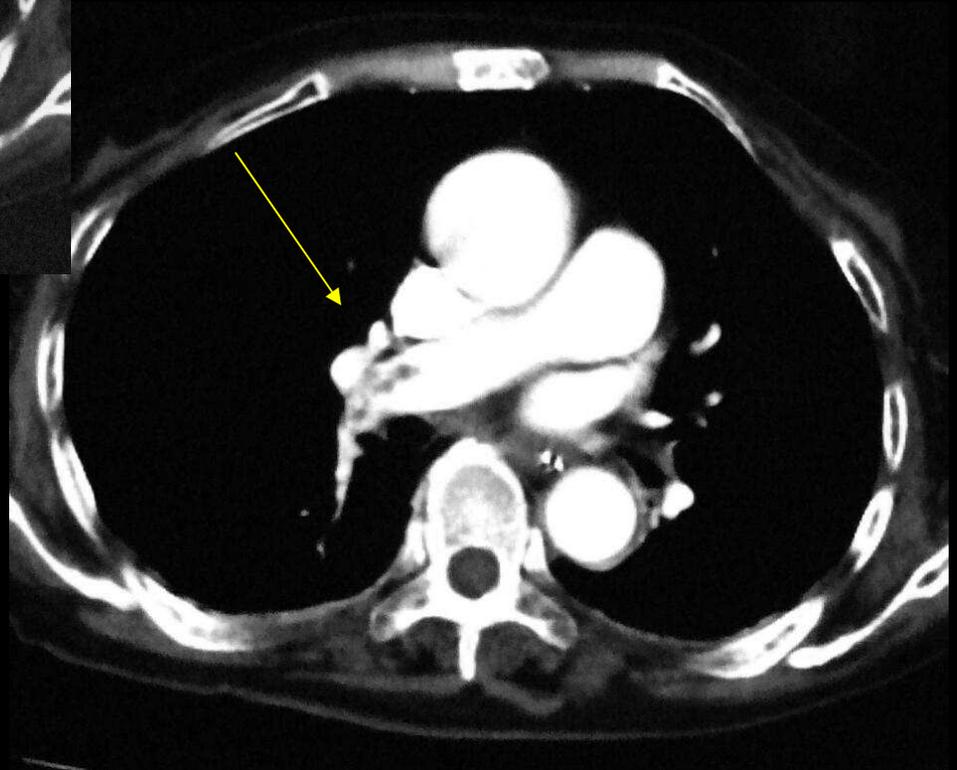

右肺動脈に
血栓

造影CT



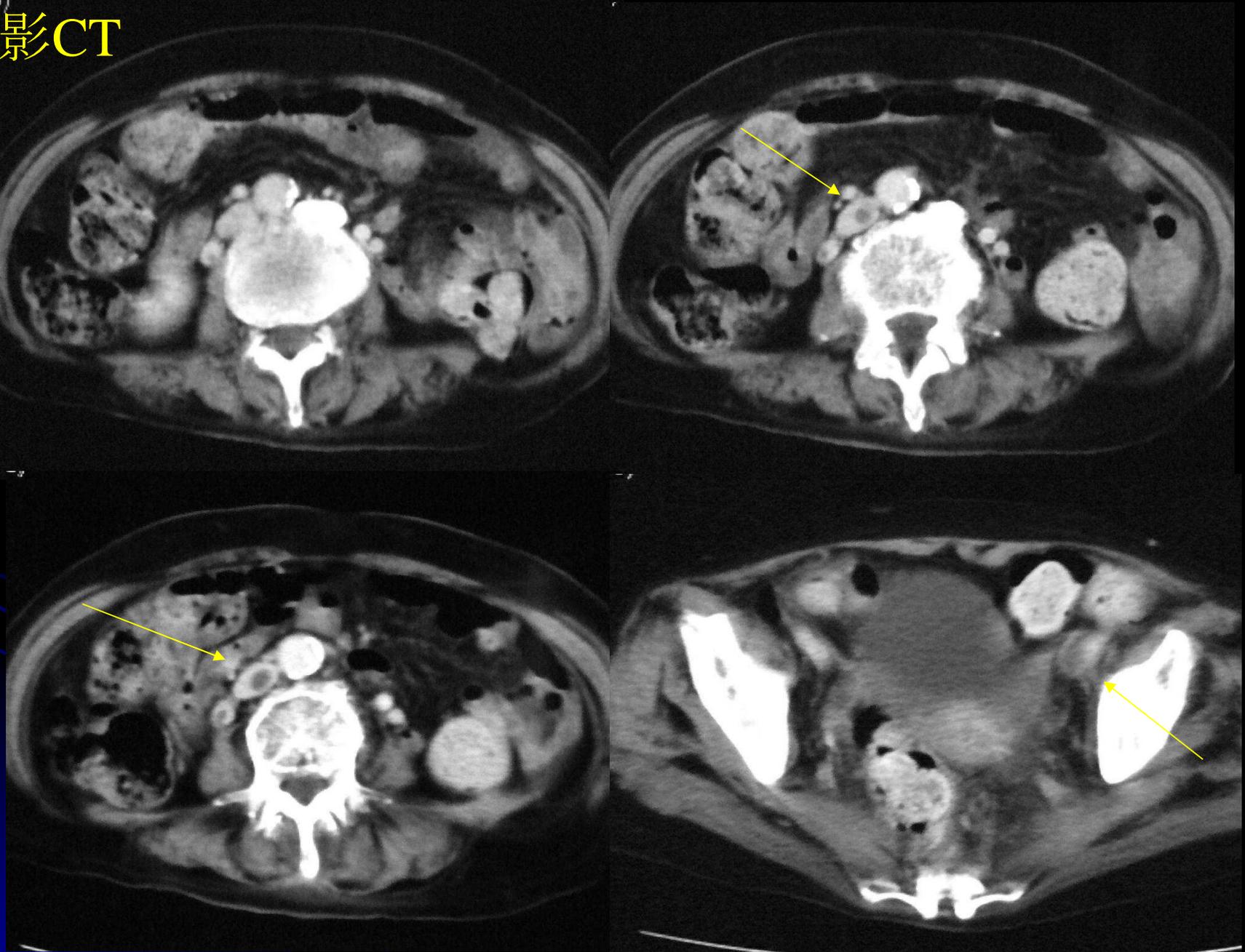

造影CT





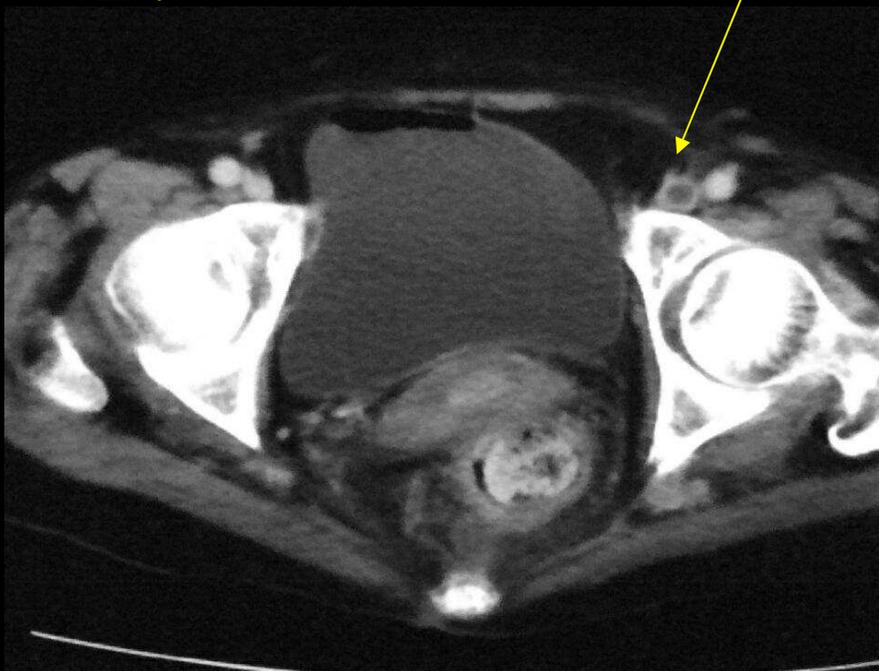

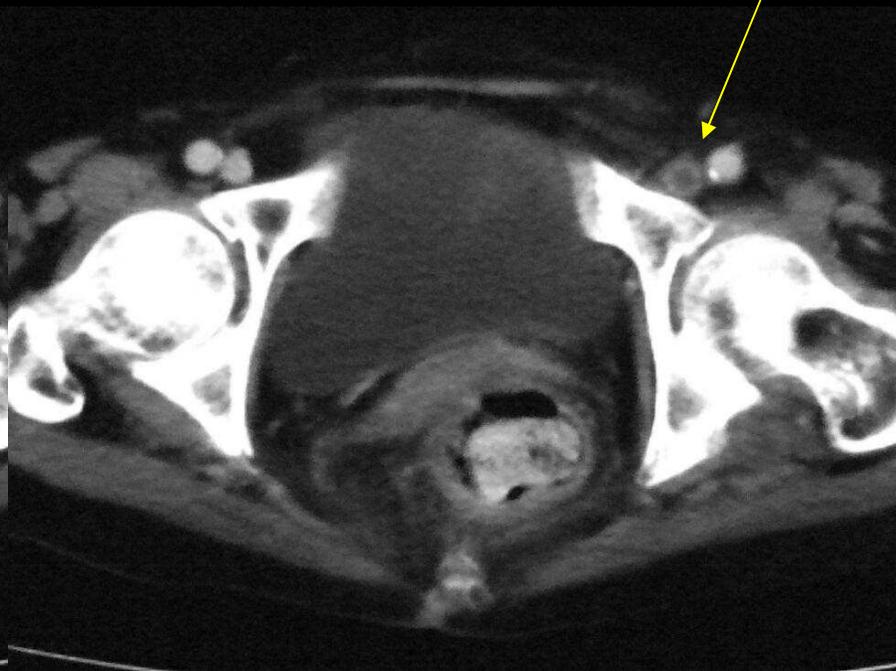

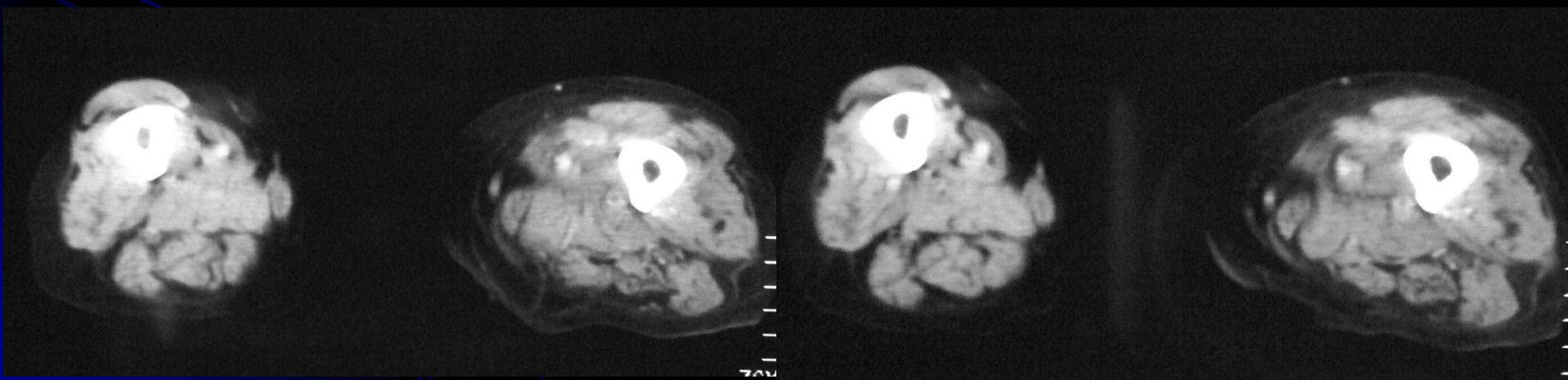

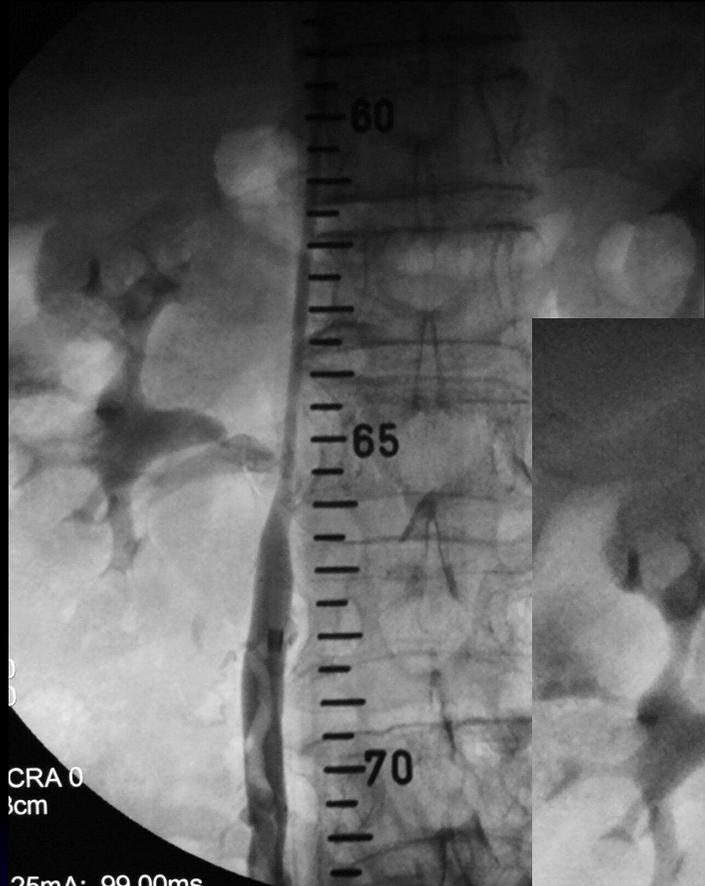

CRA 0
1cm

25mA: 99.00ms



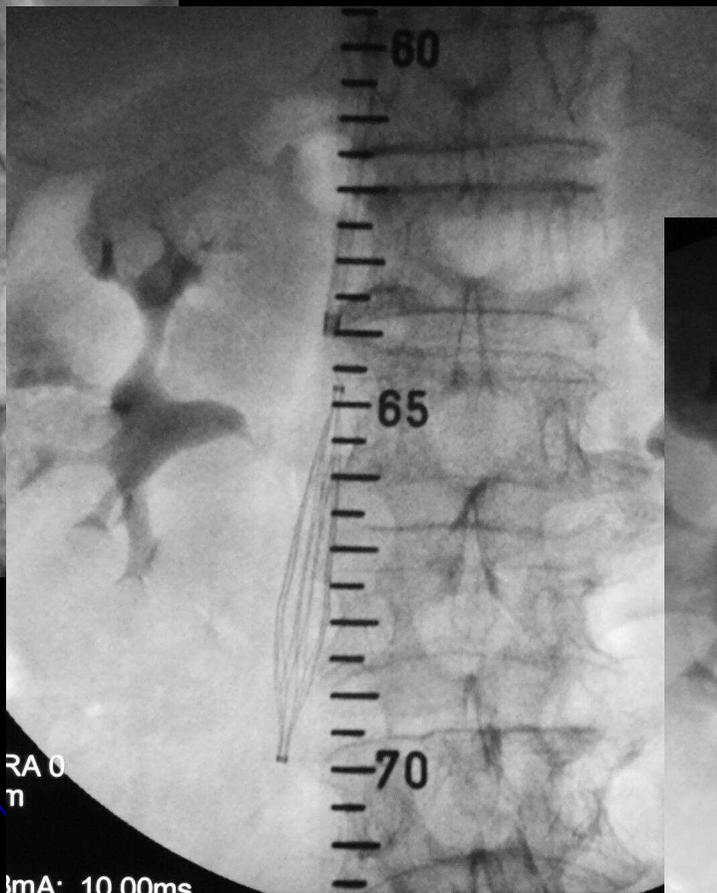

CRA 0
1cm

1mA: 10.00ms

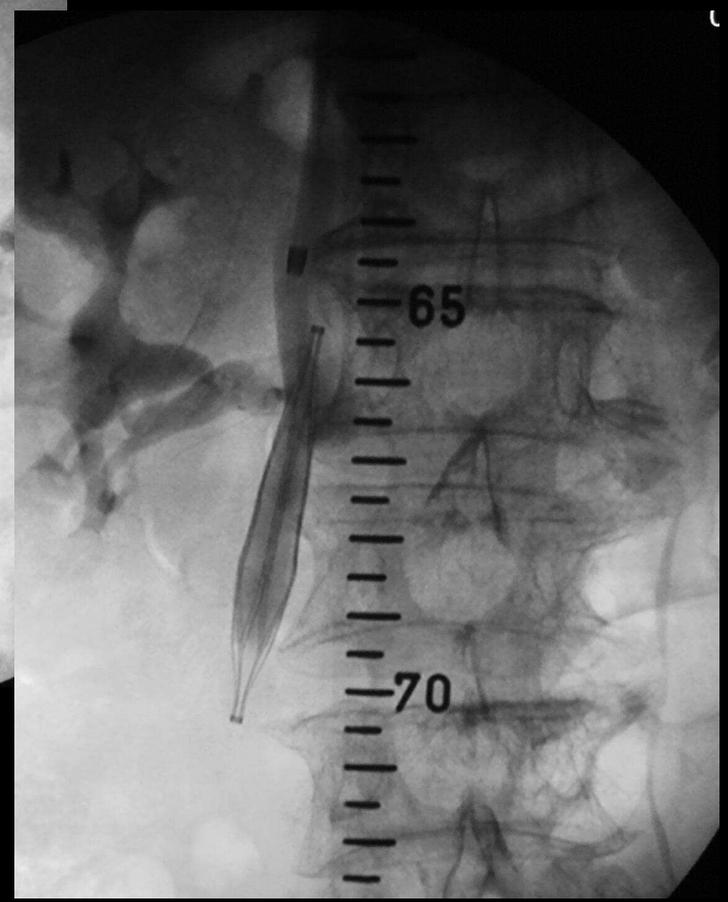

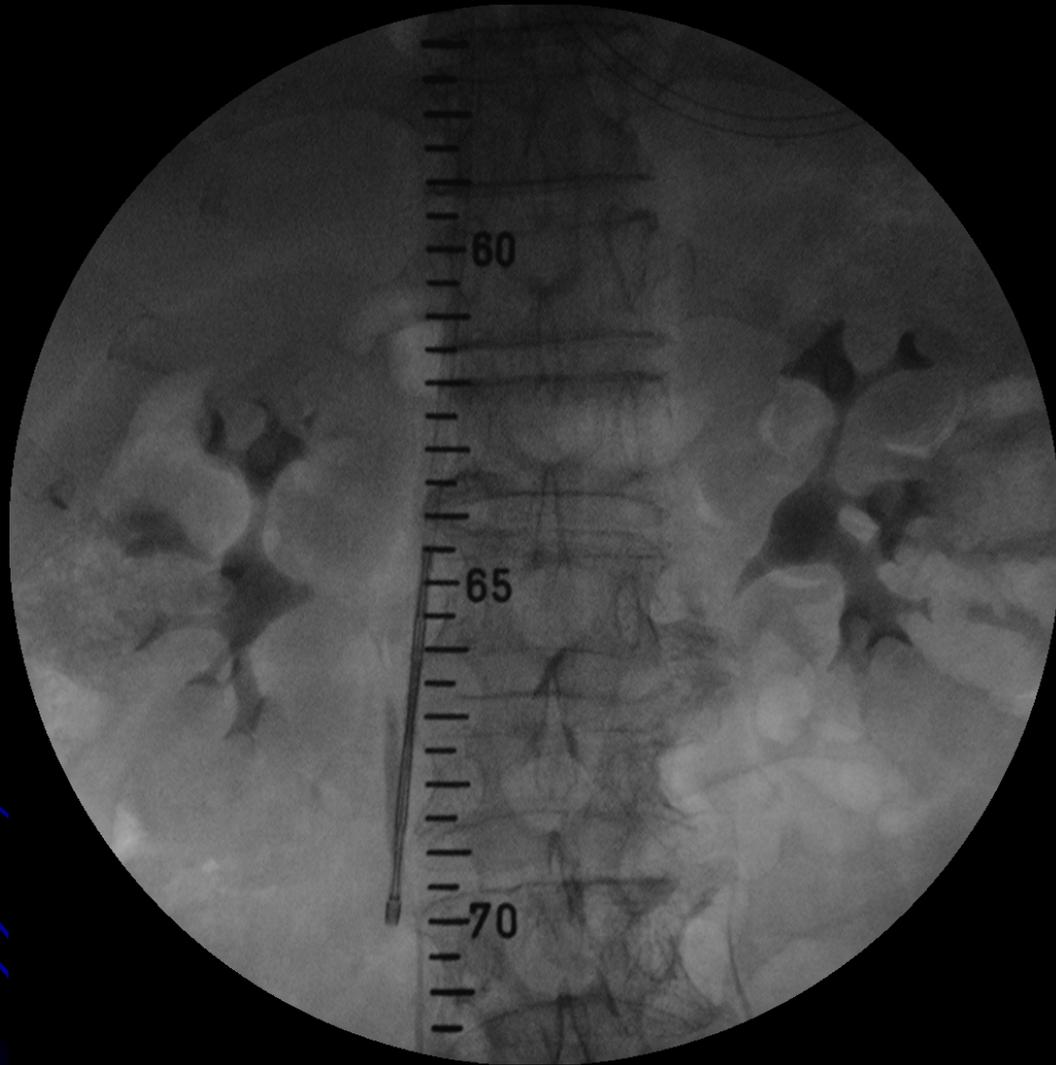

留置1ヶ月後の造影CT



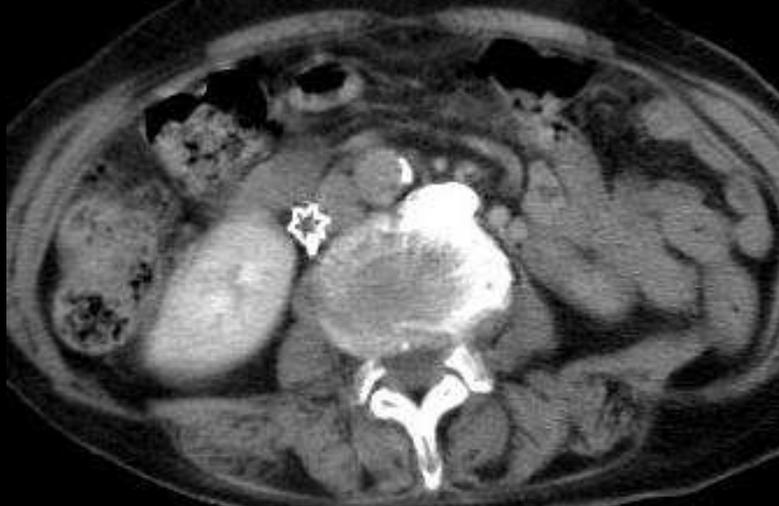

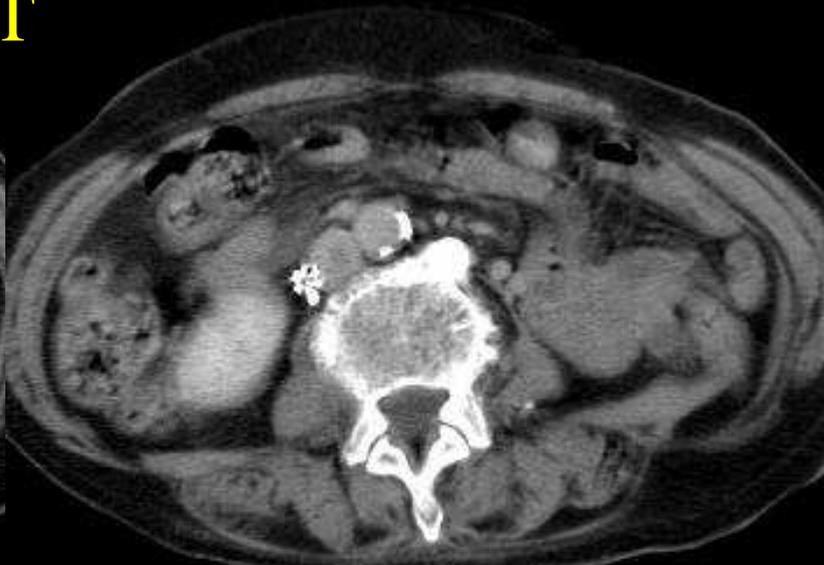

1月初旬にIVCフィルターを挿入したが、2月に再び低酸素症が出現、確認のため造影CTを施行





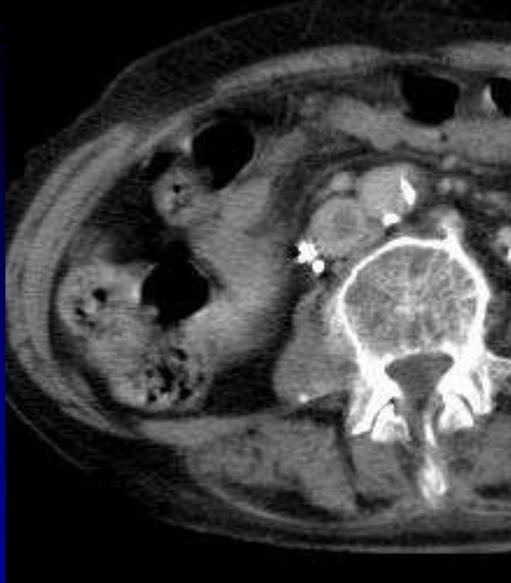

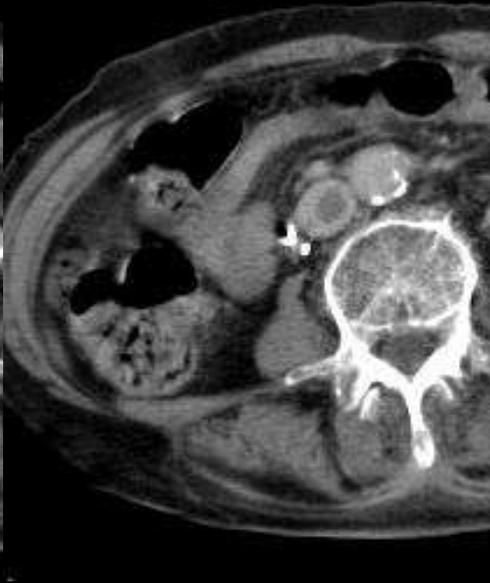

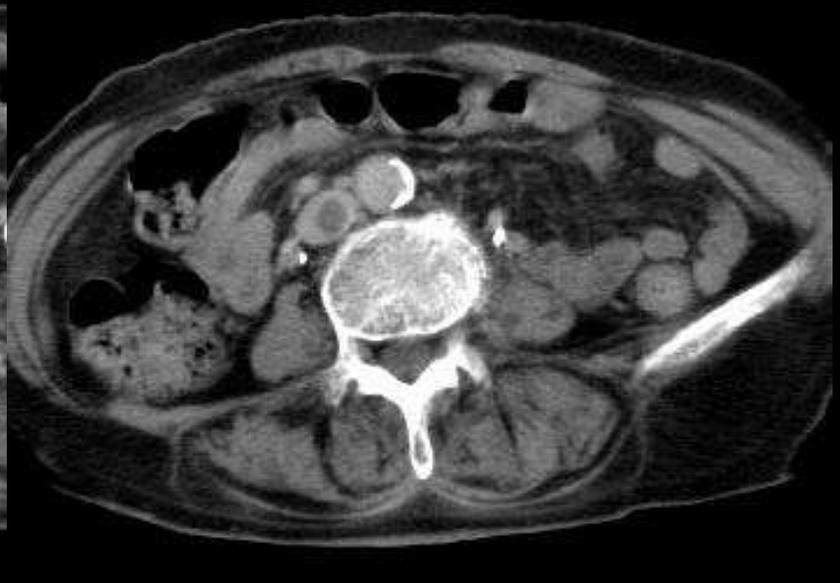

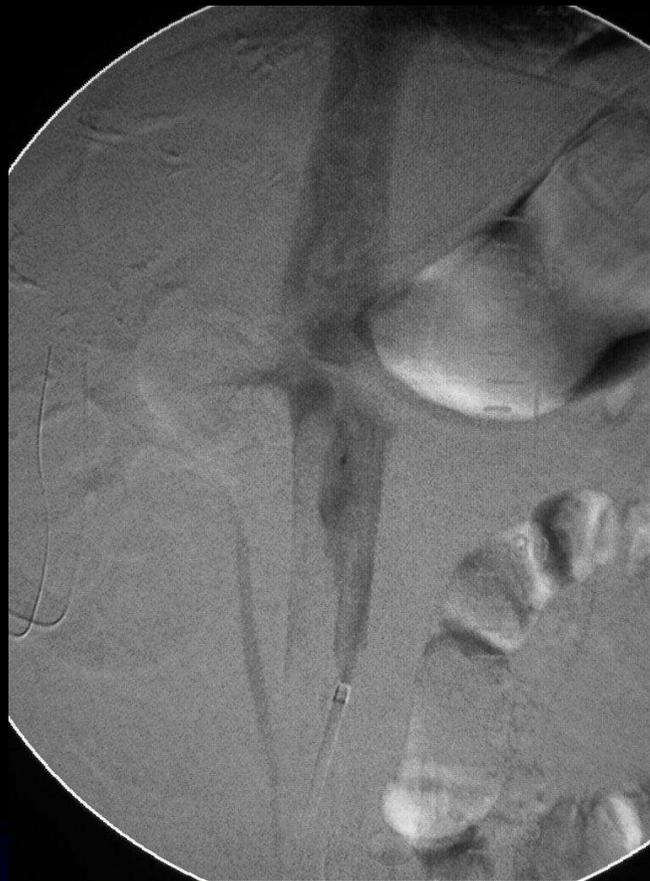

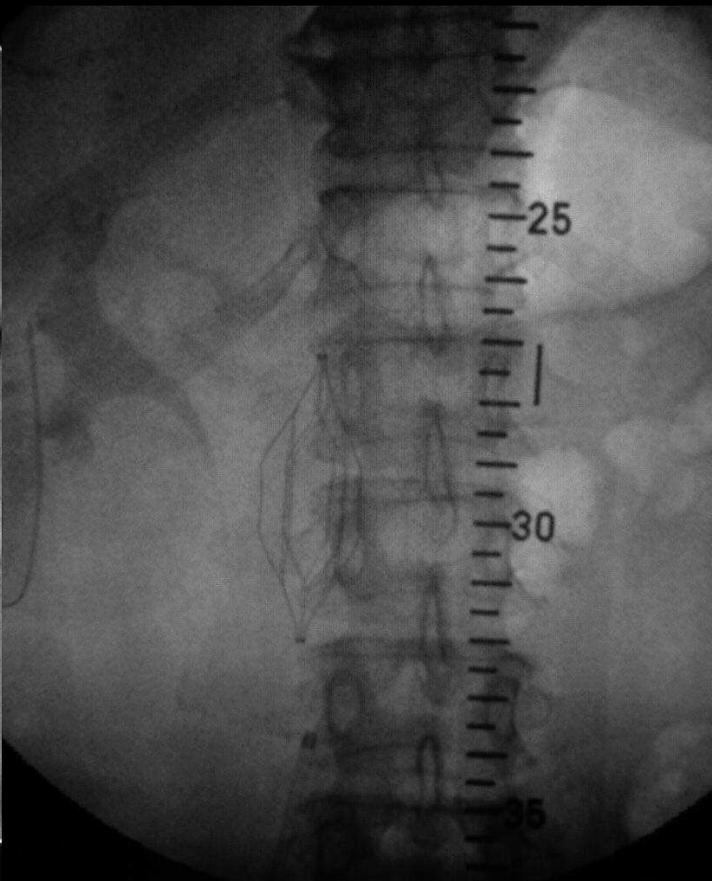

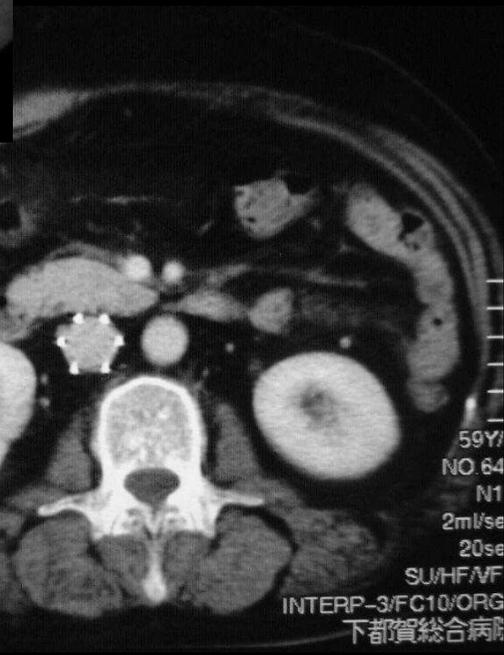

参考症例

下大静脈フィルターの誤挿入例

右側にやや拡張した卵巣静脈があり、
誤挿入したと考えられる

